

Vanshika Sawhney

20/F

c/o forwardly placed upper teeth and backwardly
placed lower jaw

Pre-treatment



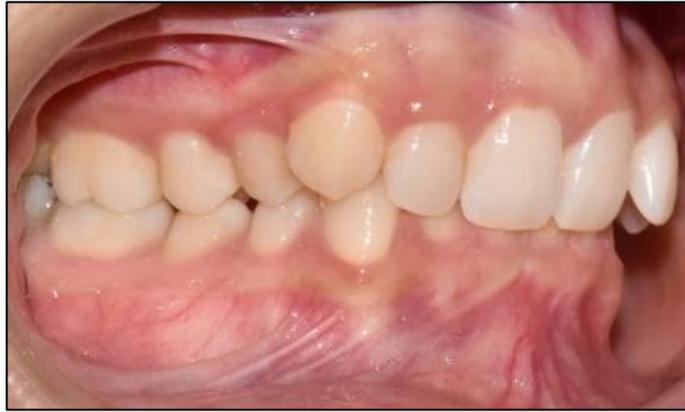

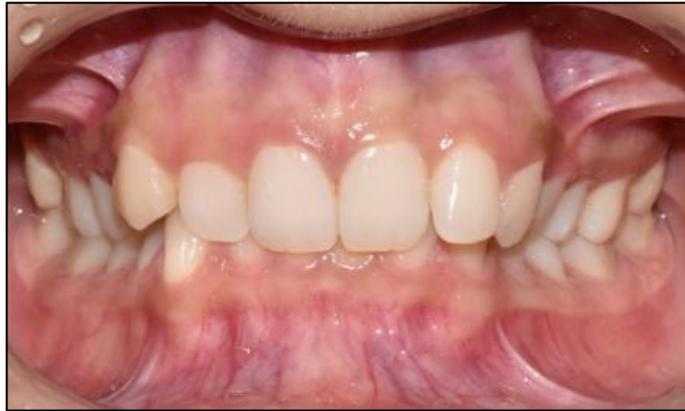

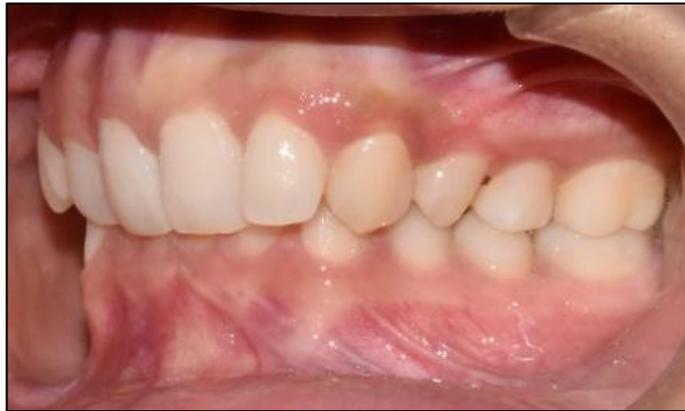

Stage



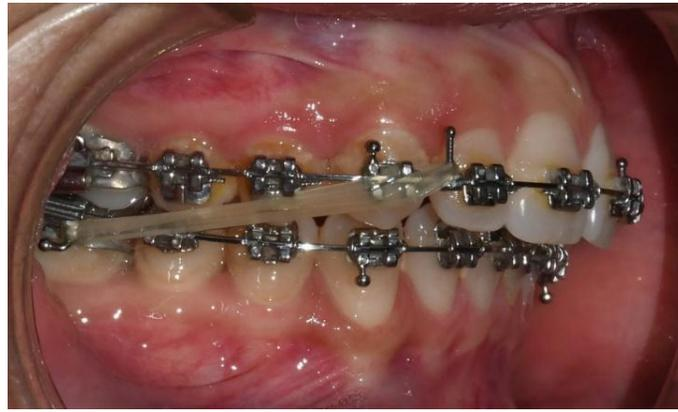

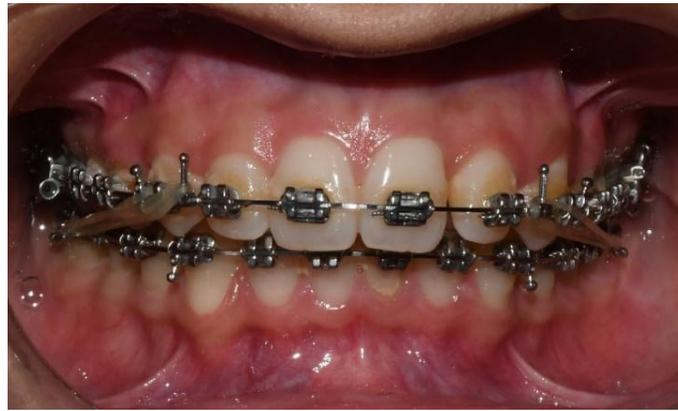

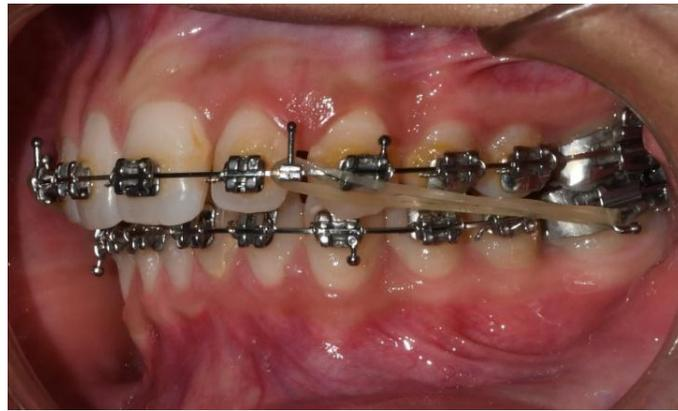

POST-TREATMENT



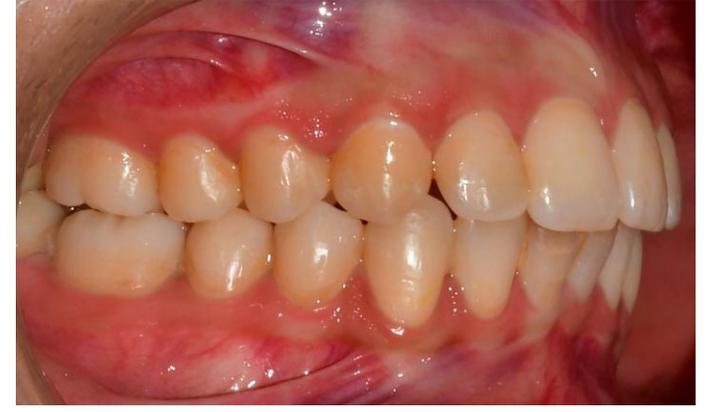

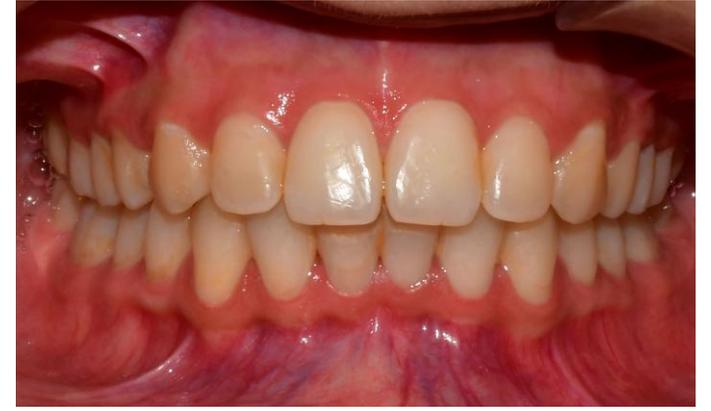

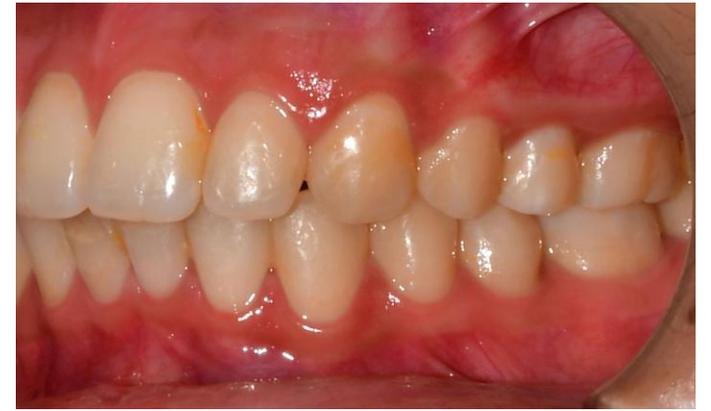

Pre-treatment



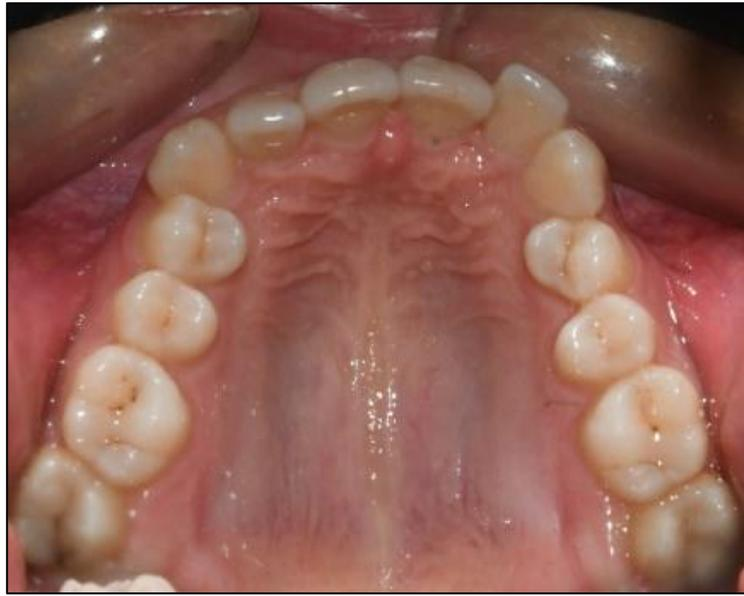

Stage



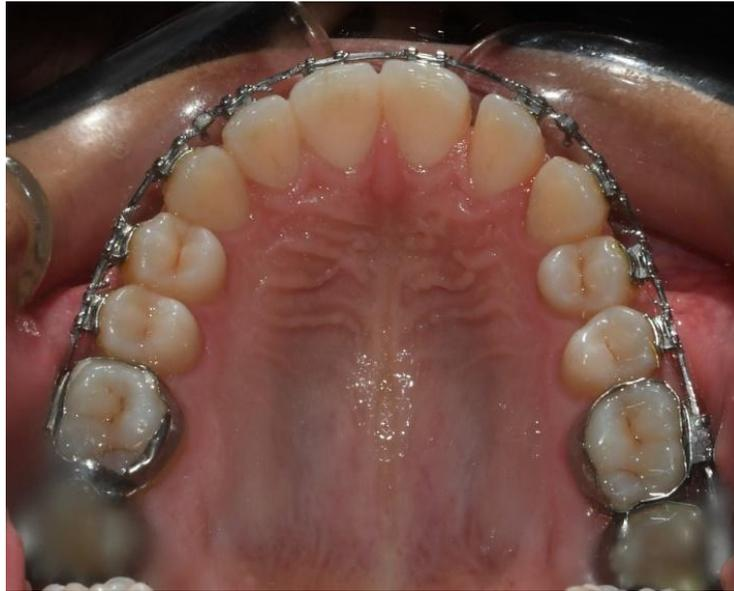

POST-TREATMENT



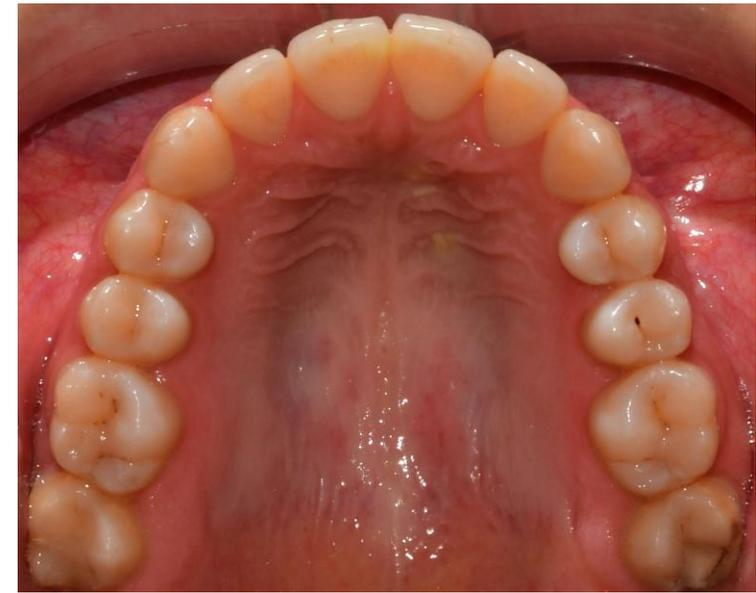

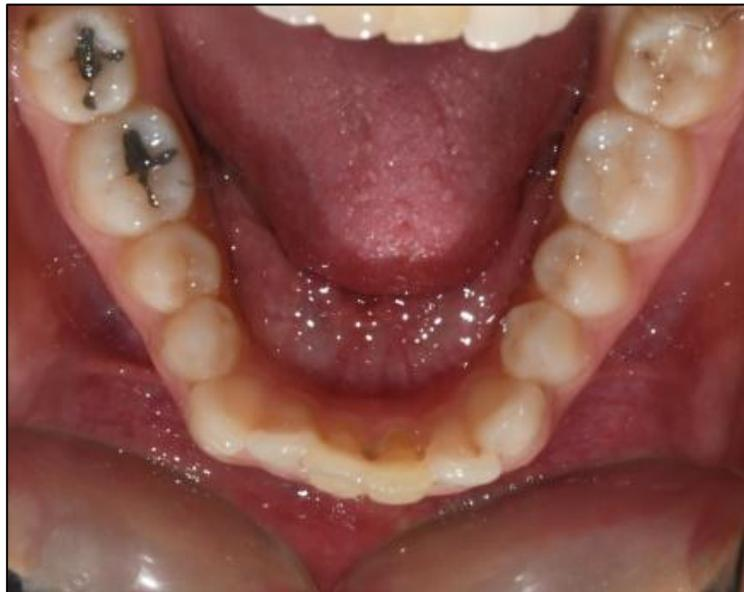

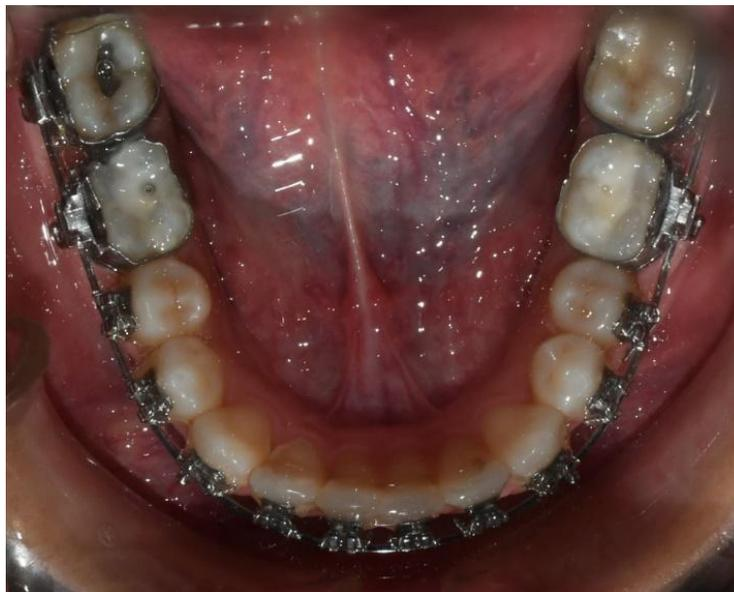

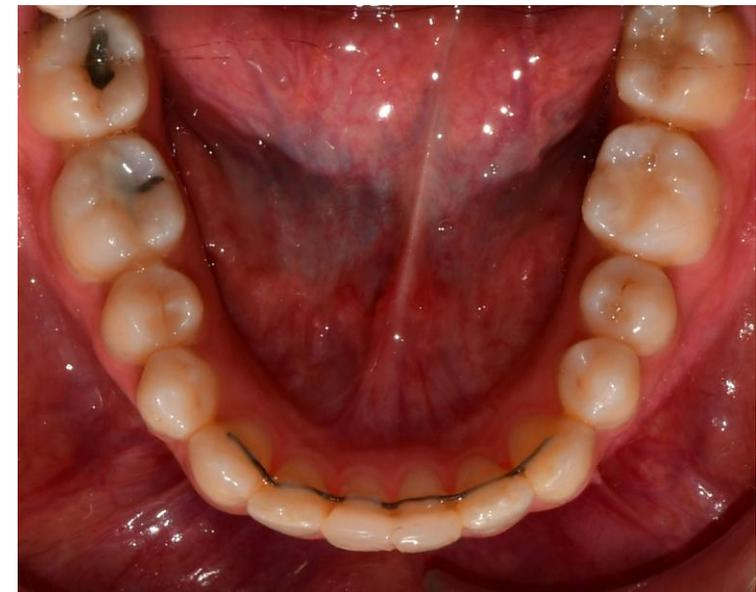

Pre-treatment



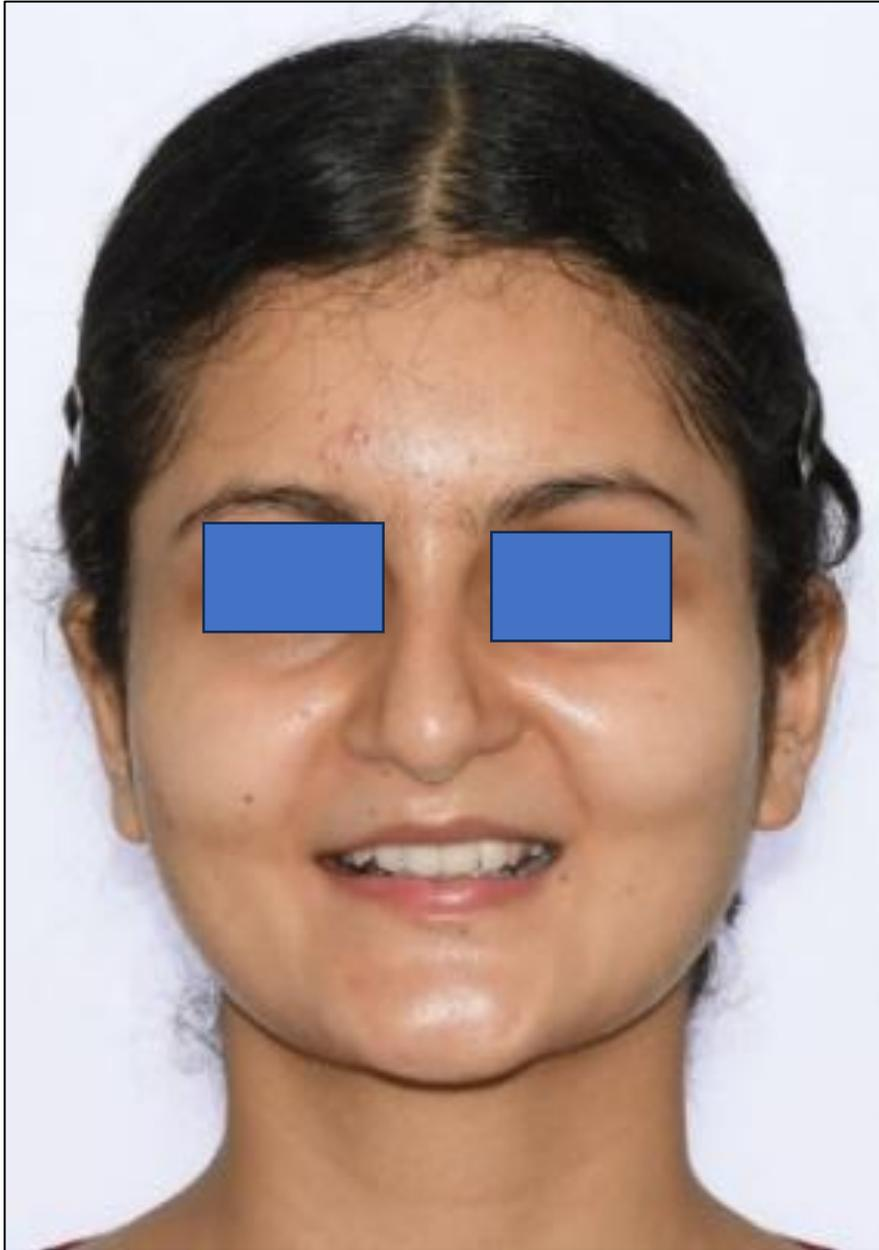

POST-TREATMENT



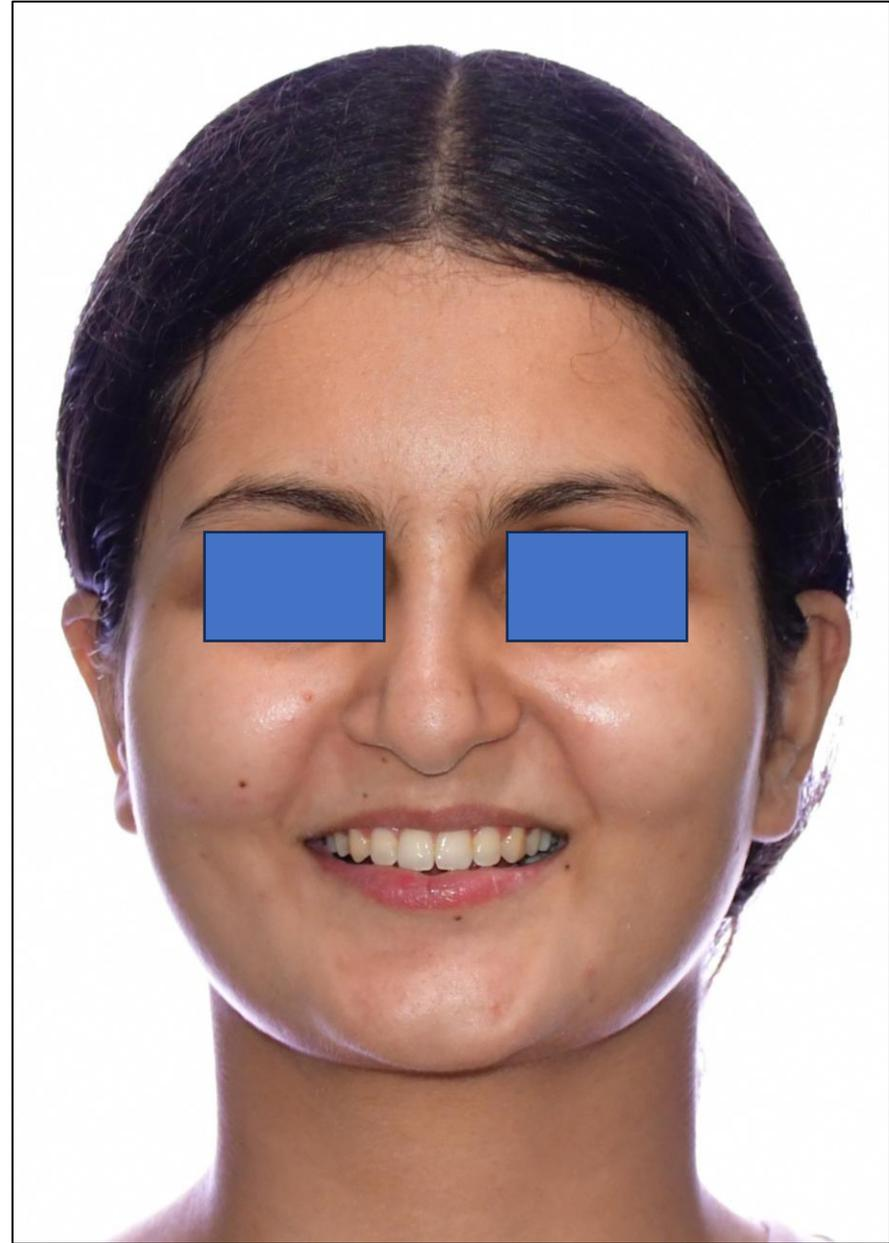

Pre-treatment



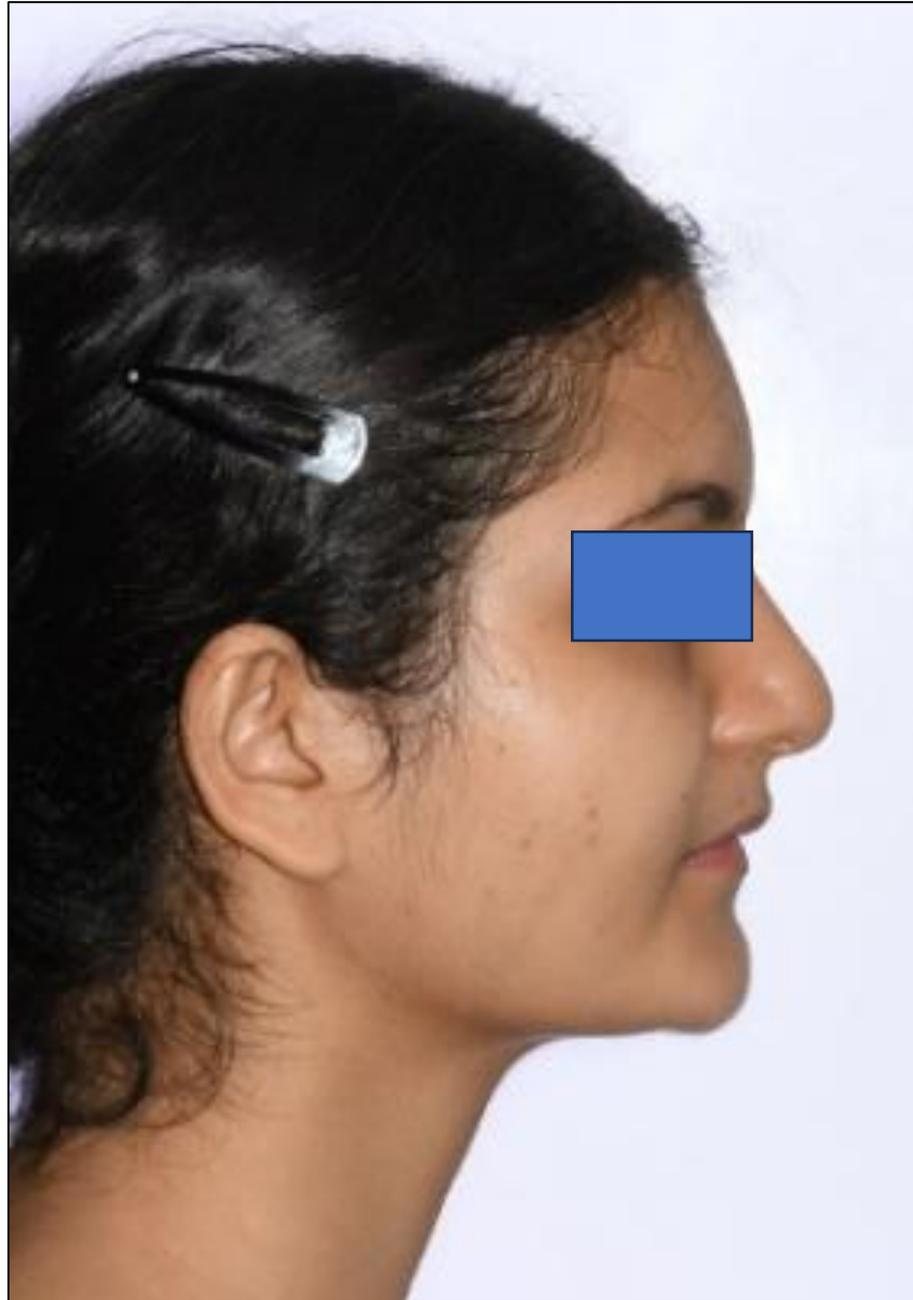

POST-TREATMENT



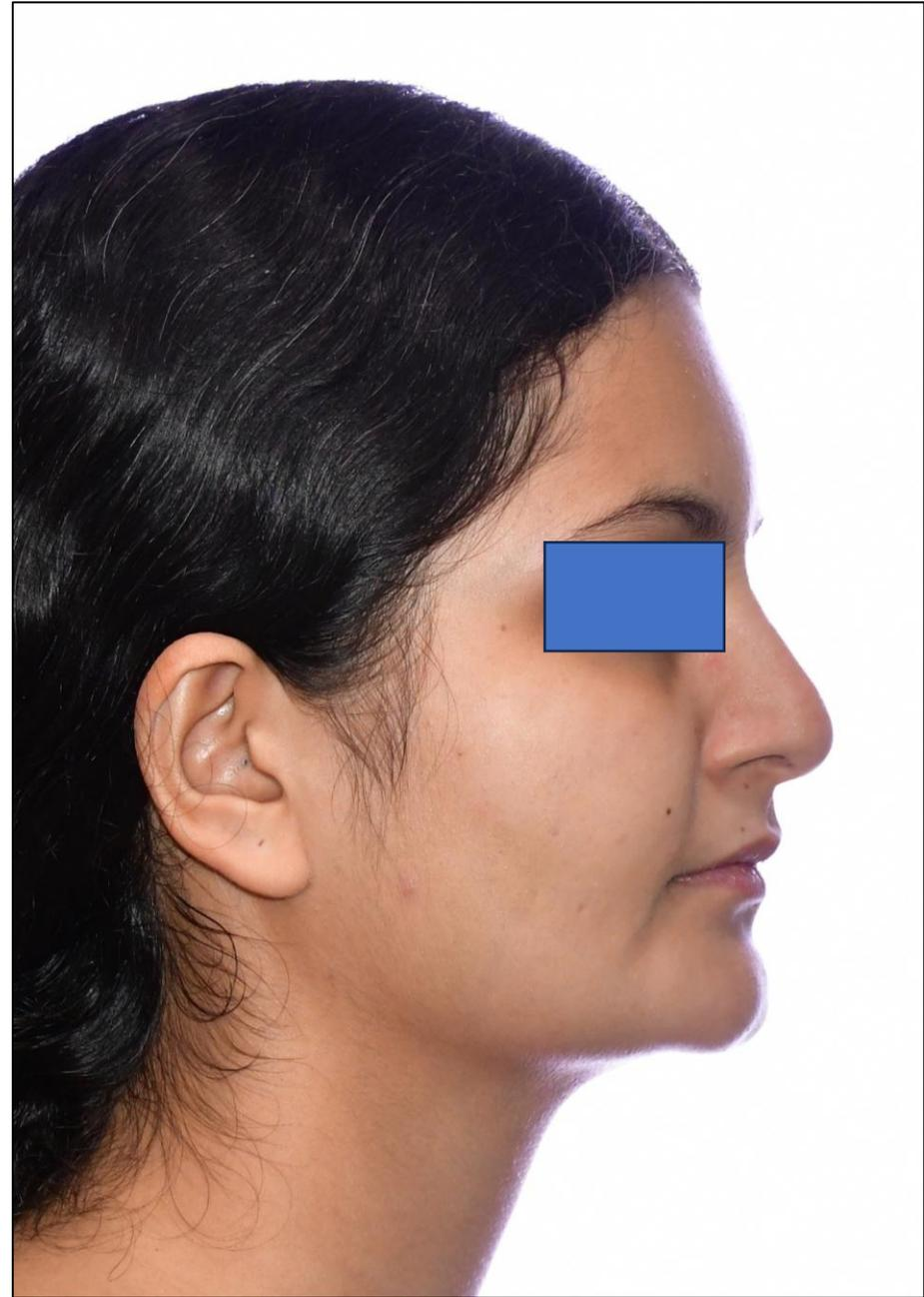

Dipika Mahal
24/F

c/o forwardly placed upper and lower front teeth

Pre treatment

Stage

Stage

Post-Treatment



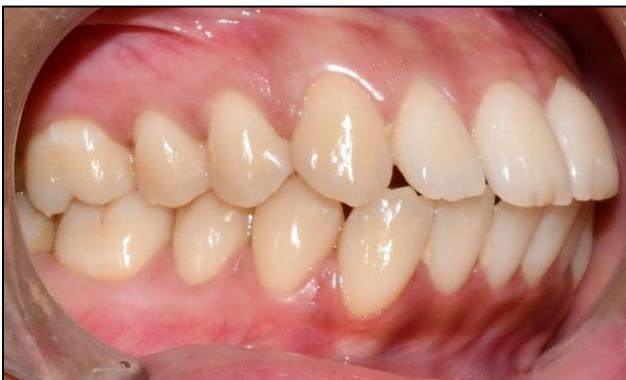

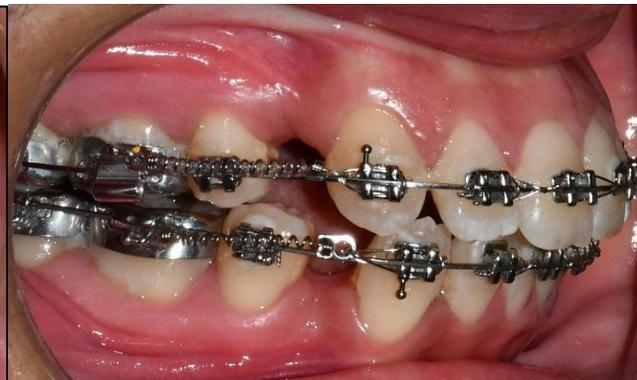

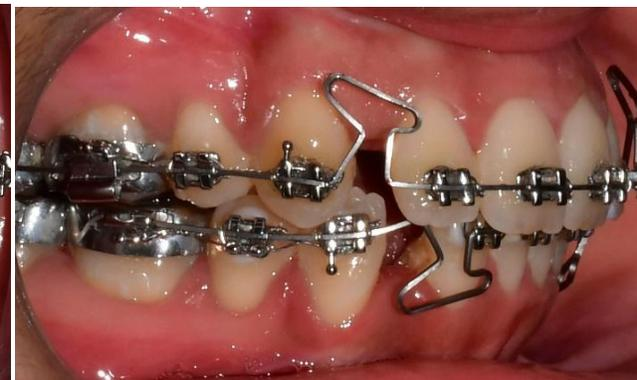

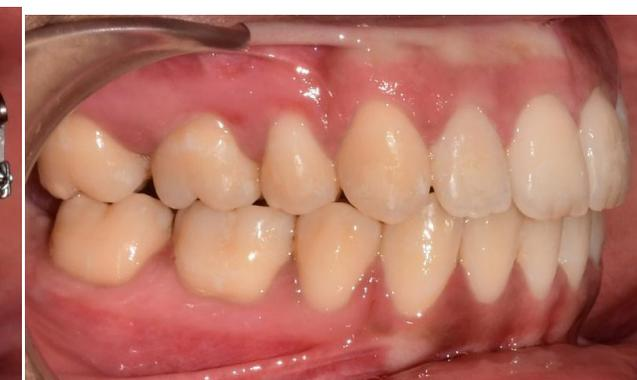

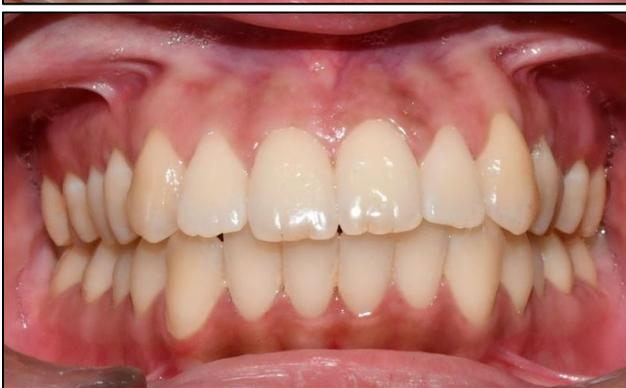

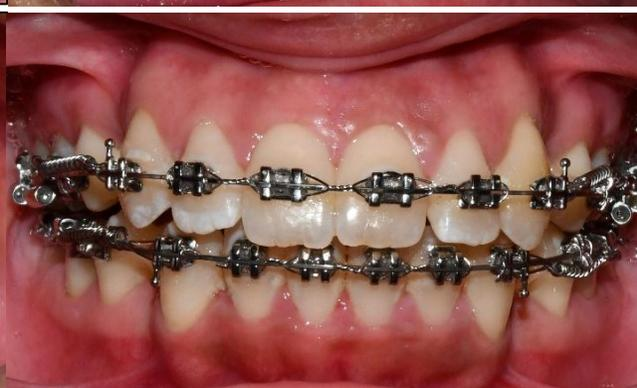

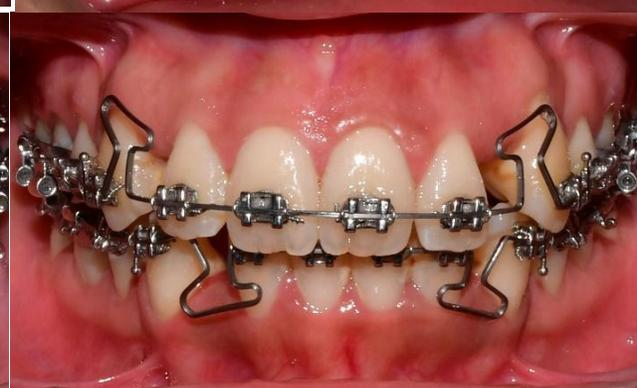

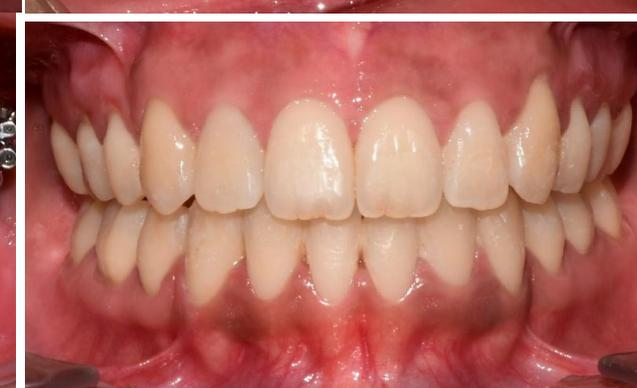

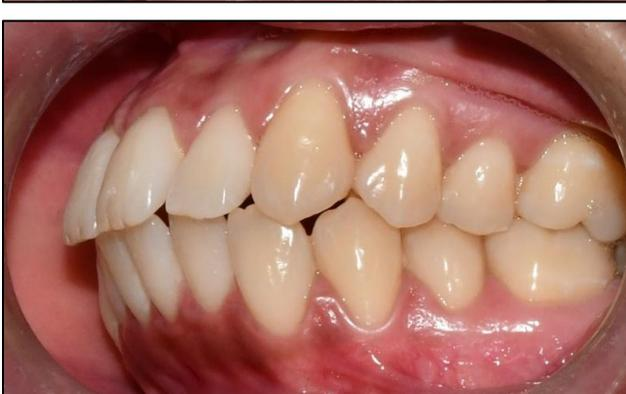

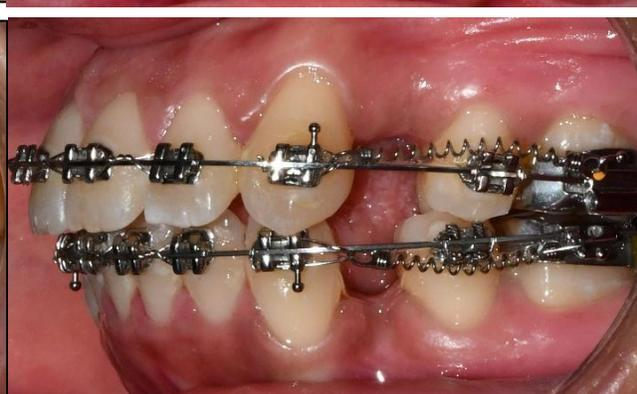

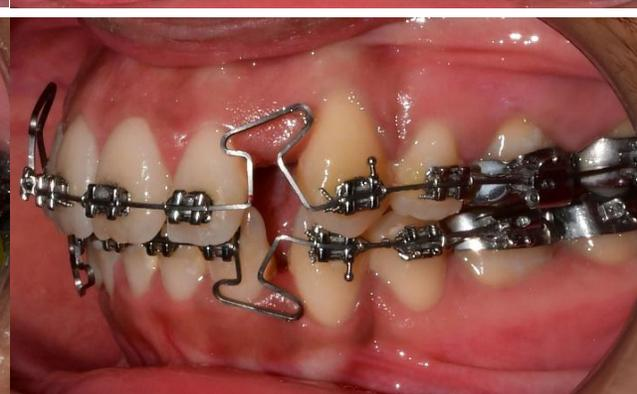

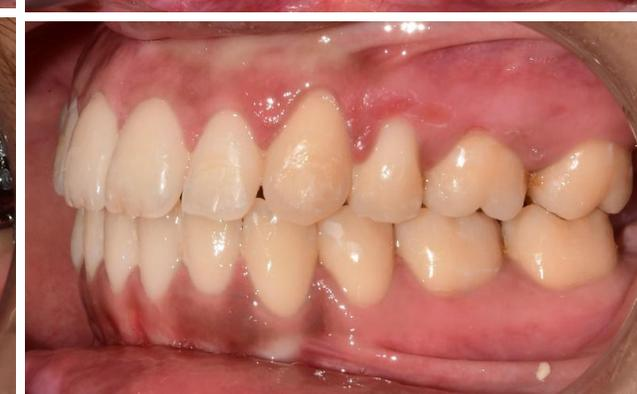

Pre treatment



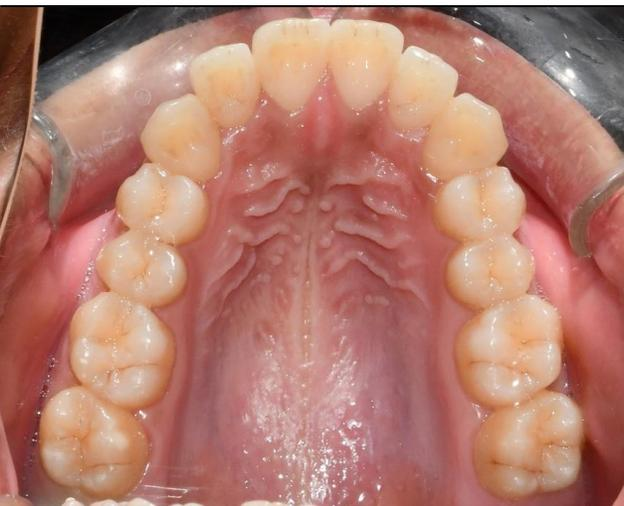

Stage



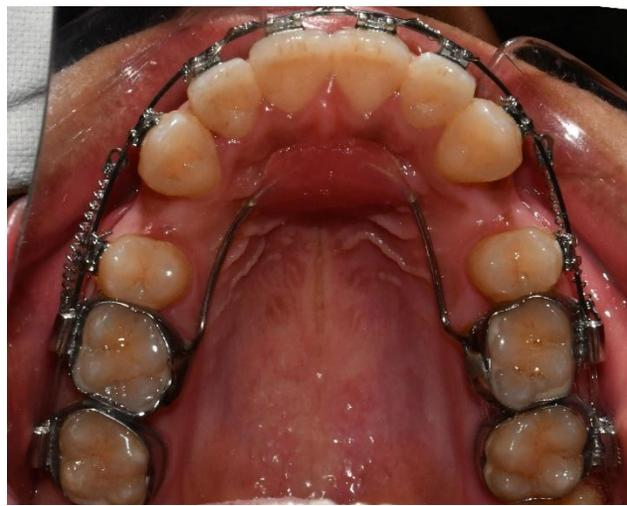

Stage



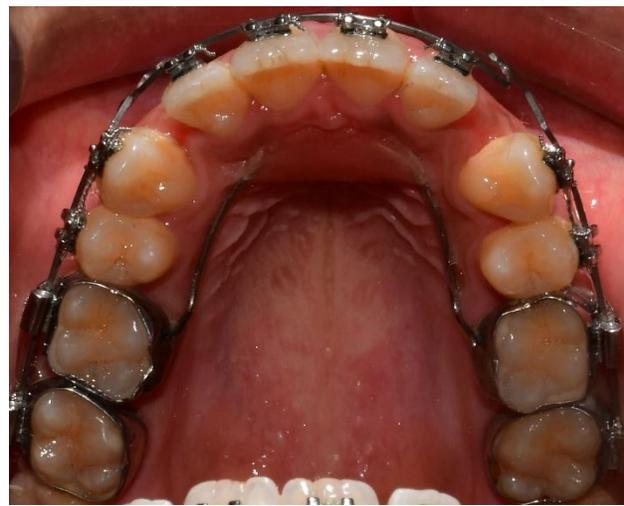

Post-Treatment



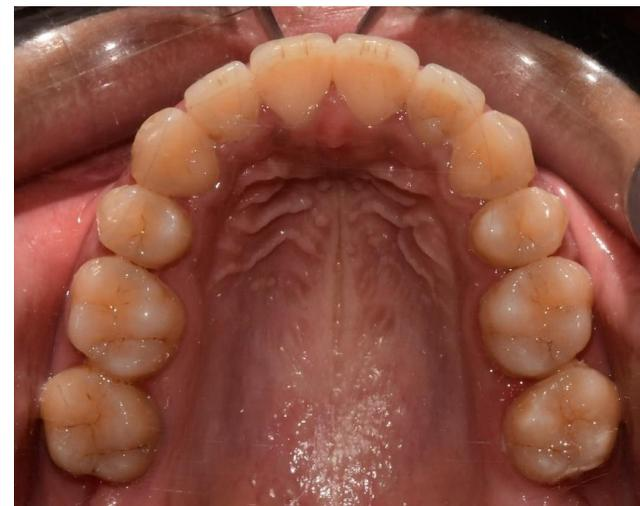

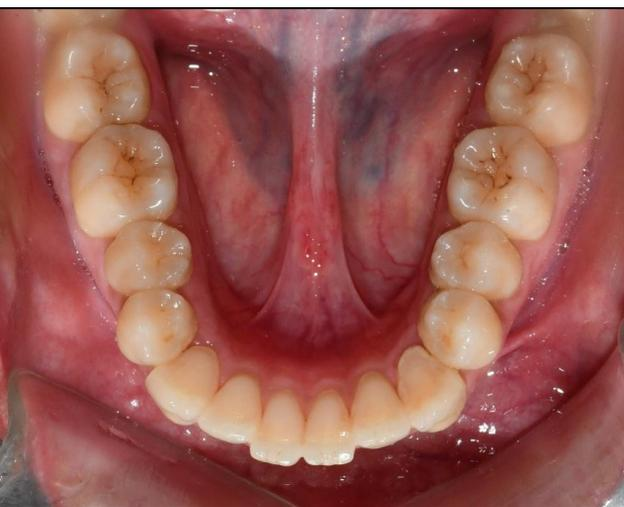

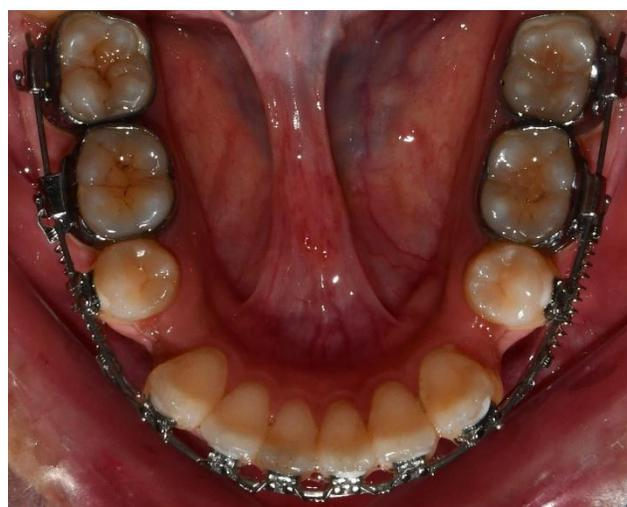

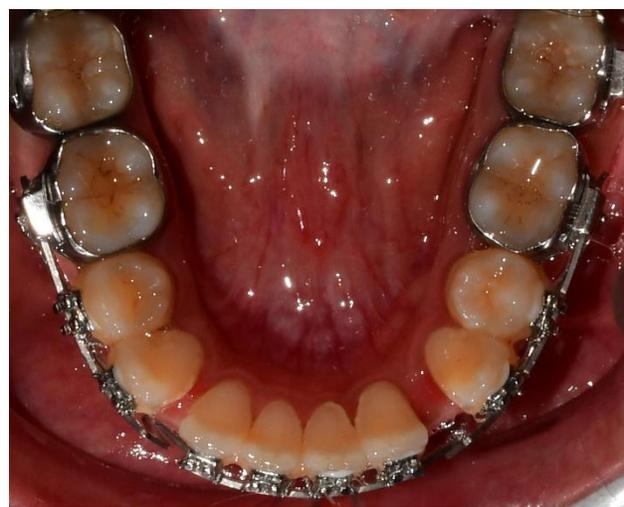

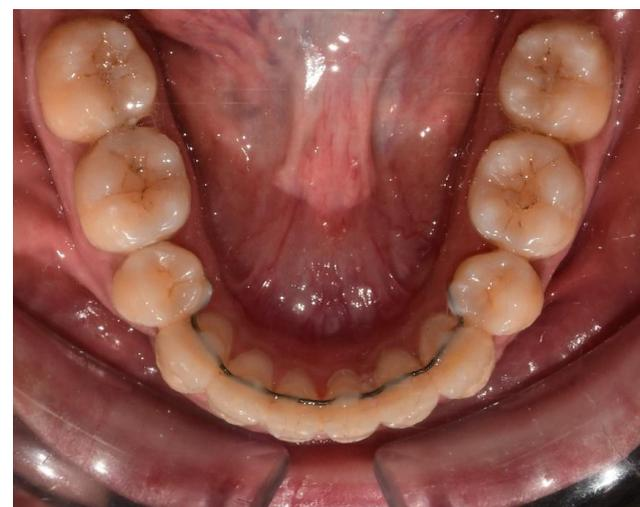

Pre treatment



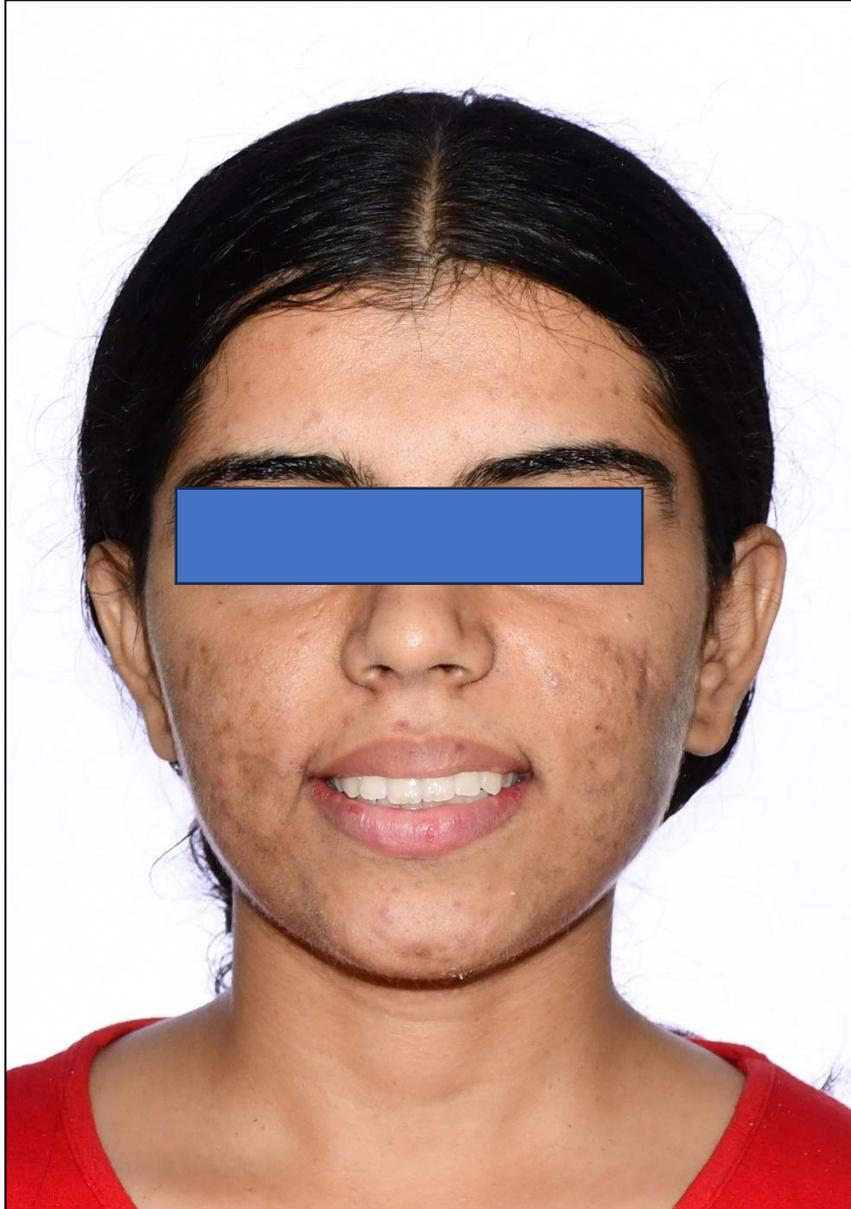

Post-Treatment



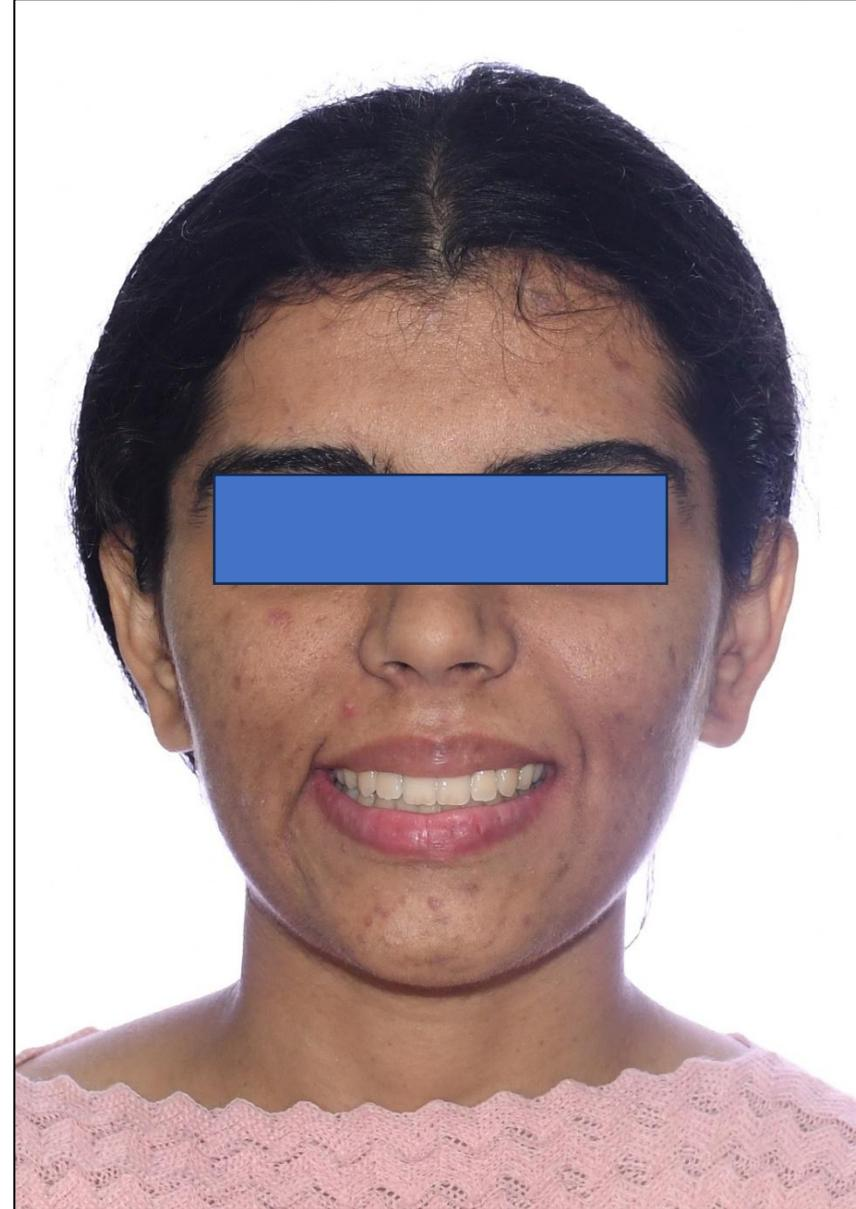

Pre treatment



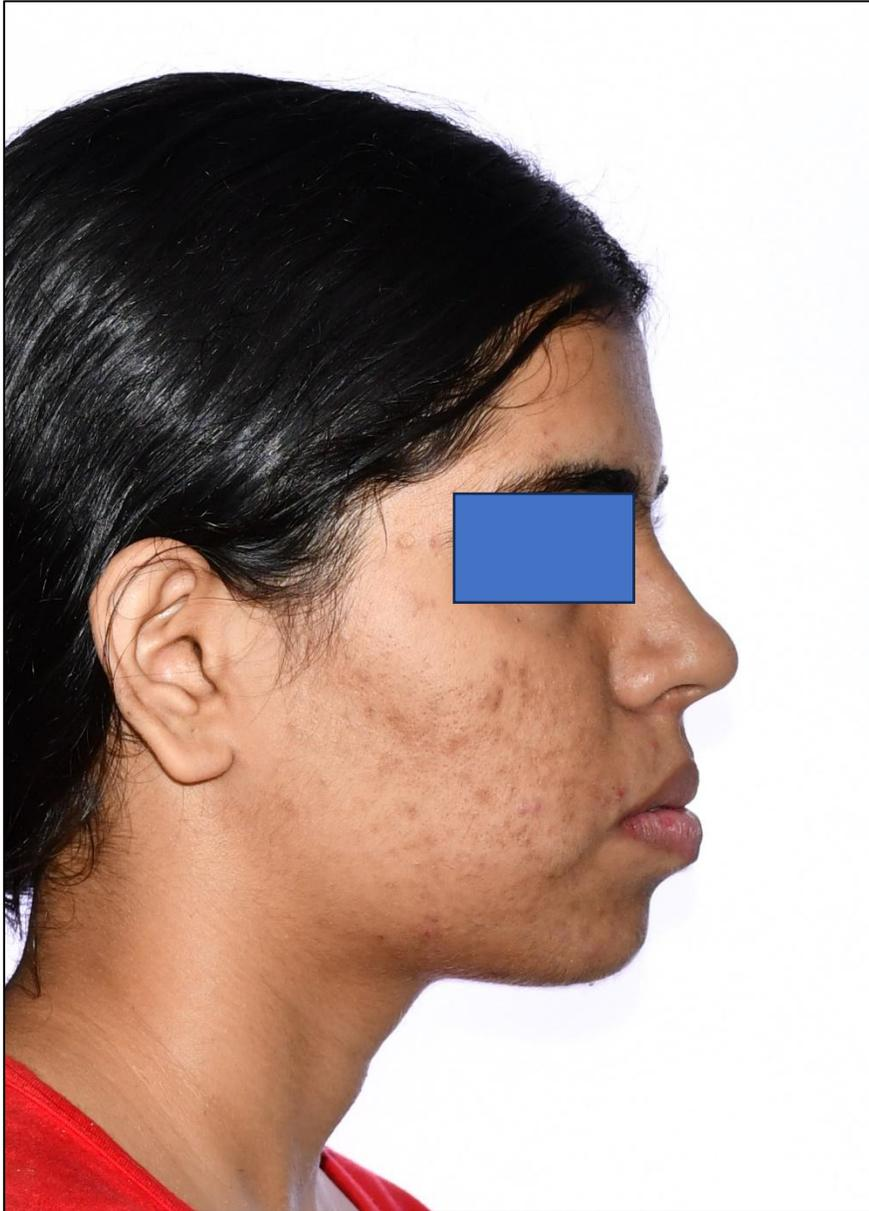

Post-Treatment



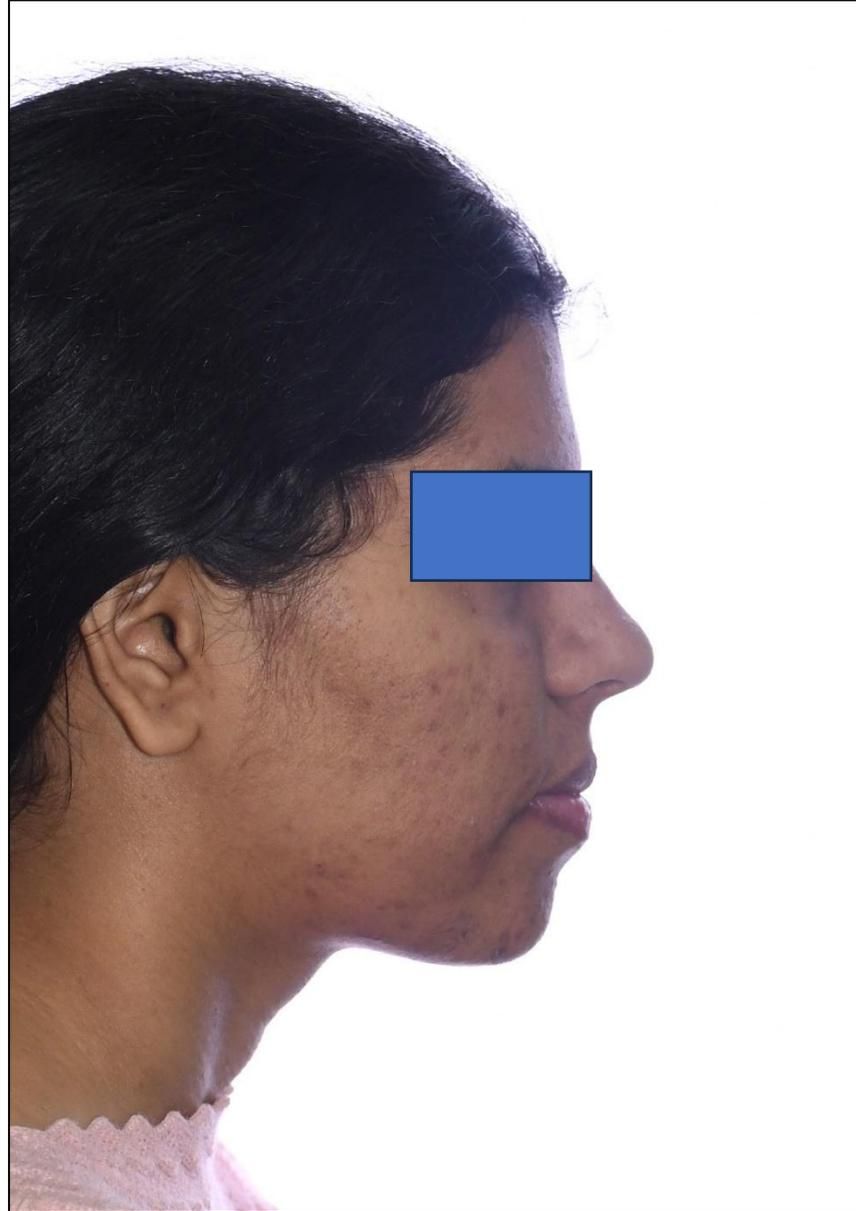

Sapna Yadav
20/F

c/o forwardly placed upper and lower front teeth

Pre-treatment



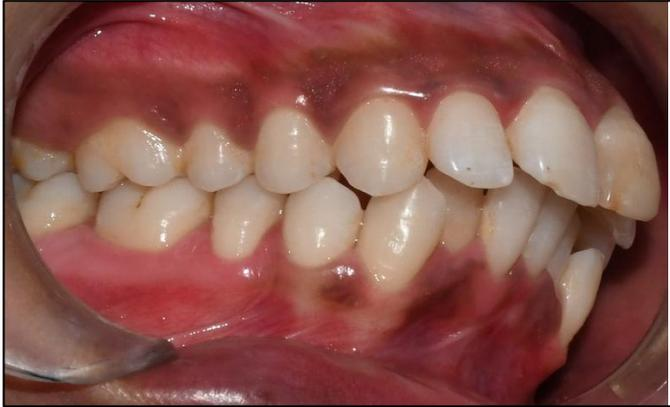

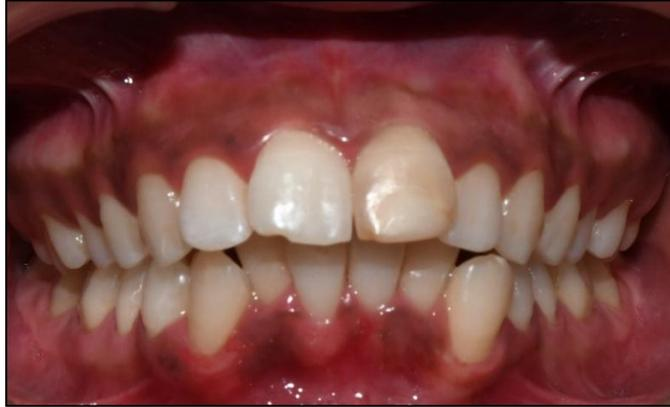

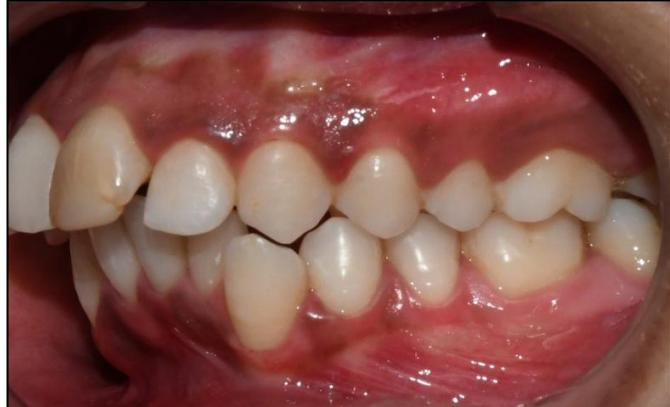

Stage



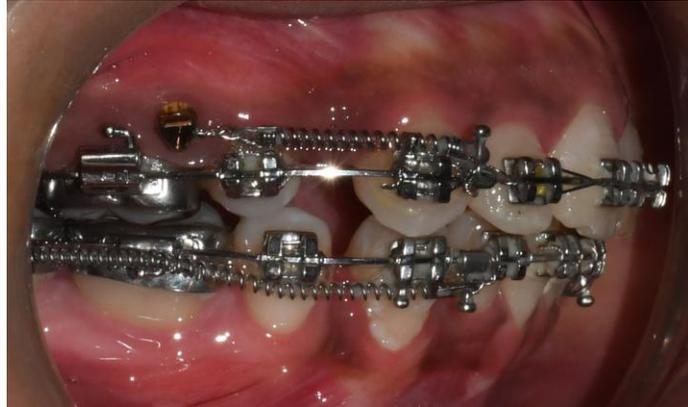

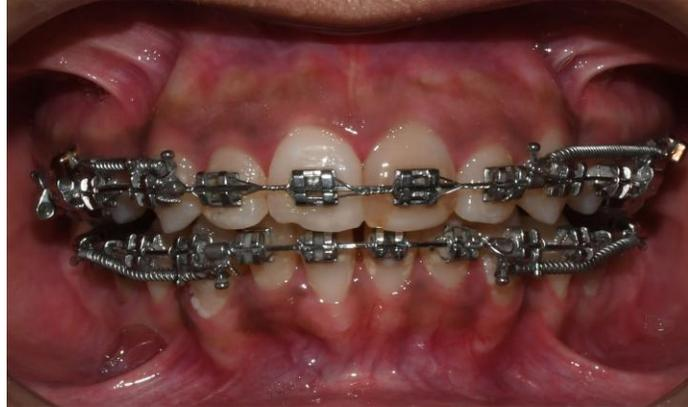

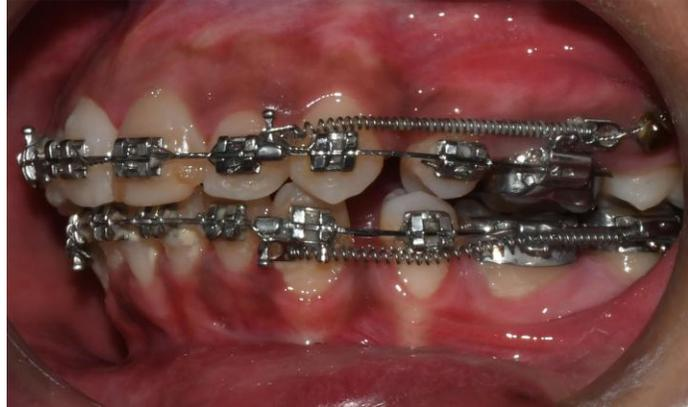

POST-TREATMENT



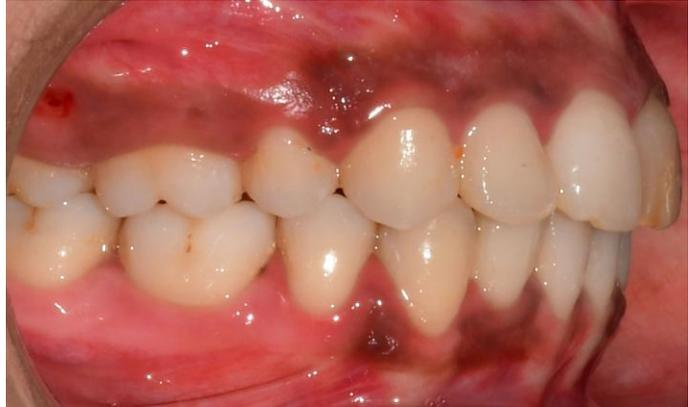

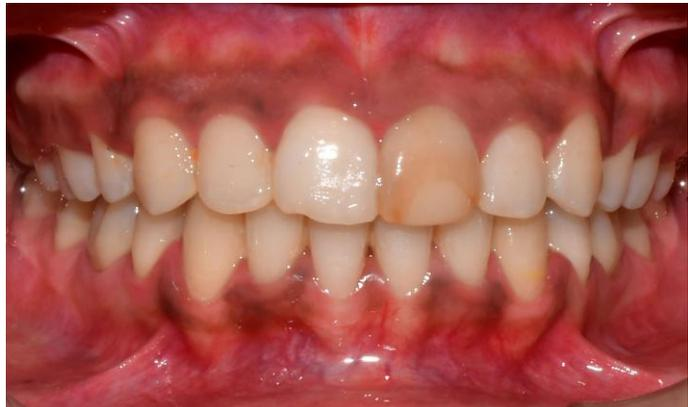

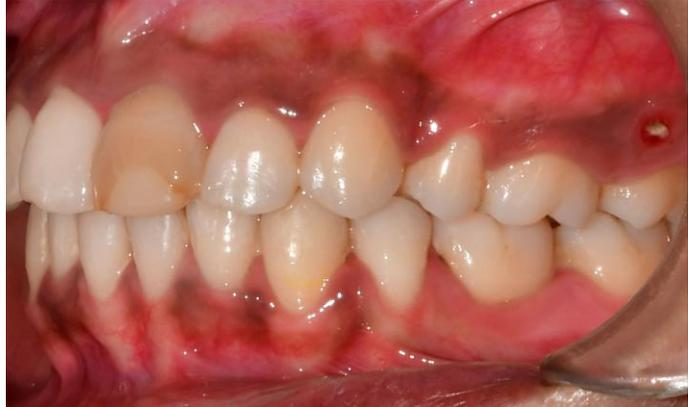

Pre-treatment



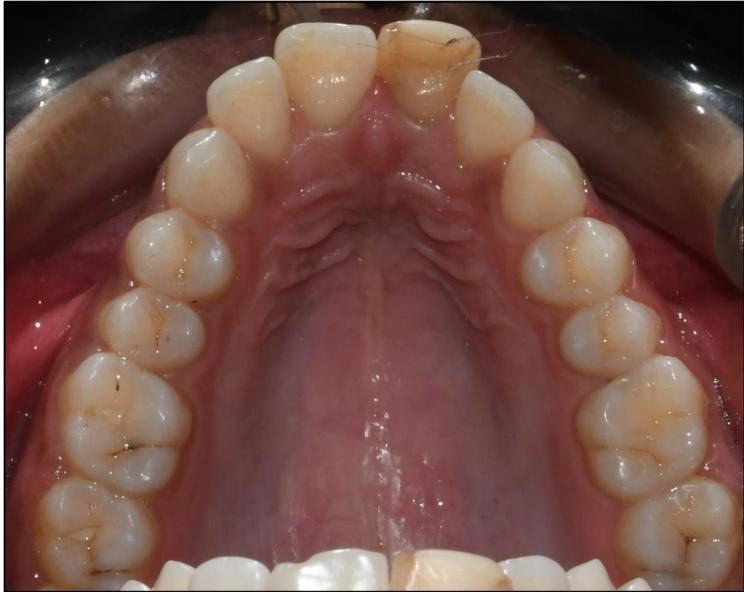

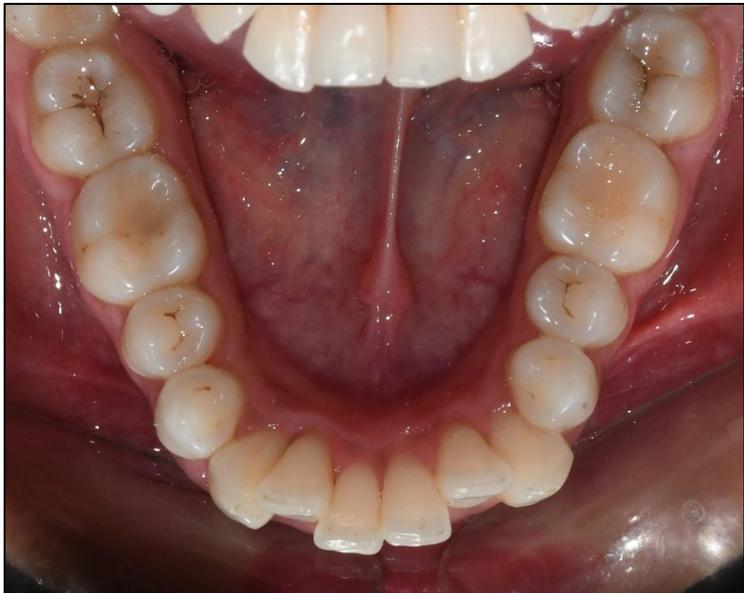

Stage



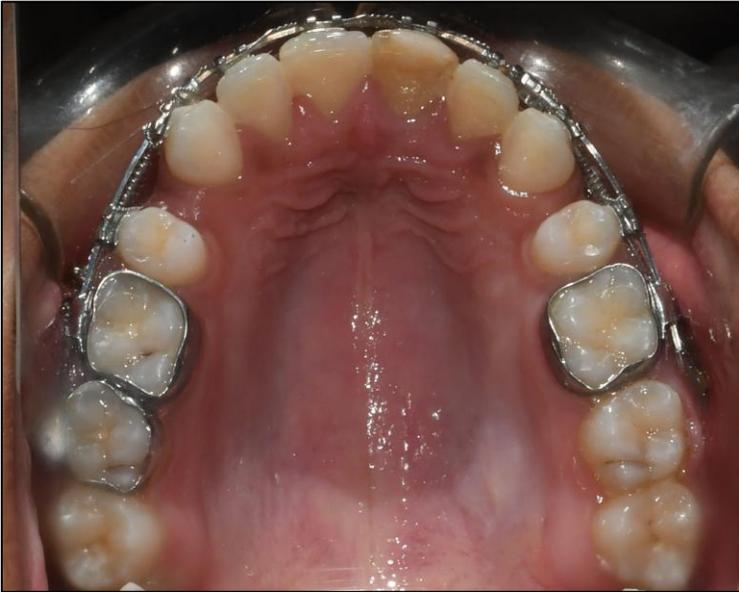

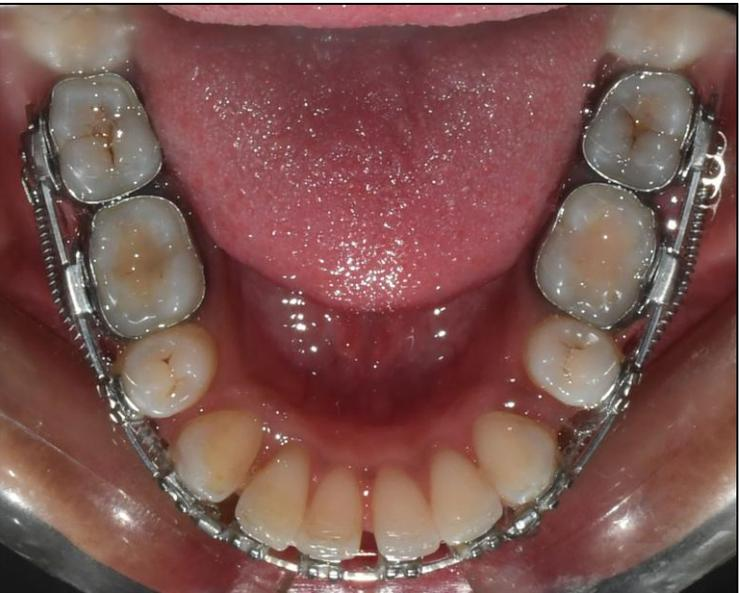

POST-TREATMENT

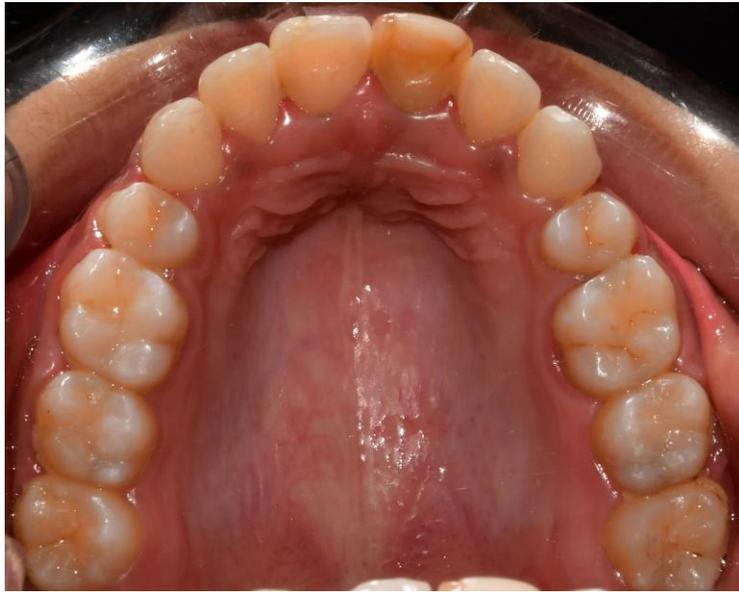

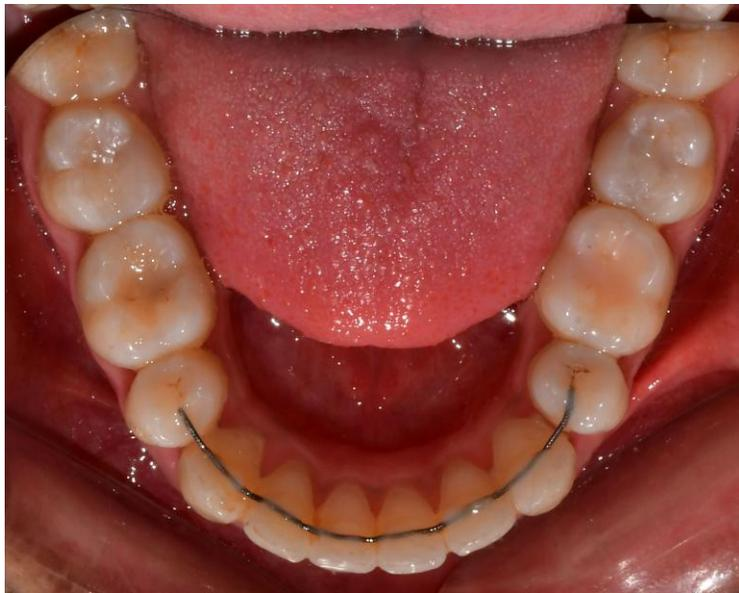

Pre-treatment

Post-treatment



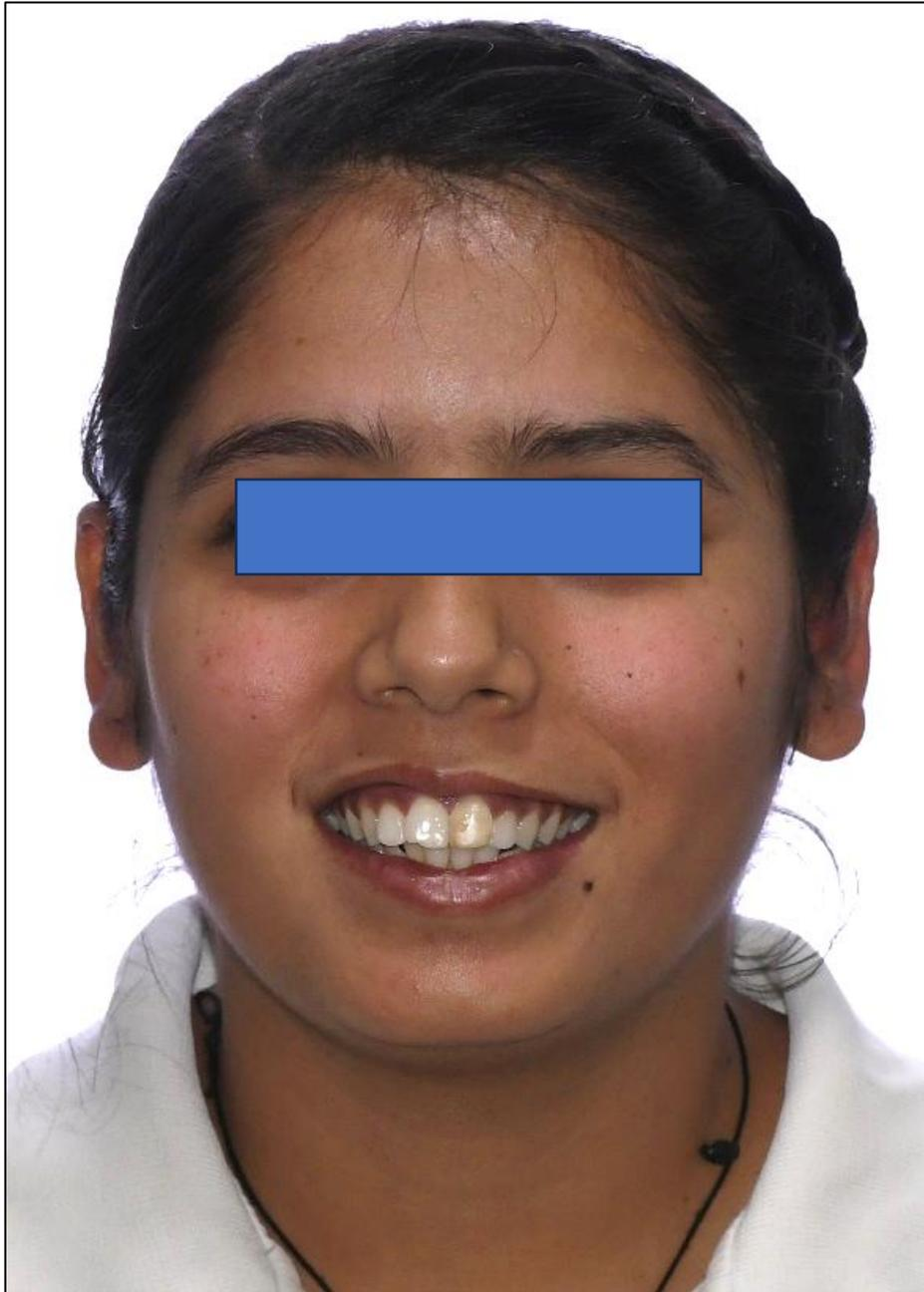

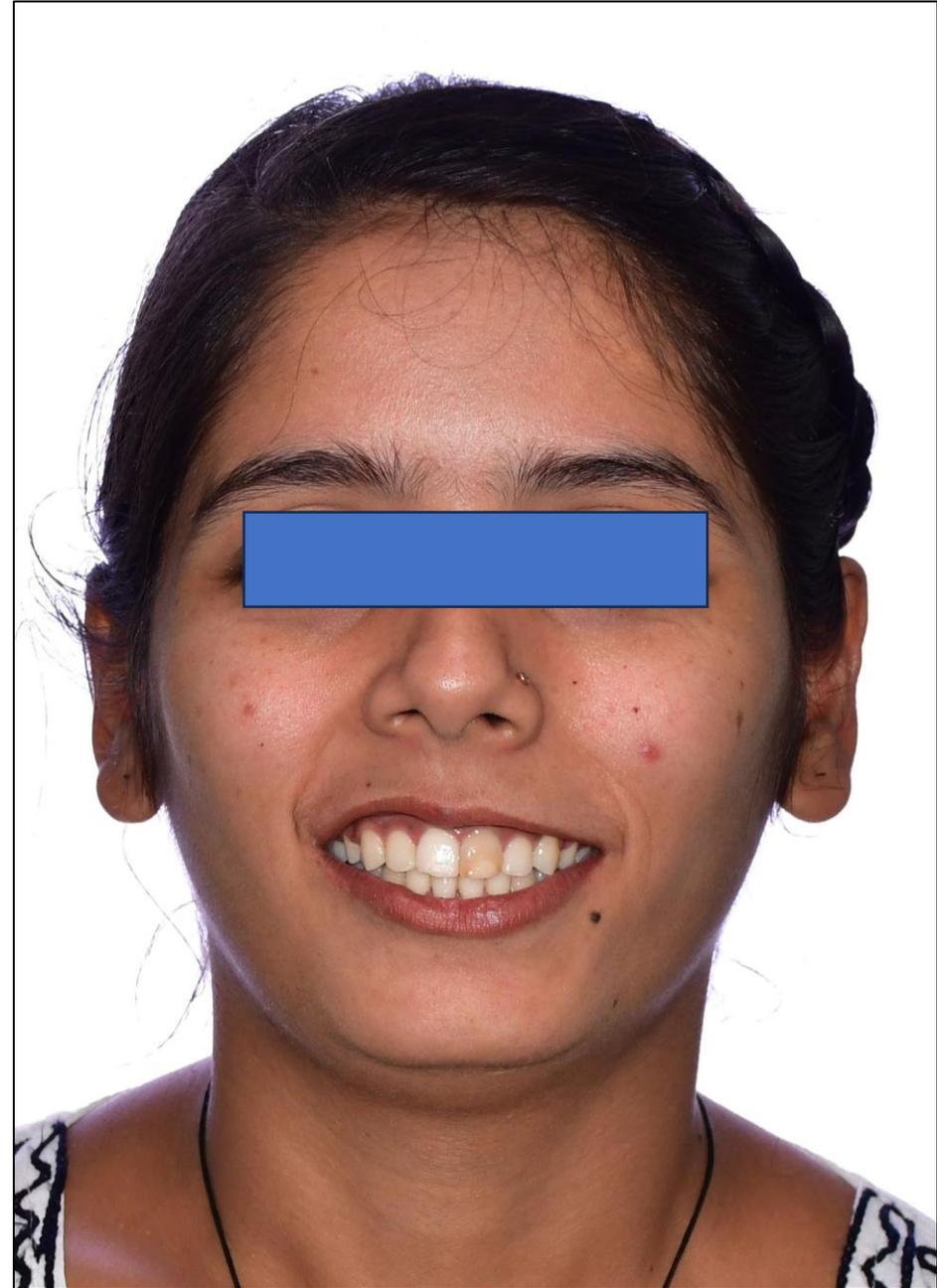

Pre-treatment



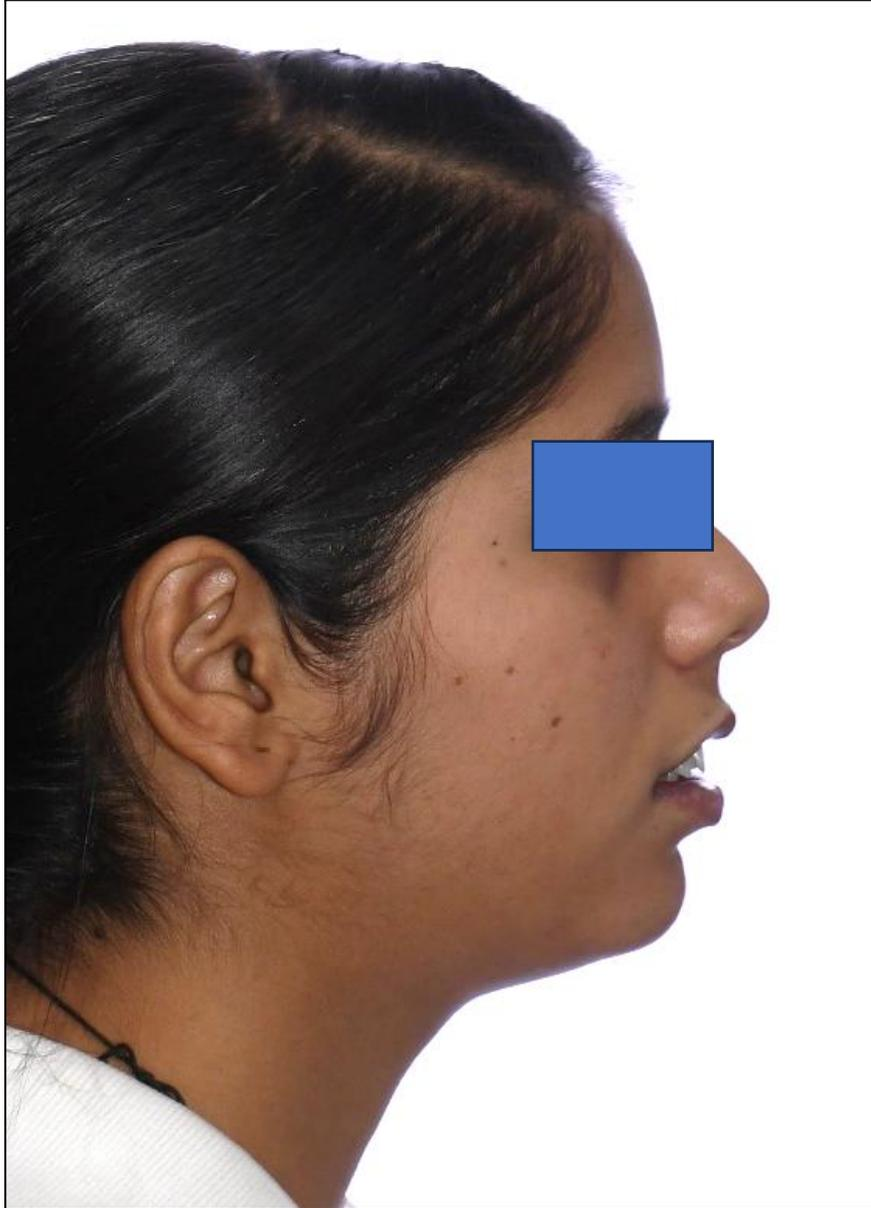

Post-treatment



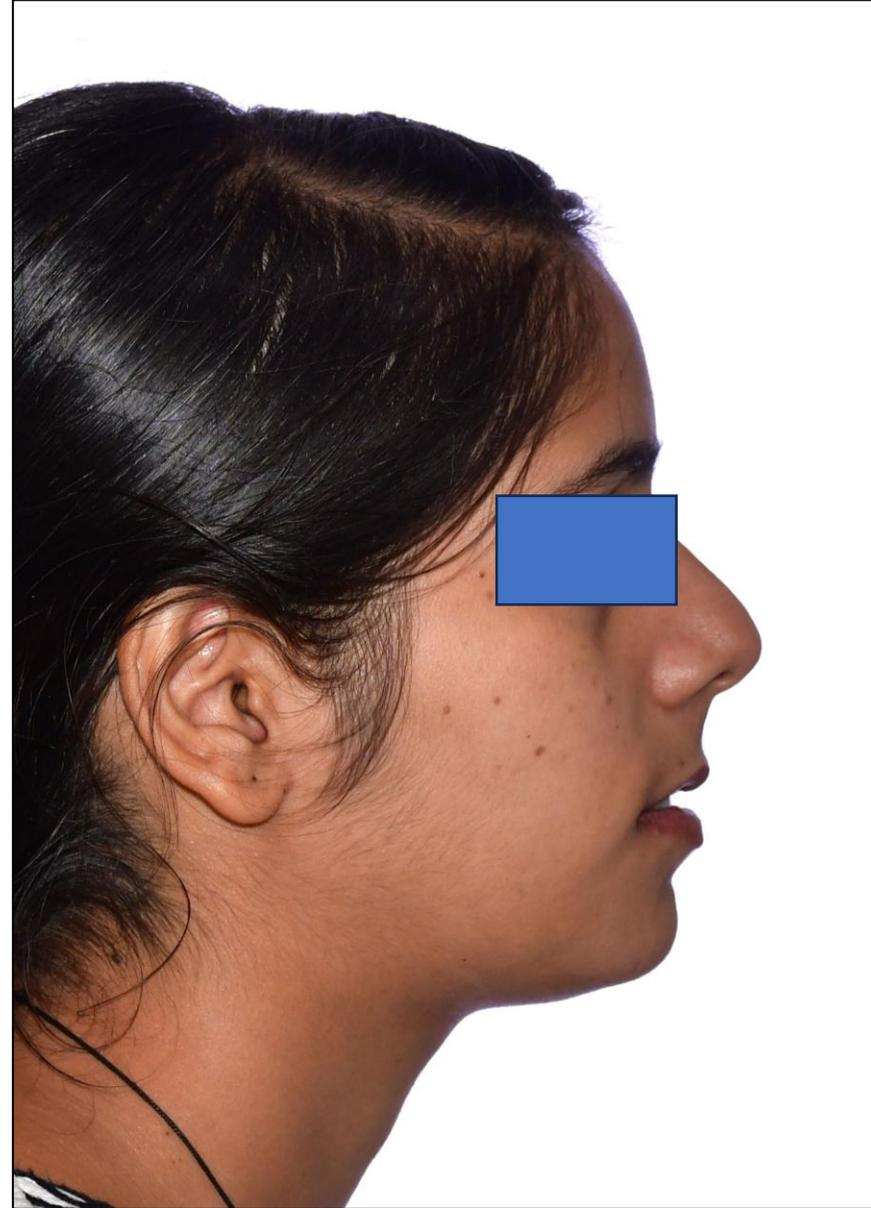

Rohit Rawat

17/M

c/o irregularly placed upper and lower front teeth

Pre-treatment



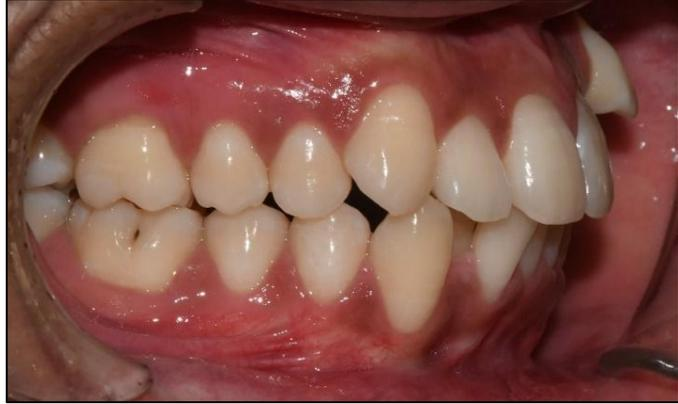

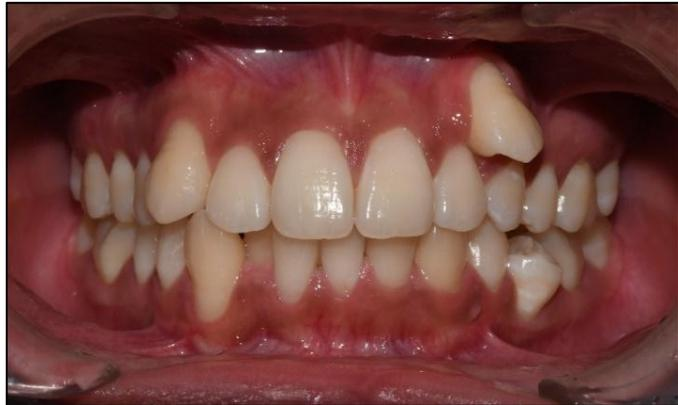

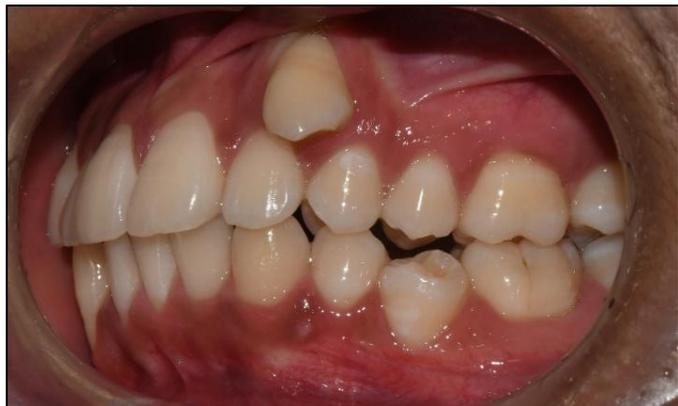

Stage



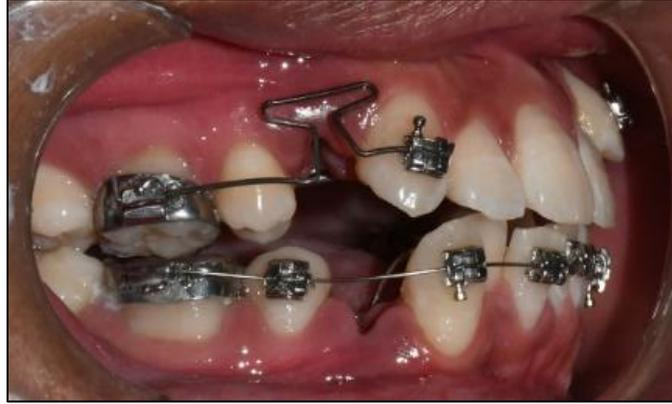

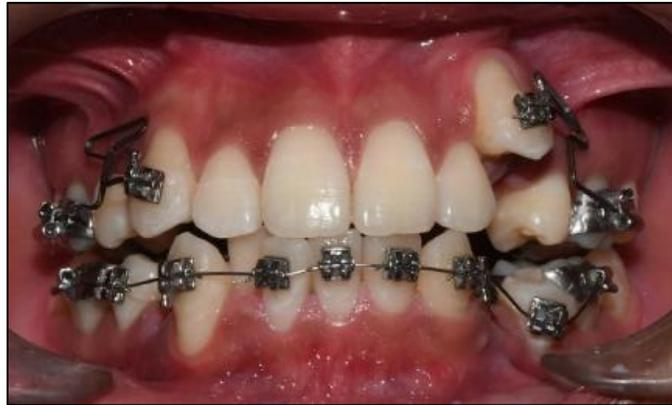

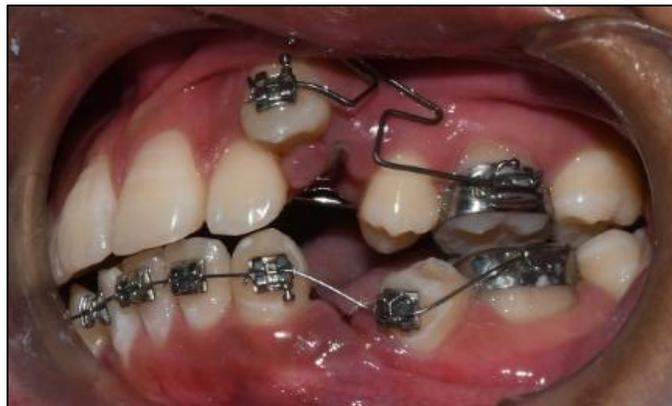

POST-TREATMENT



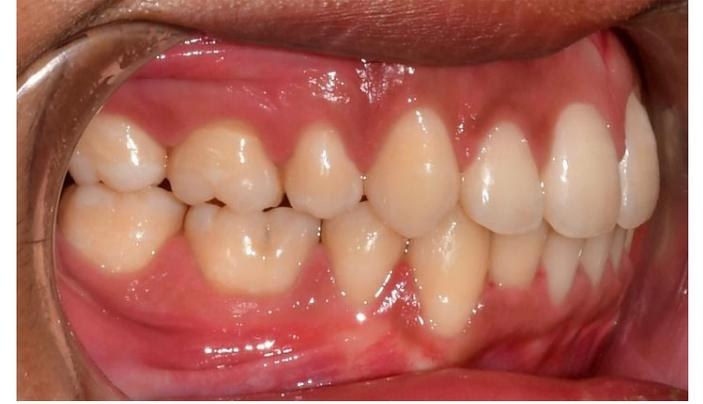

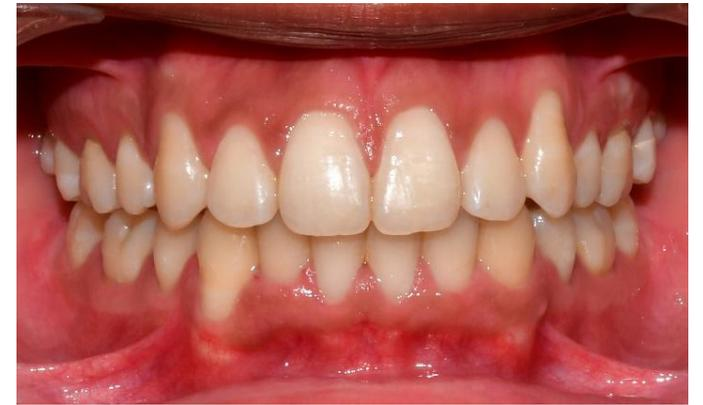

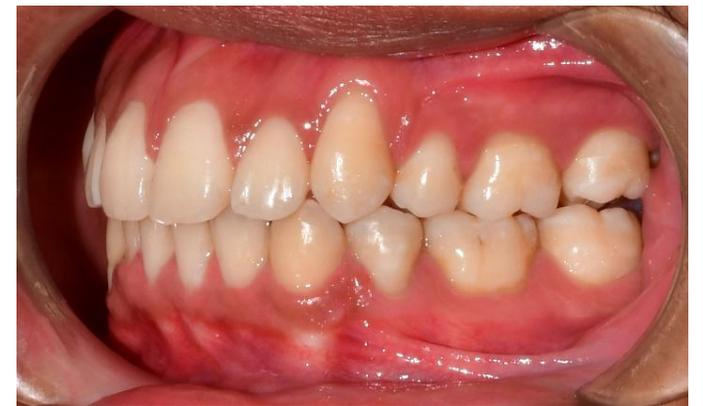

Pre-treatment



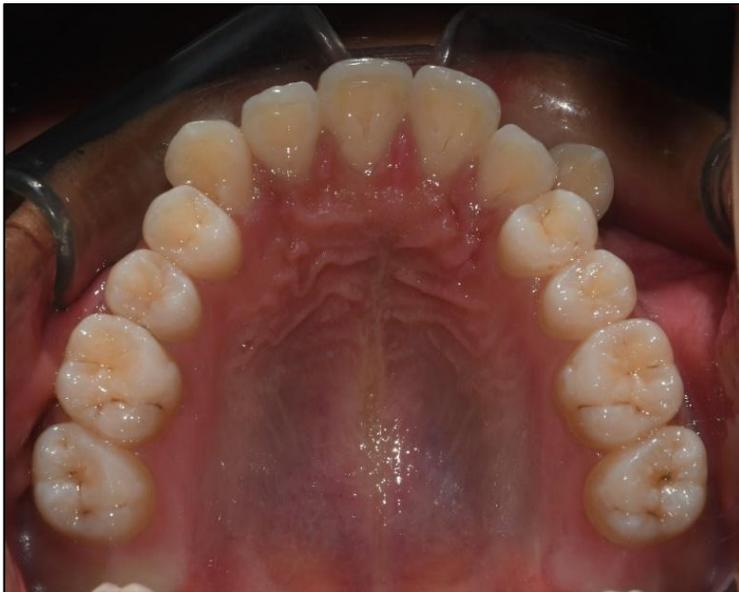

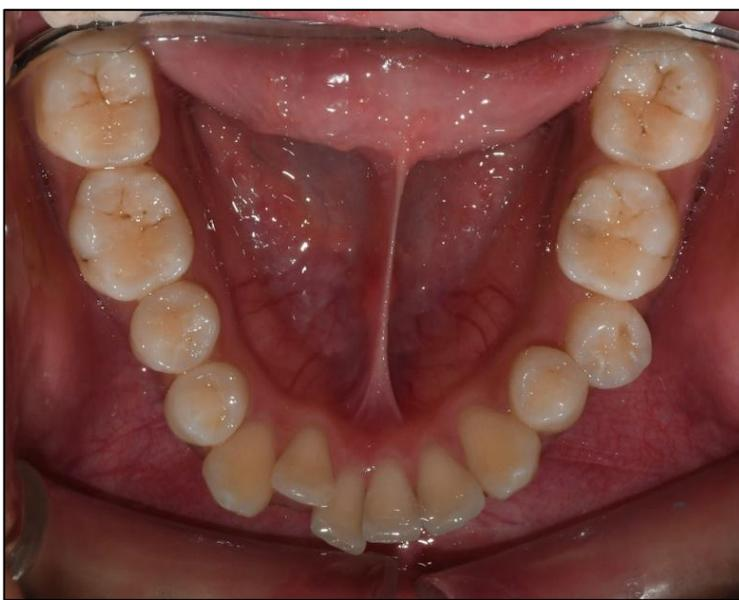

Stage



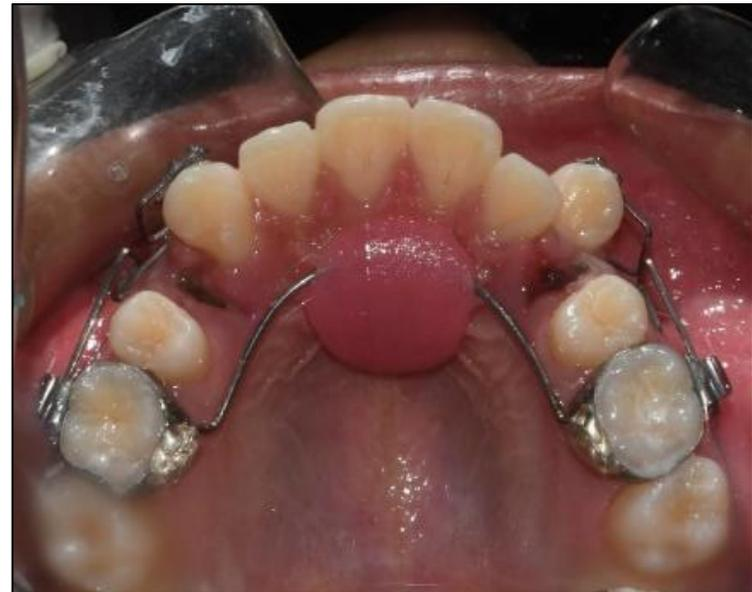

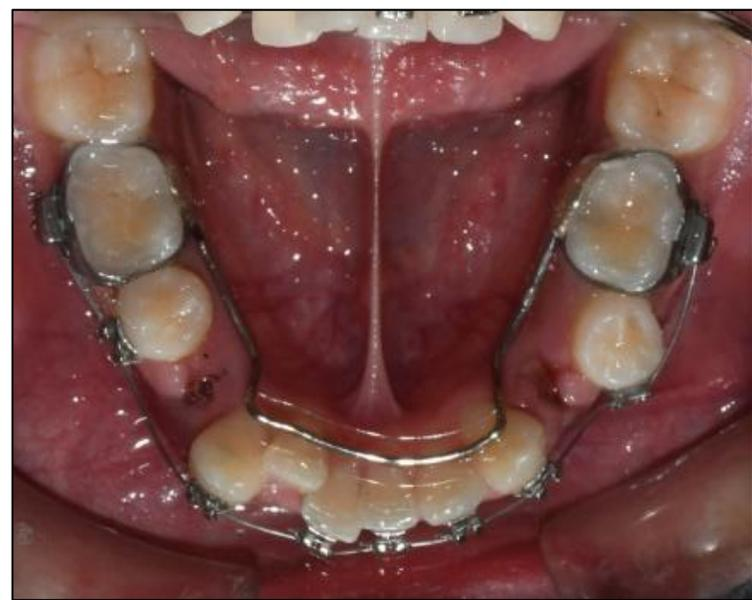

POST-TREATMENT



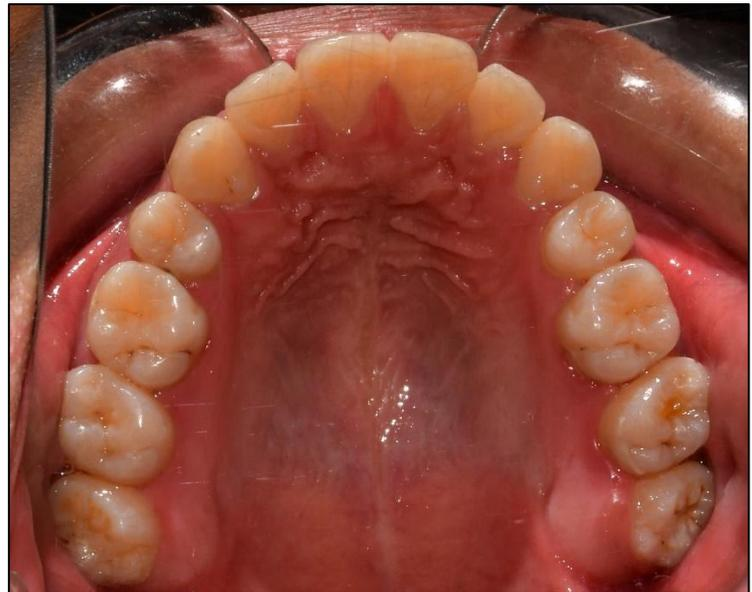

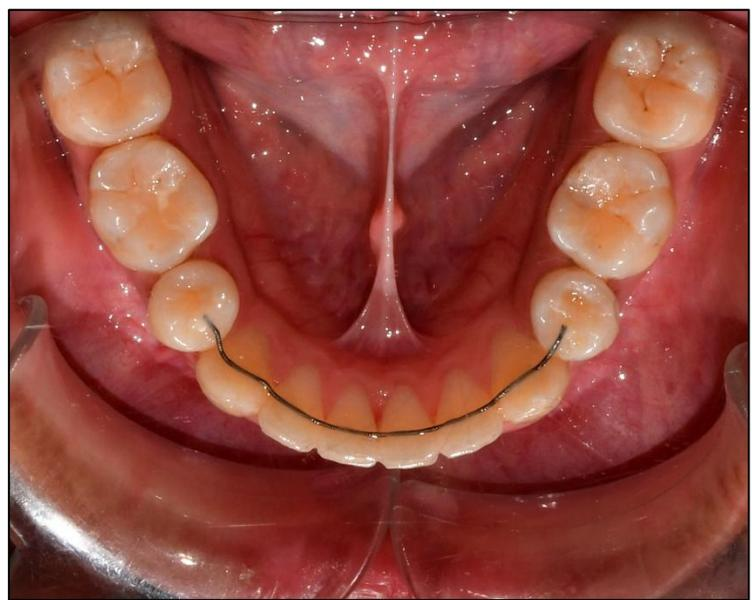

Pre-treatment



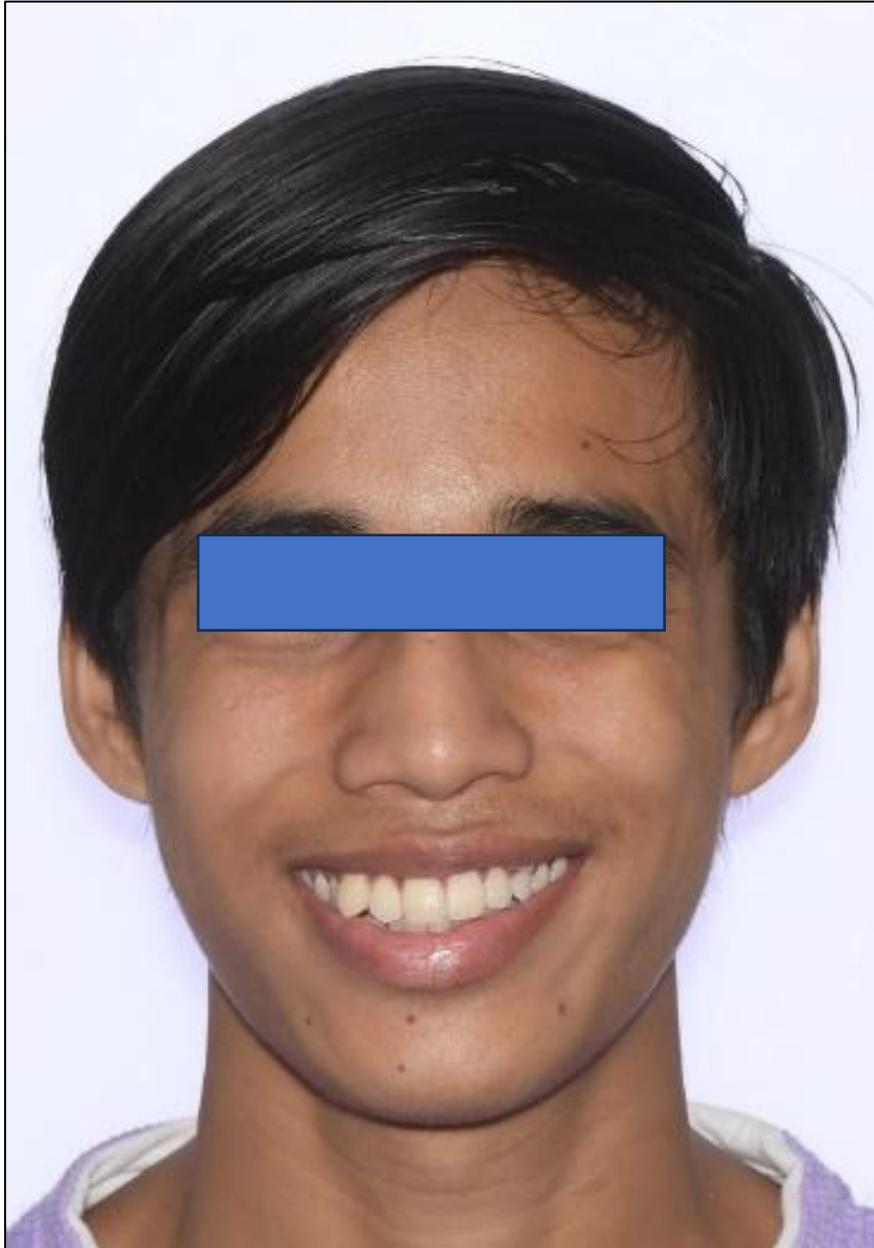

POST-TREATMENT



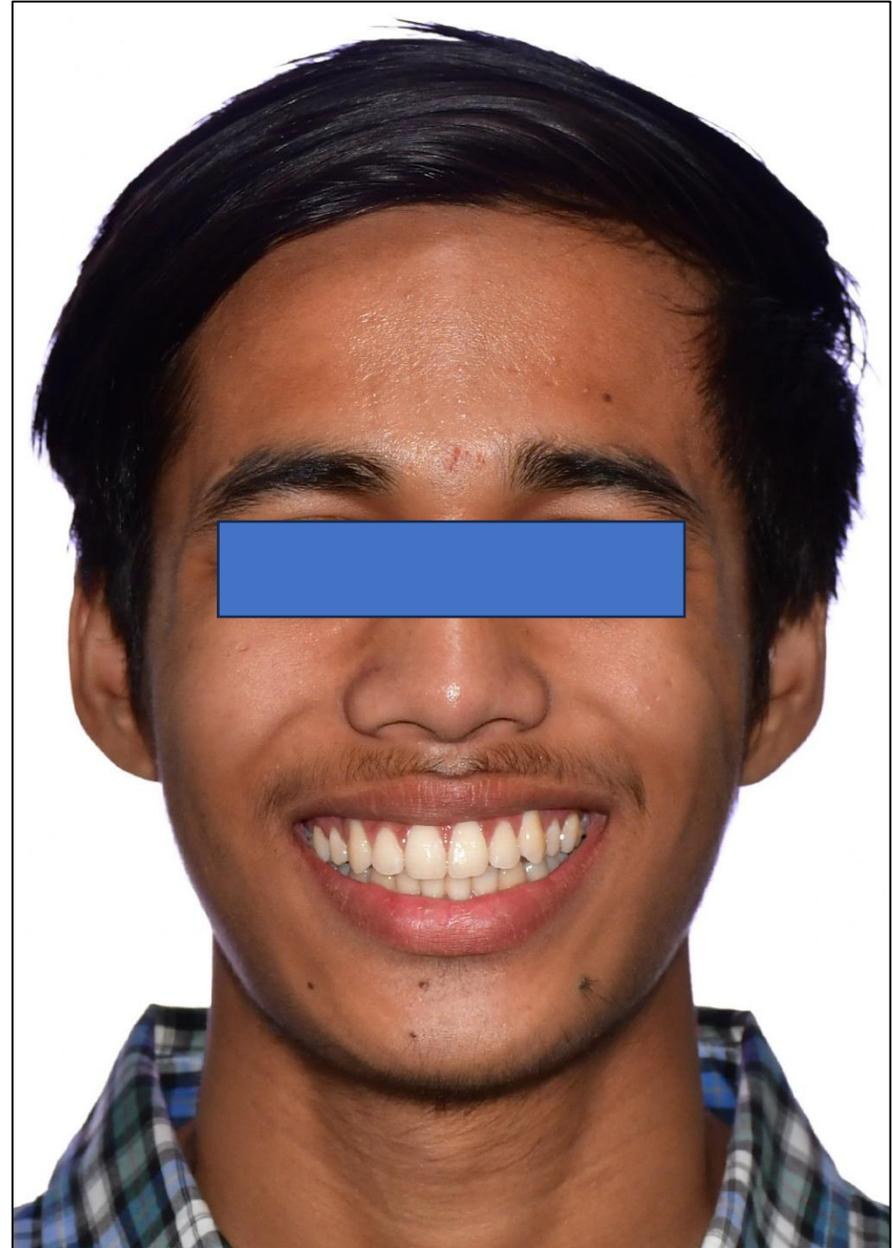

Pre-treatment



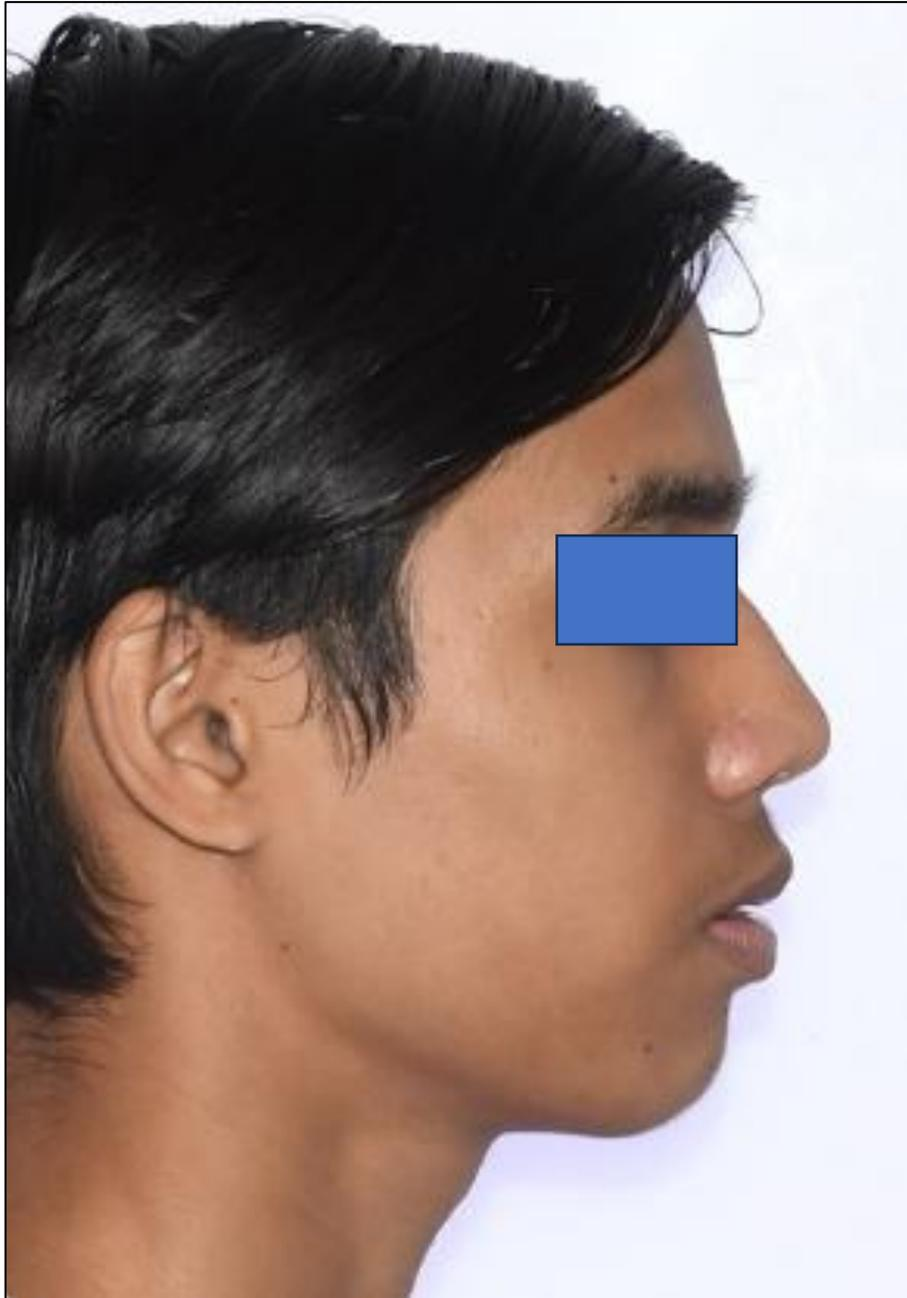

POST-TREATMENT



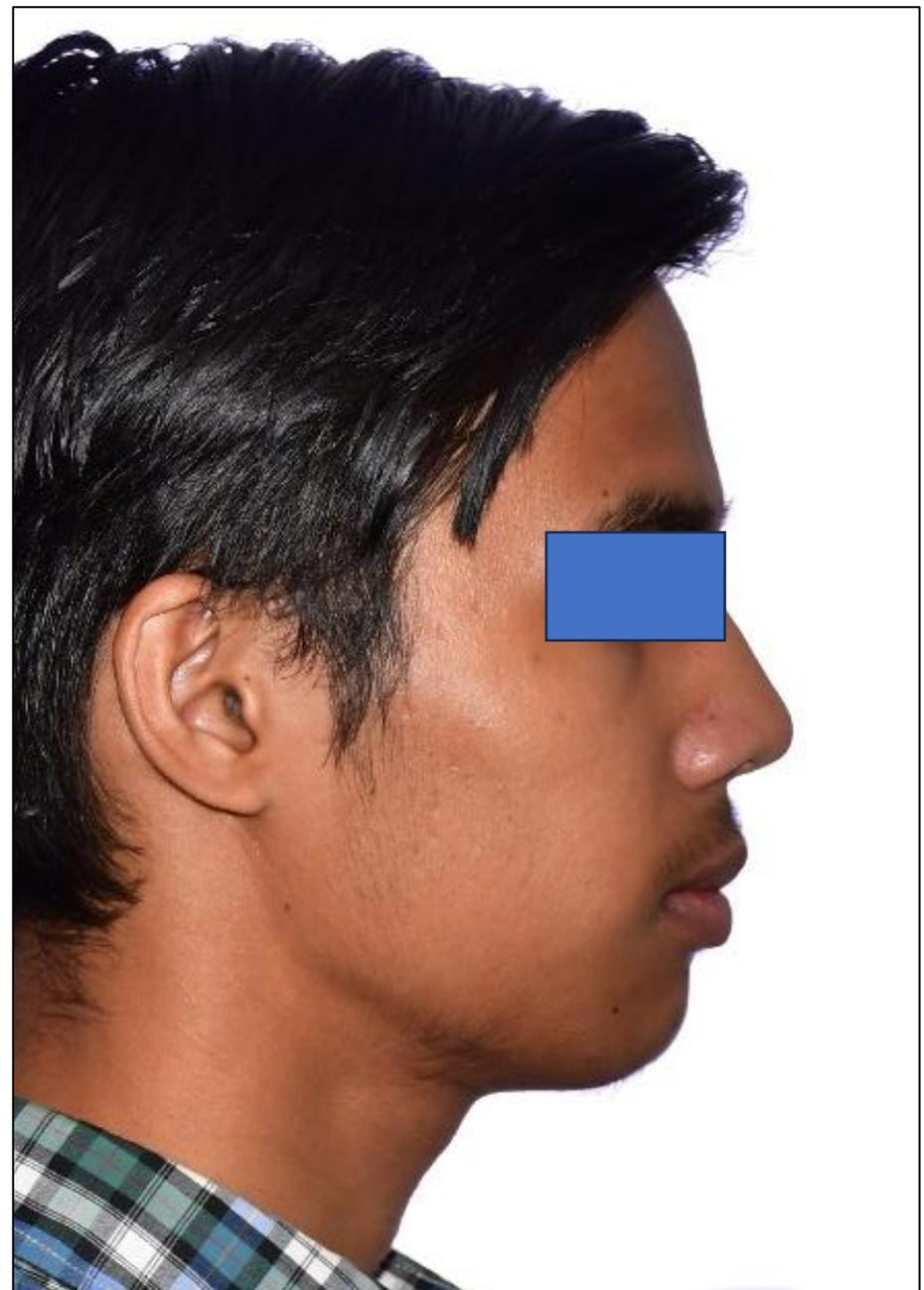

Jaspreet Kaur

21/F

c/o forwardly placed upper front teeth

Pre-treatment



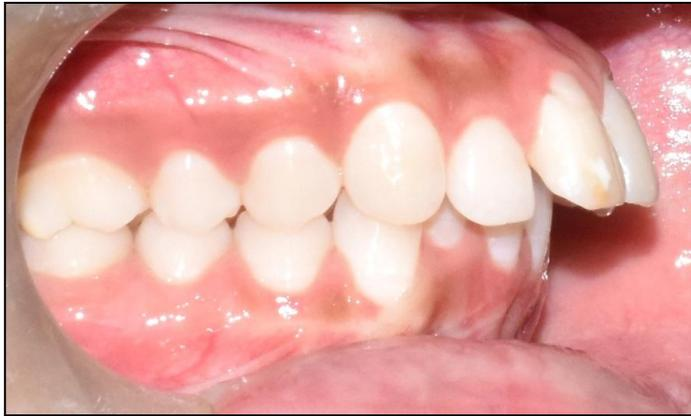

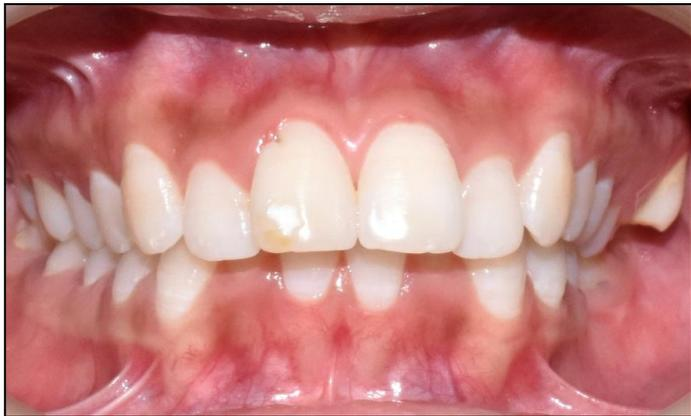

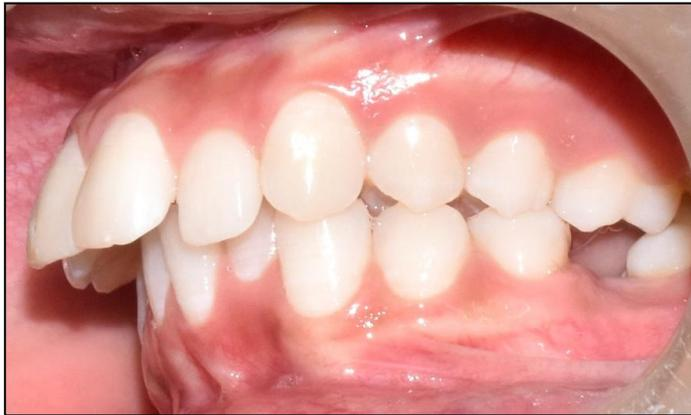

Stage



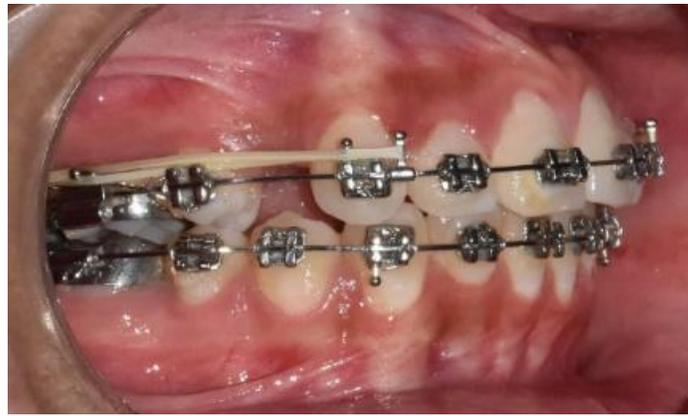

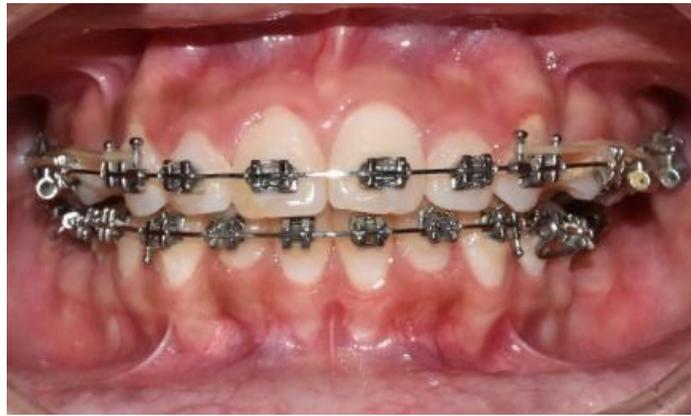

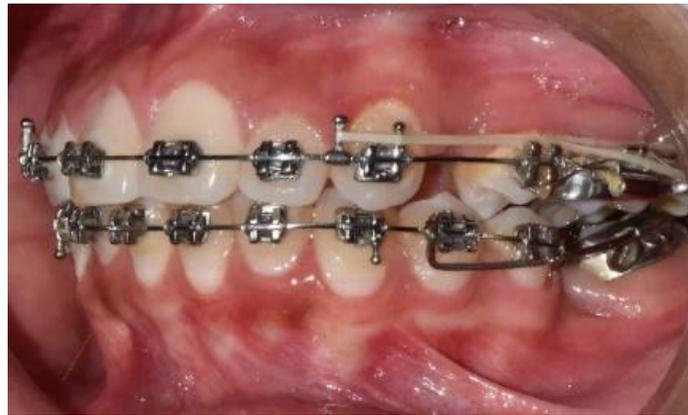

Post-treatment



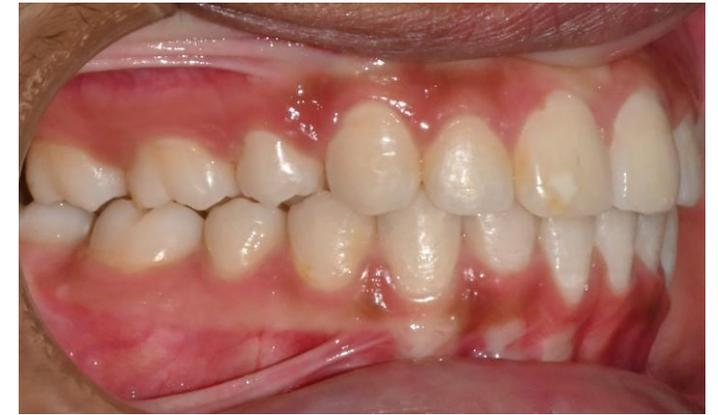

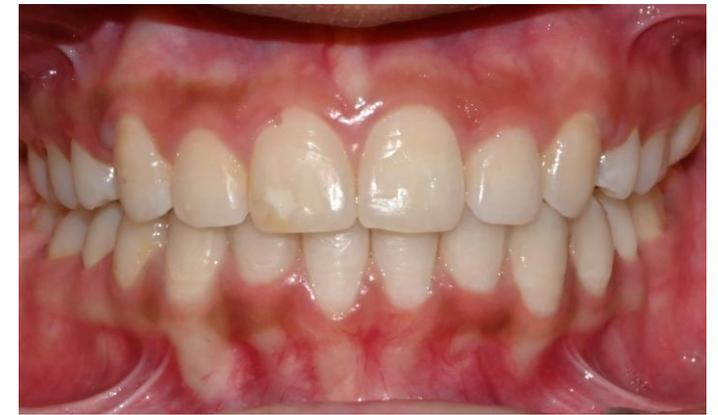

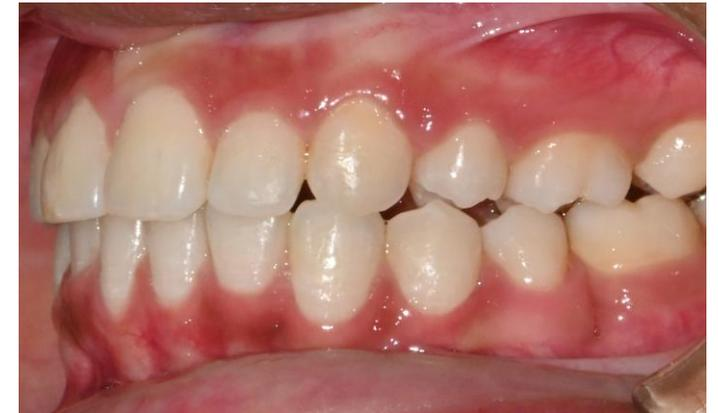

Pre-treatment

Stage

Post-treatment



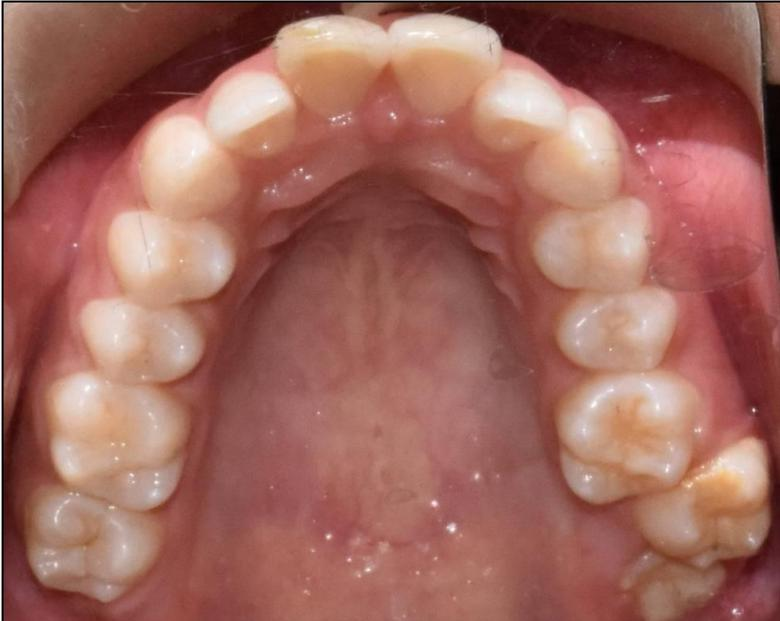

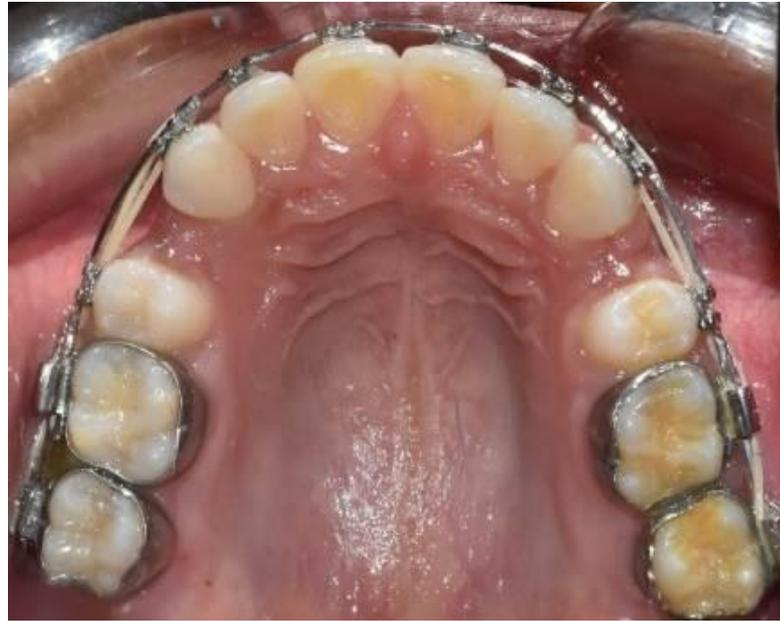

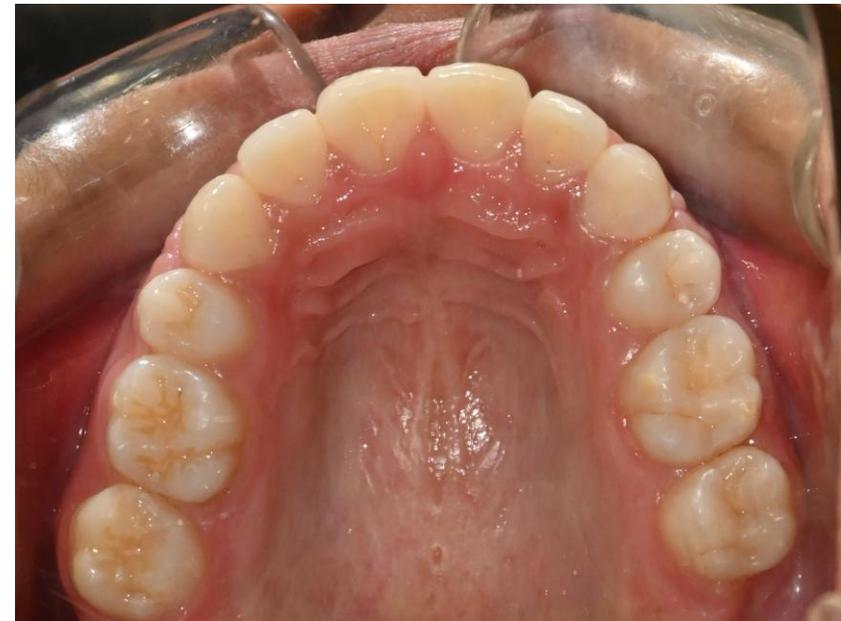

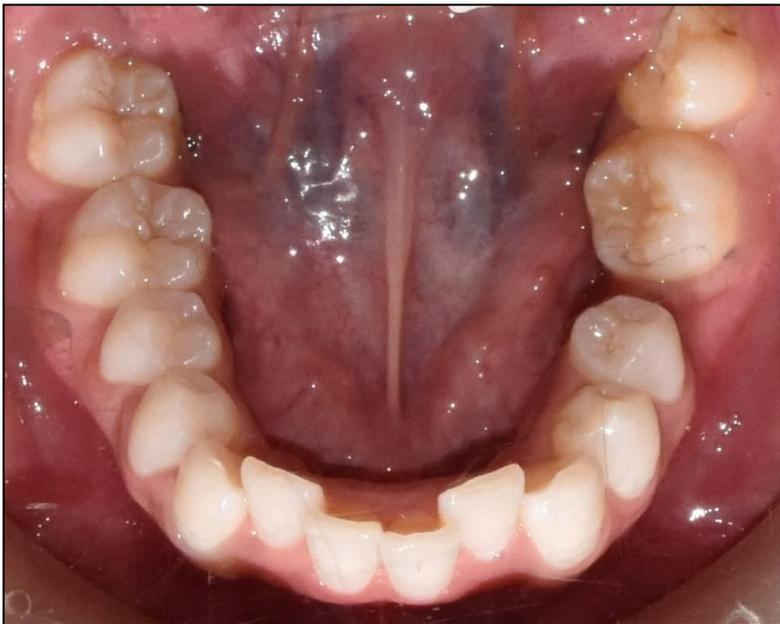

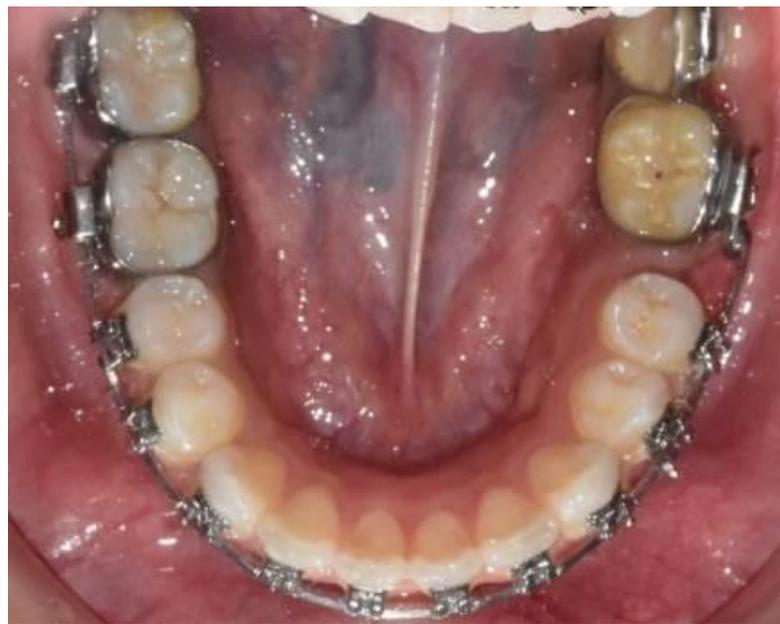

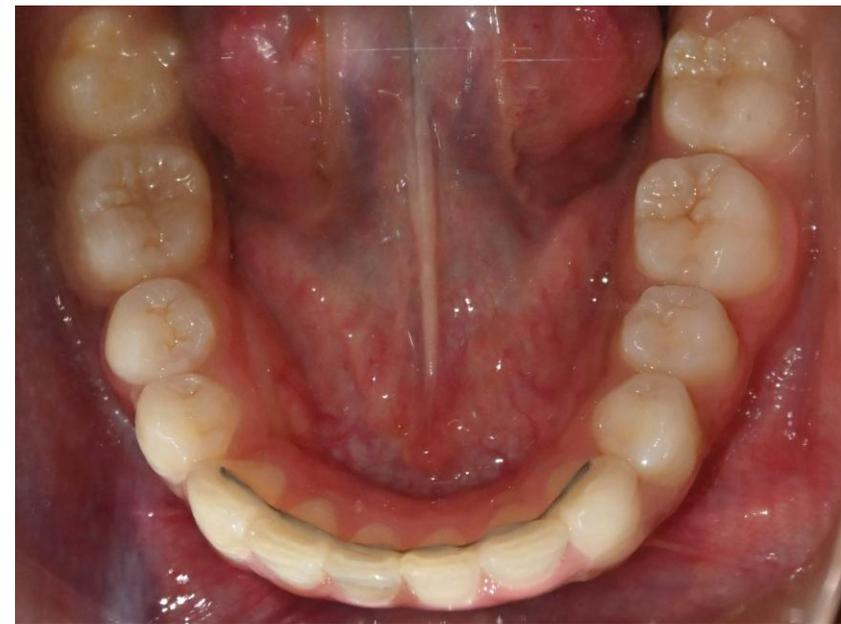

Pre-treatment



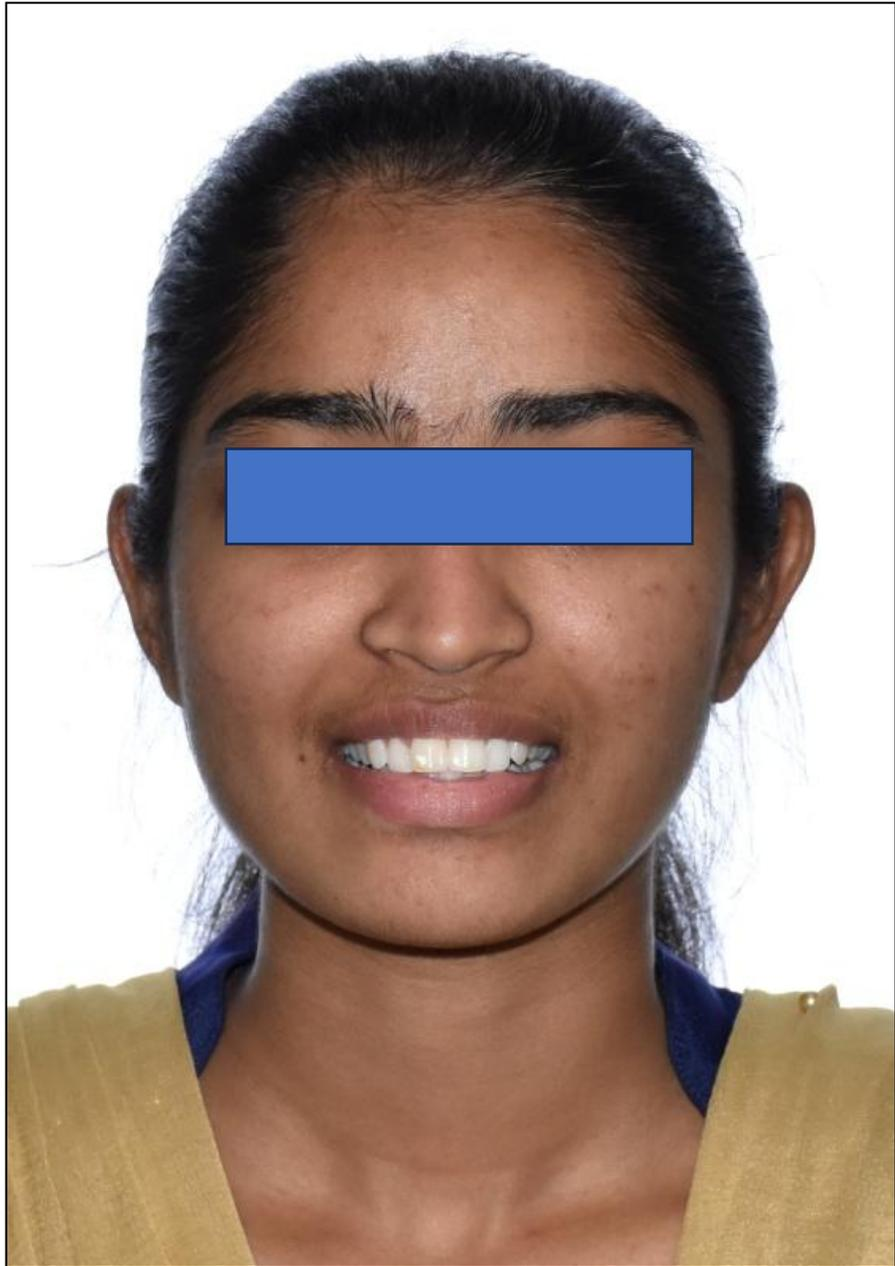

Post-treatment



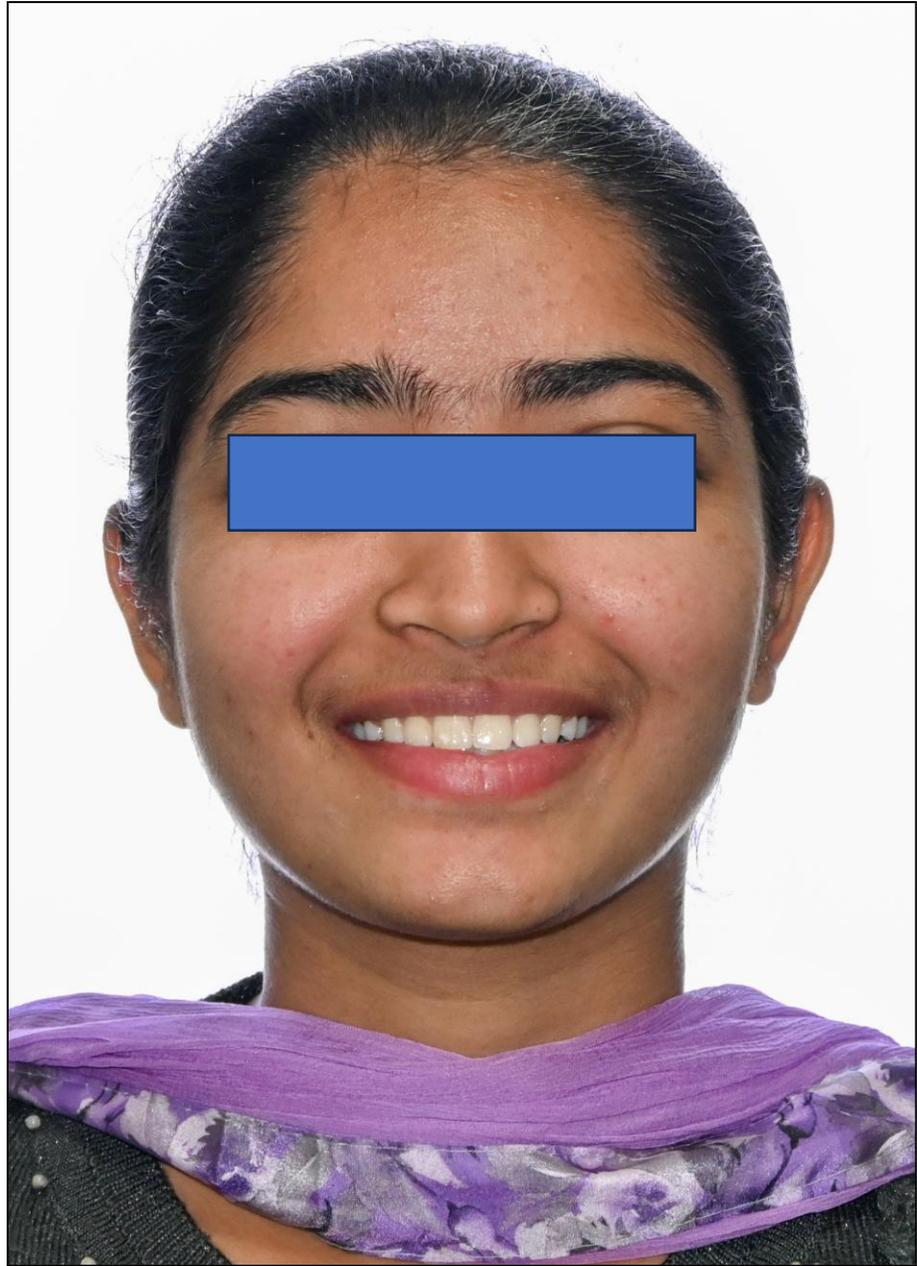

Pre-treatment



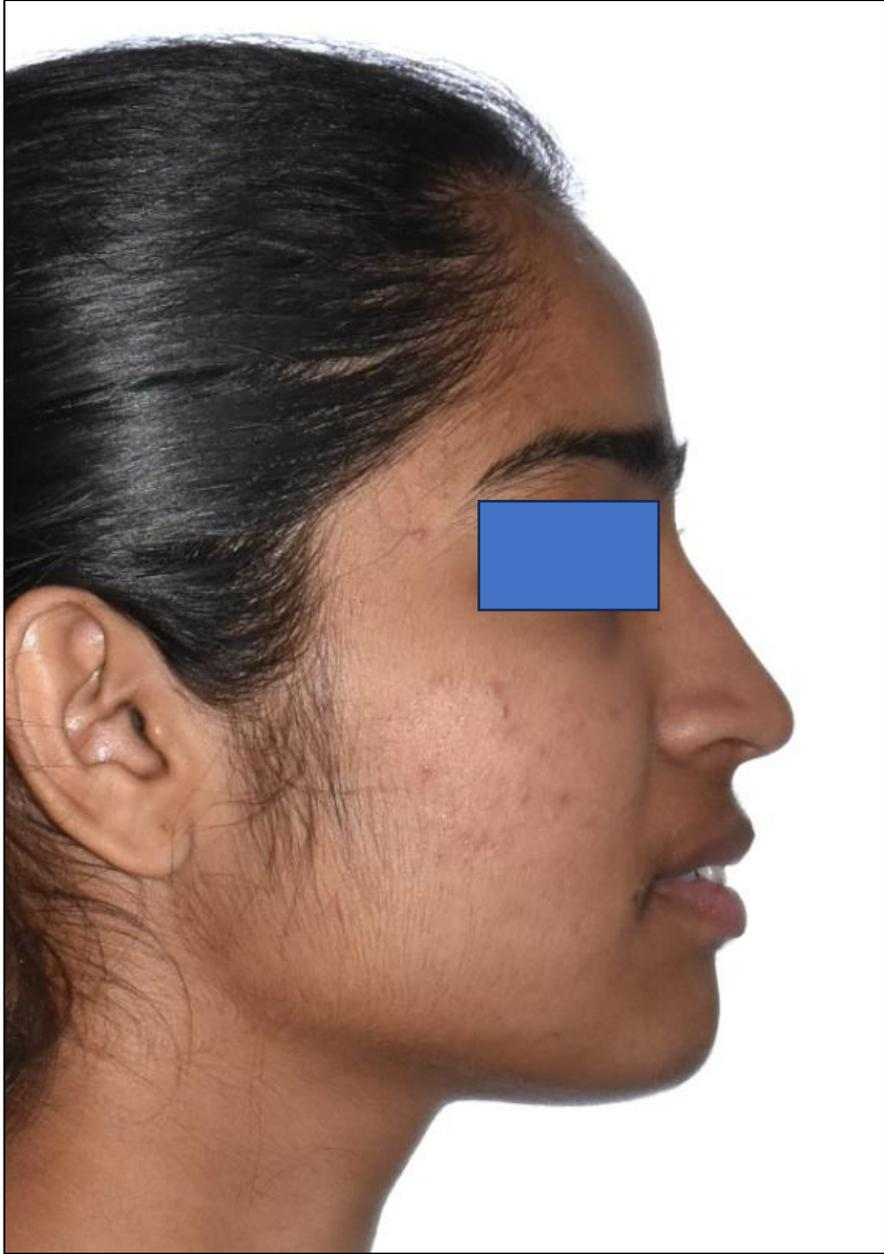

Post-treatment



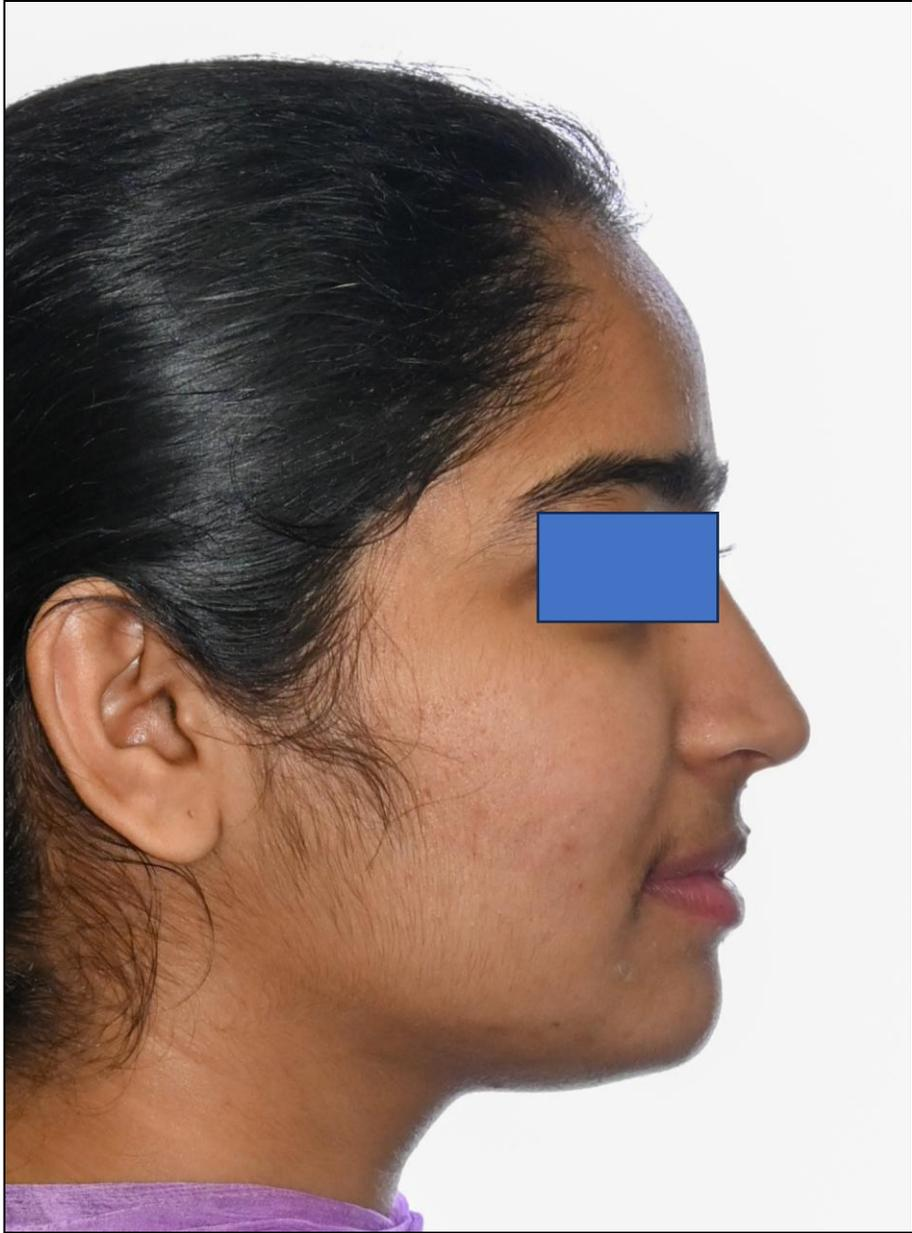

Raj Mateta

20/F

c/o irregularly placed teeth

Pre-treatment



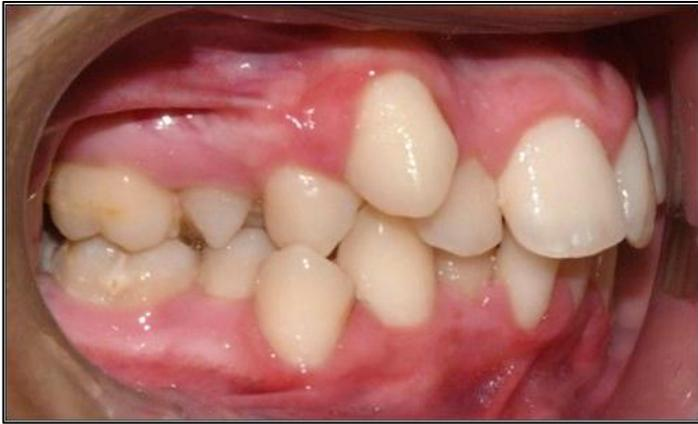

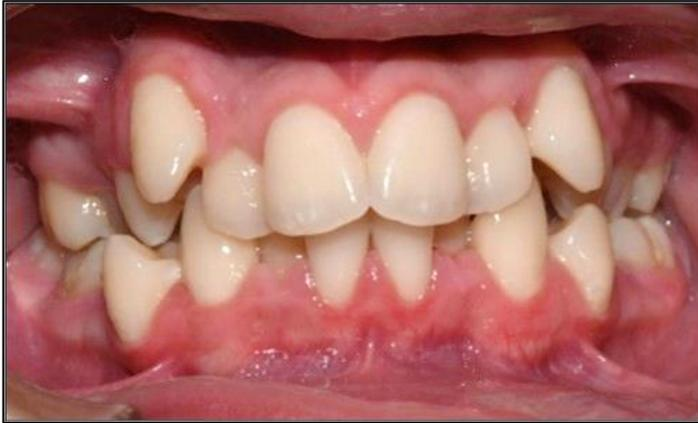

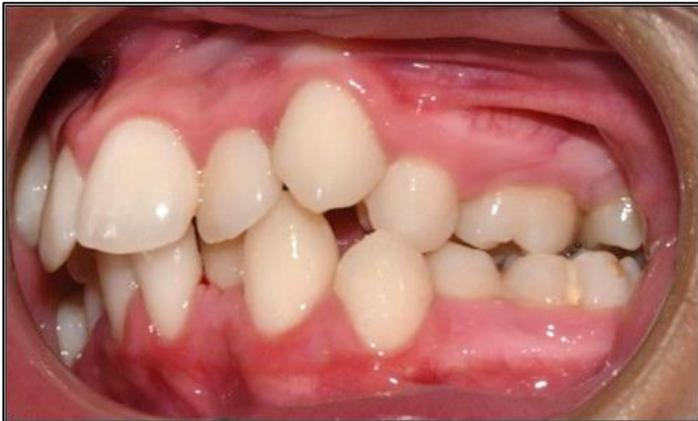

Stage



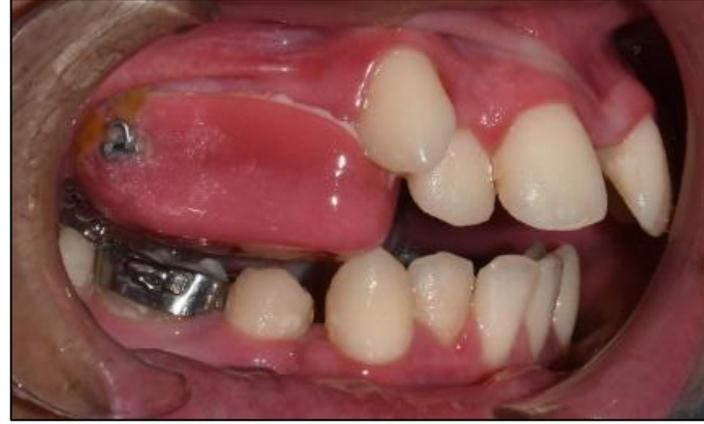

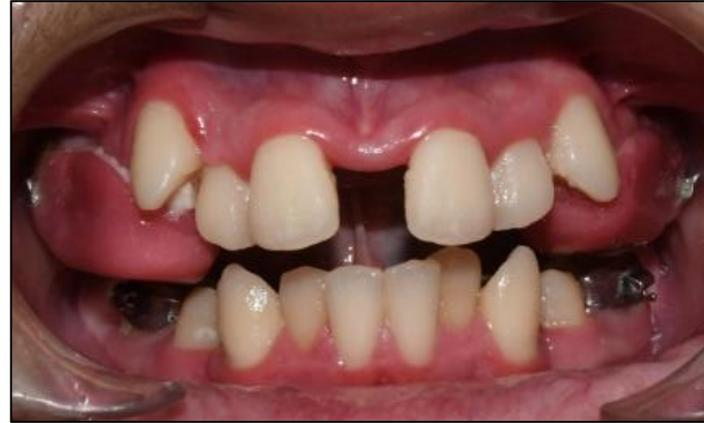

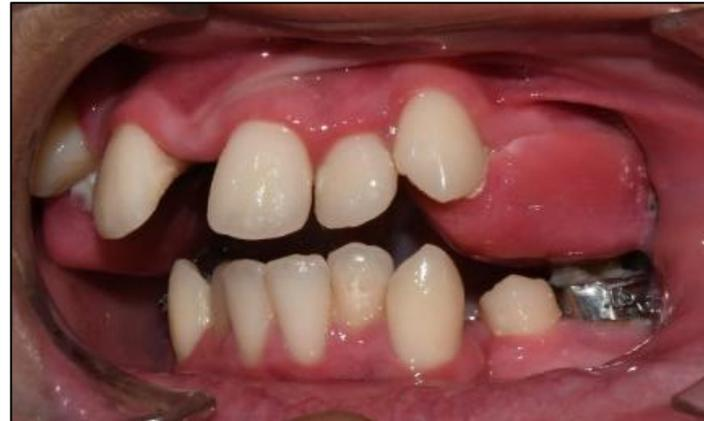

Post-treatment



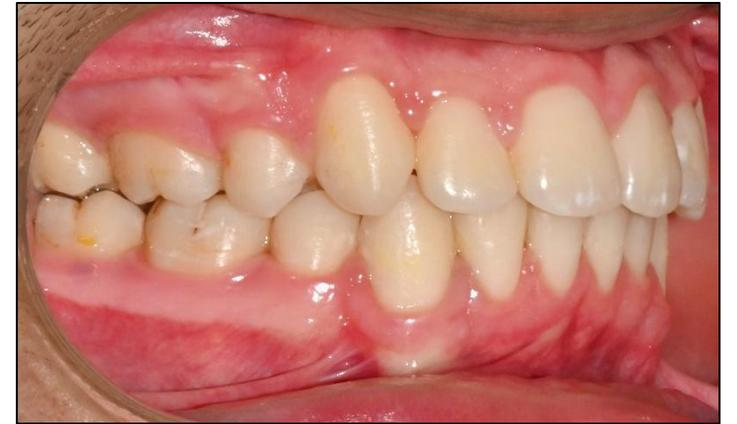

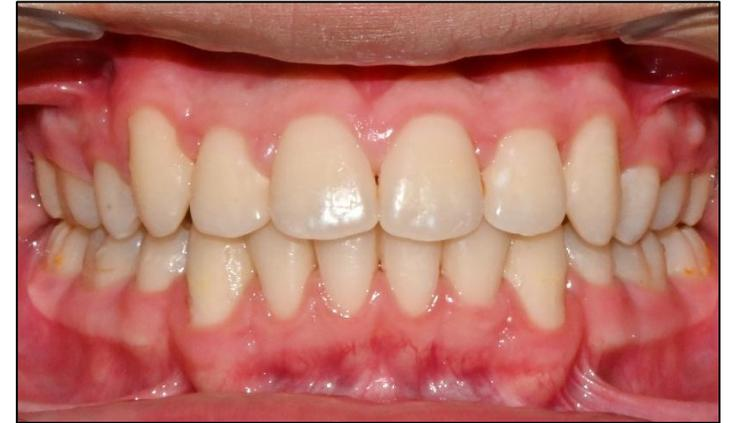

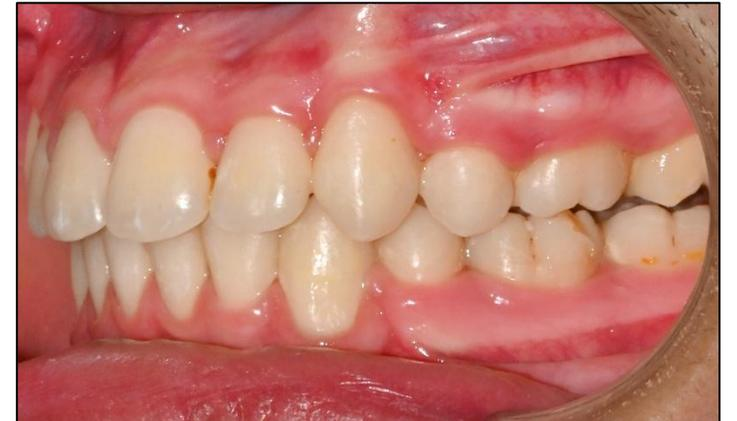

Pre-treatment



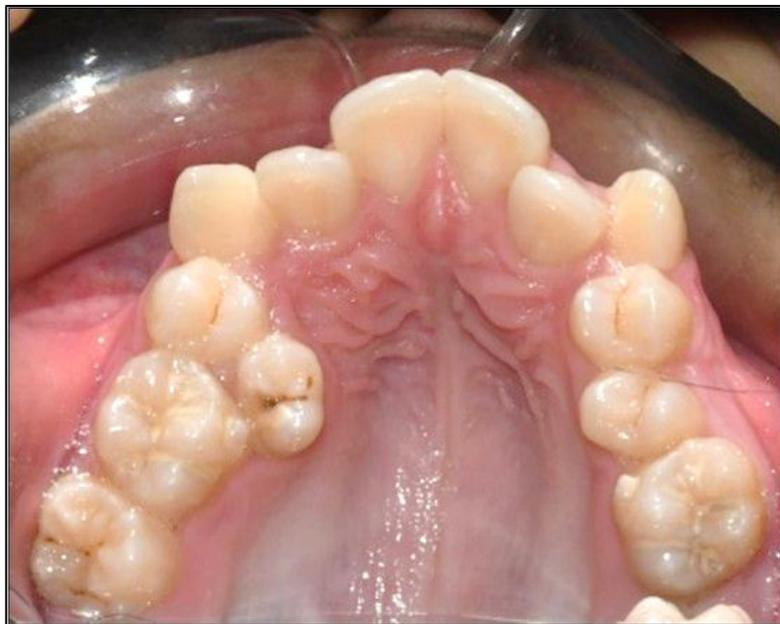

Stage



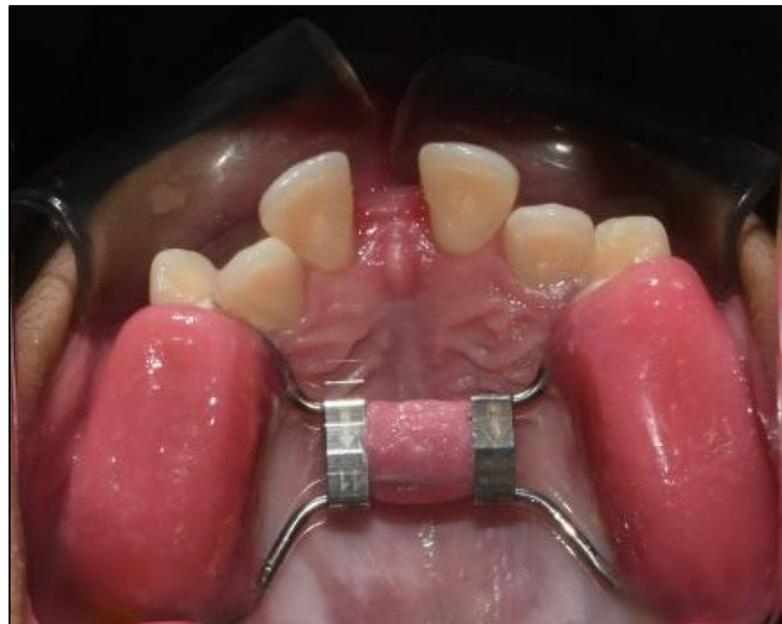

Post-treatment



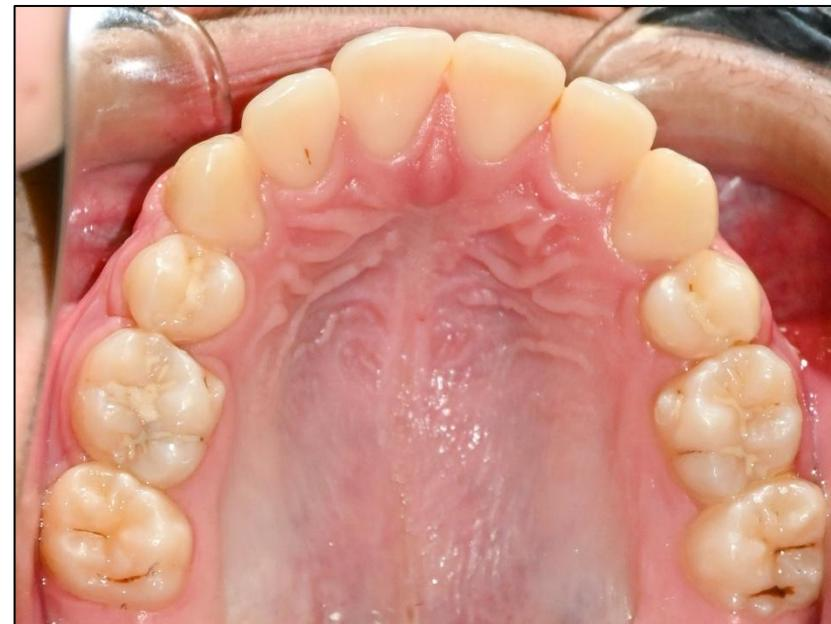

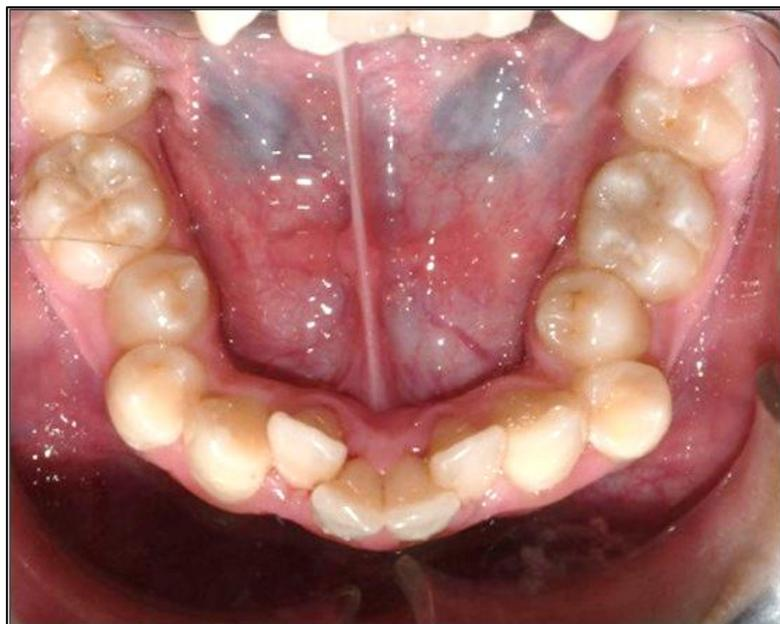

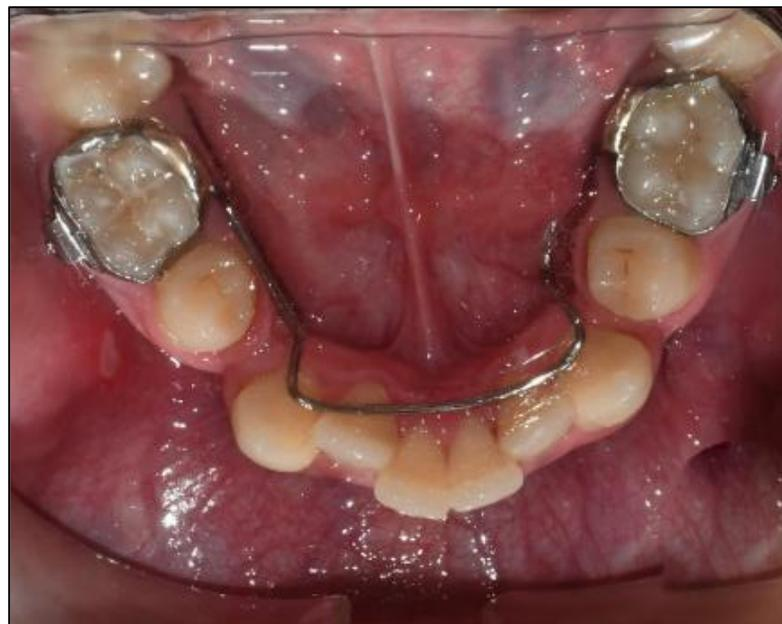

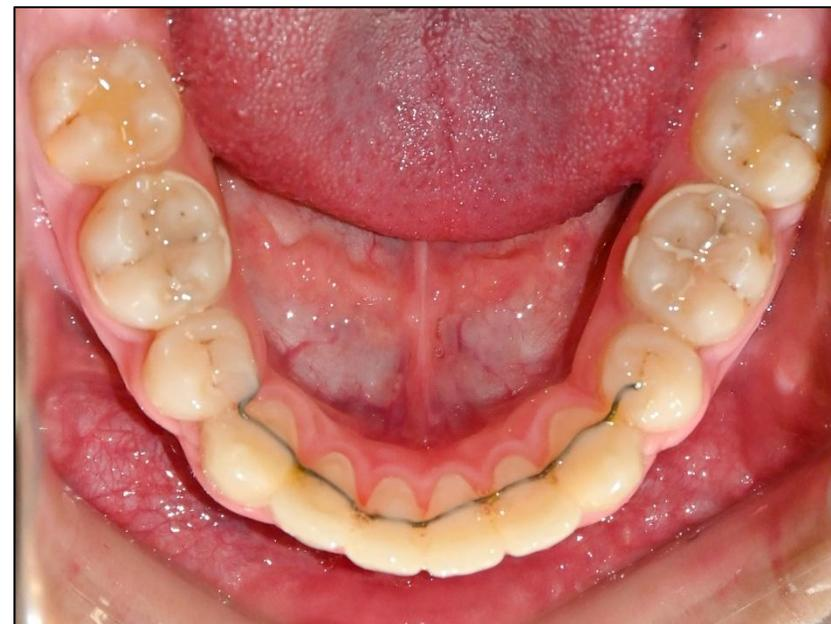

Pre-treatment



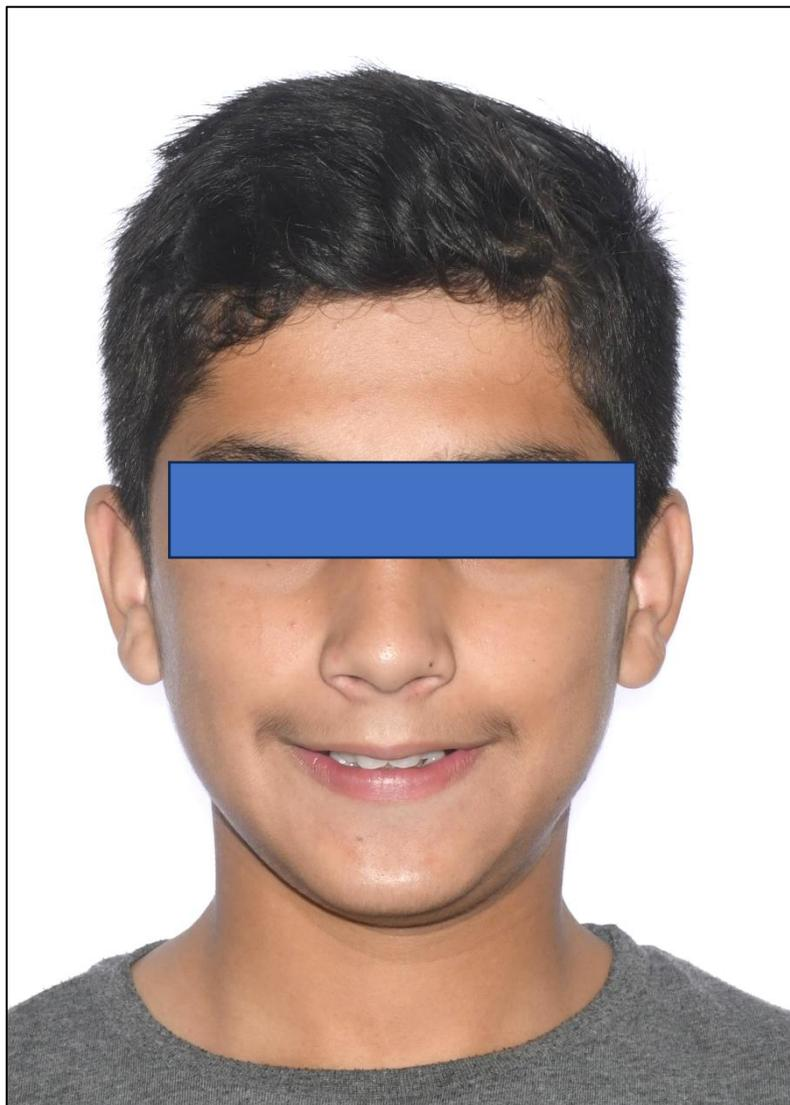

Post-treatment



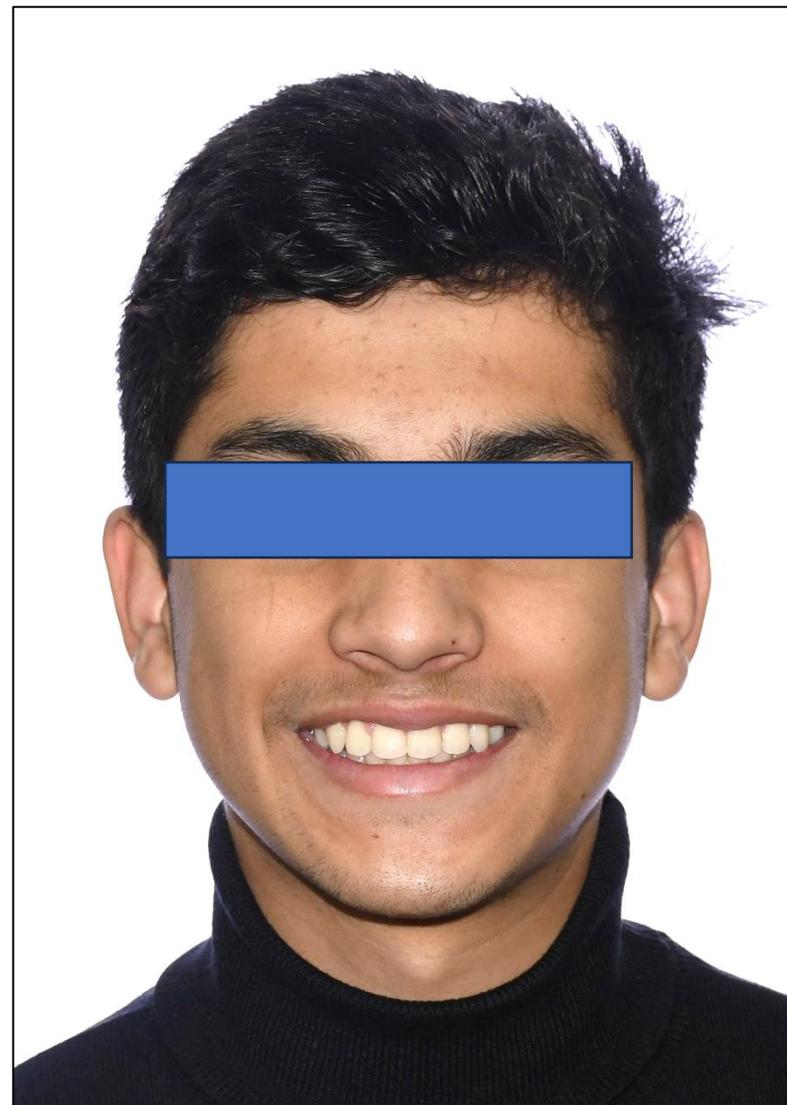

Pre-treatment



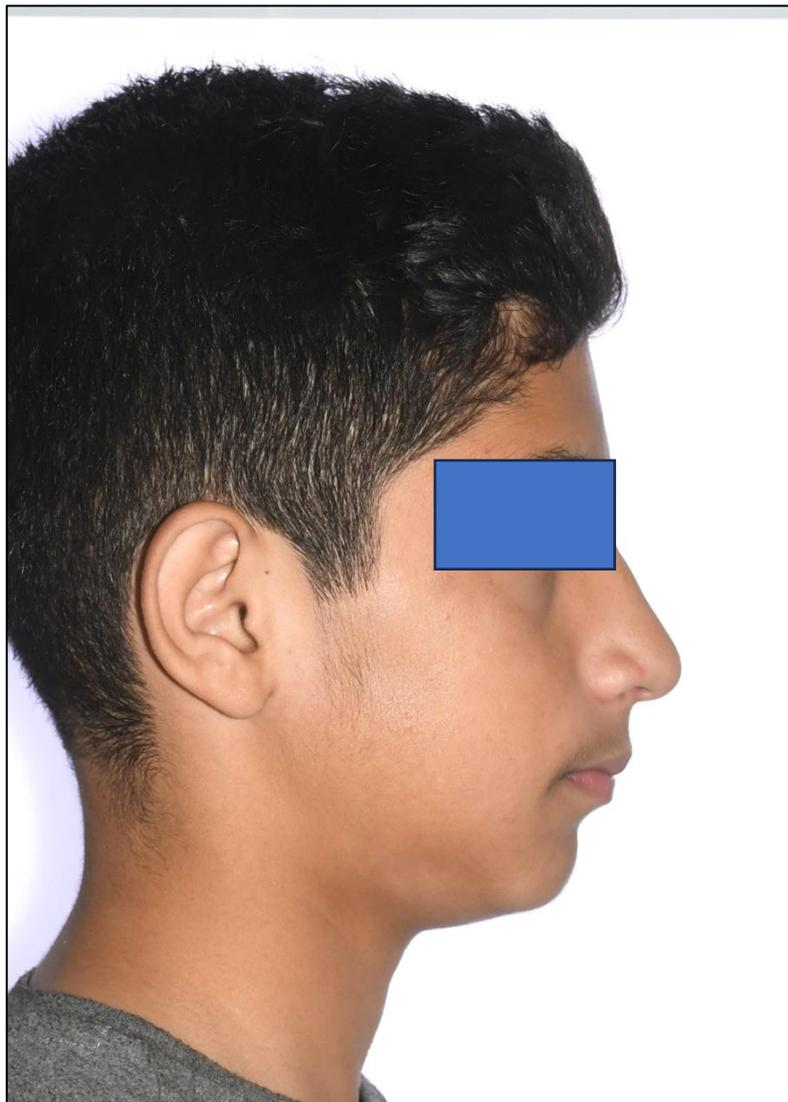

Post-treatment



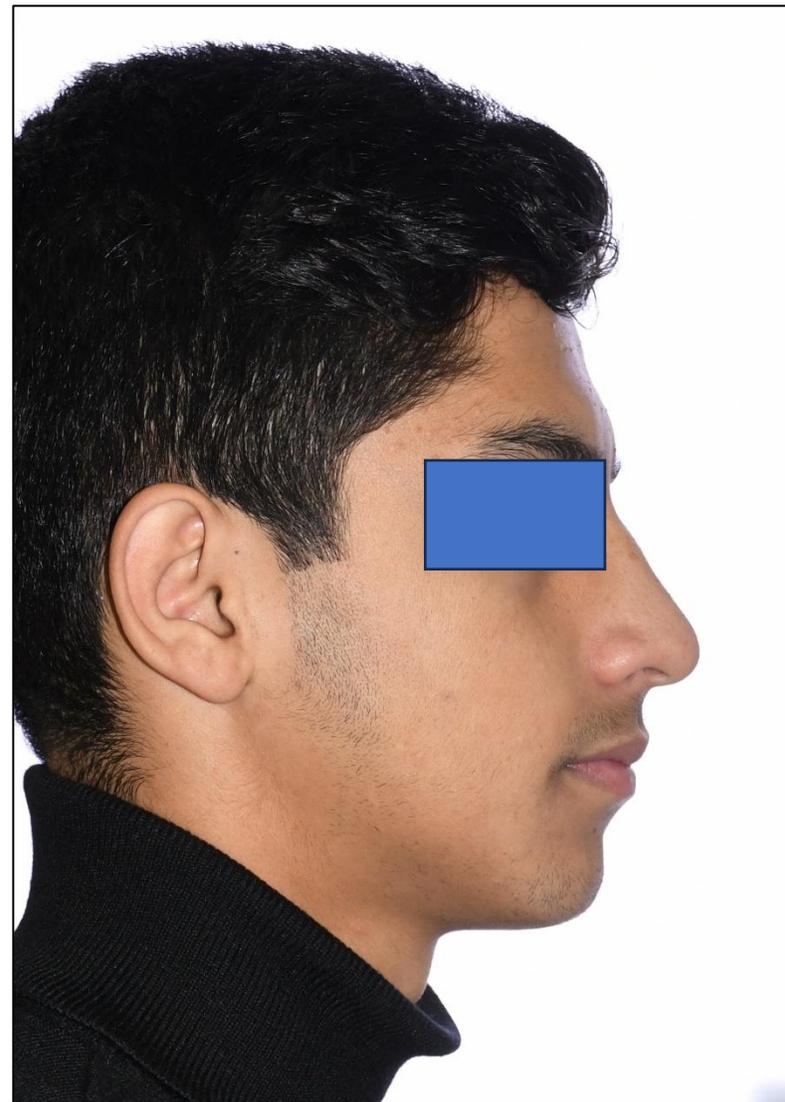

Gurman Kaur

12/F

c/o backwardly placed lower jaw

PRE-TREATMENT



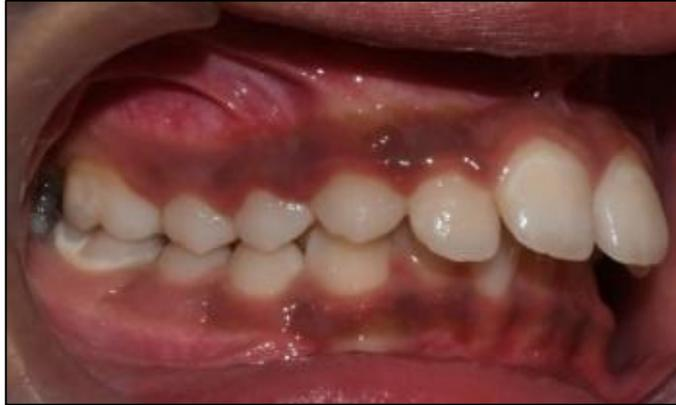

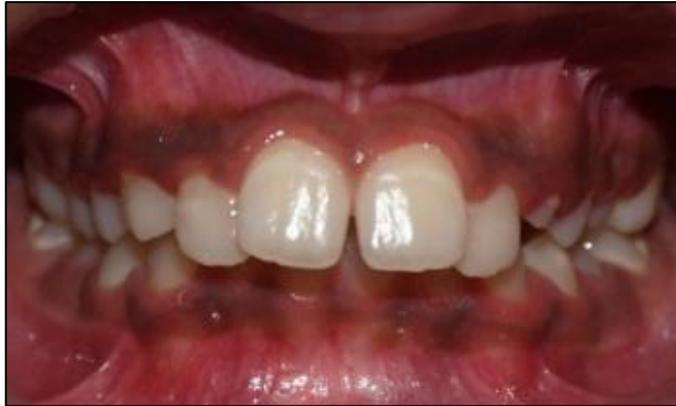

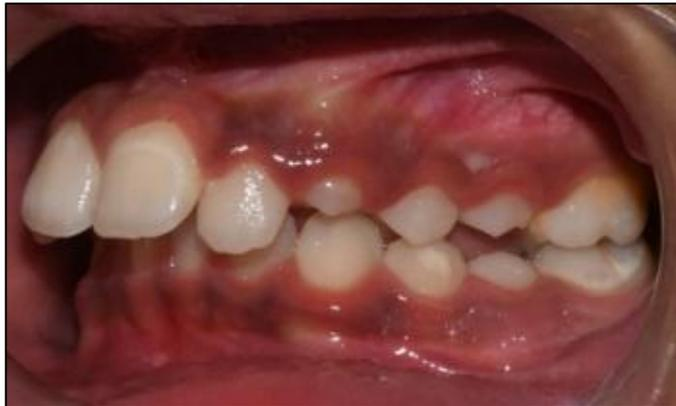

Stage



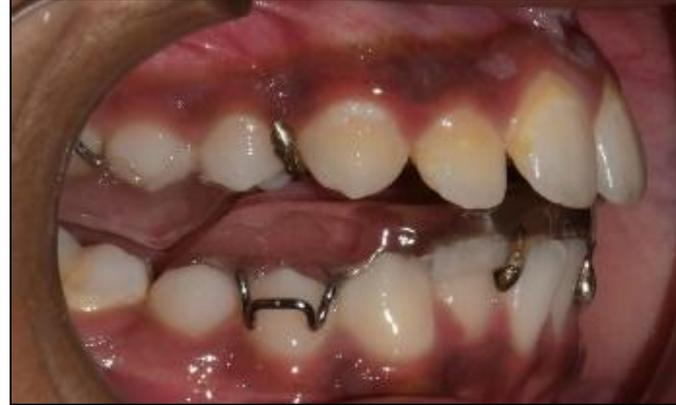

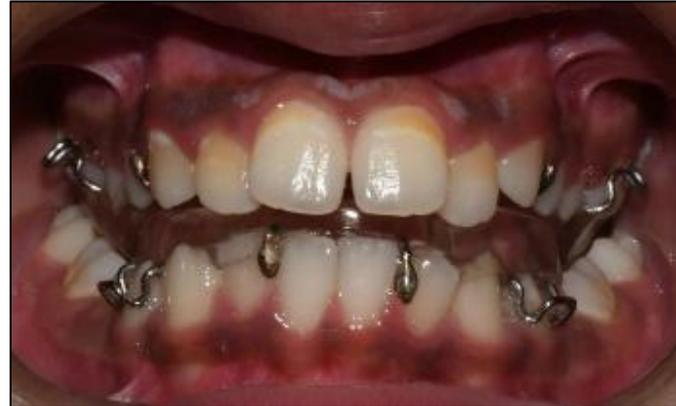

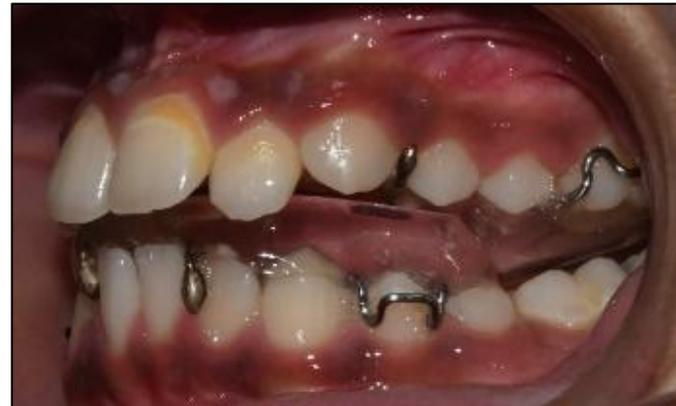

POST-TREATMENT



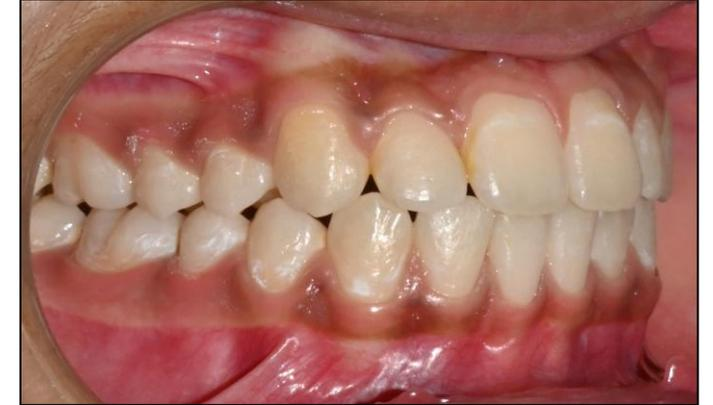

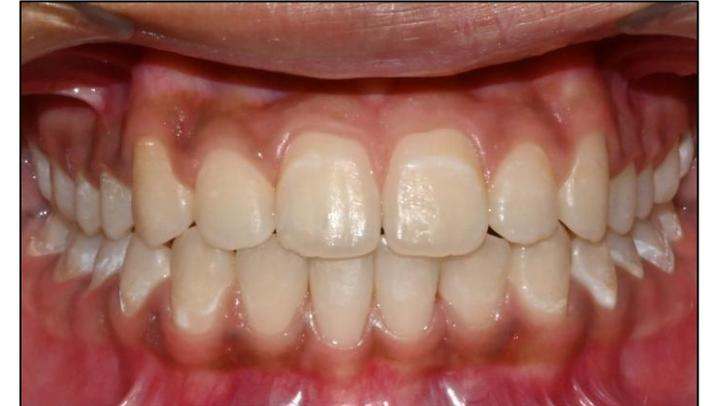

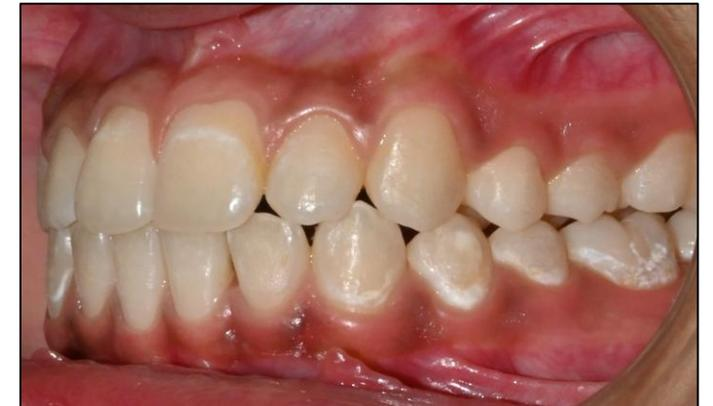

PRE-TREATMENT

Stage

POST-TREATMENT



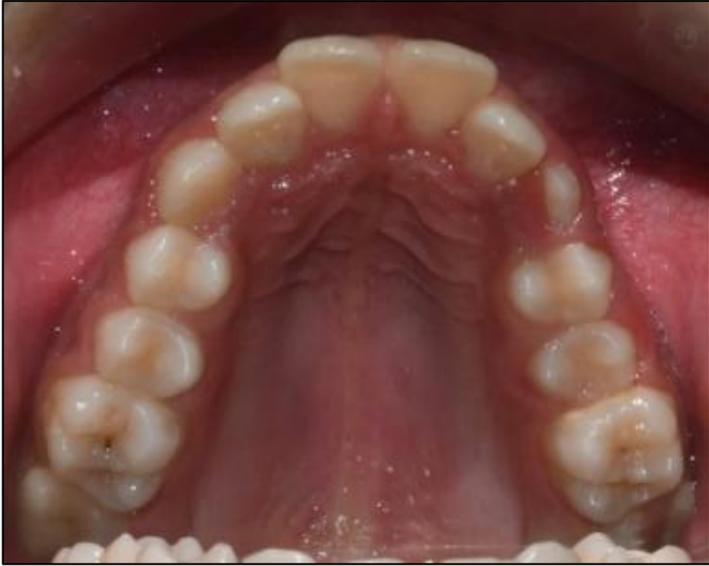

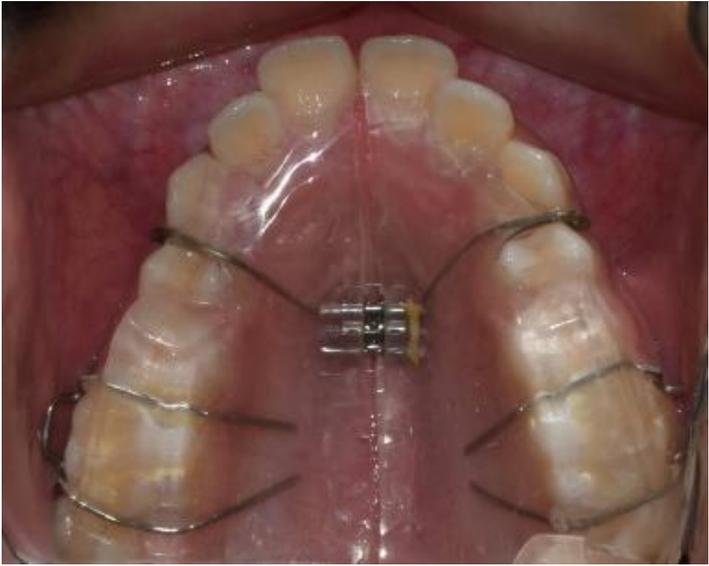

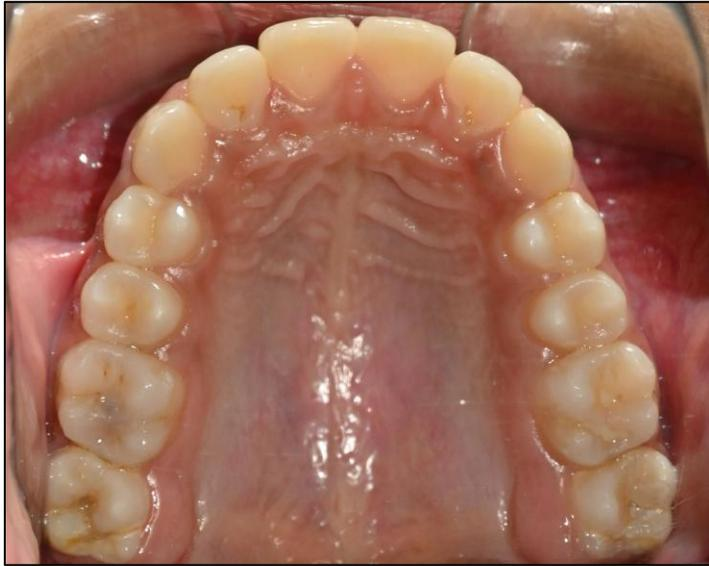

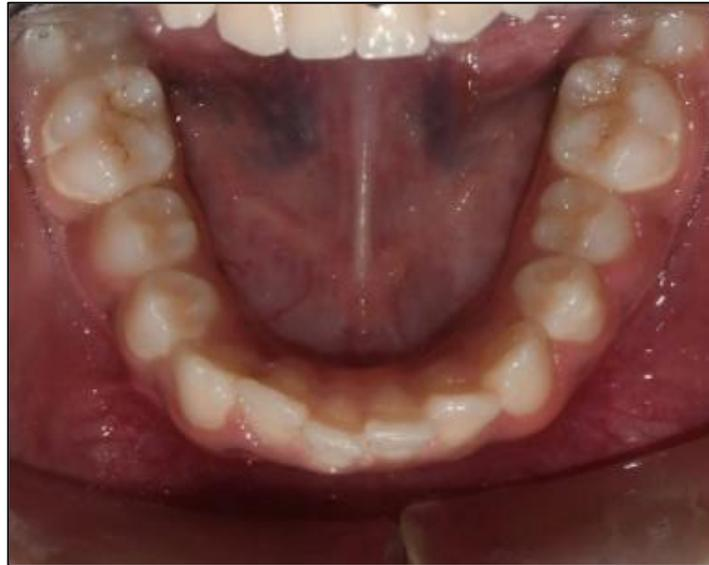

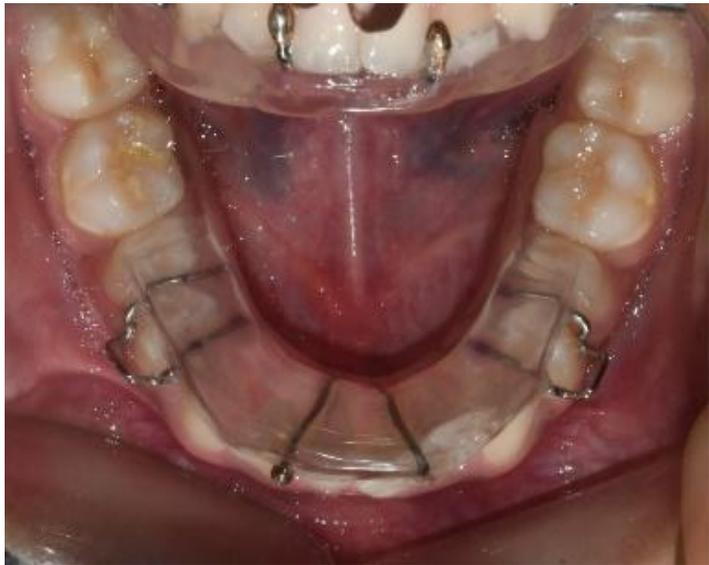

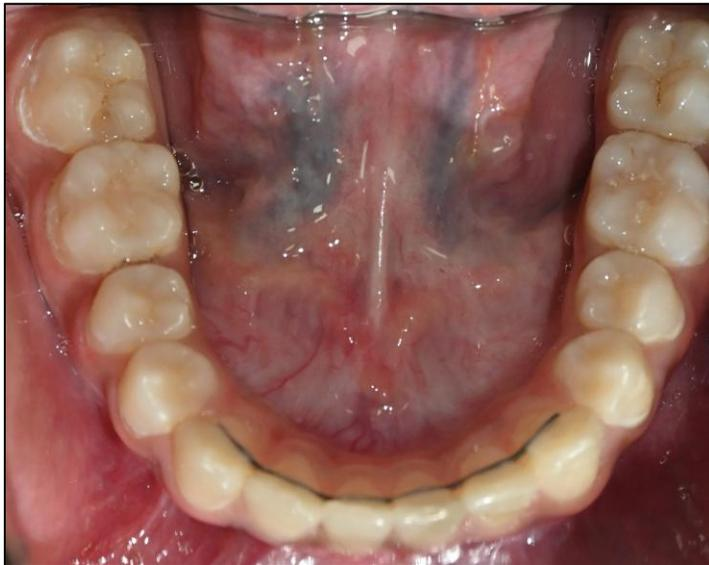

PRE-TREATMENT



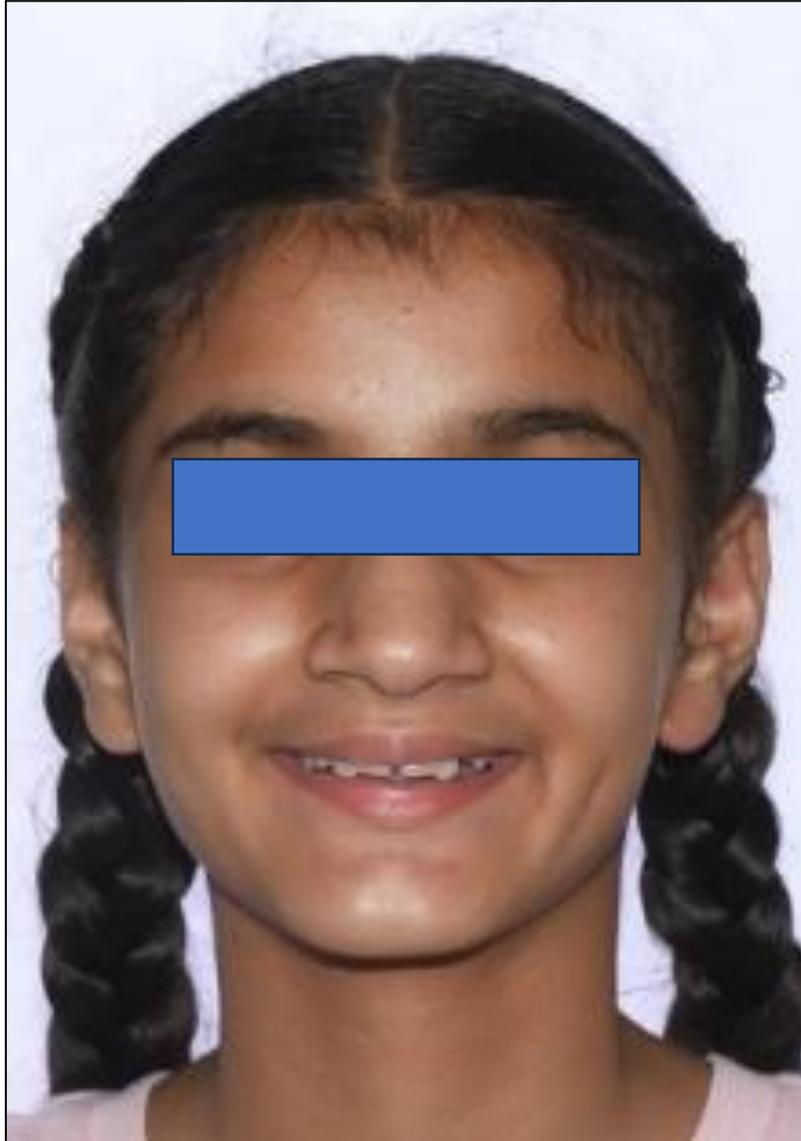

POST-TREATMENT



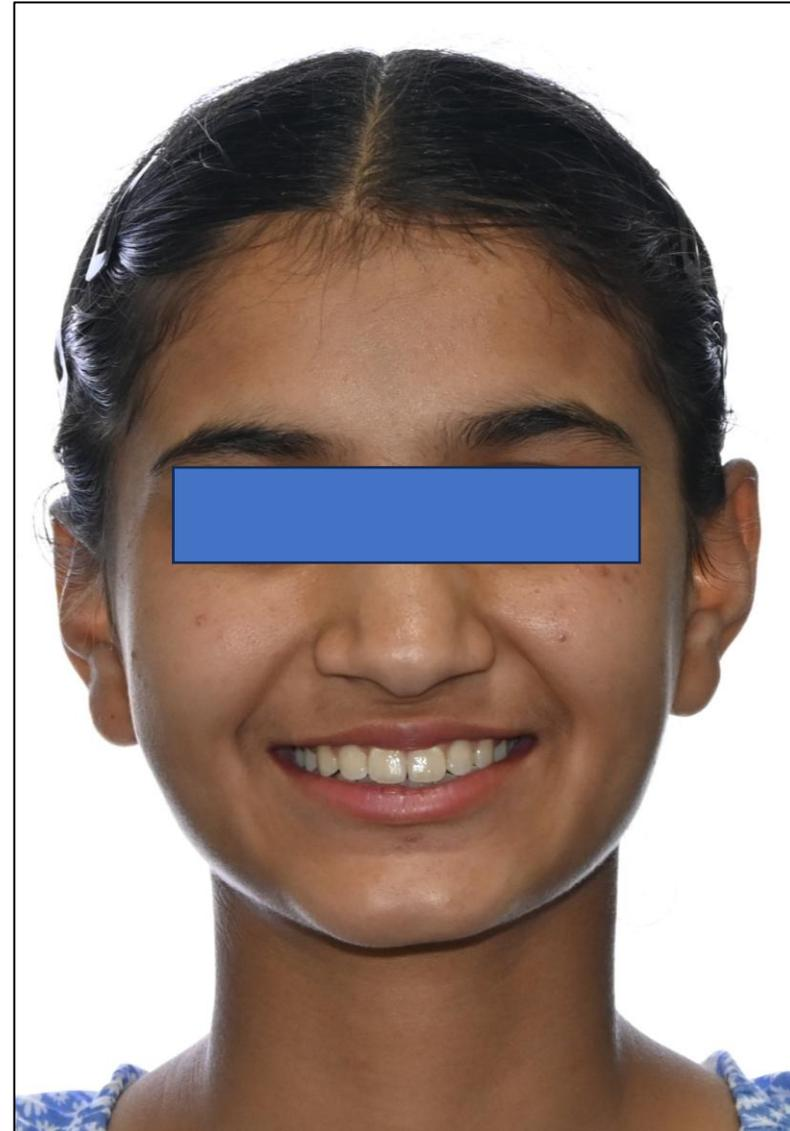

PRE-TREATMENT



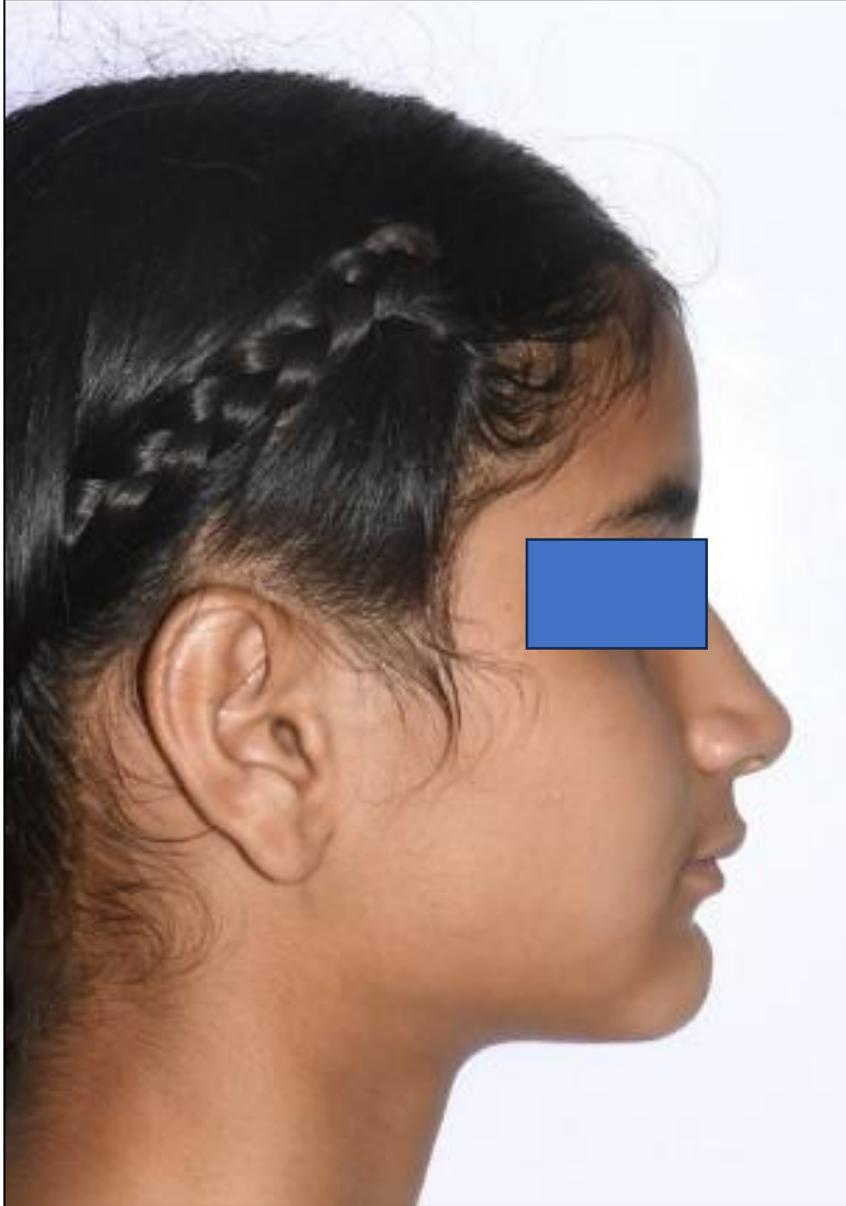

POST-TREATMENT



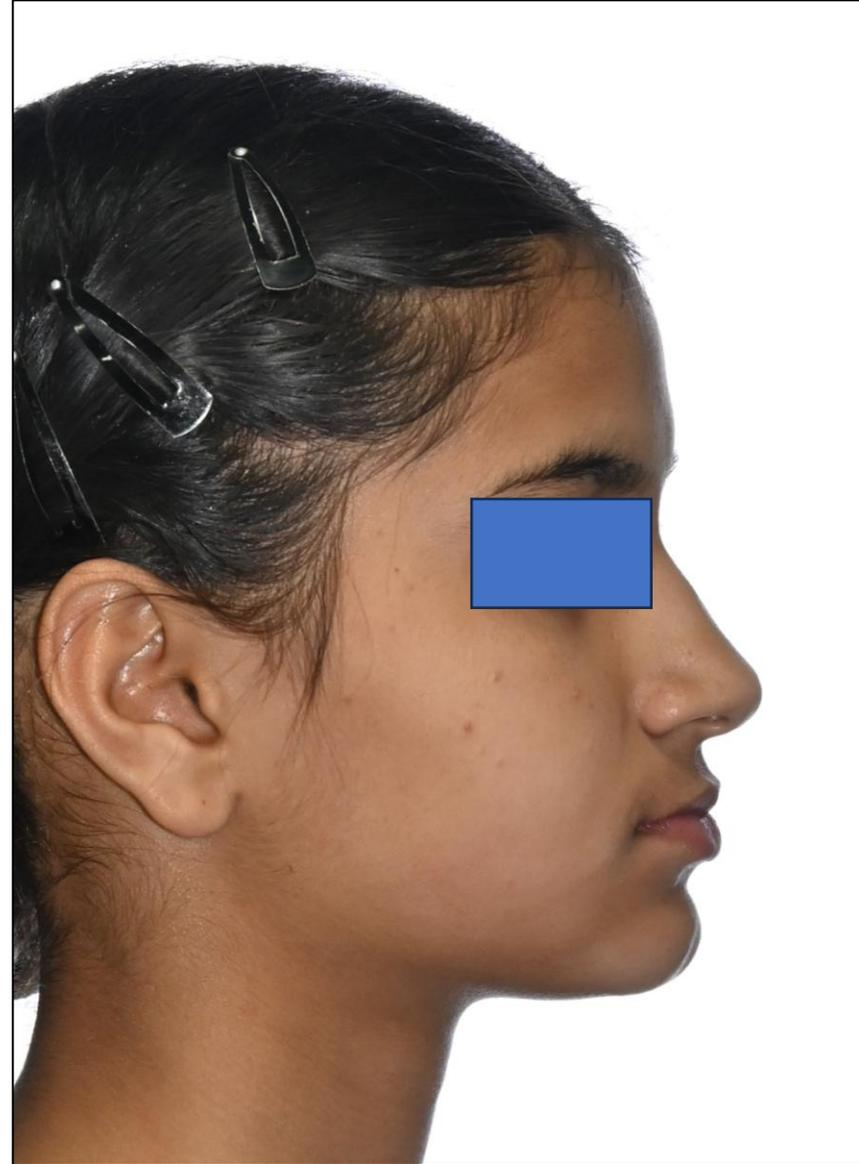

Anjali Kumari

11/F

Backwardly placed upper front teeth

Pre-treatment



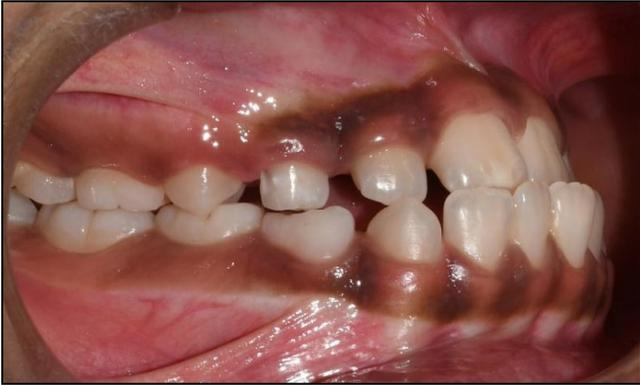

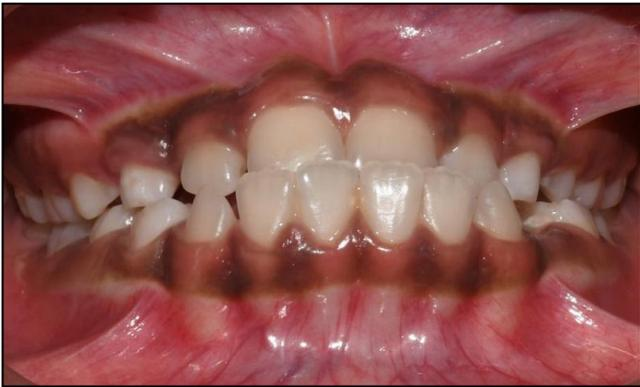

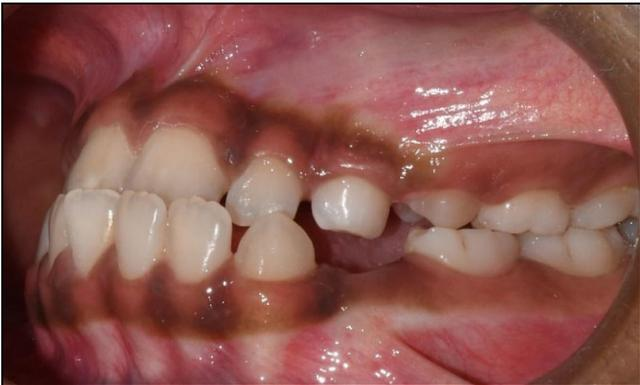

Stage



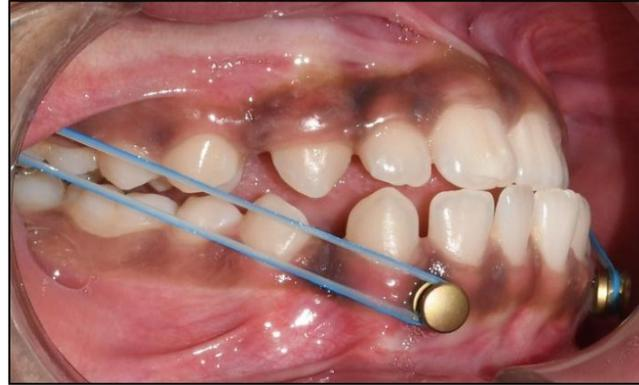

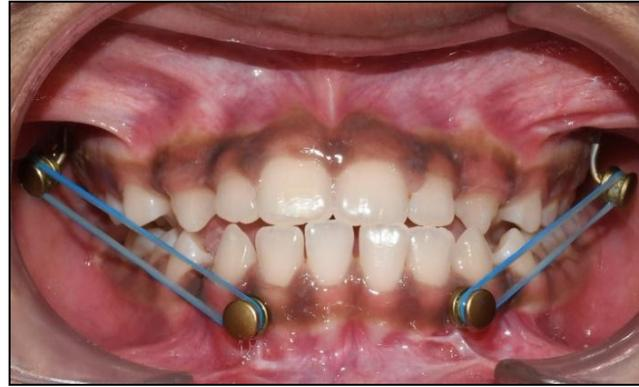

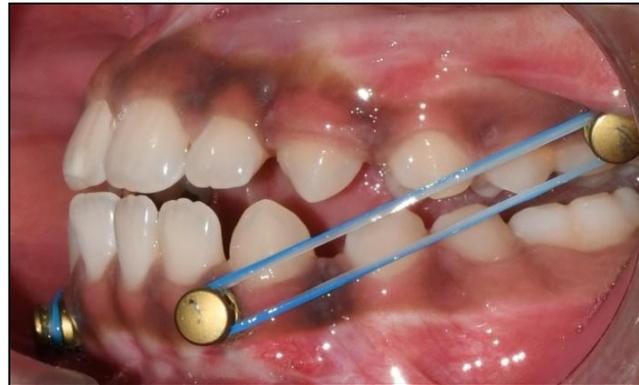

Post-treatment



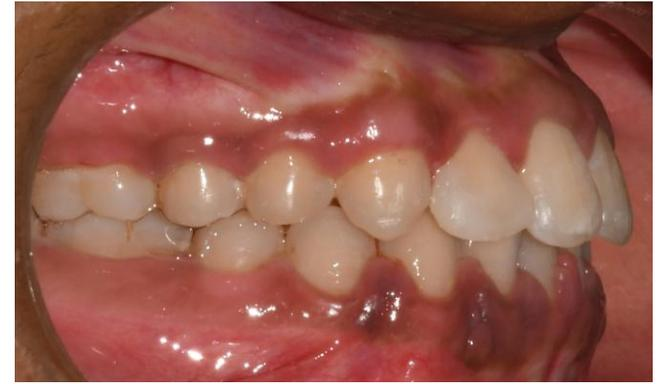

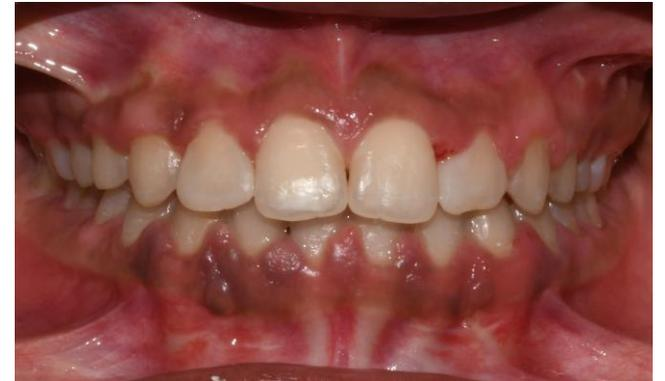

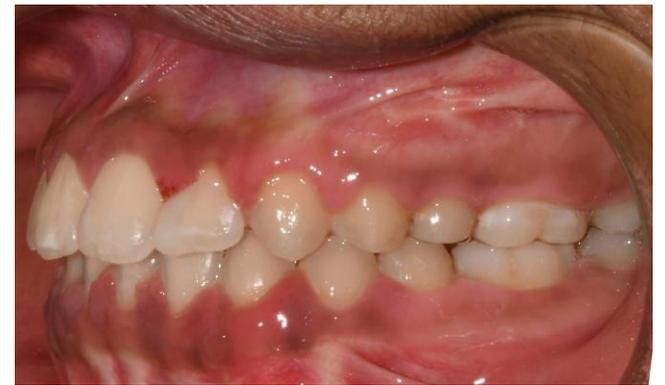

Pre-treatment



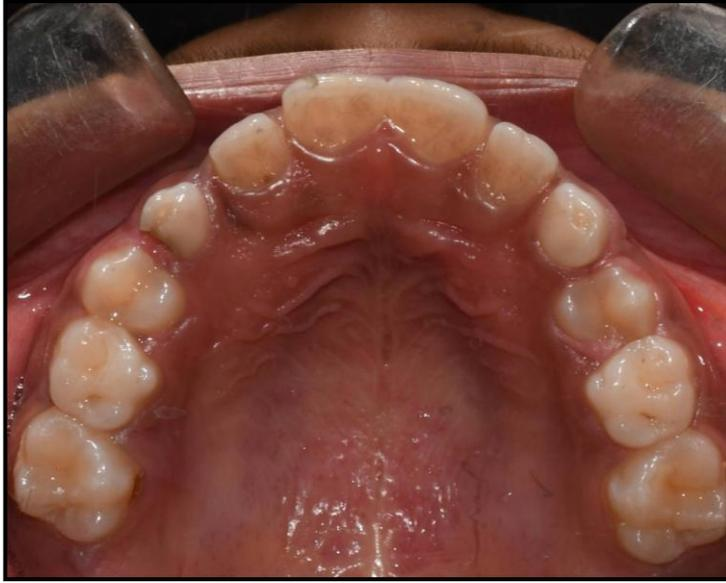

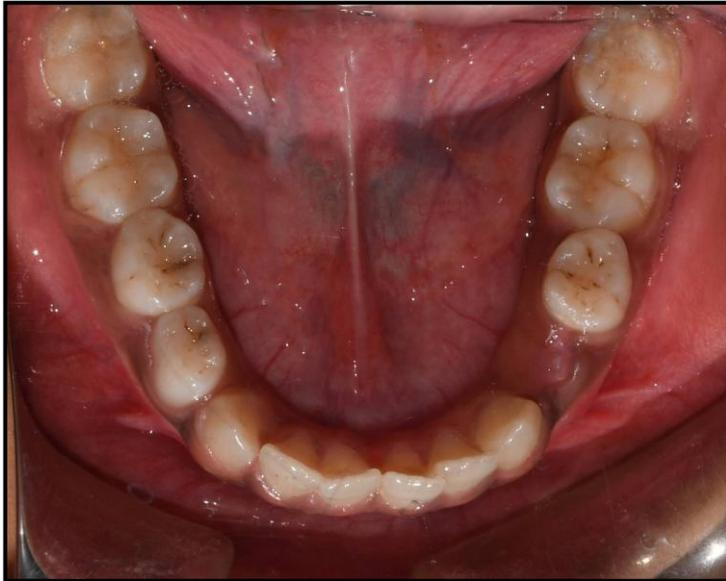

Stage



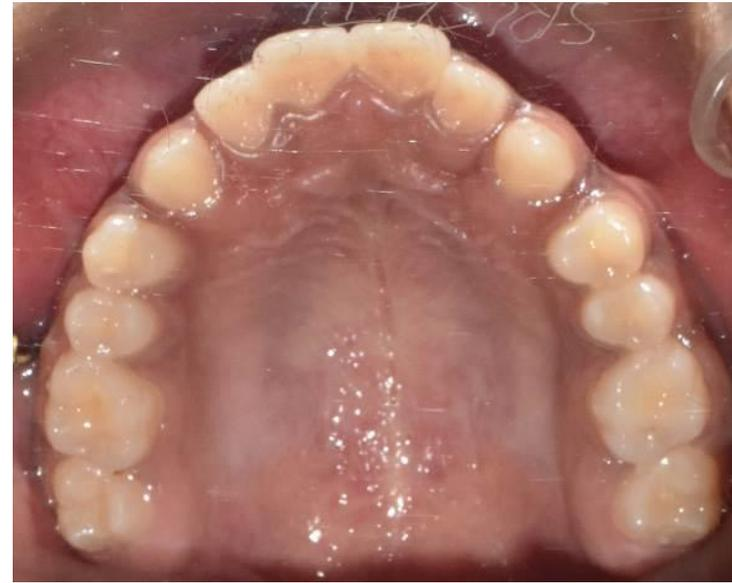

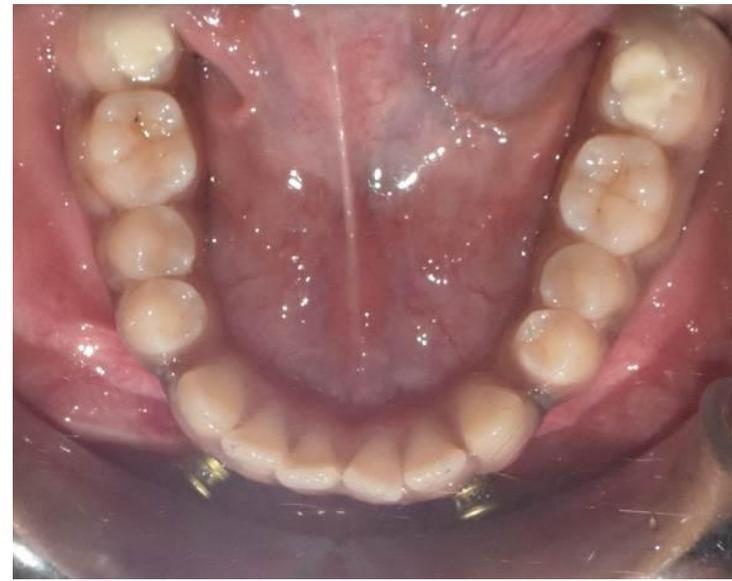

Post-treatment



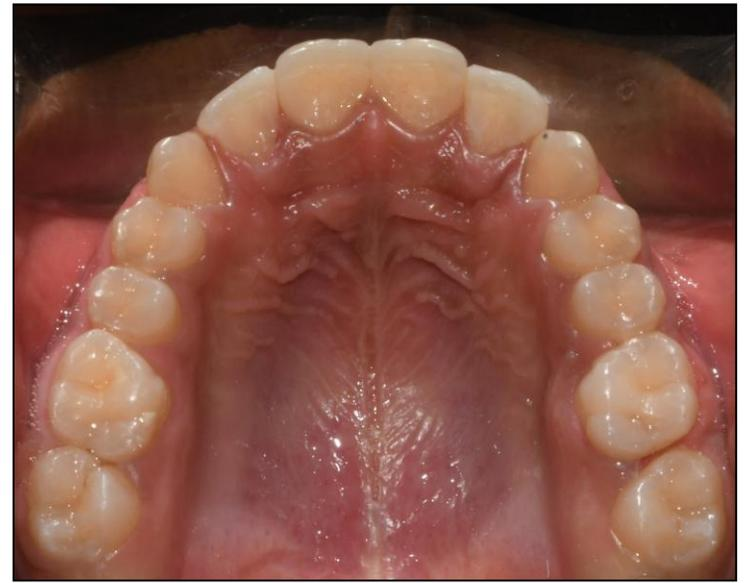

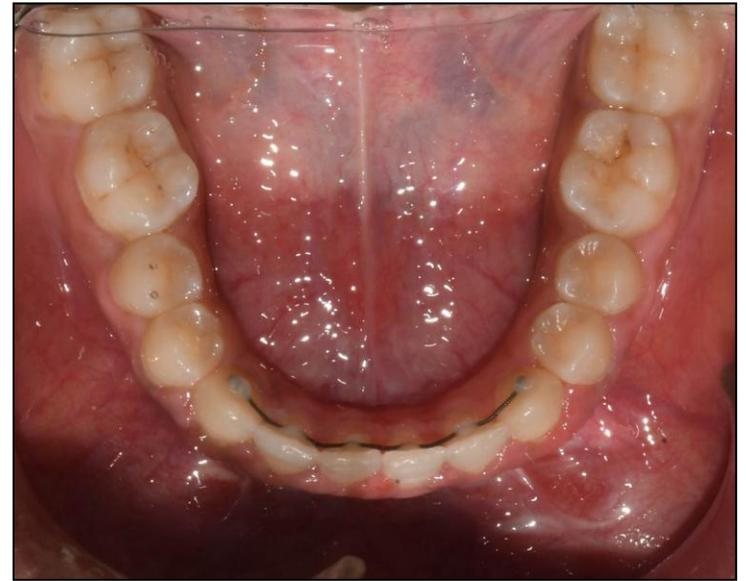

Pre-treatment



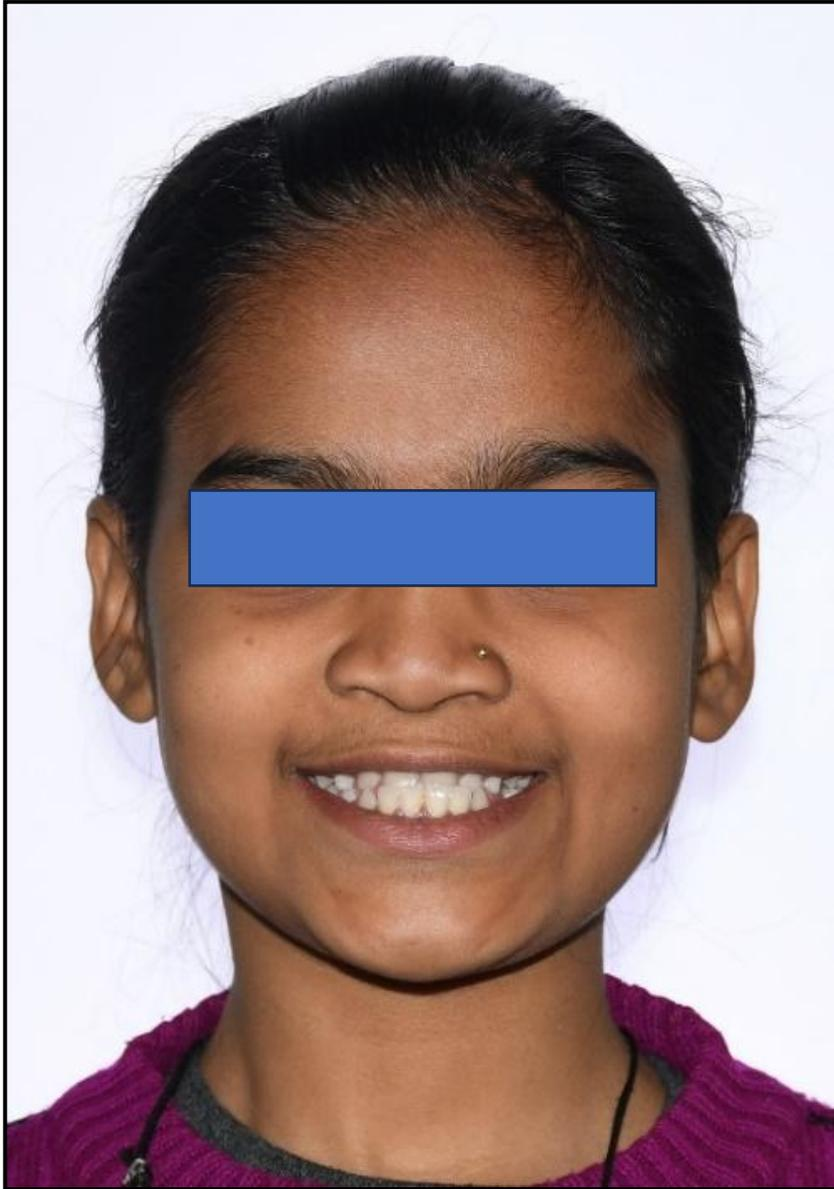

Post-treatment



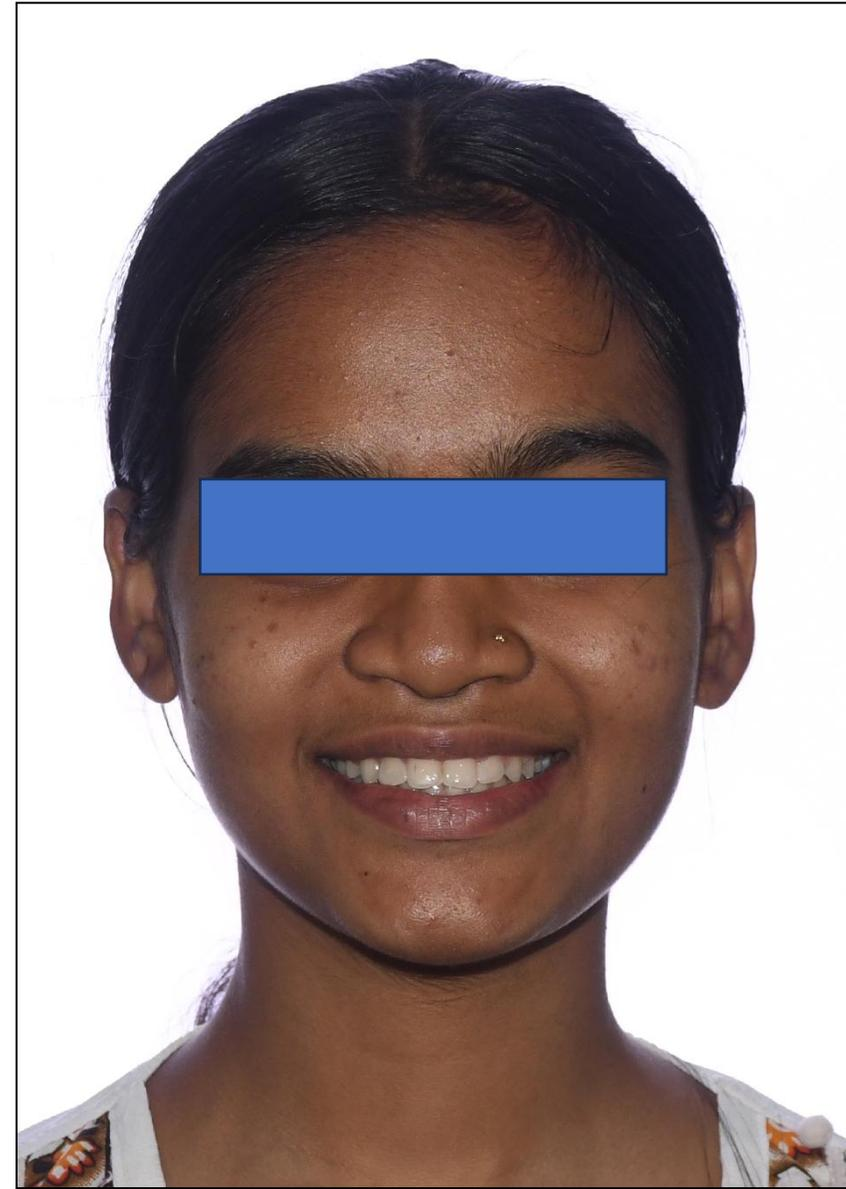

Pre-treatment



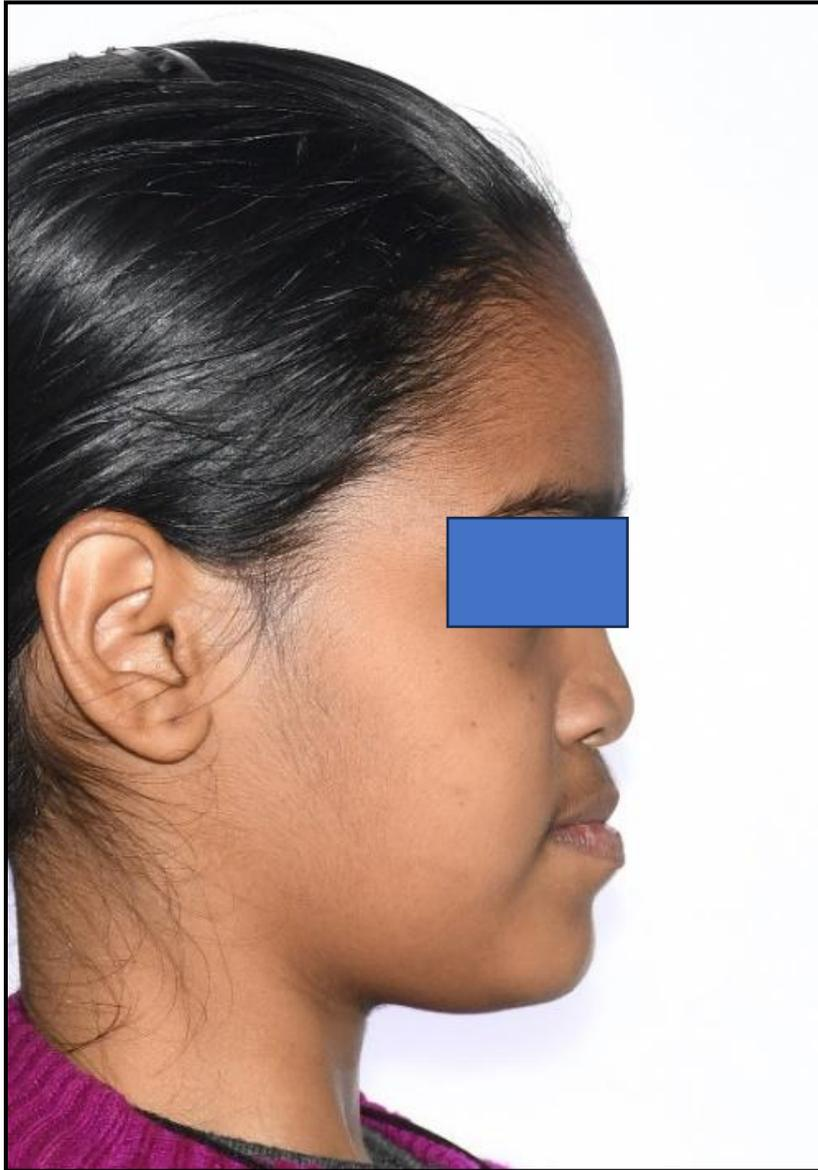

Post-treatment



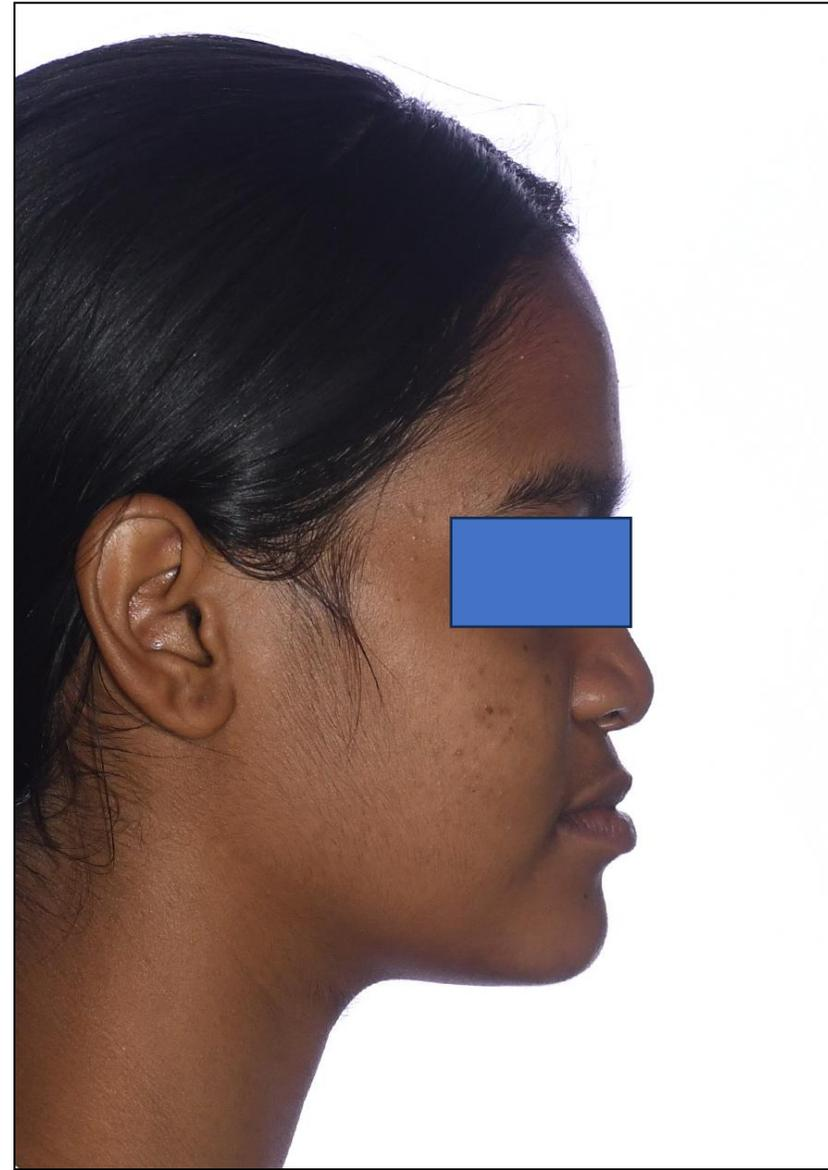

Palak Rana

16/F

c/o missing teeth in upper front teeth

Pre-Treatment



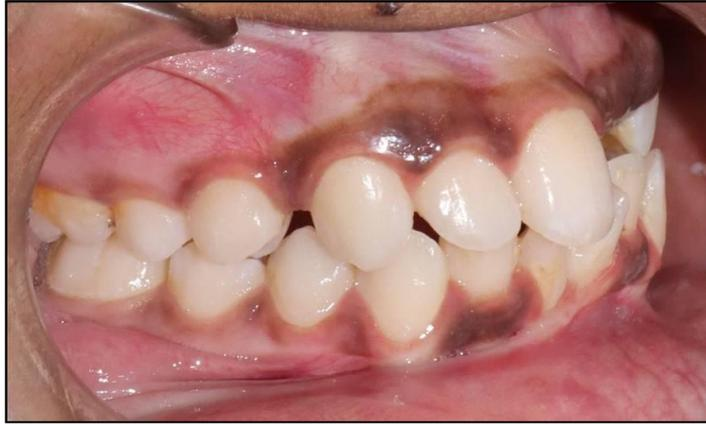

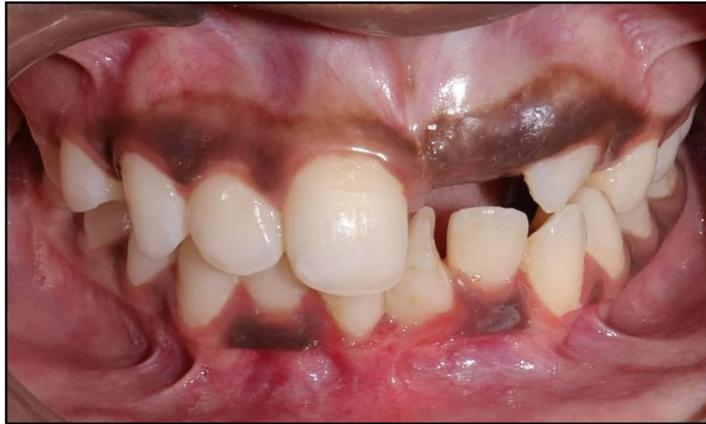

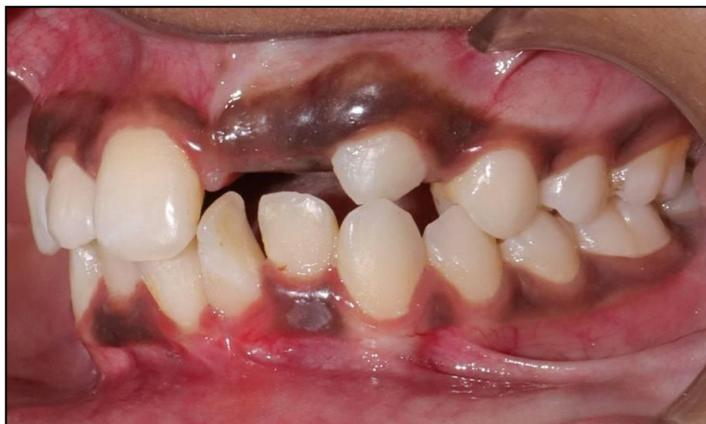

Stage



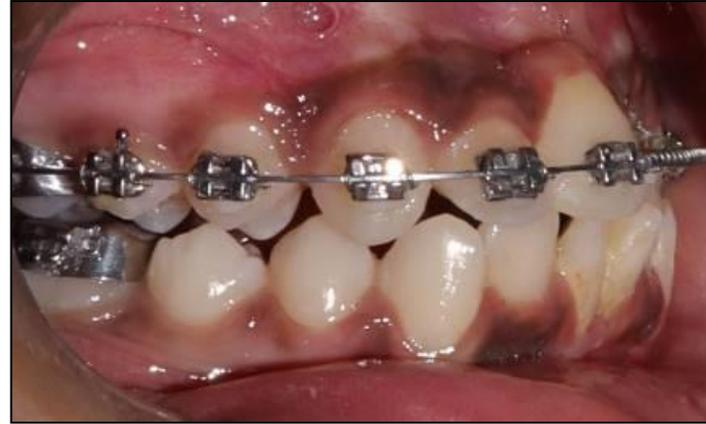

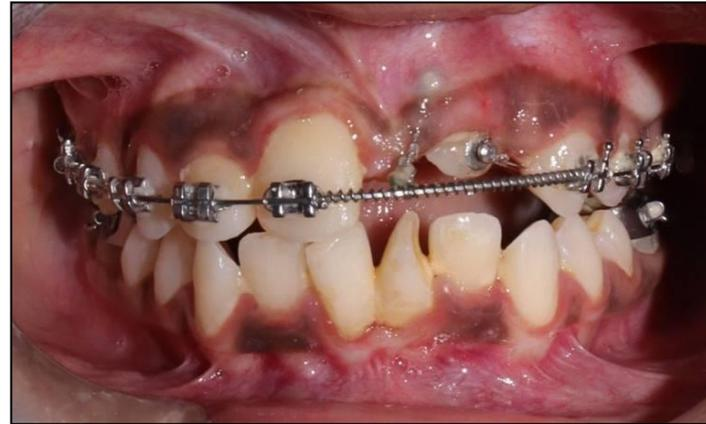

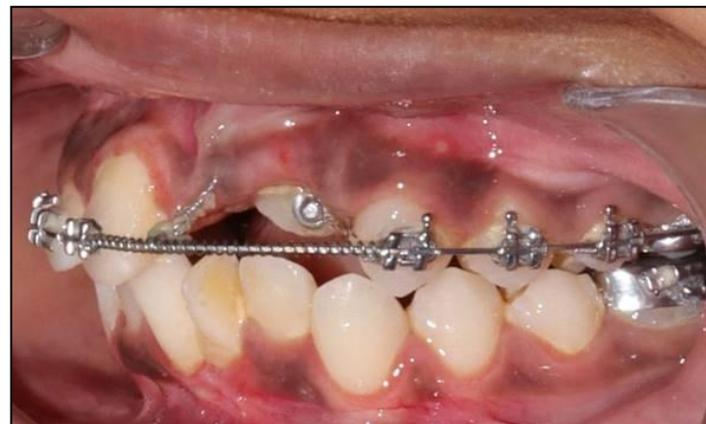

Post-Treatment



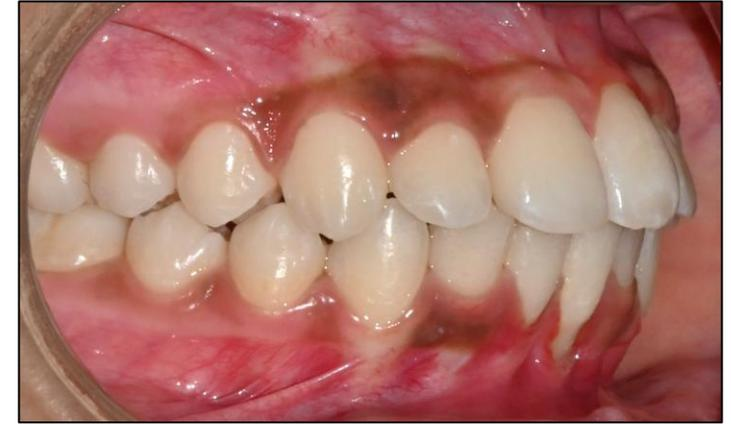

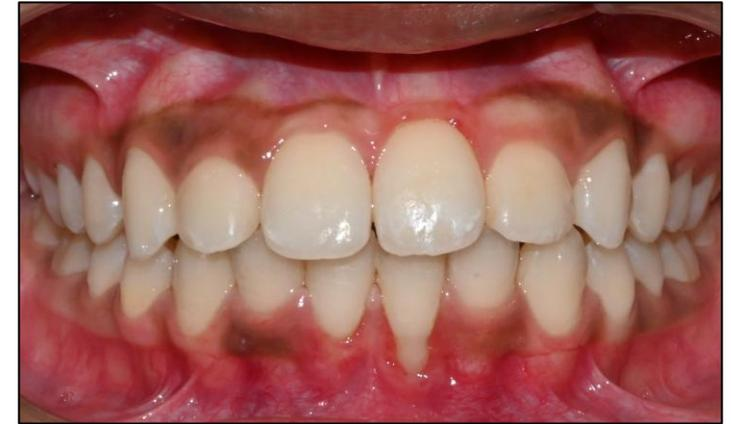

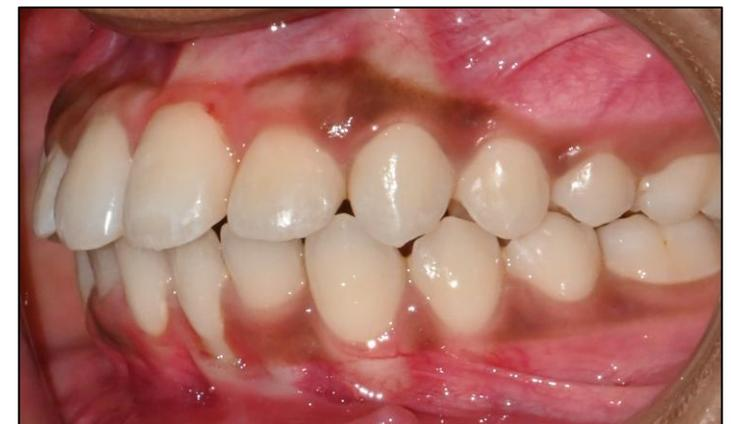

Pre-treatment



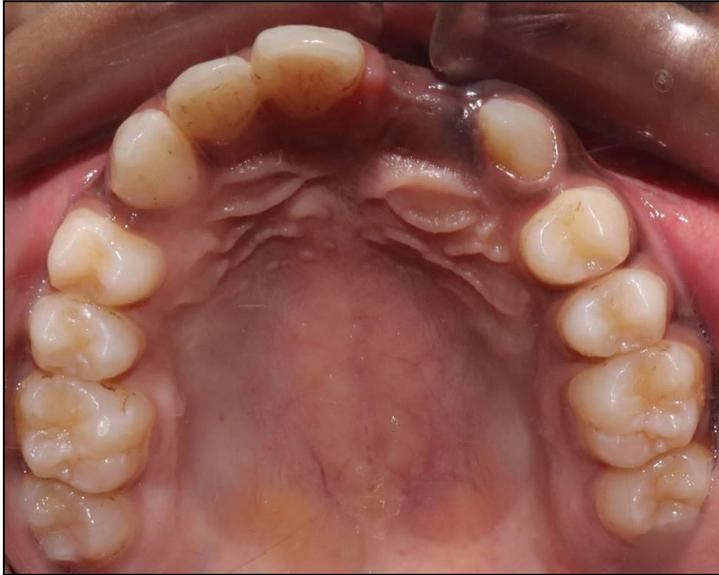

Stage



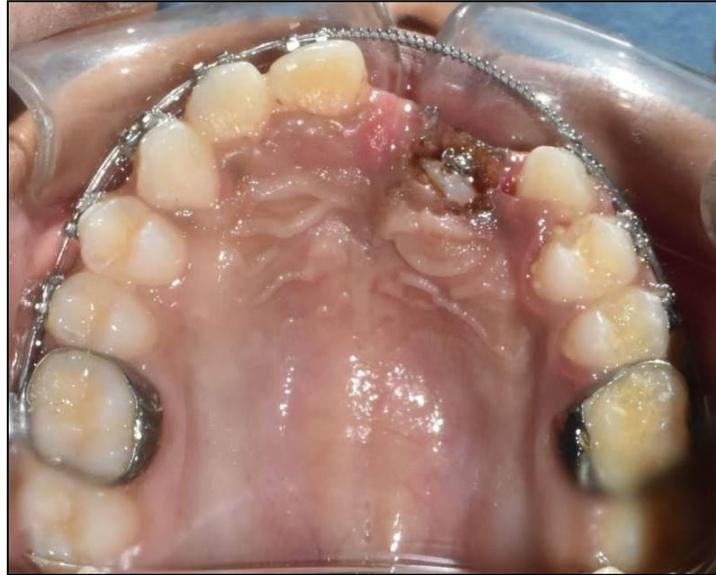

Post-Treatment



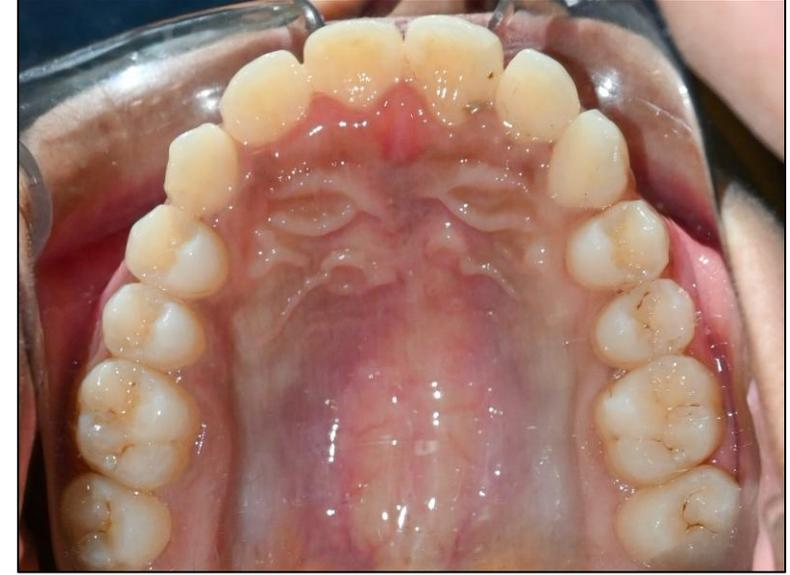

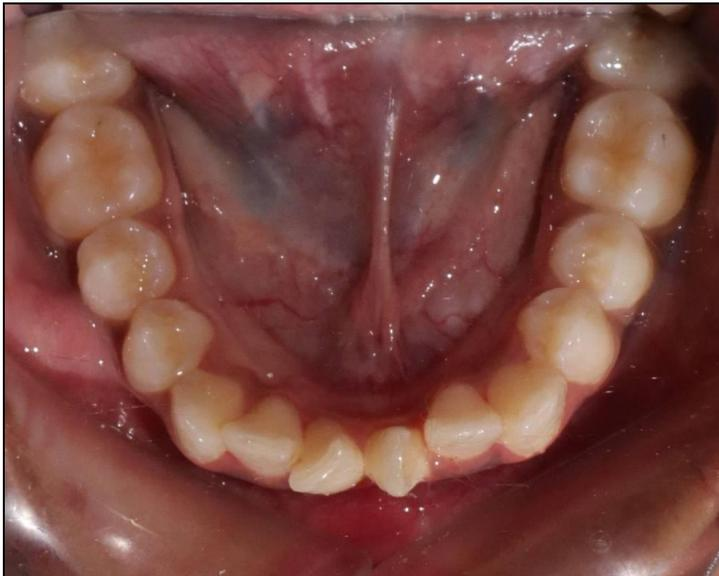

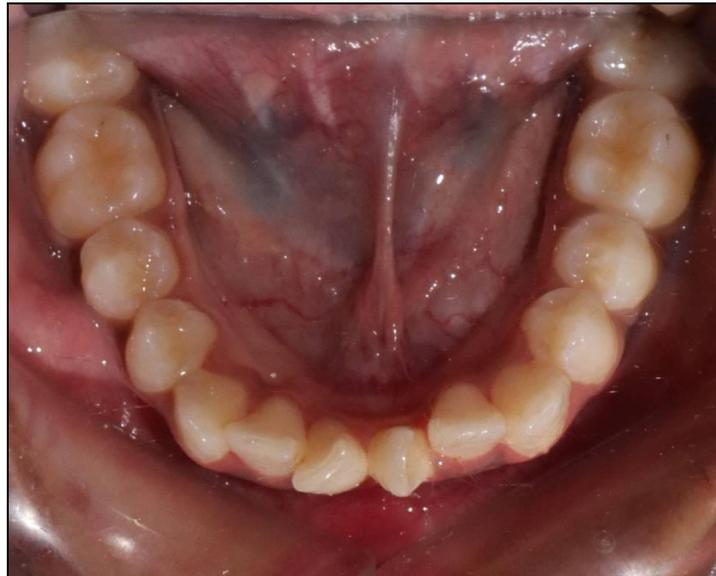

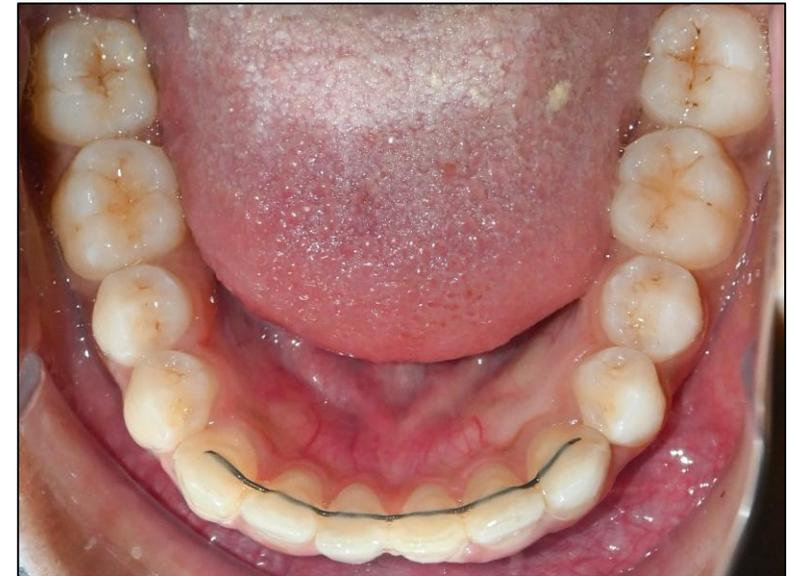

Pre-treatment



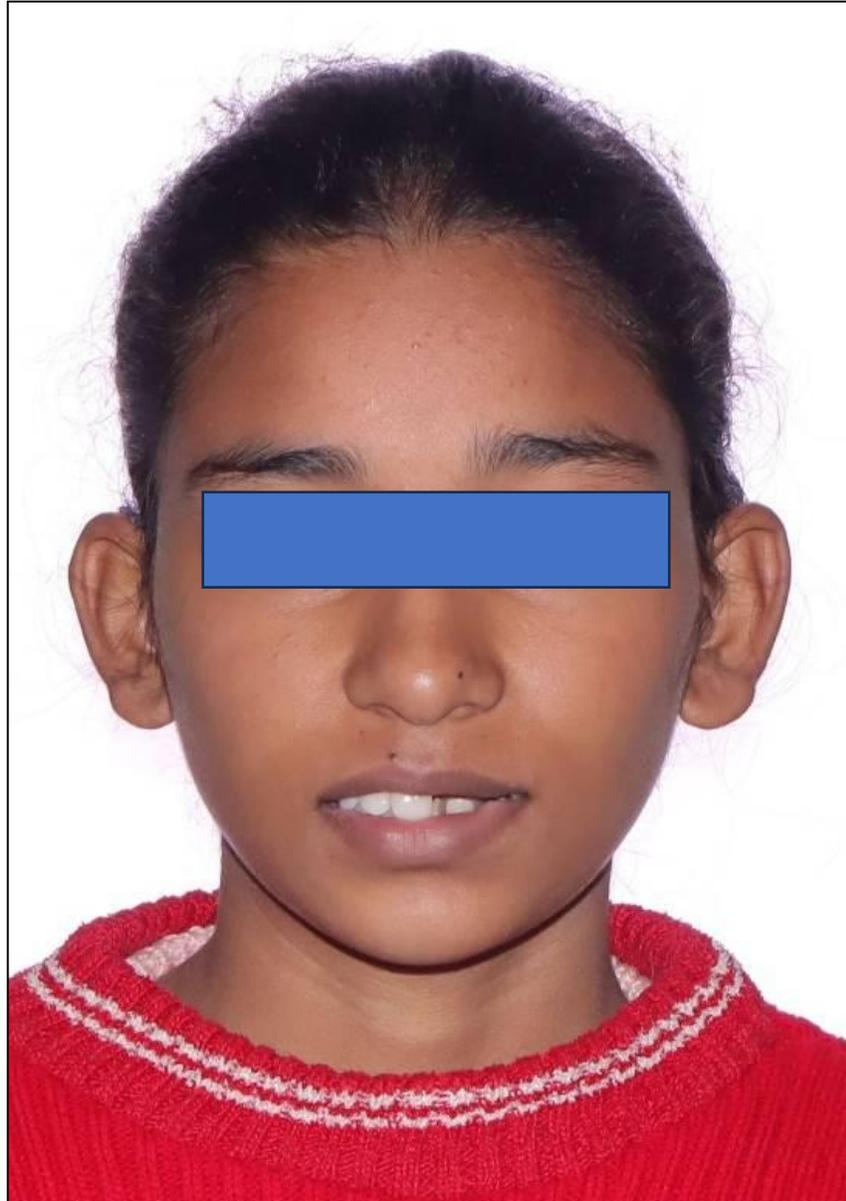

Post-Treatment



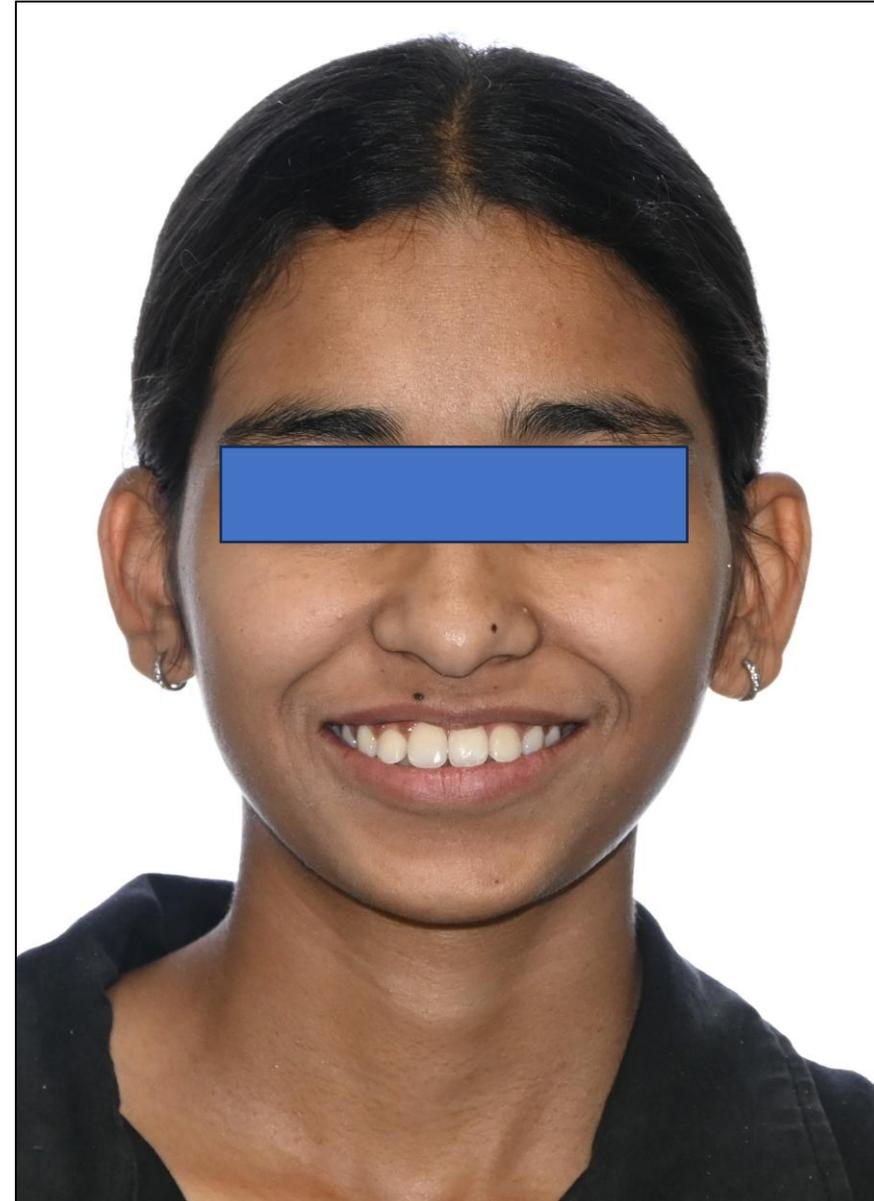

Pre-treatment



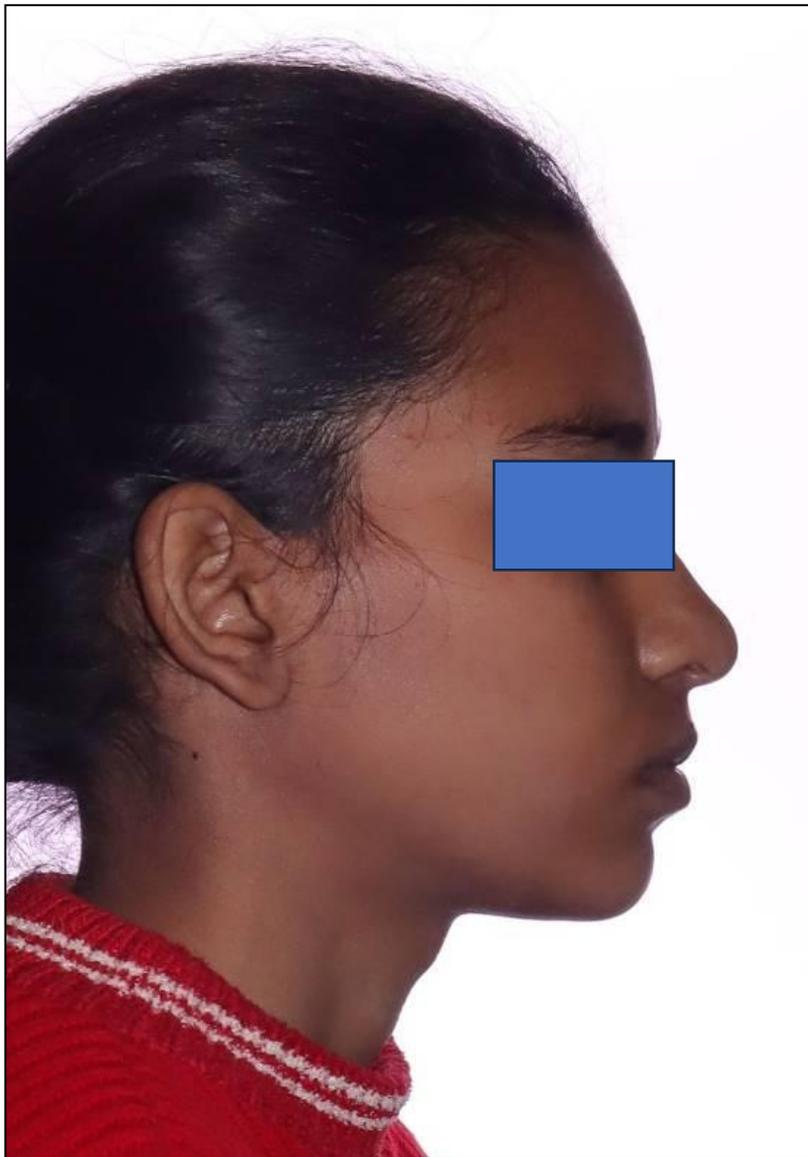

Post-Treatment



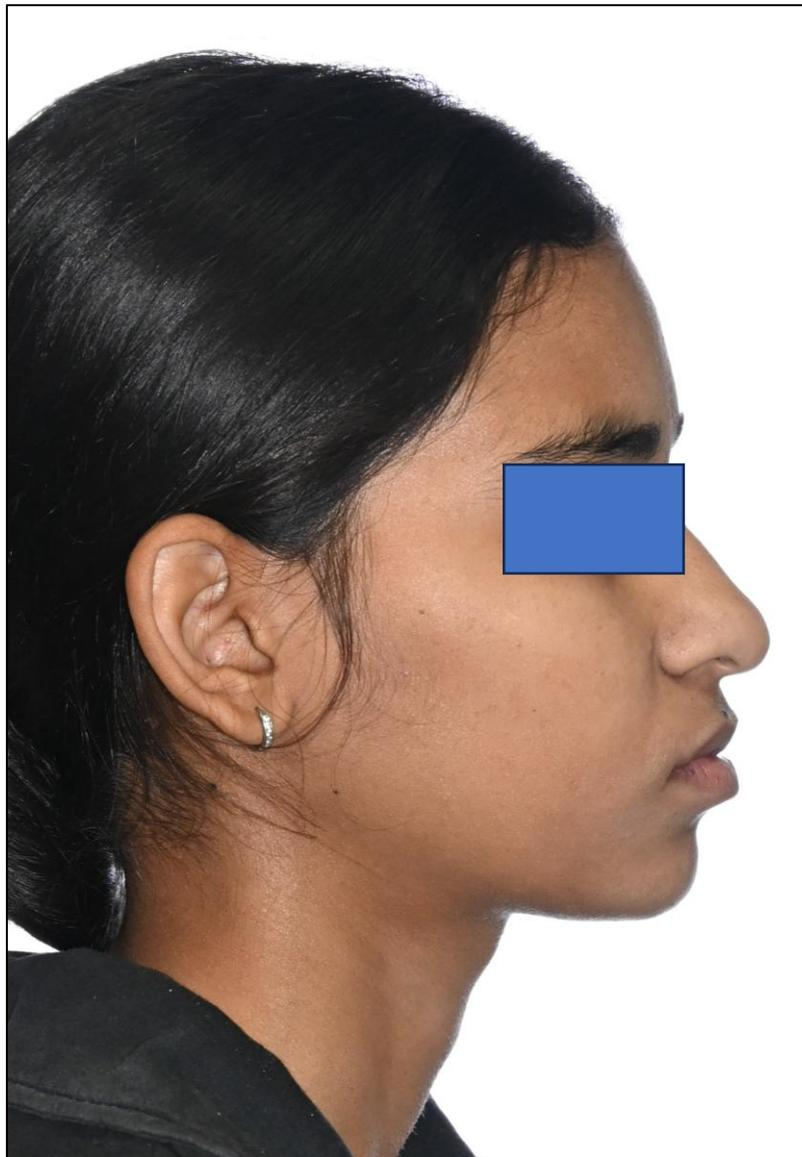

Abhilasha Jakhar

17/F

c/o missing teeth in upper front teeth

Pre-treatment



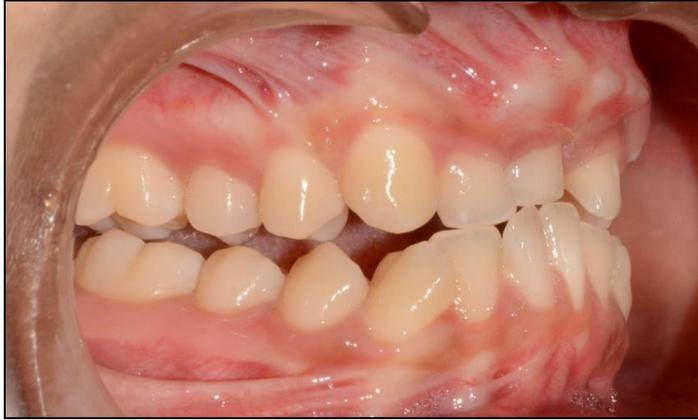

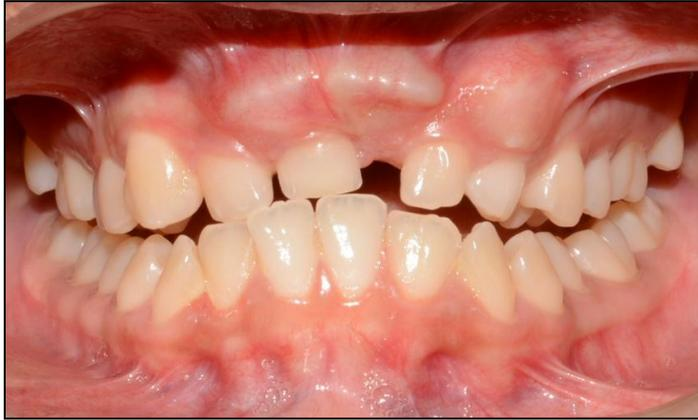

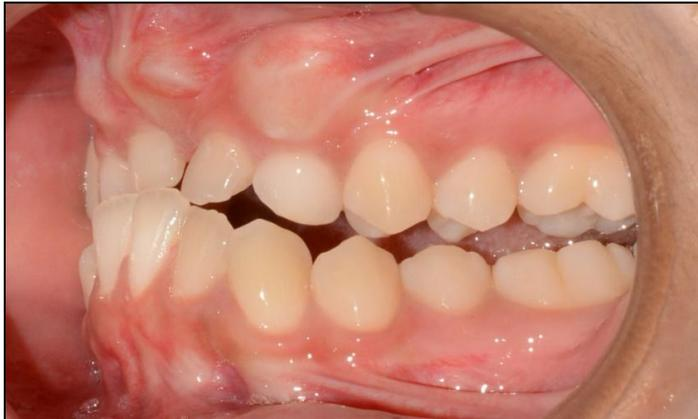

Stage



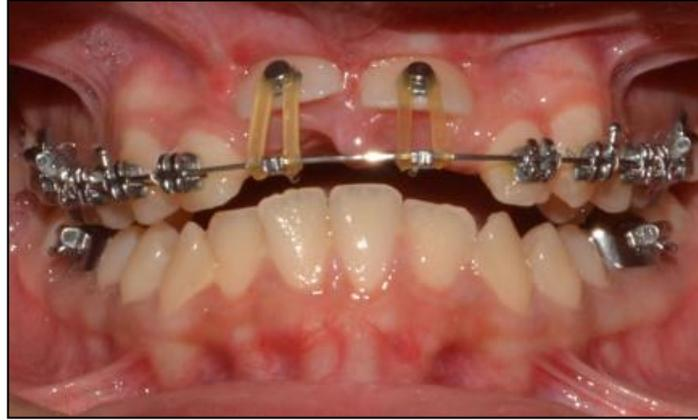

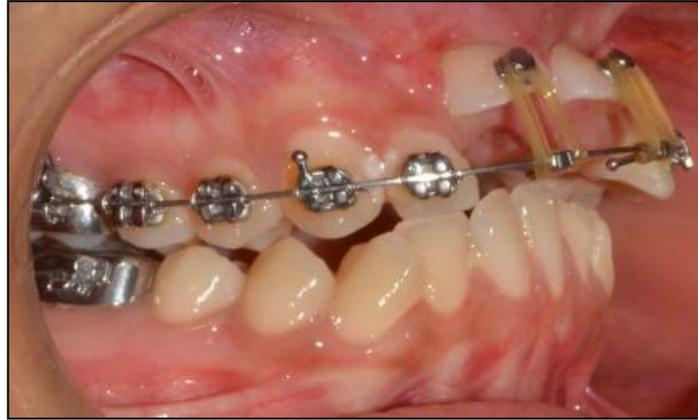

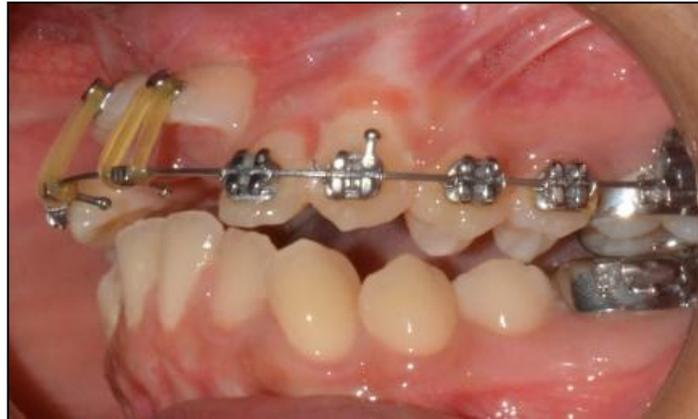

Post-treatment



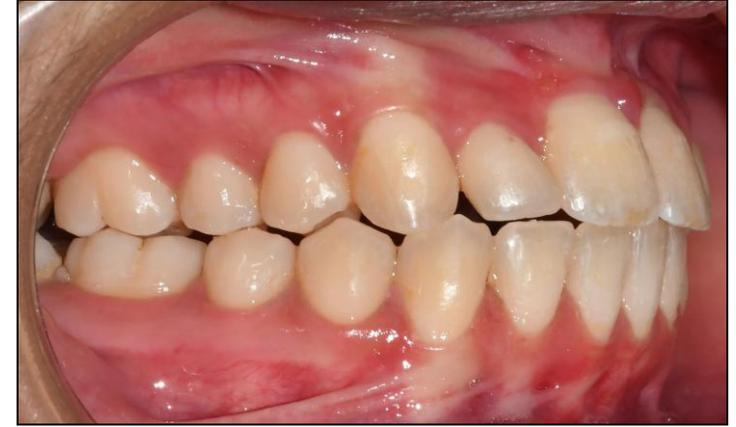

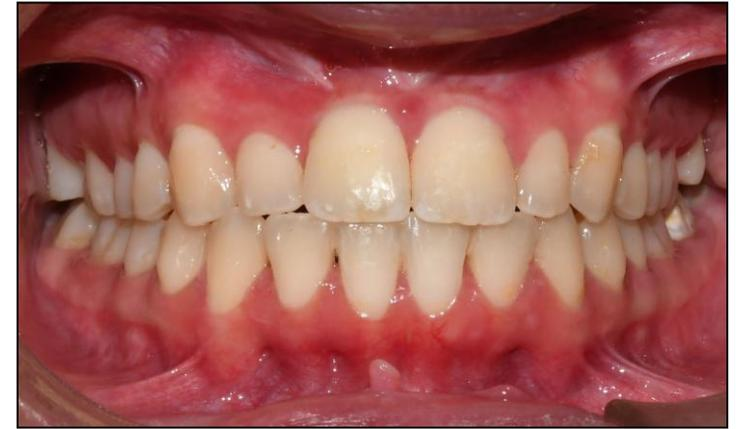

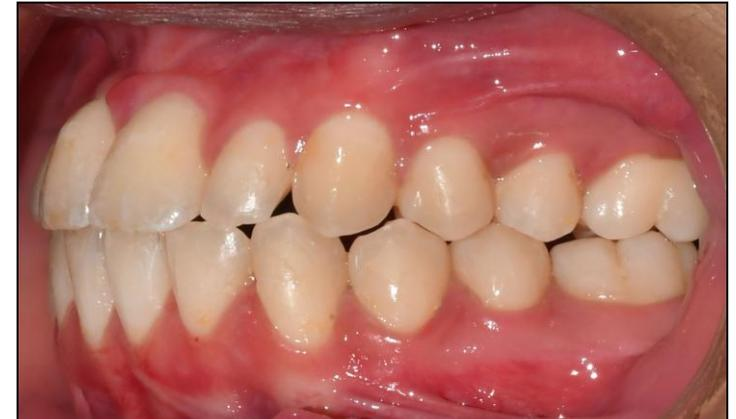

Pre-treatment



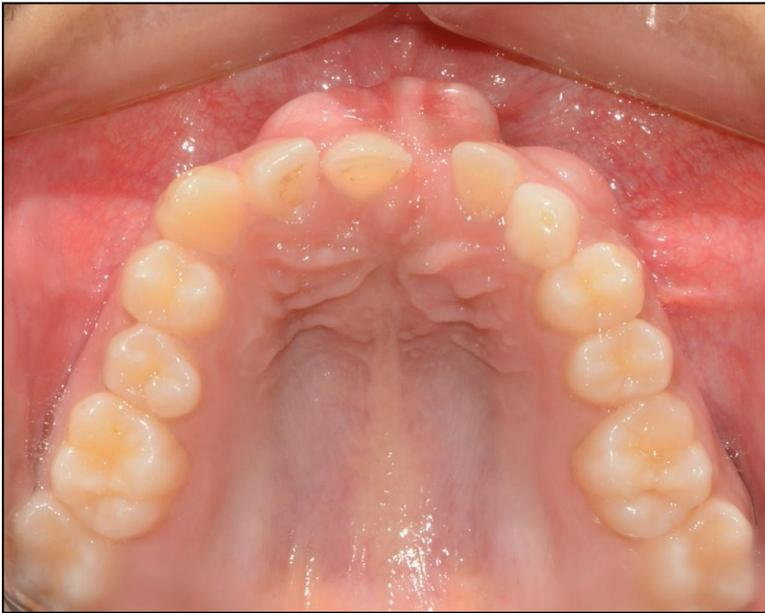

Stage



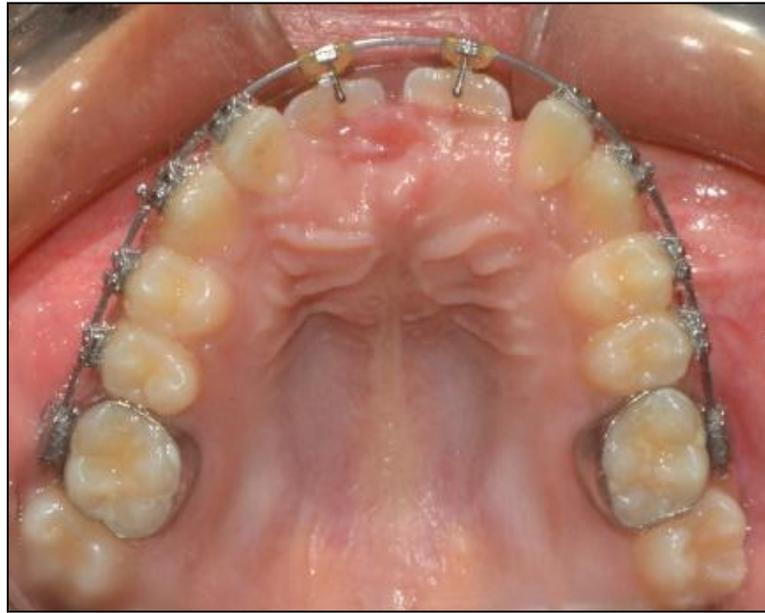

Post-treatment



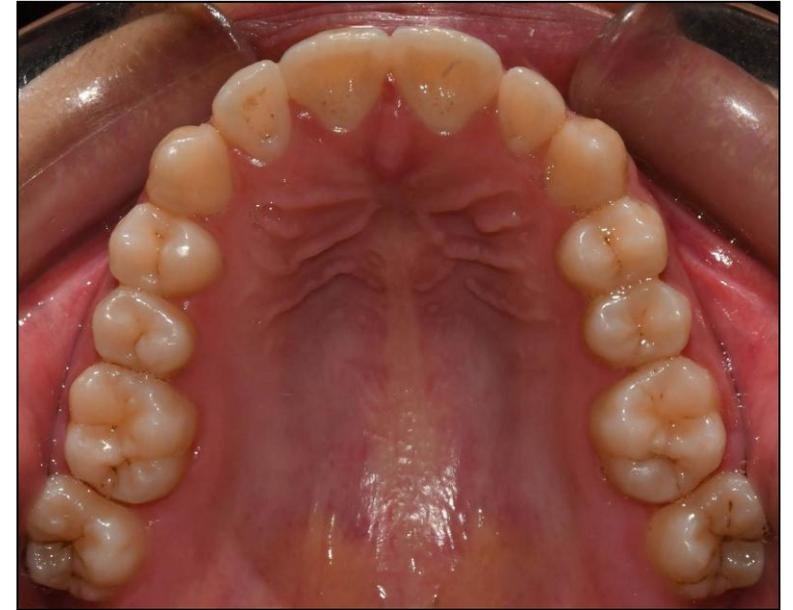

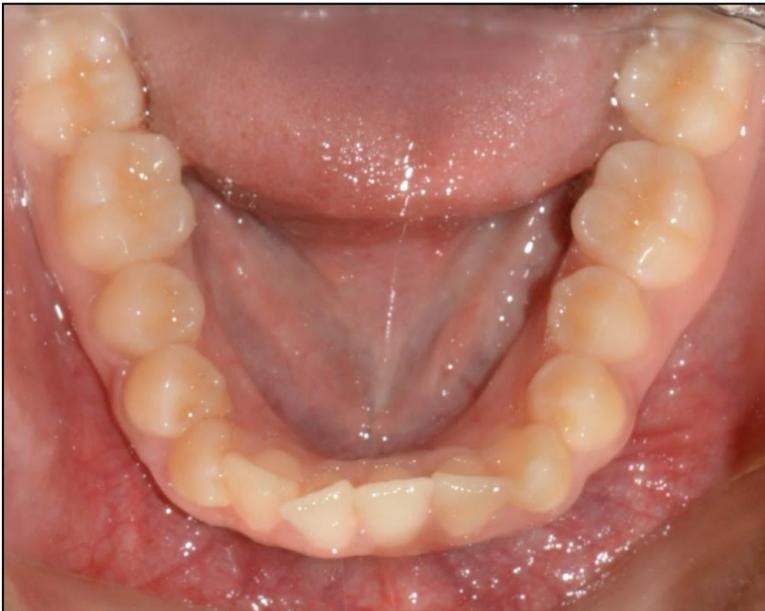

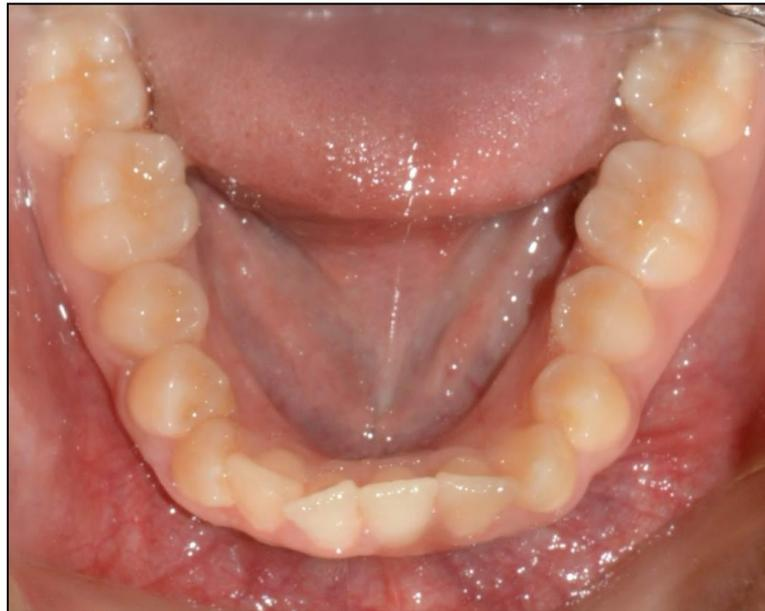

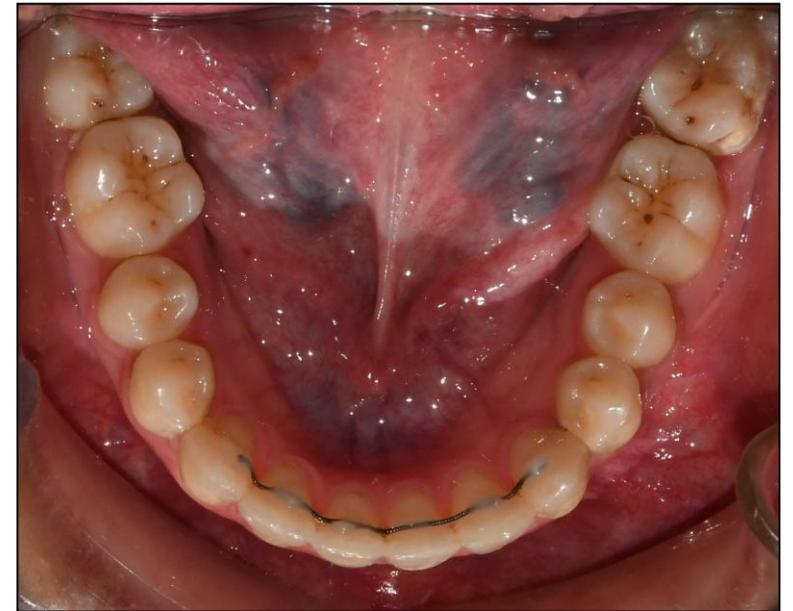

Pre-treatment



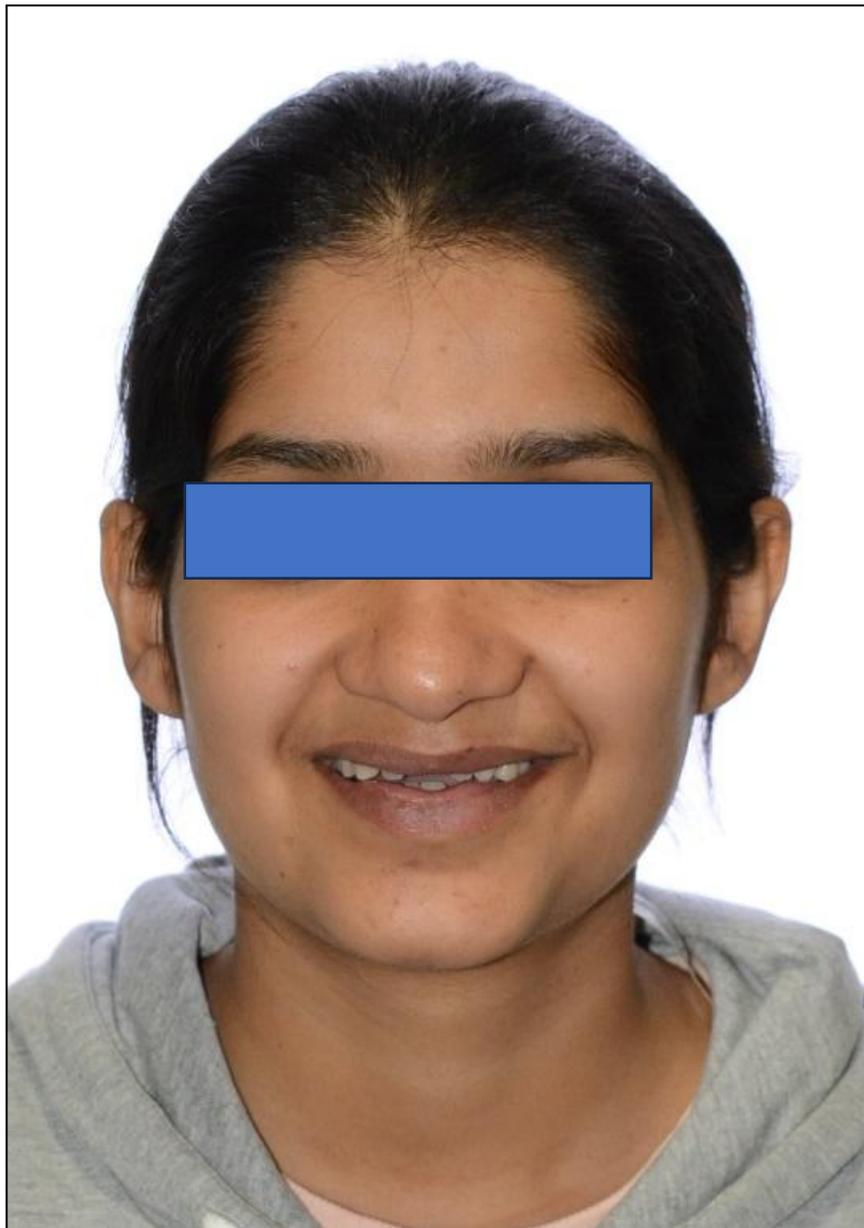

Post-treatment



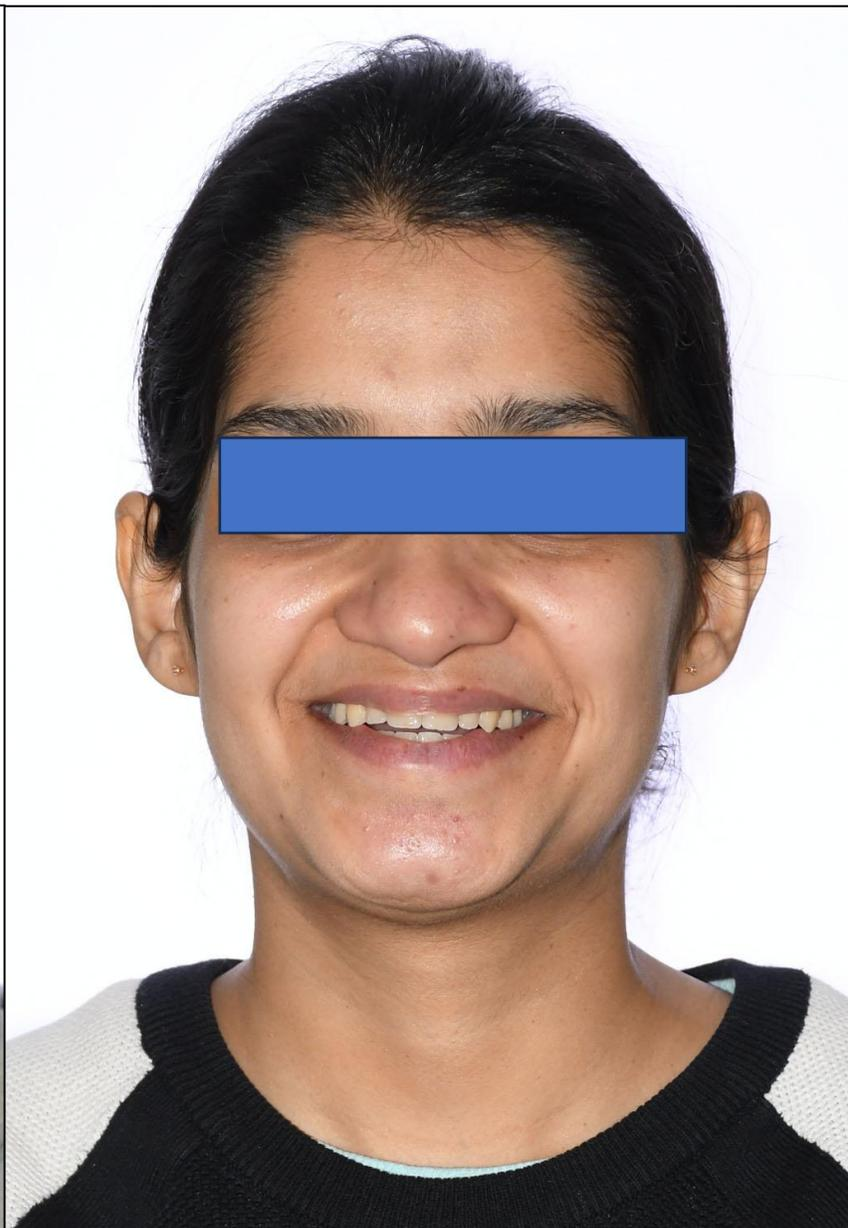

Pre-treatment



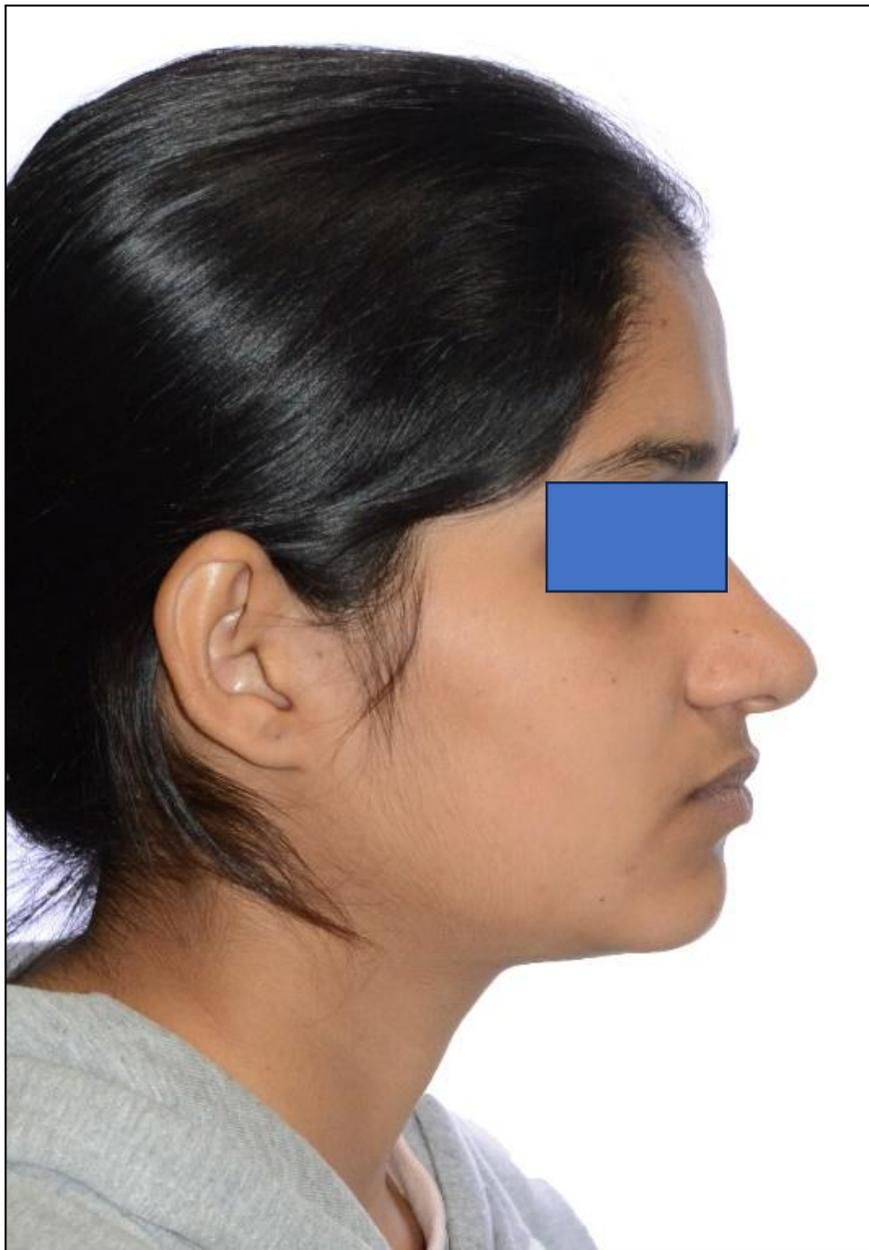

Post-treatment



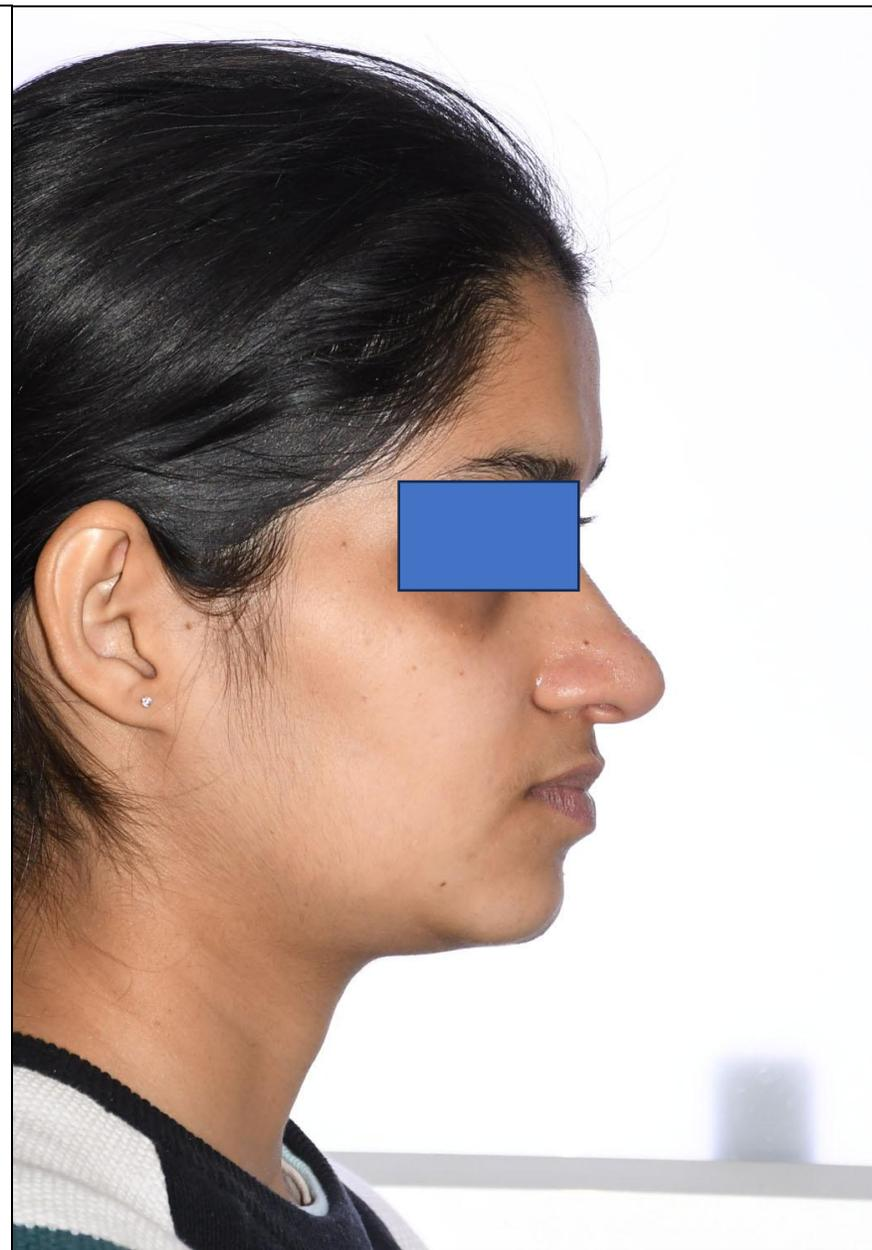

Sabrina Bharti
19/F

c/o forwardly placed upper teeth and backwardly
placed lower jaw

Pre-treatment

Post-treatment



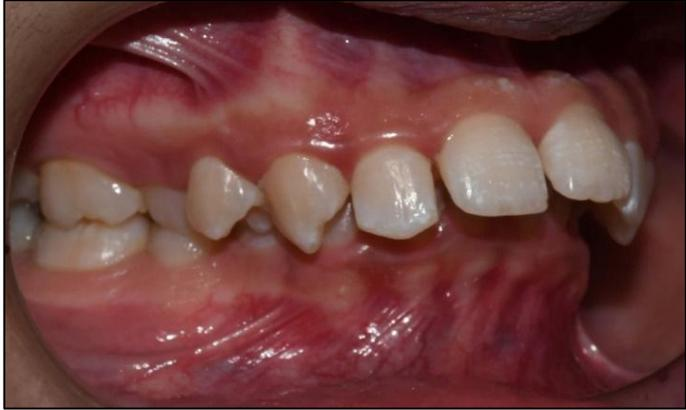

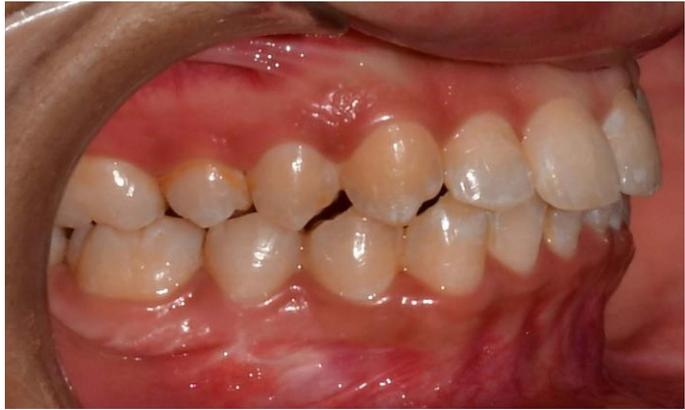

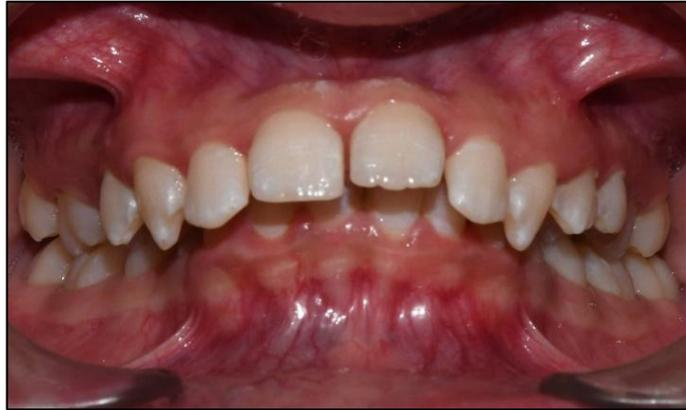

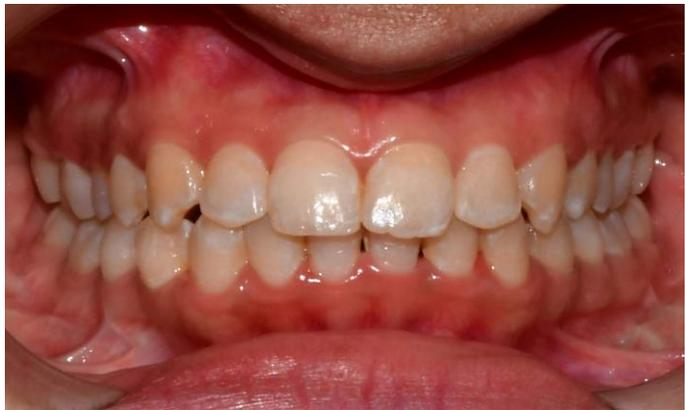

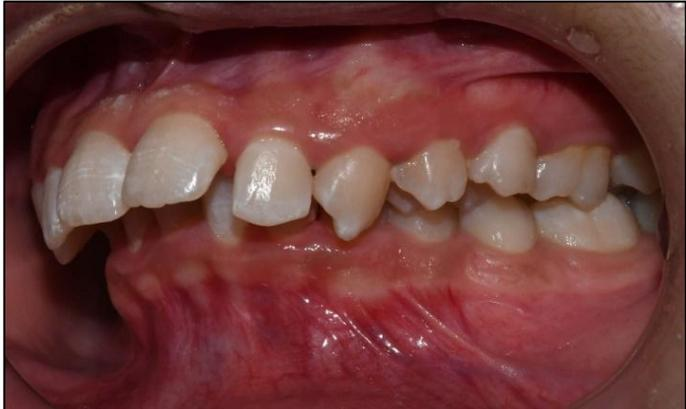

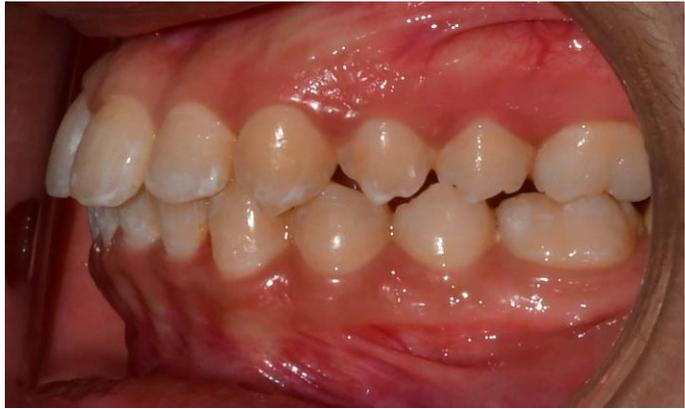

Pre-treatment



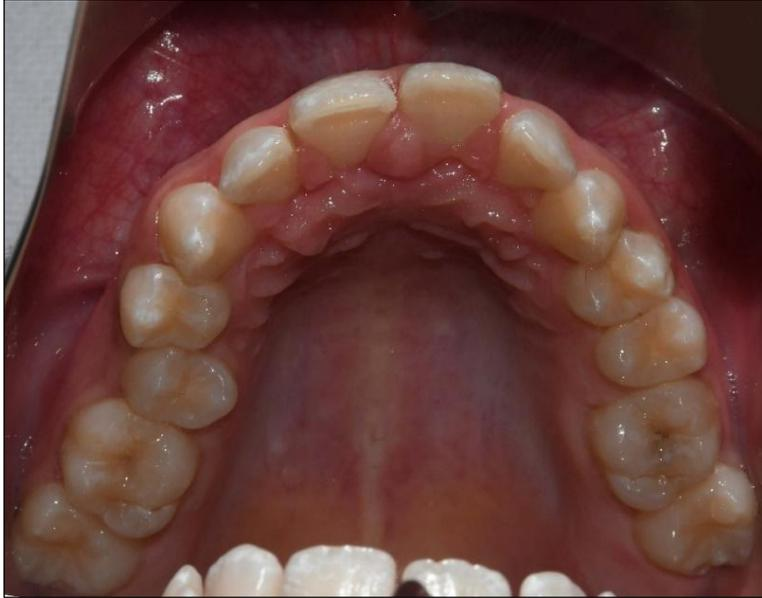

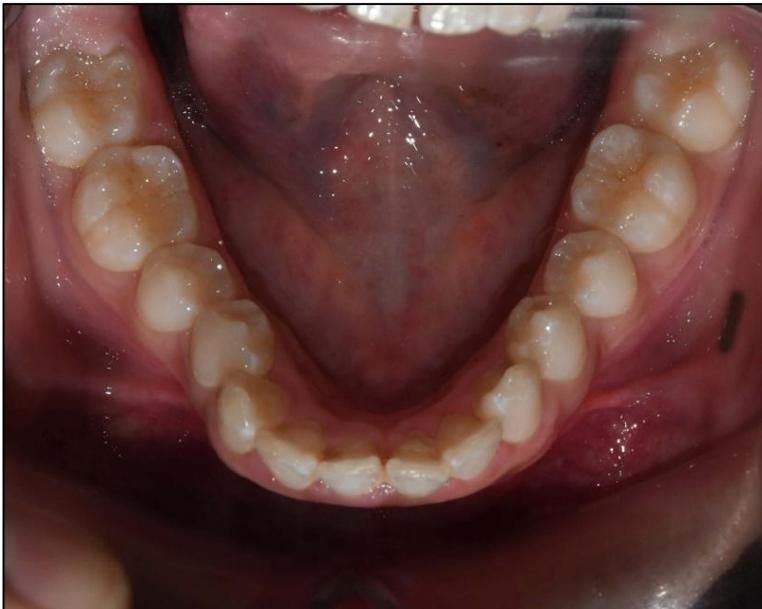

Post-treatment



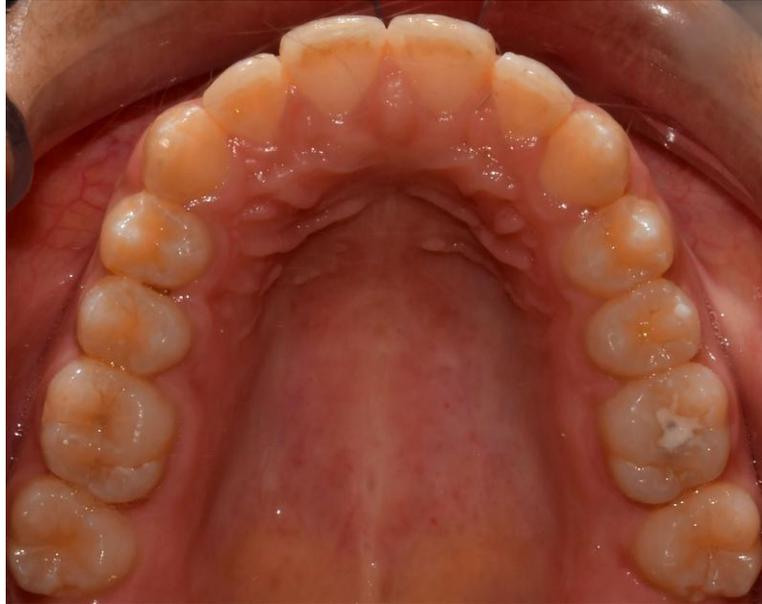

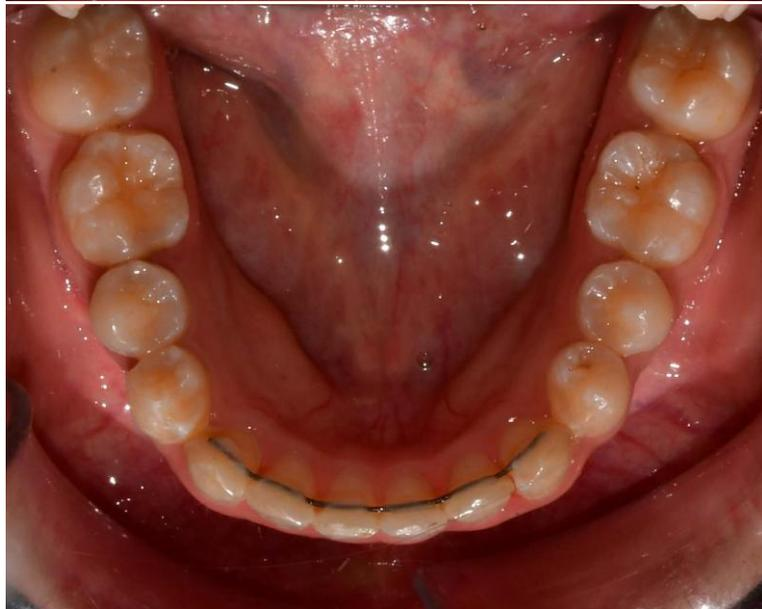

Pre-treatment



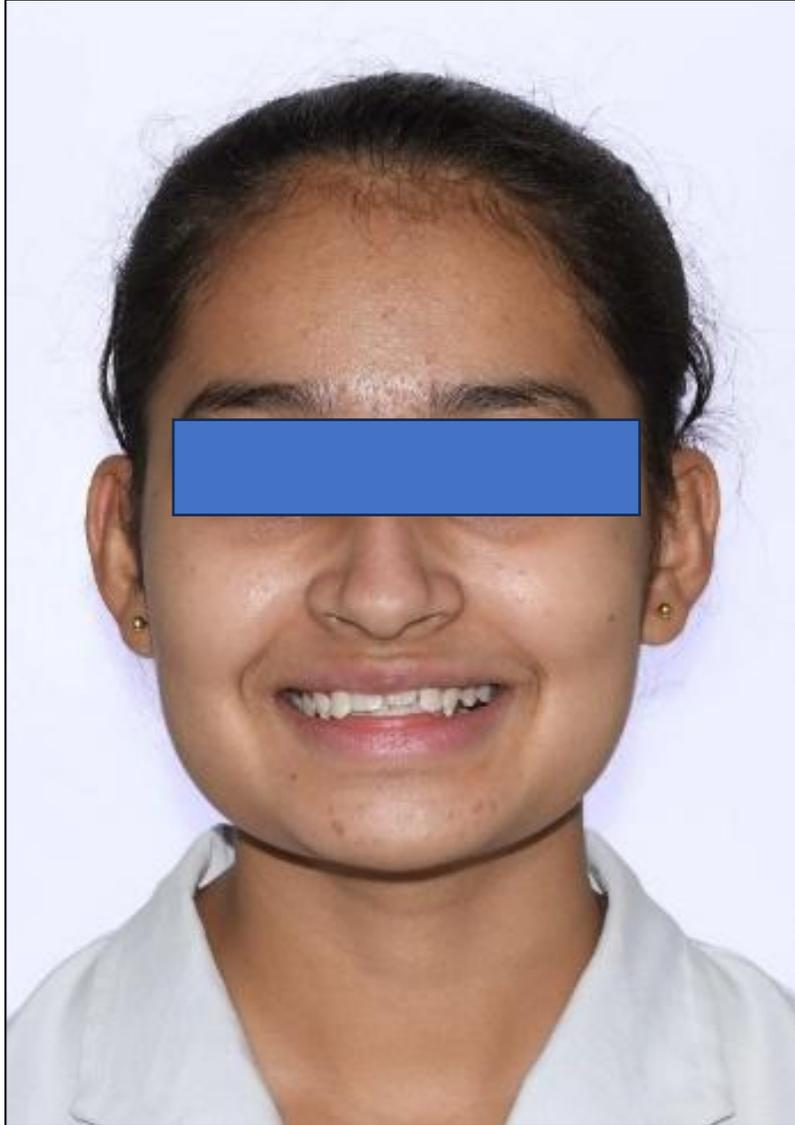

Post-treatment



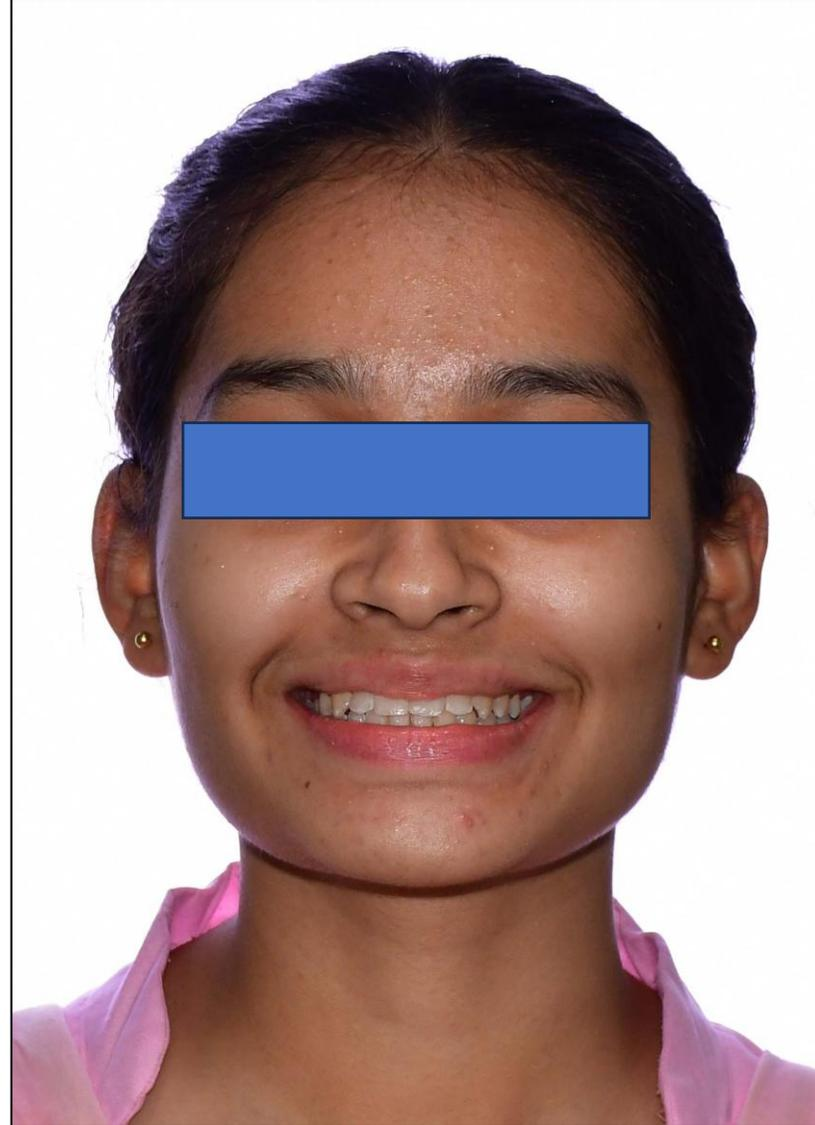

Pre-treatment



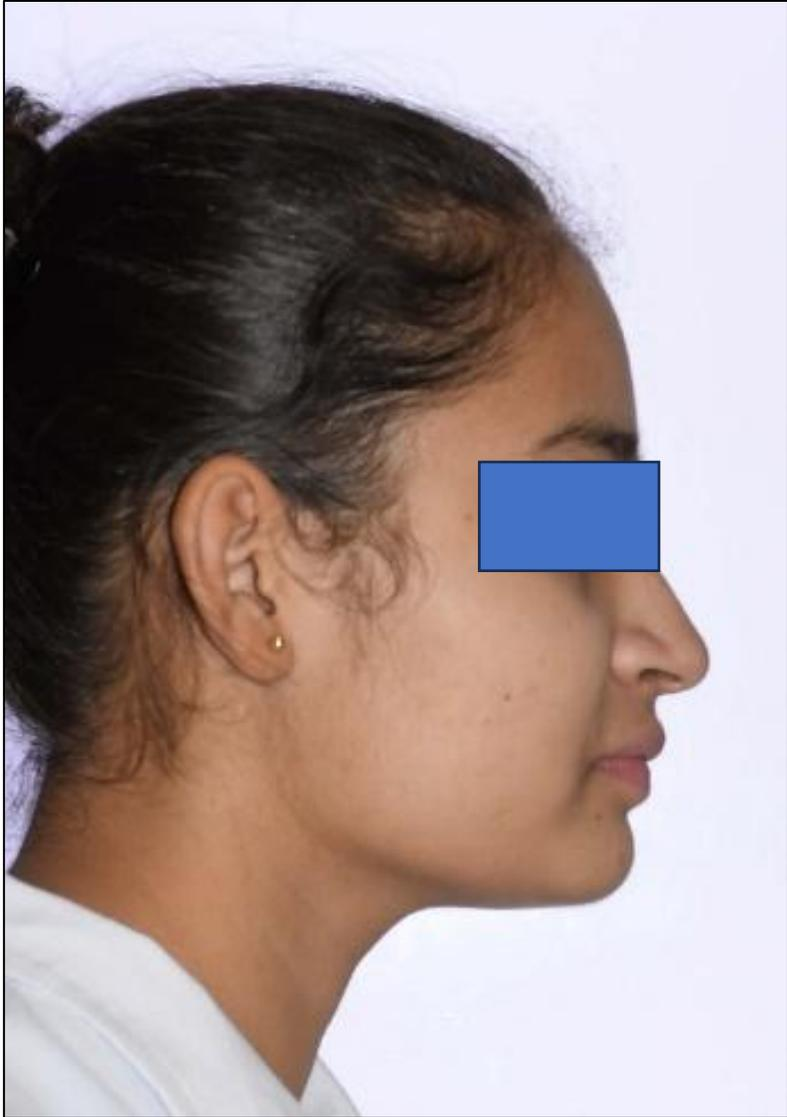

Post-treatment



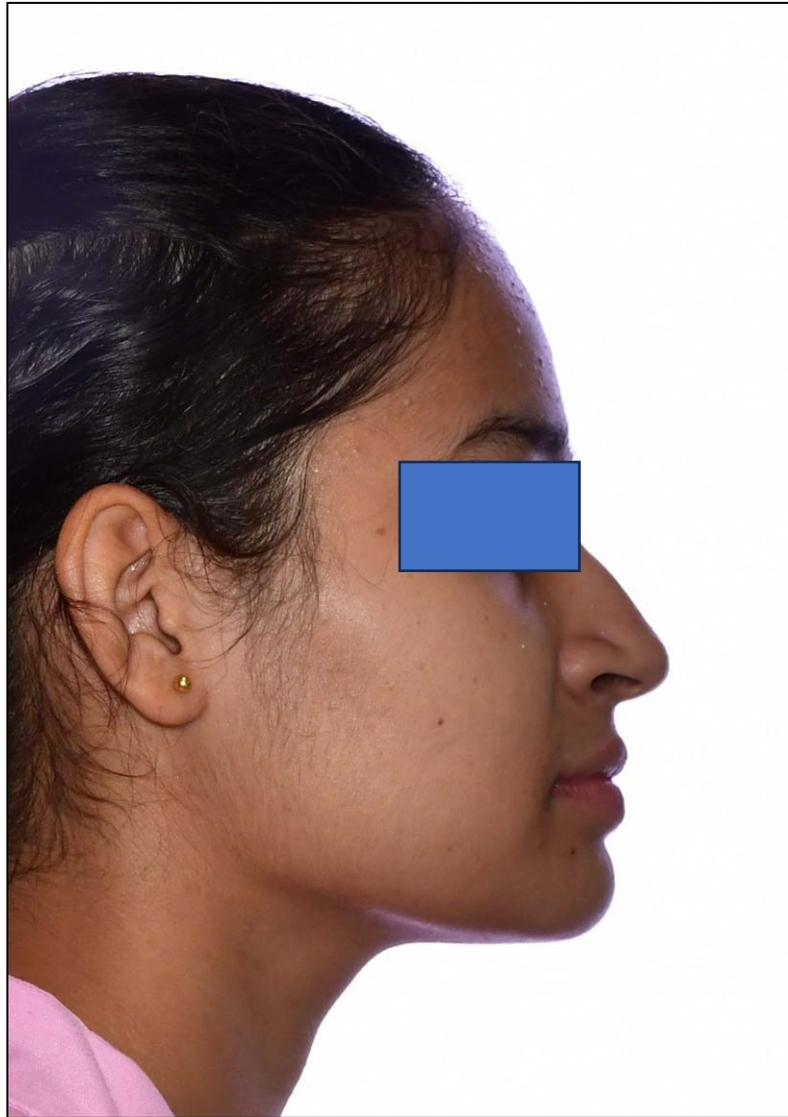

Pre surgical



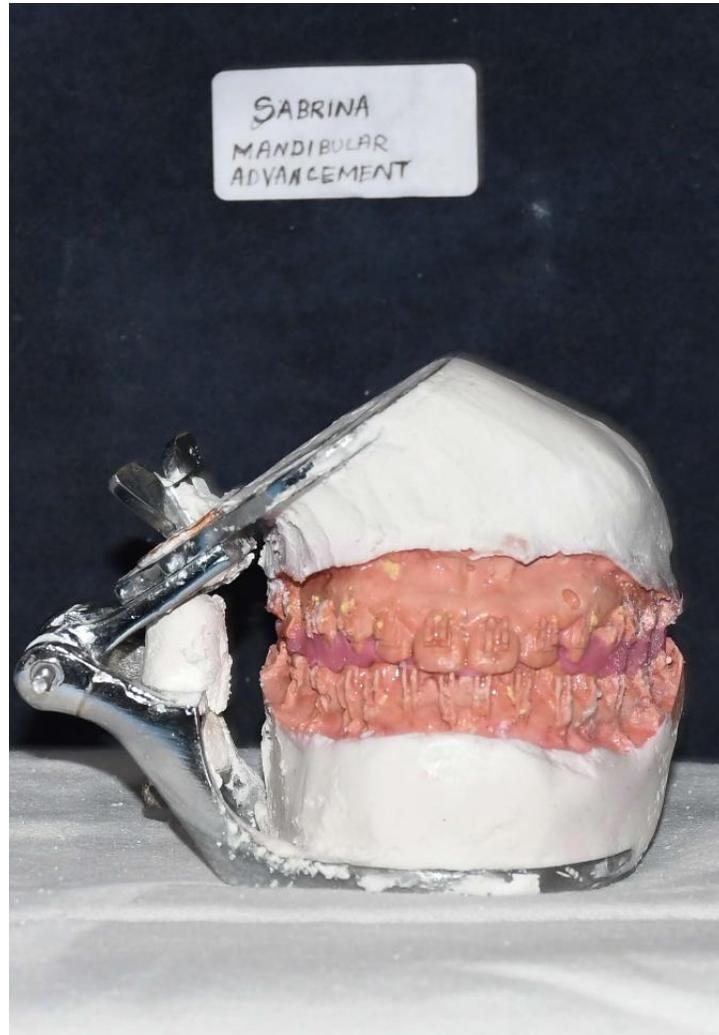

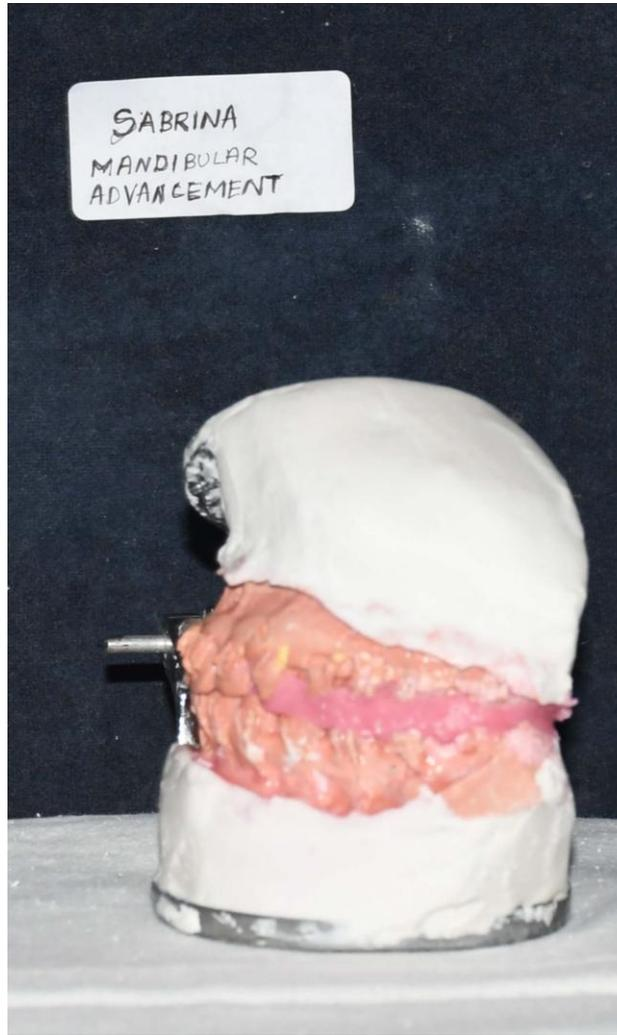

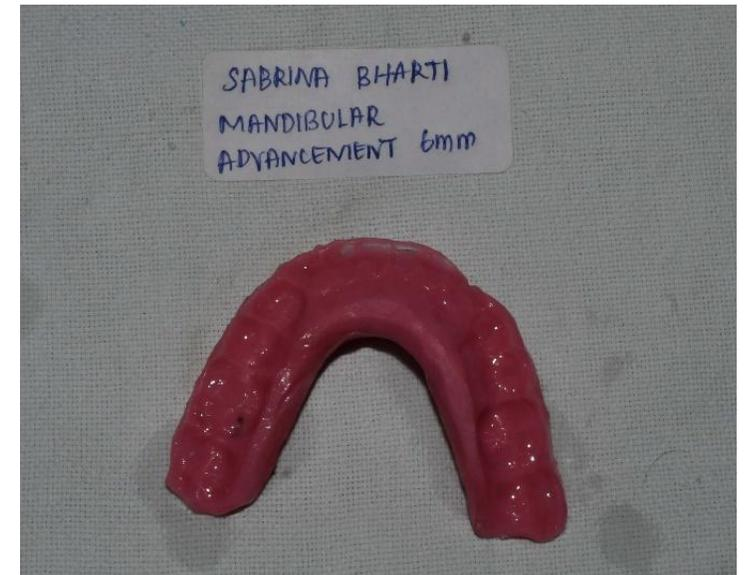

Surgery



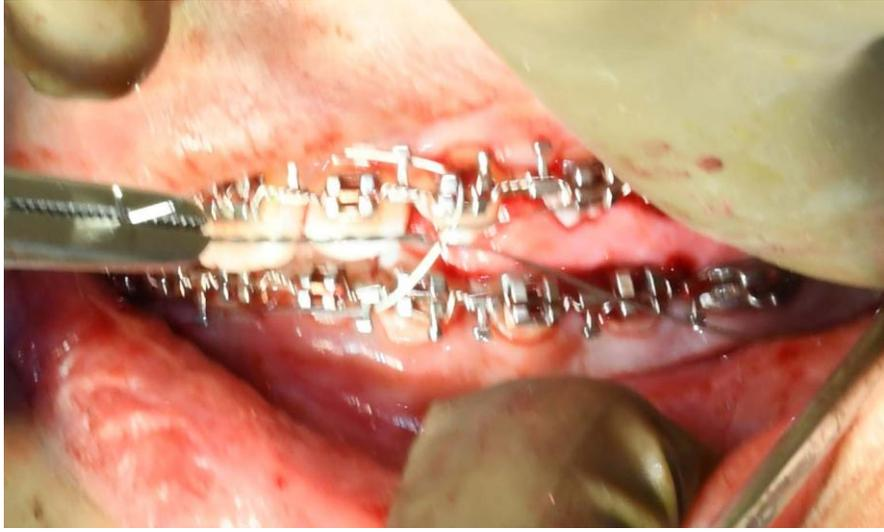

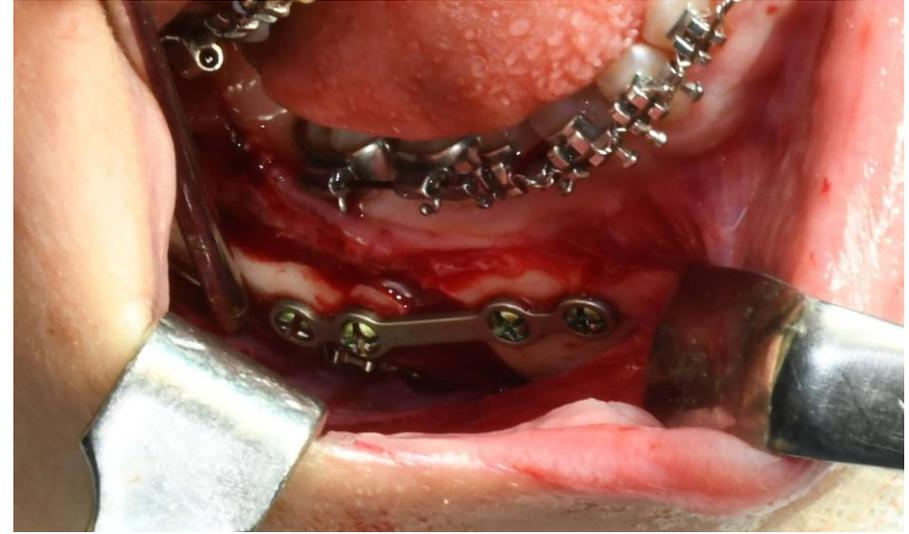

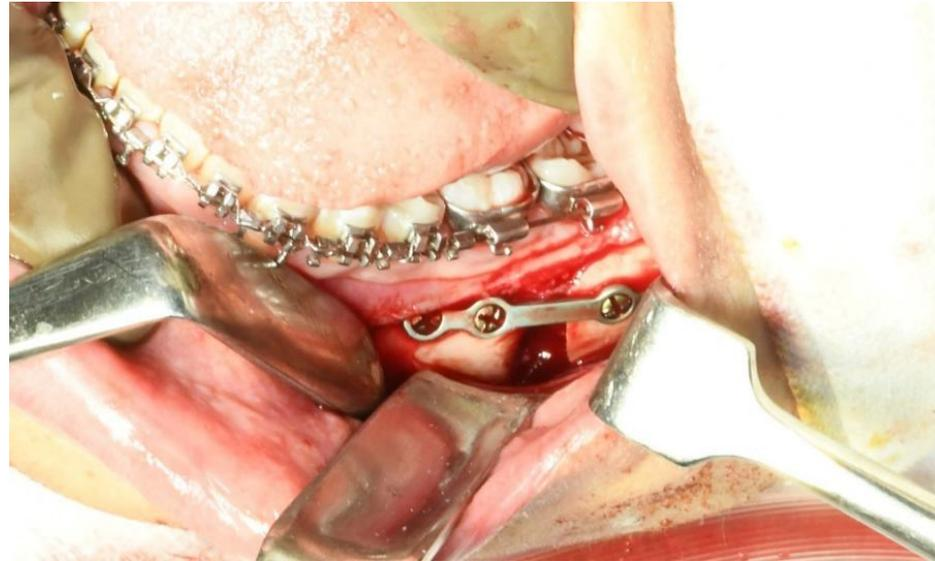

Deepakshi

21/F

c/o forwardly placed lower jaw

Pre-treatment



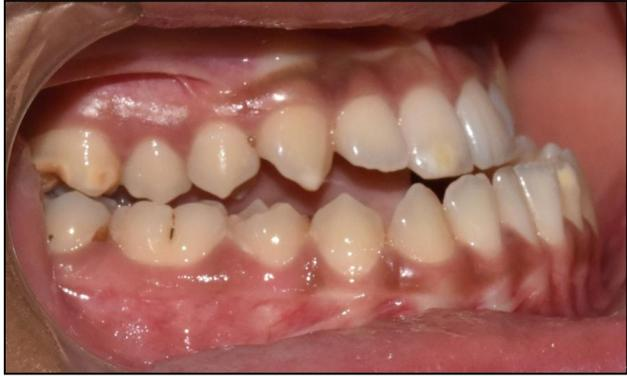

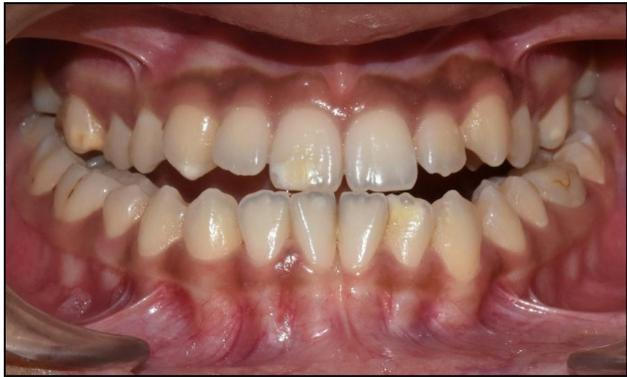

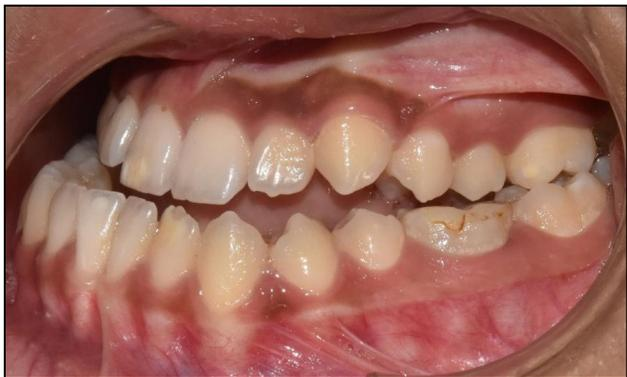

Stage



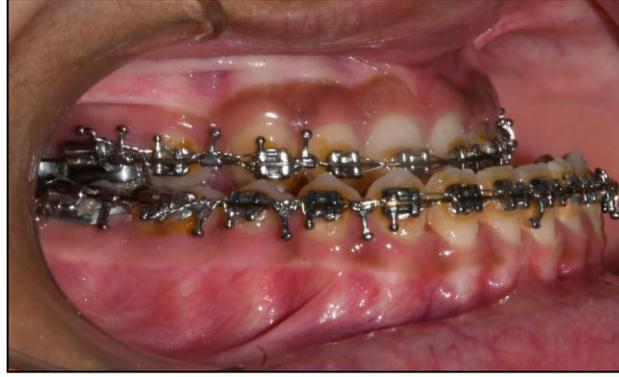

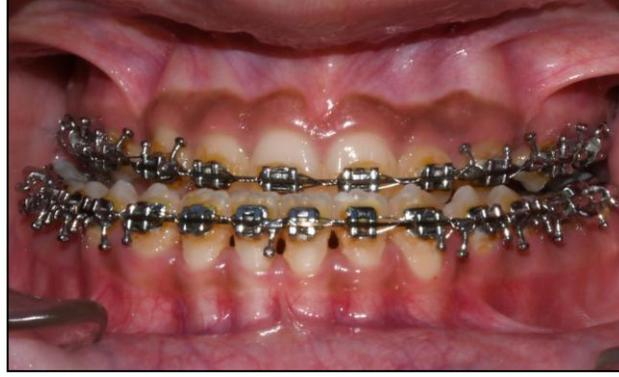

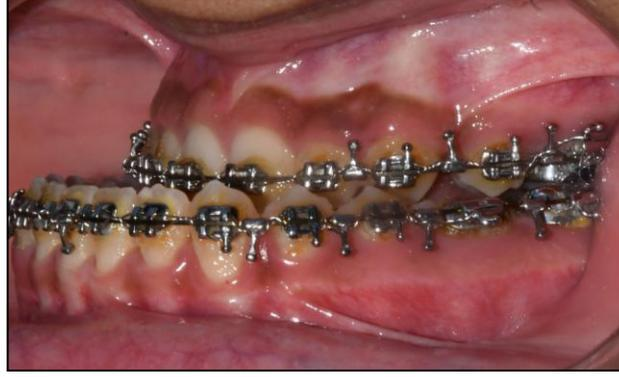

POST-TREATMENT



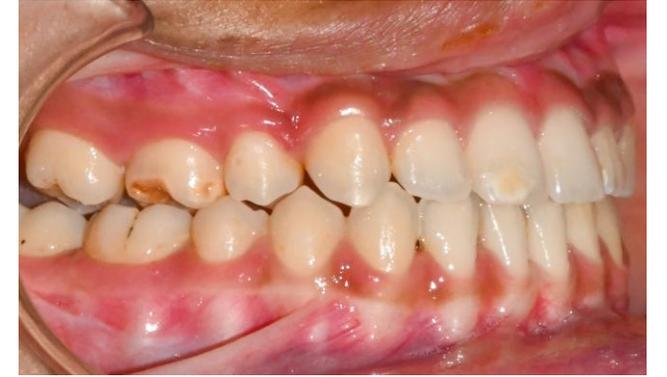

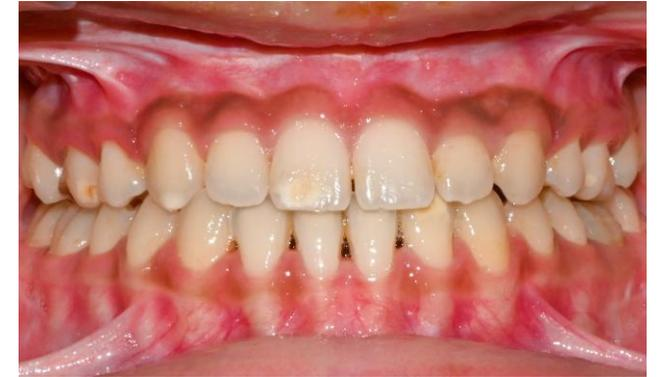

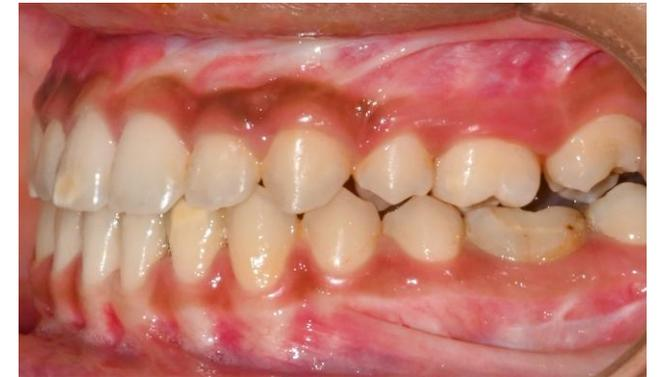

Pre-treatment



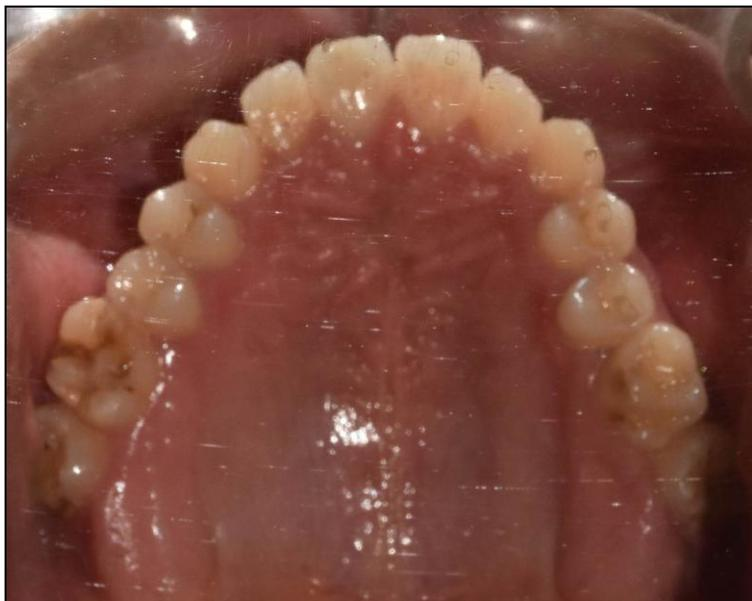

Stage



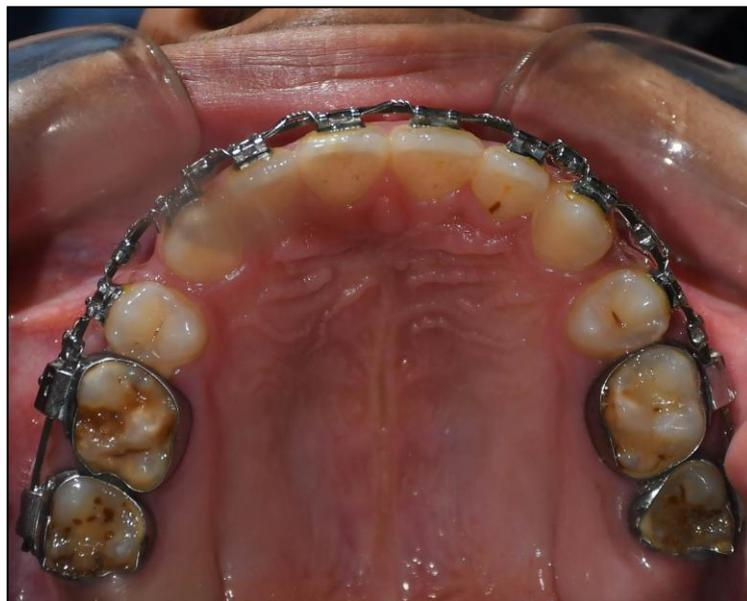

POST-TREATMENT



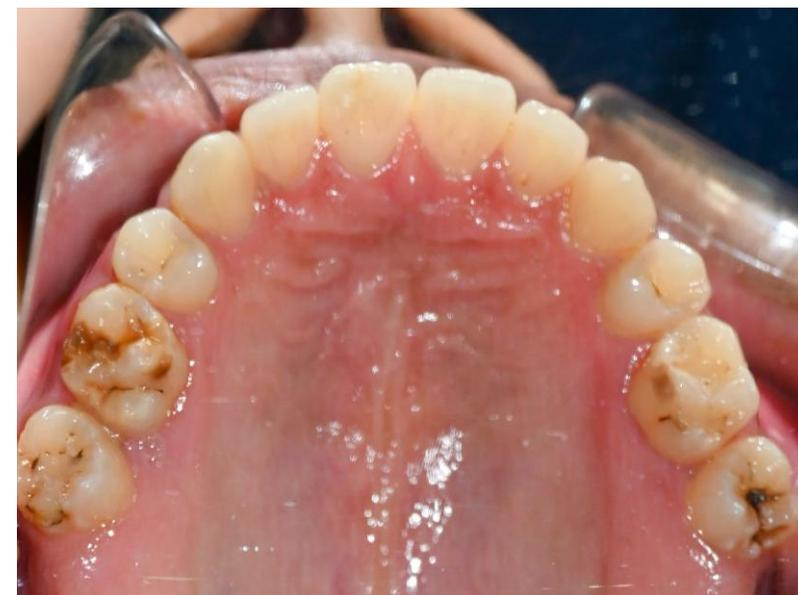

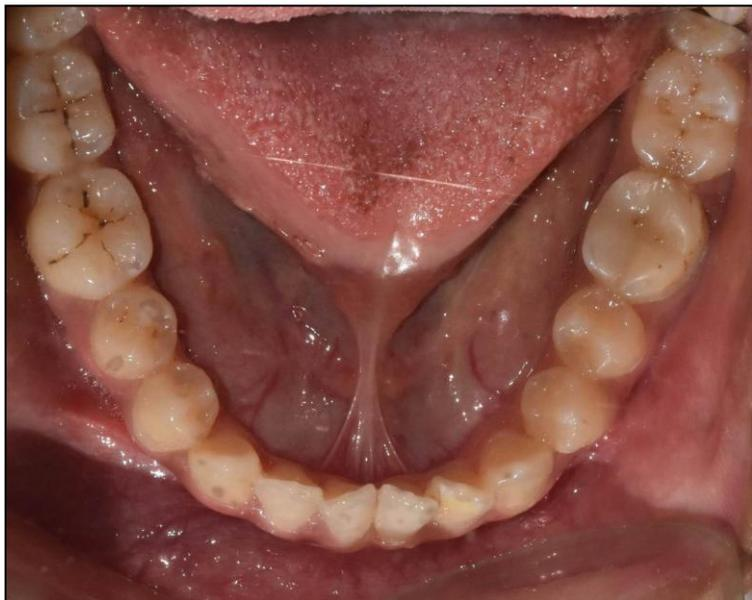

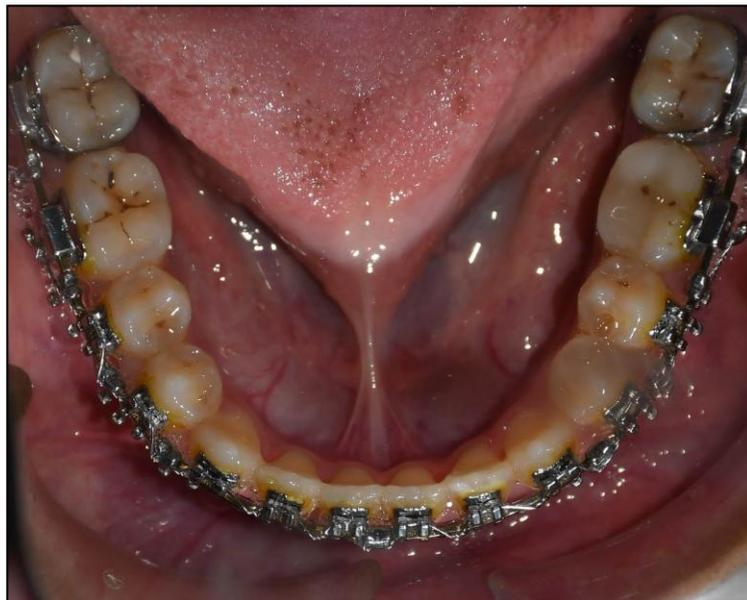

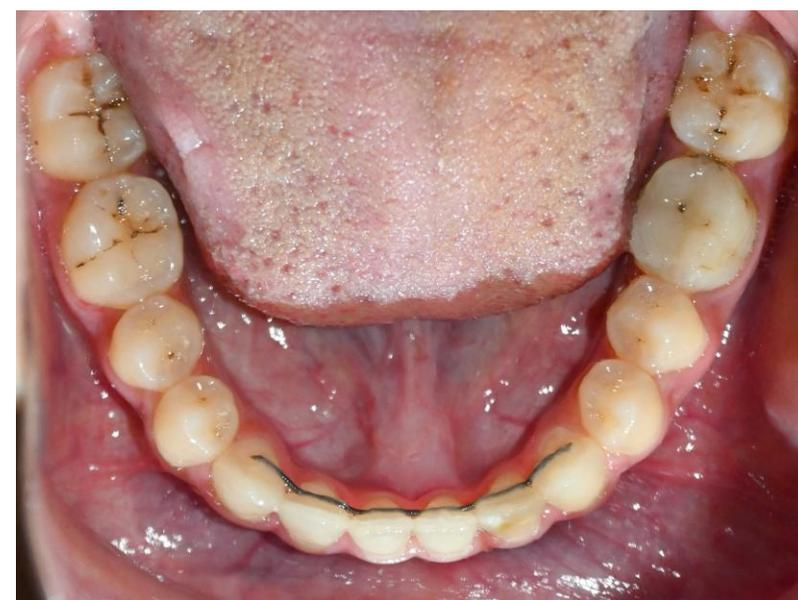

Pre-Treatment



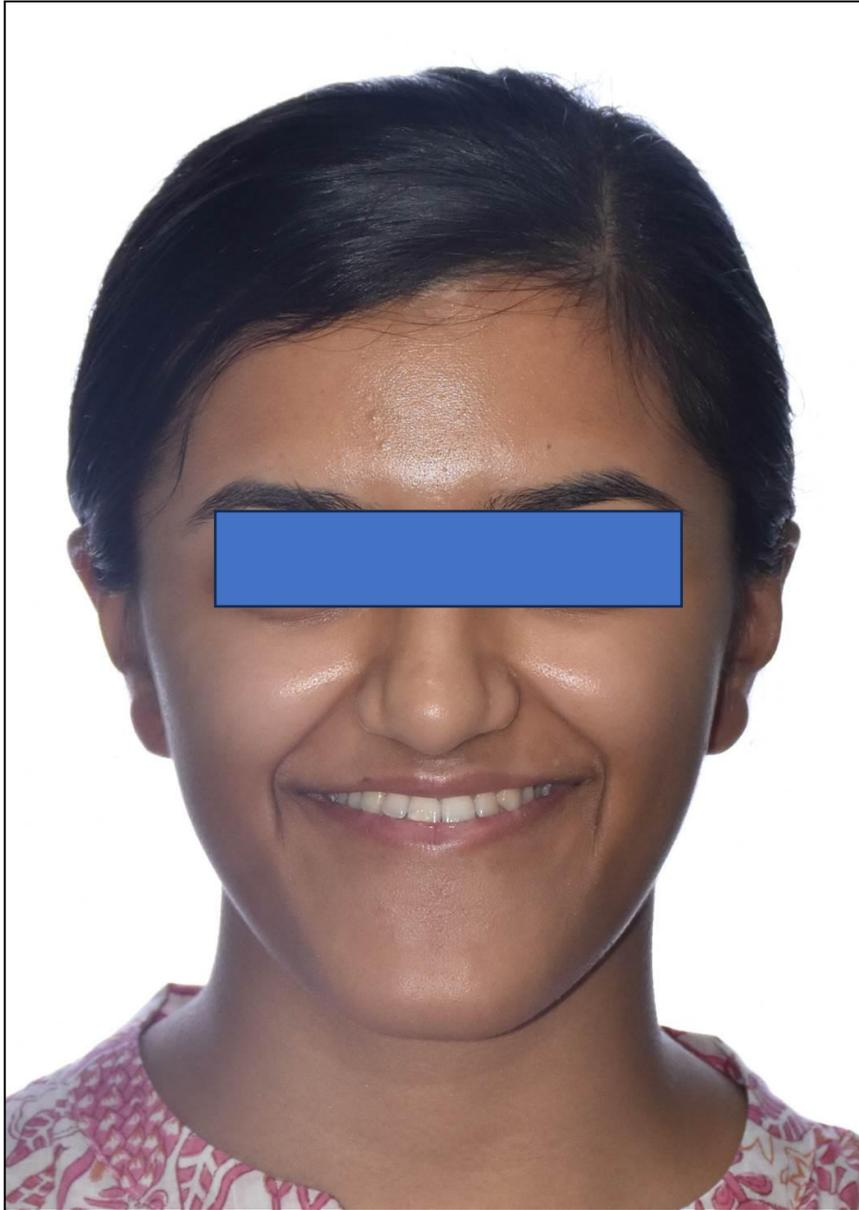

Post-Treatment



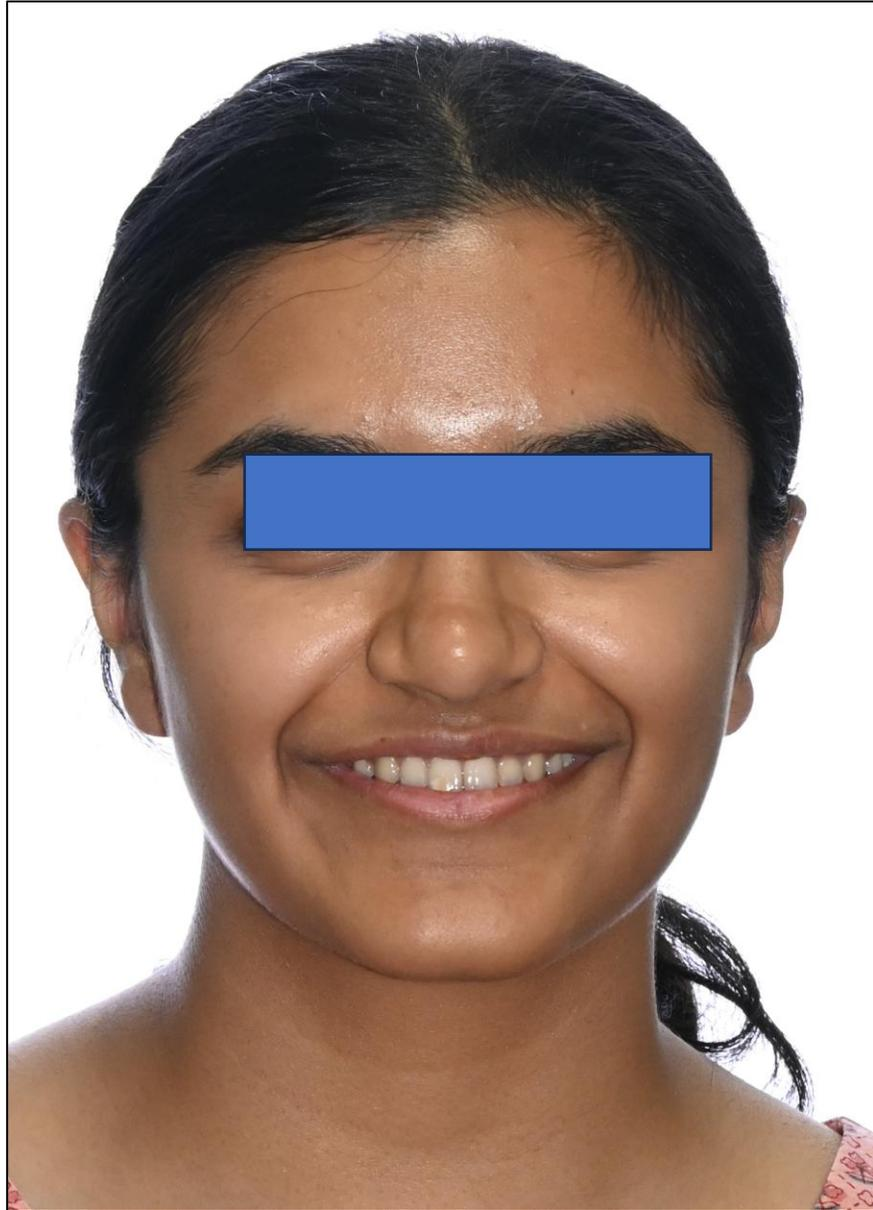

Pre-Treatment

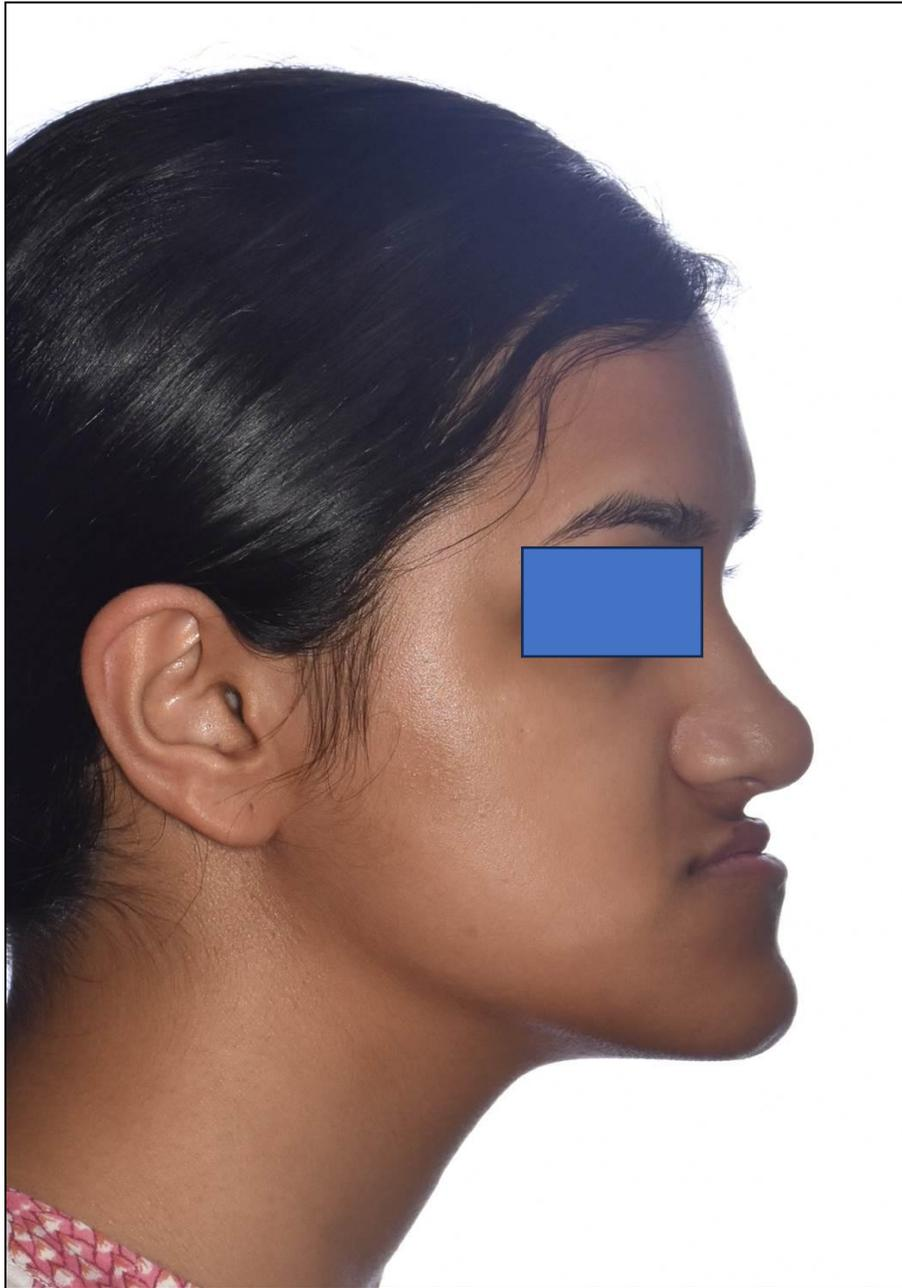

Post-Treatment



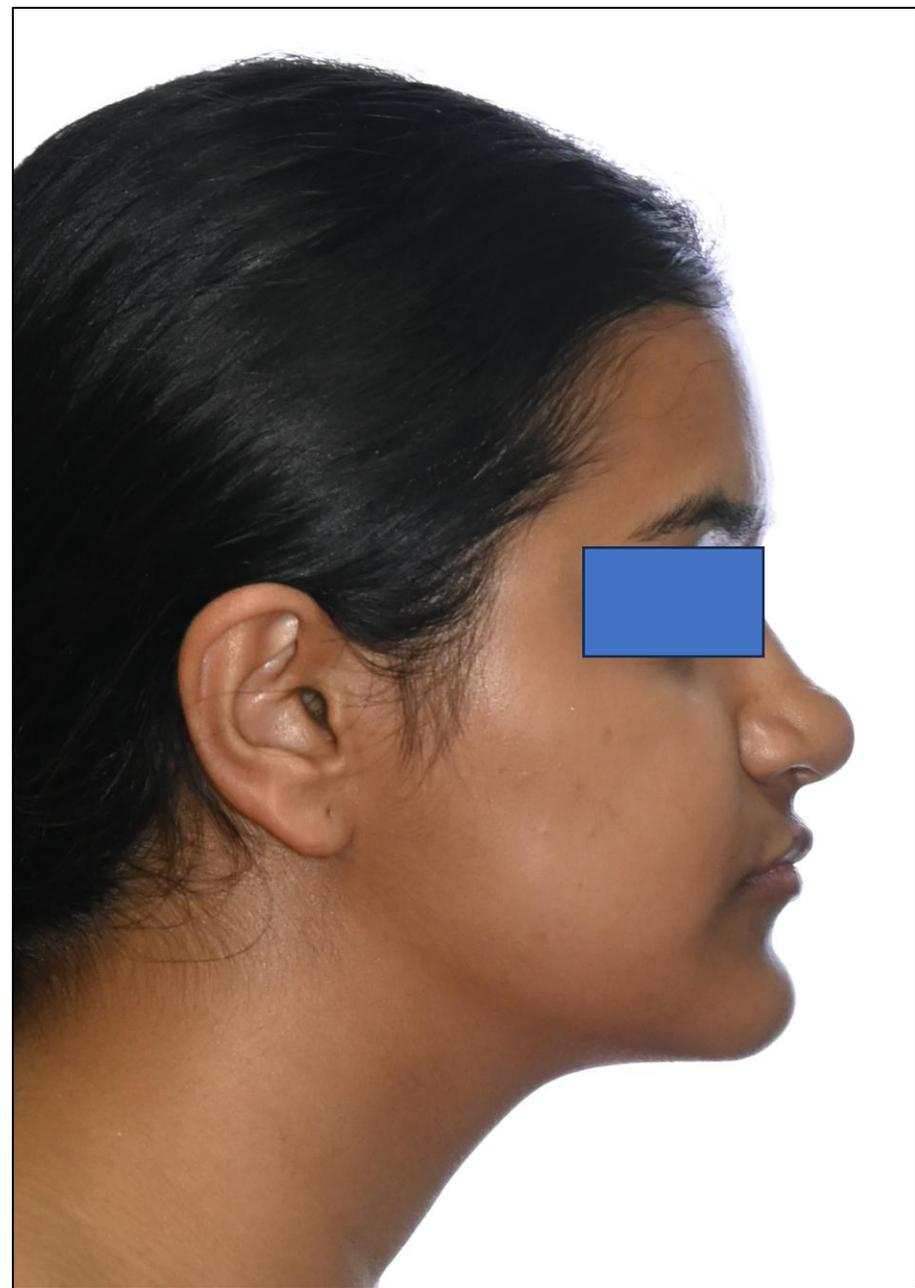

Pre-Surgical

Face bow Recording



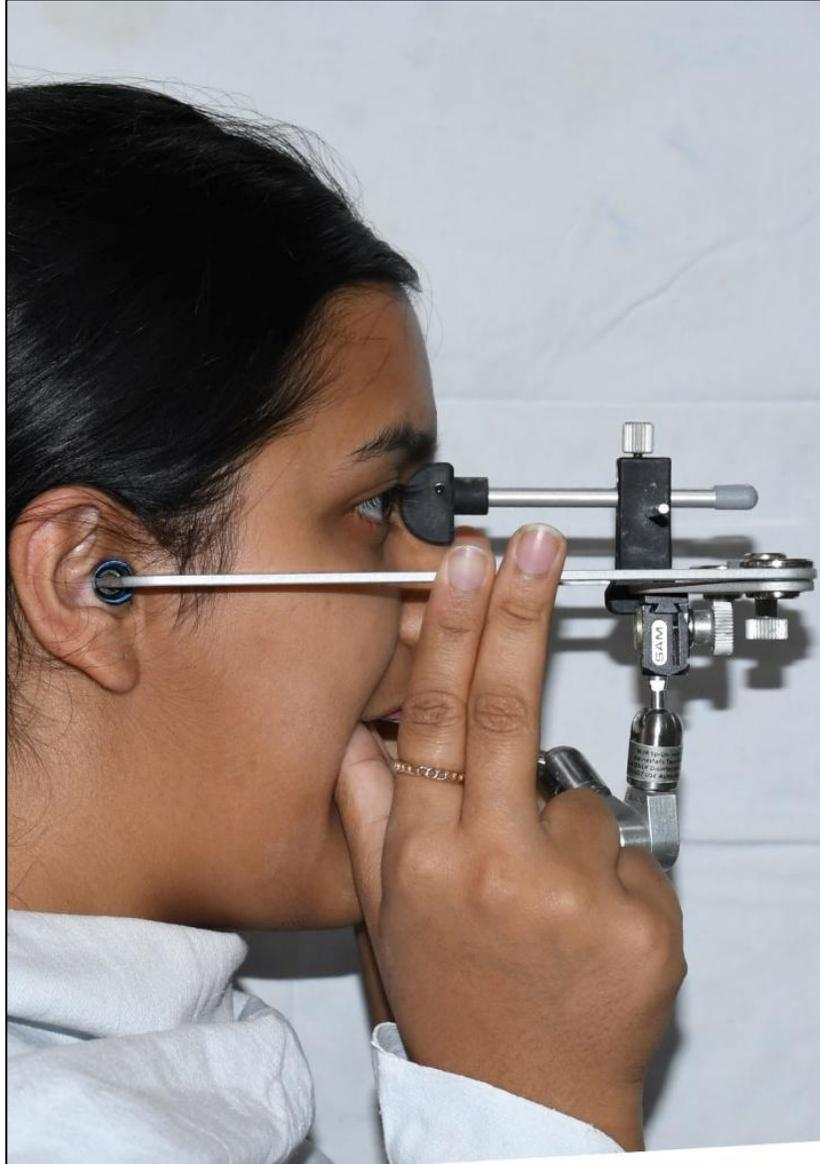

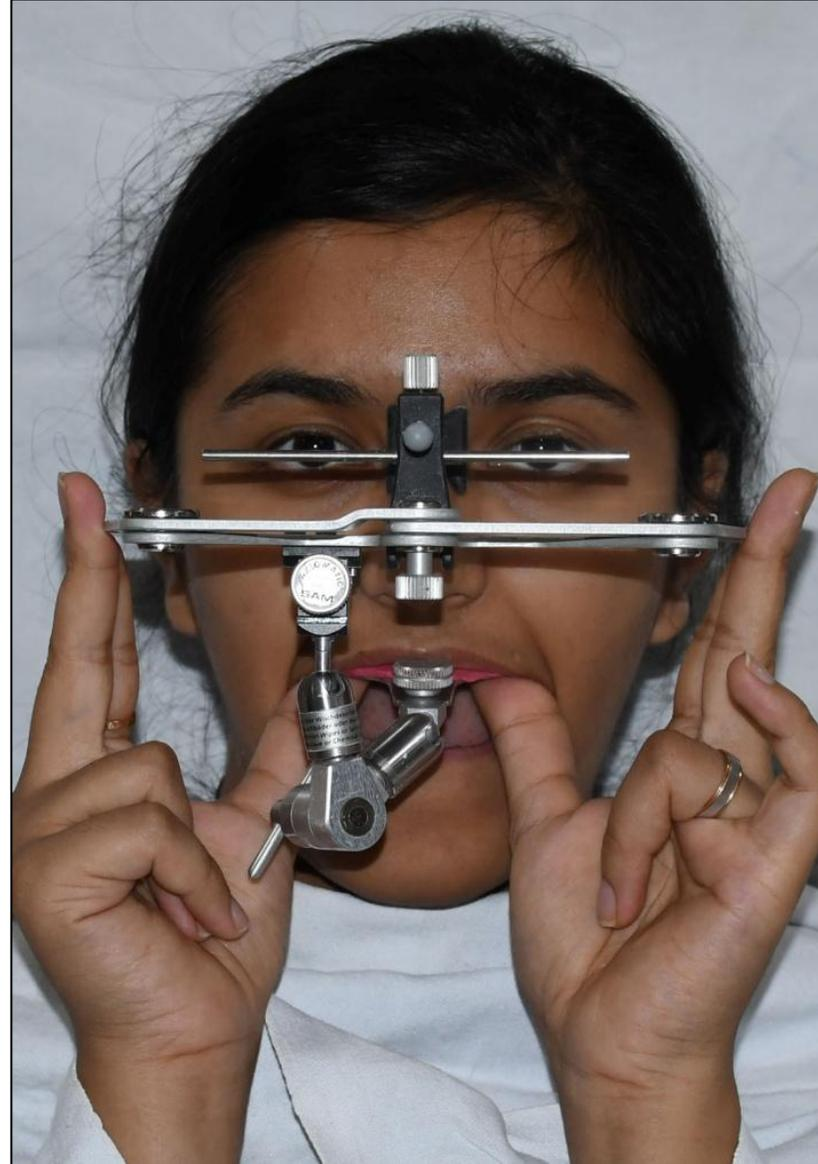

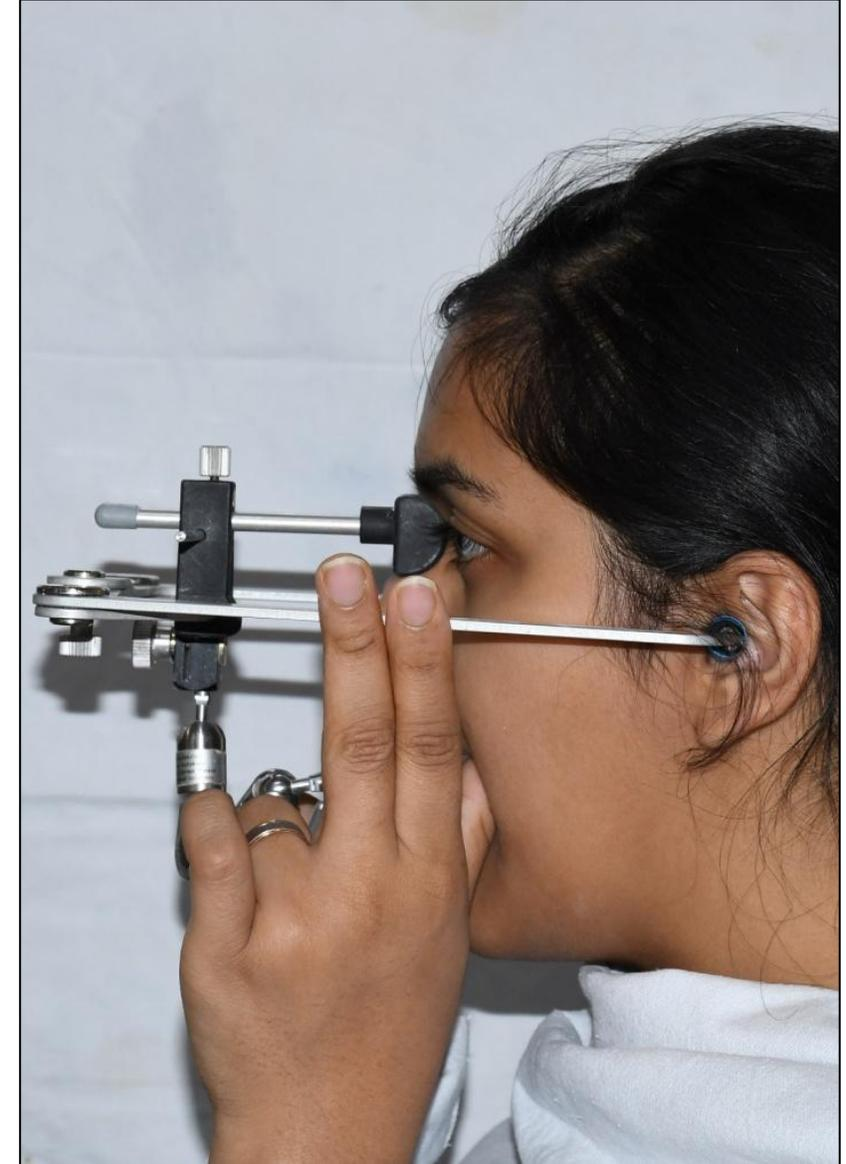

Pre-Surgical

Articulation with Face-bow Transfer

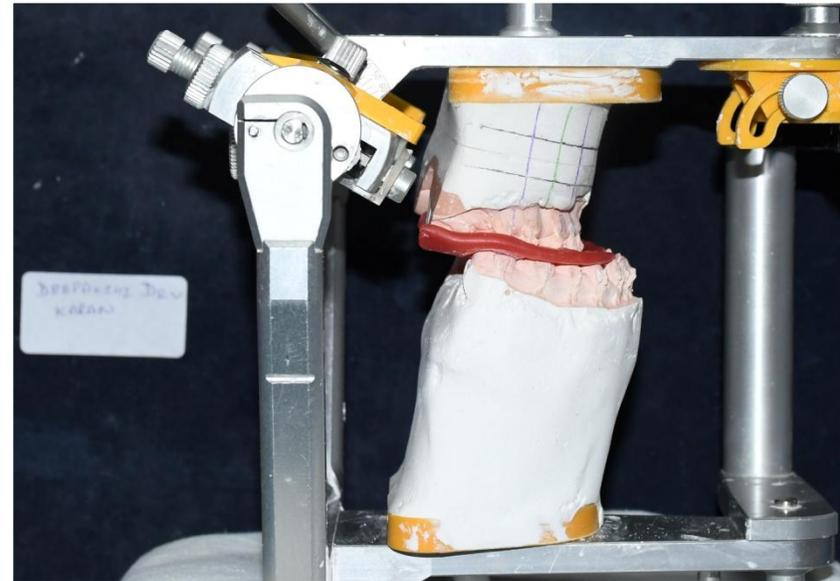

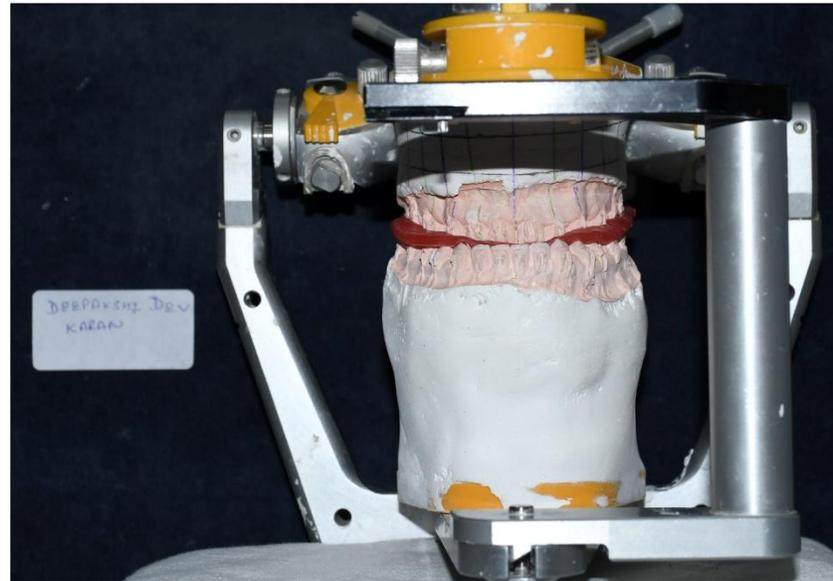

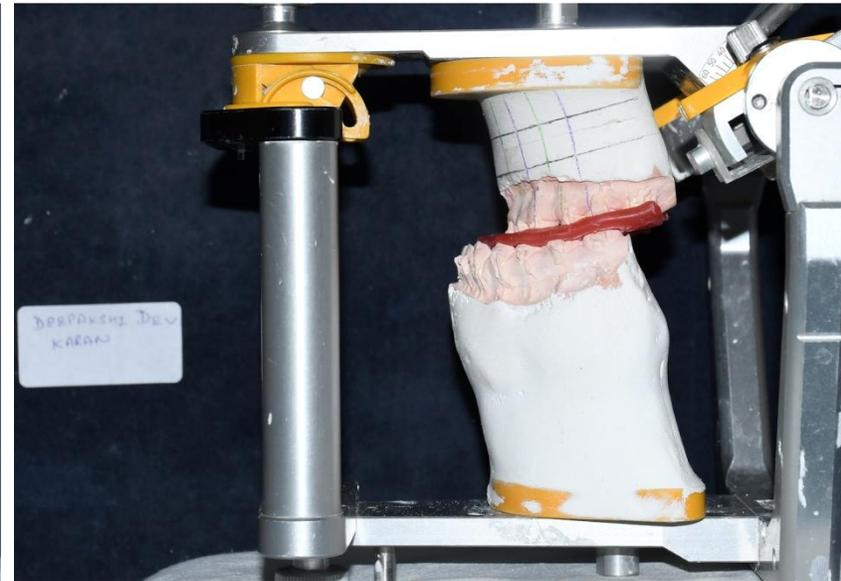

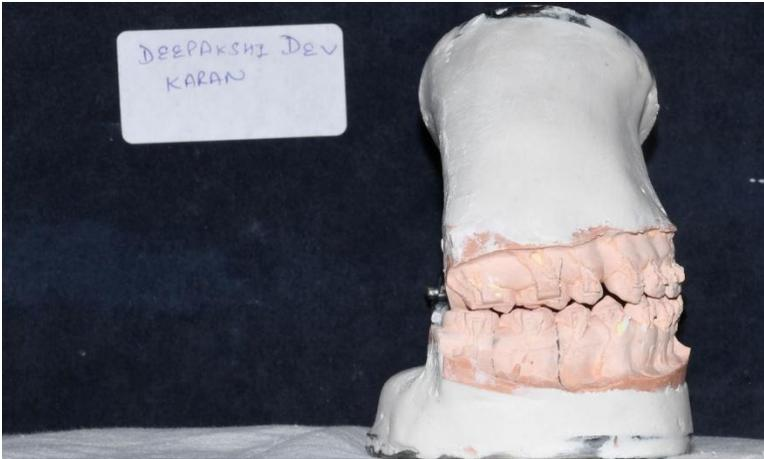

Pre-Surgical



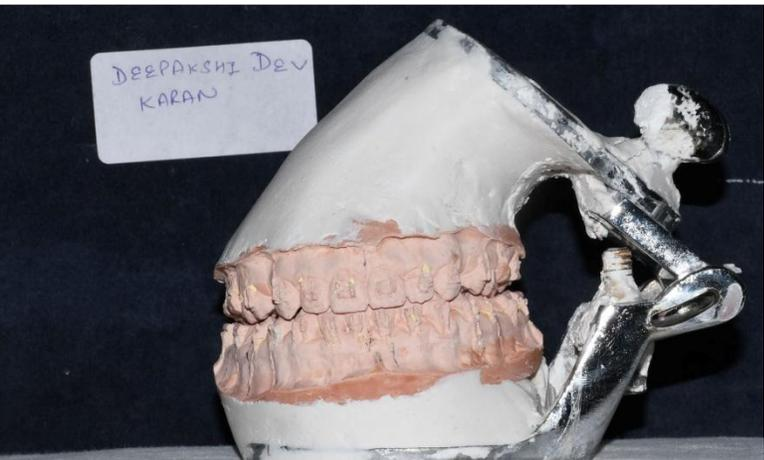

Final Splint



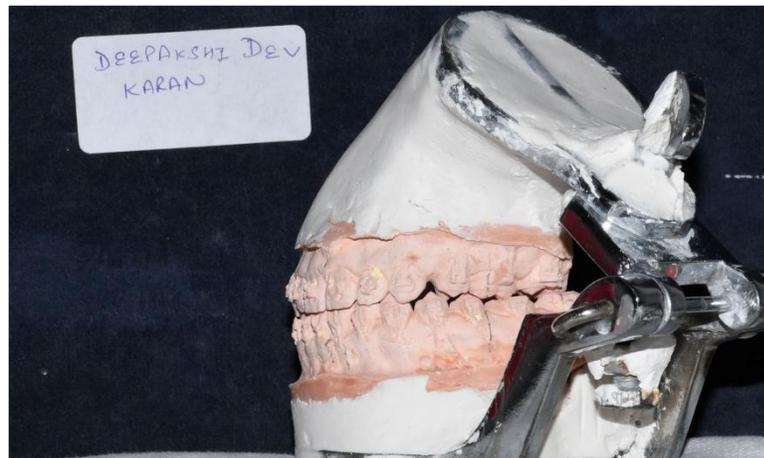

Maxillary advancement 7 mm
Mandible –
6 mm (Right)
7 mm
Midline – 3 mm



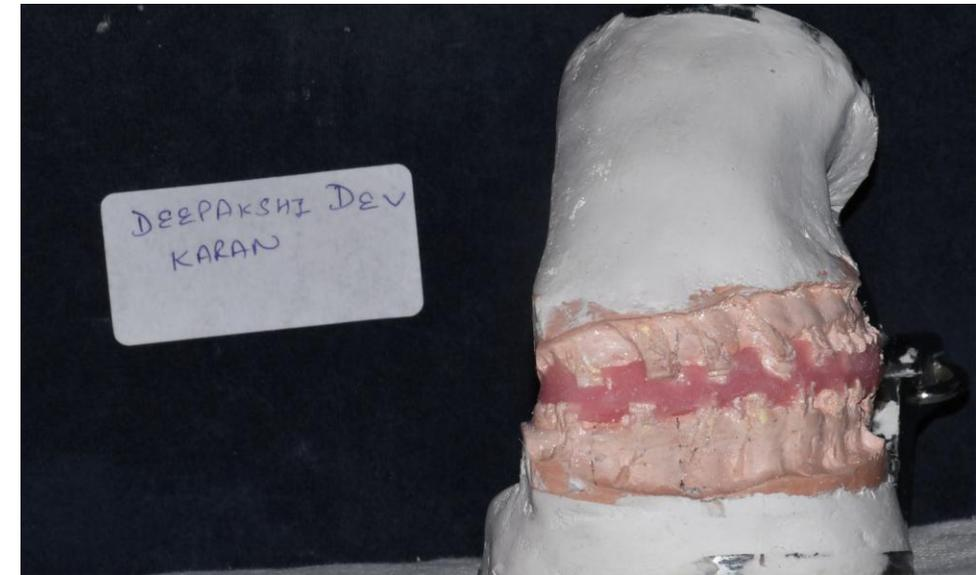

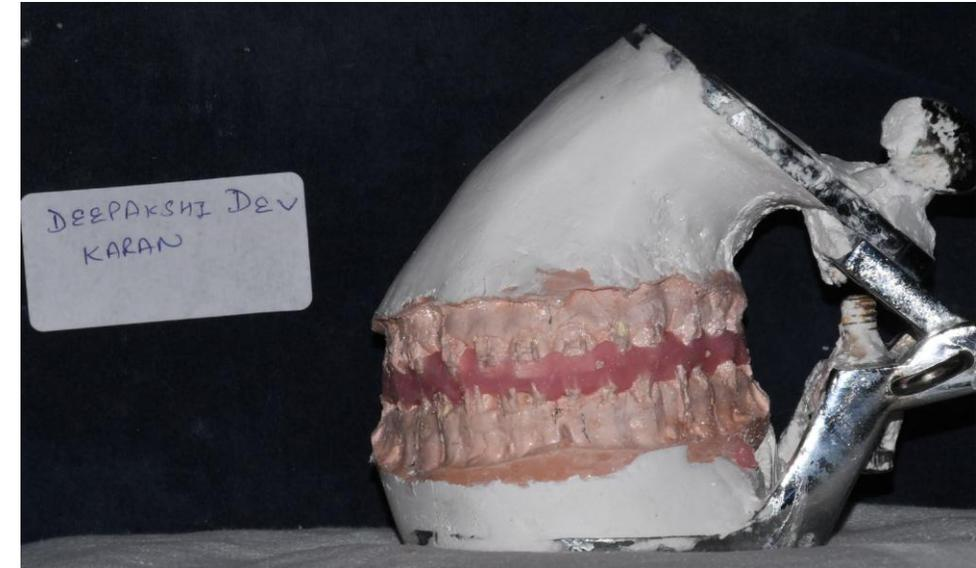

Pre-Surgical



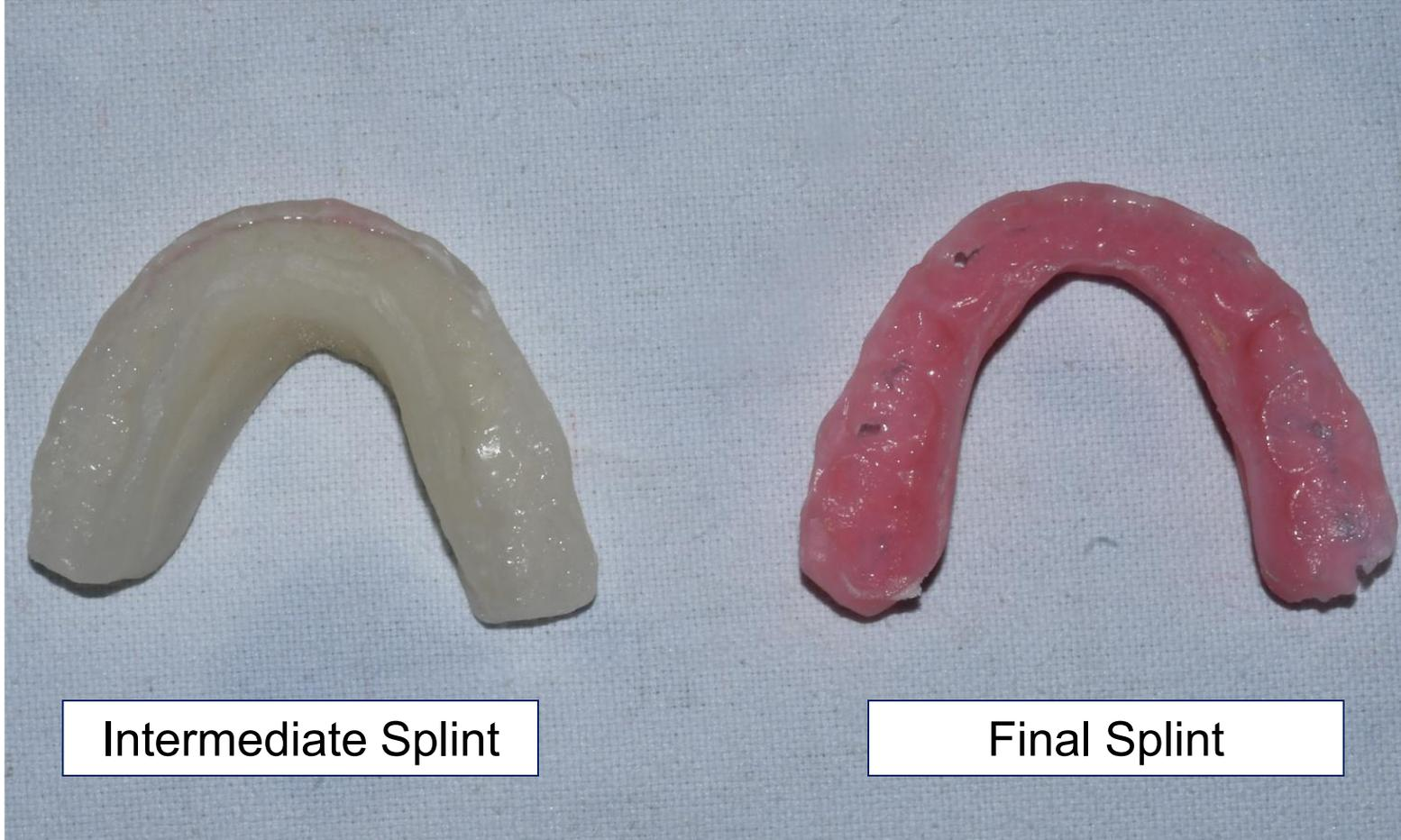

Intermediate Splint

Final Splint

Intra-Operative Photographs



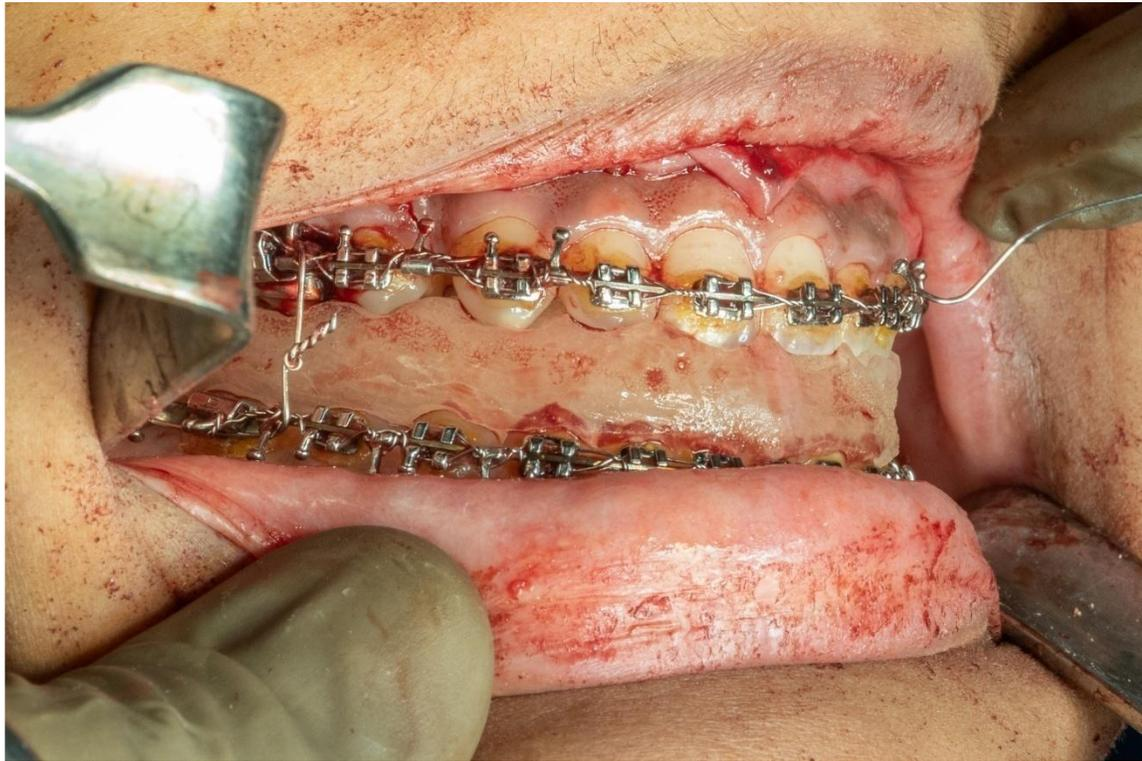

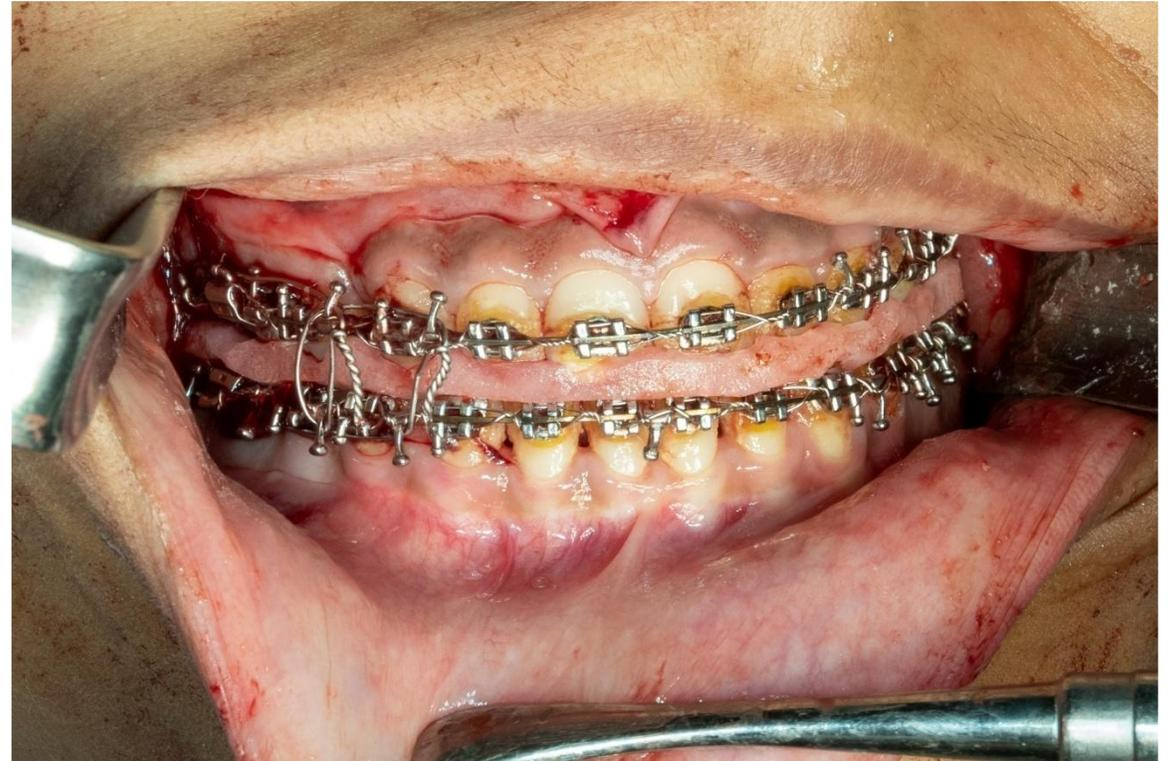

Intra-Operative Photographs



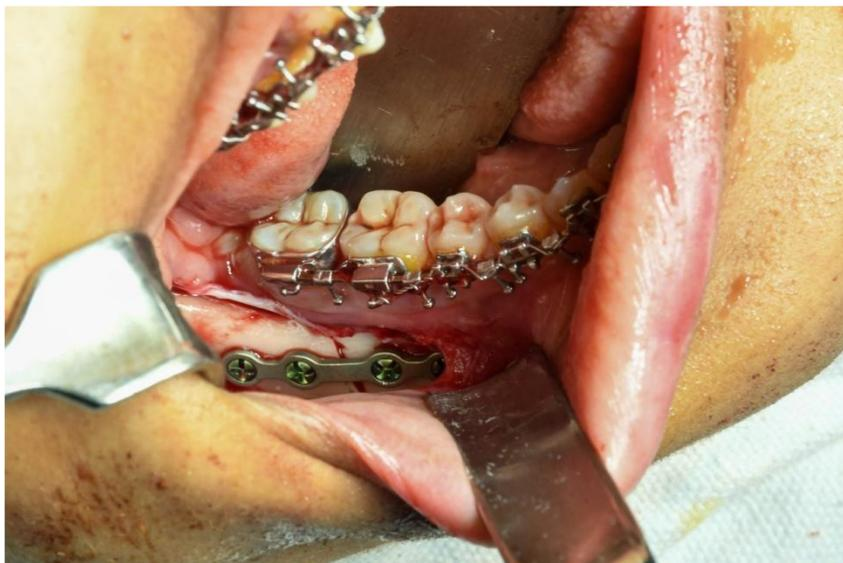

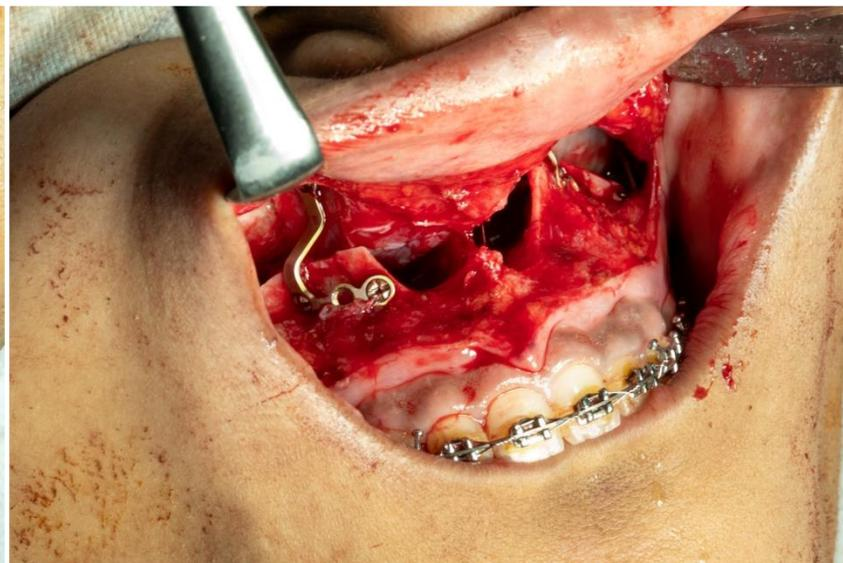

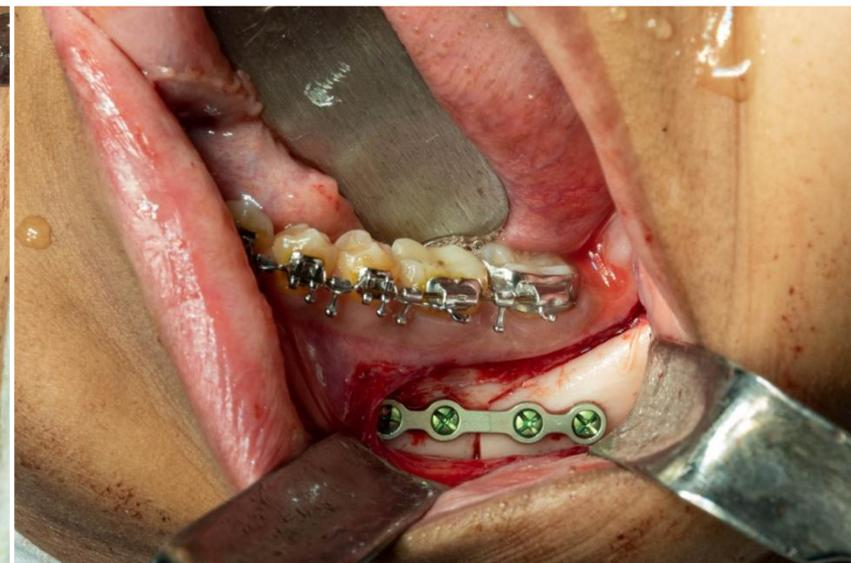

Sakshi Sharma
18/F

Pre-treatment

Stage

POST-TREATMENT



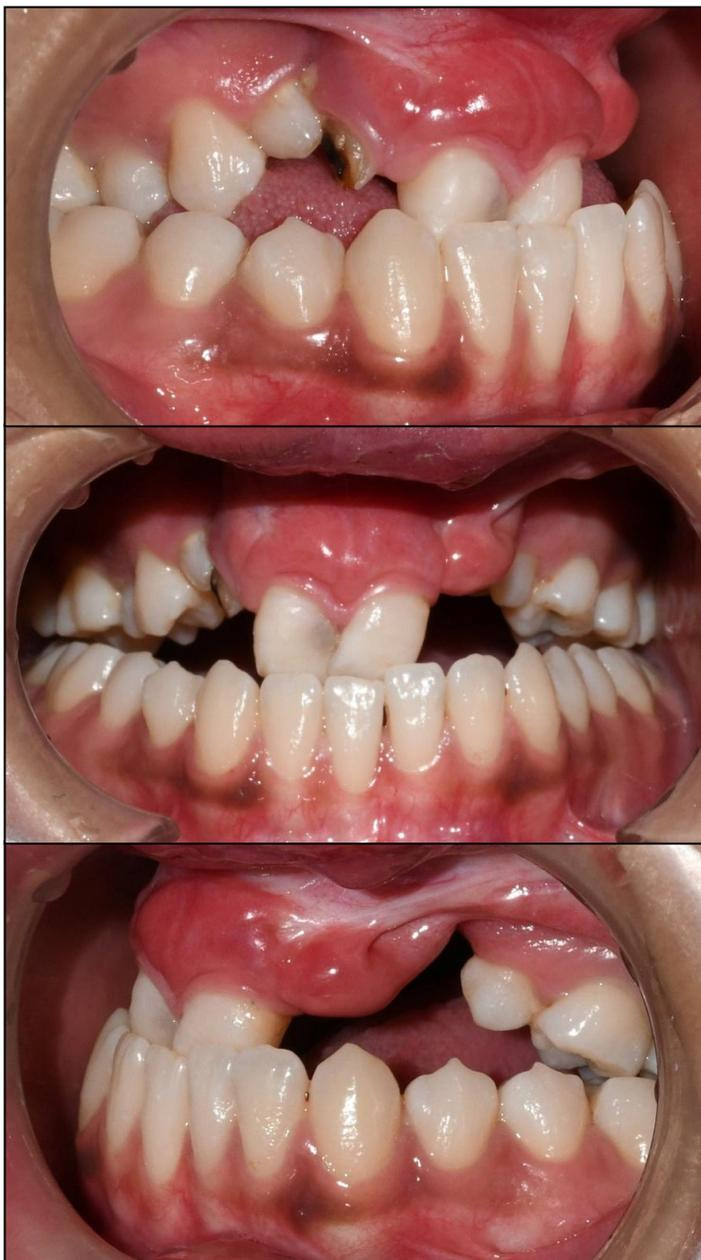

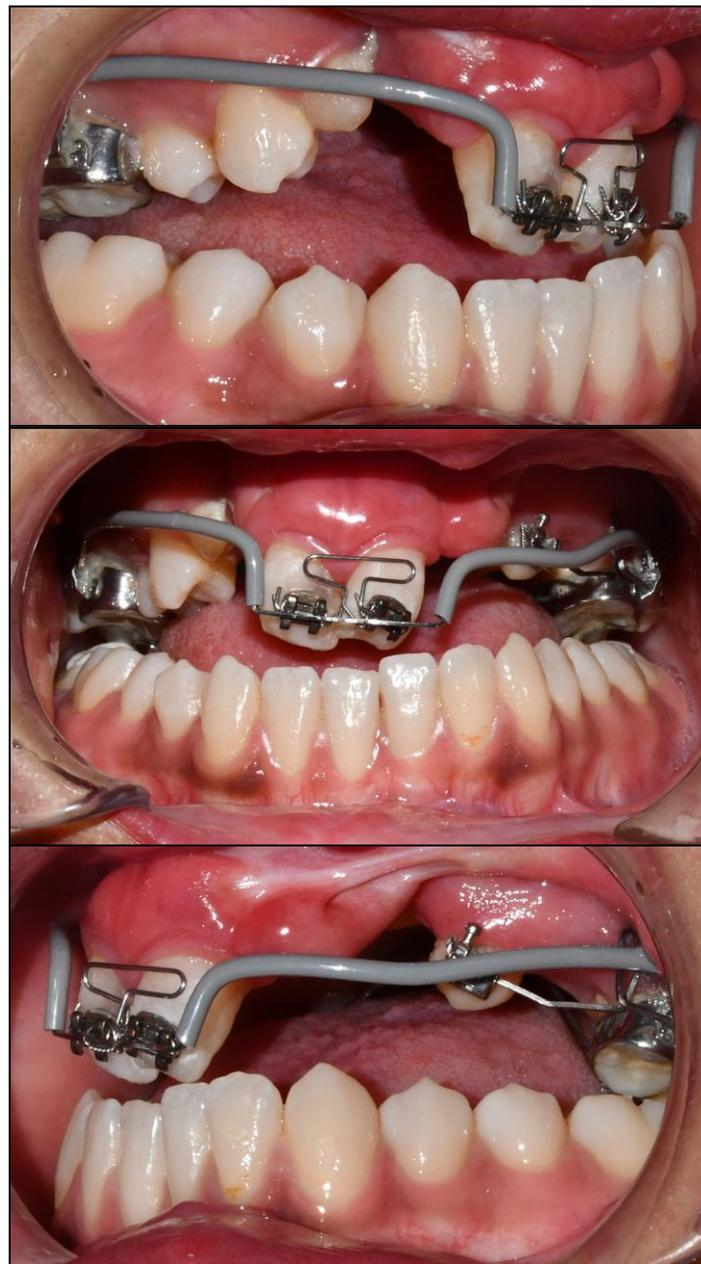

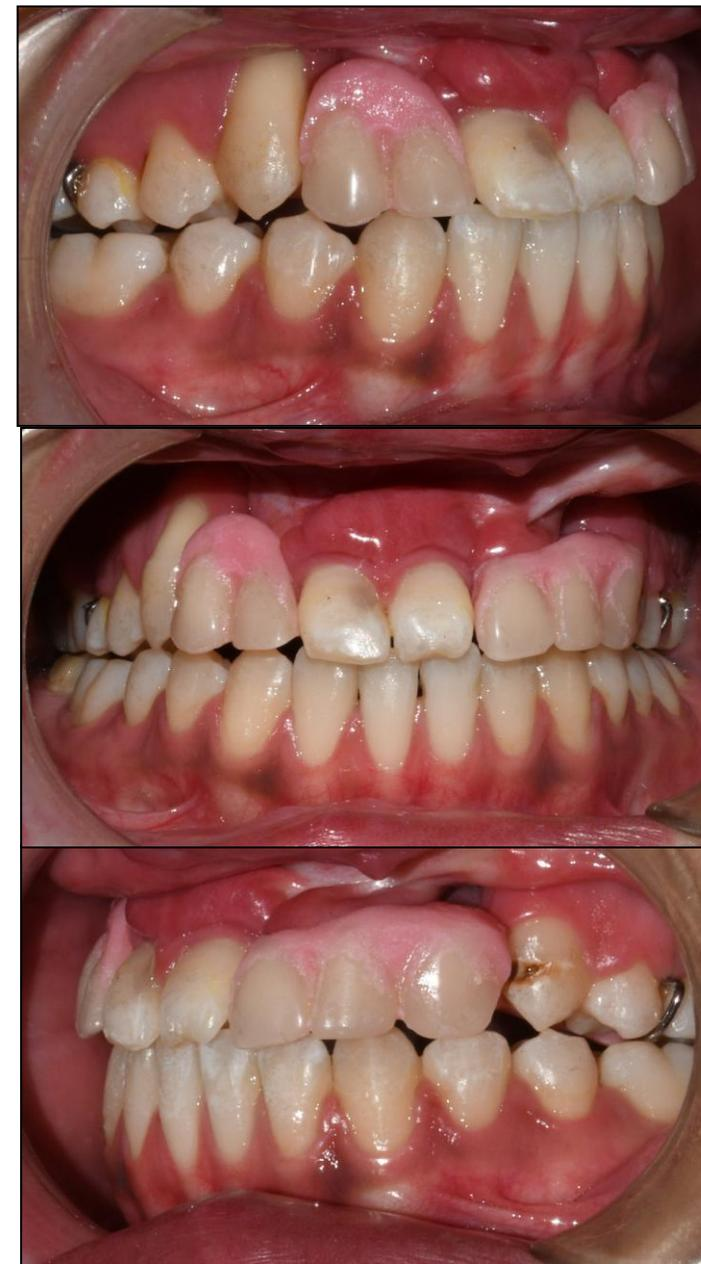

Pre-treatment



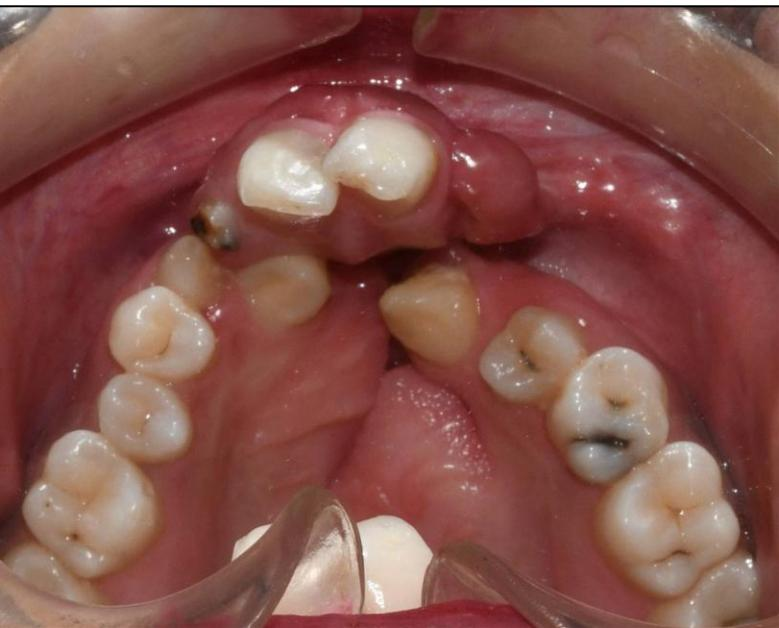

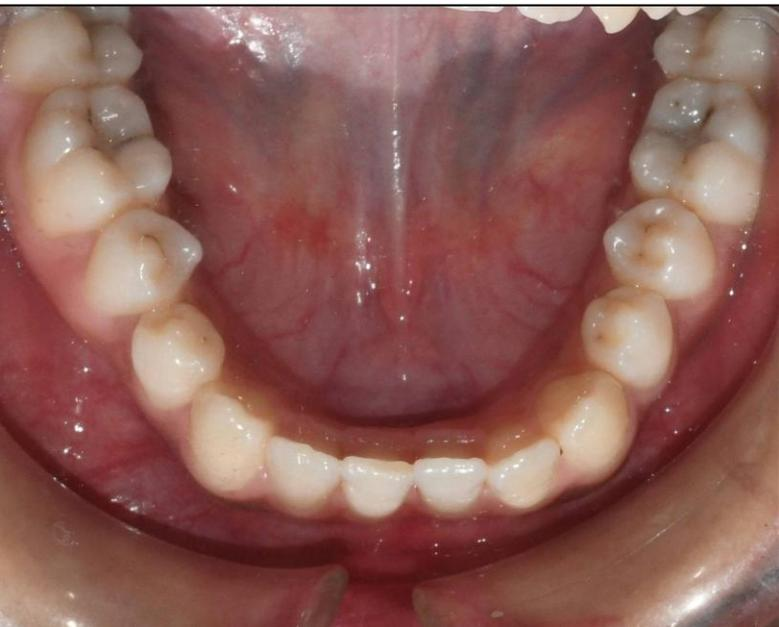

Stage



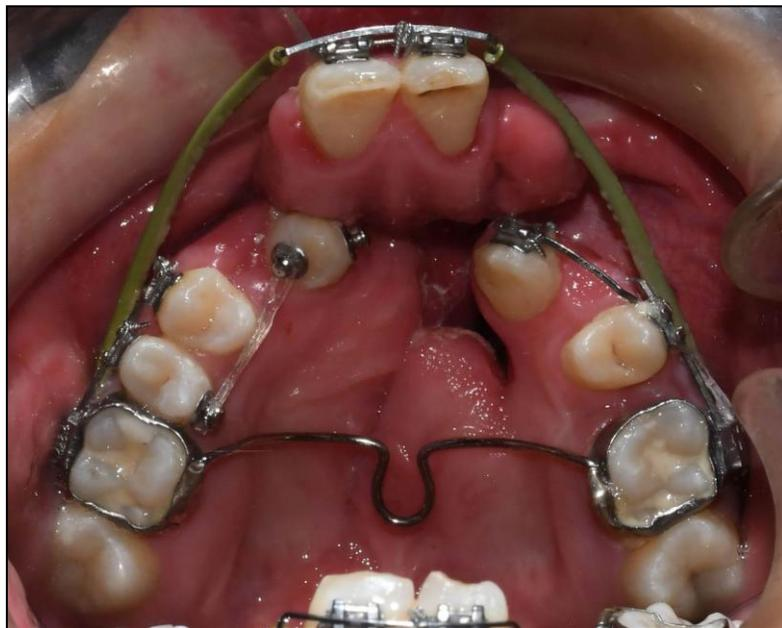

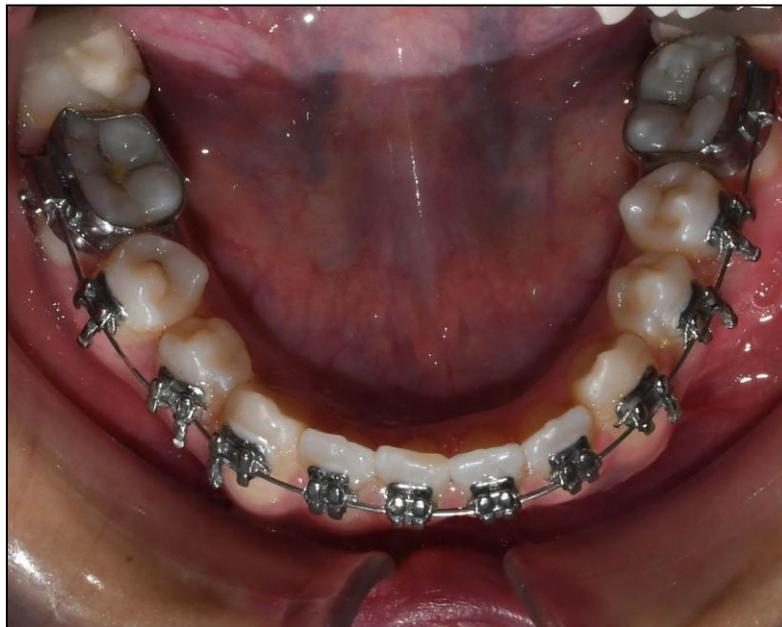

POST-TREATMENT



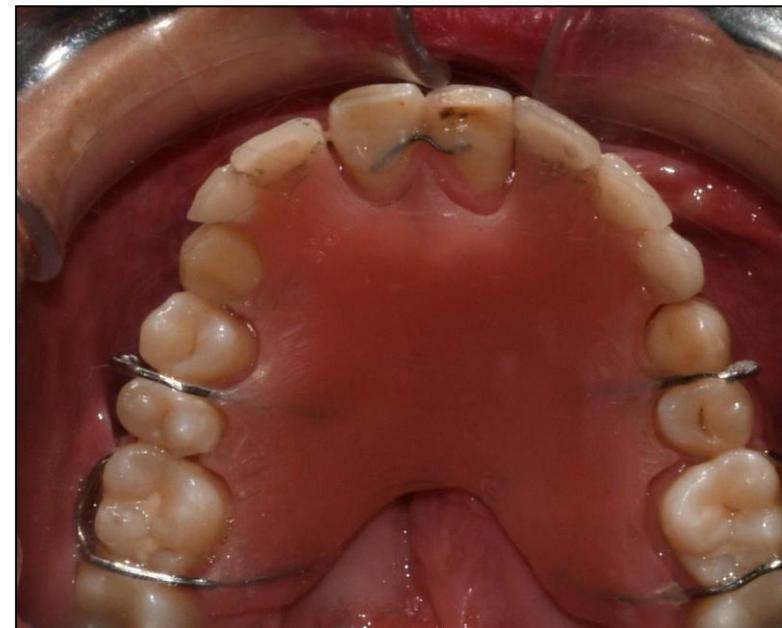

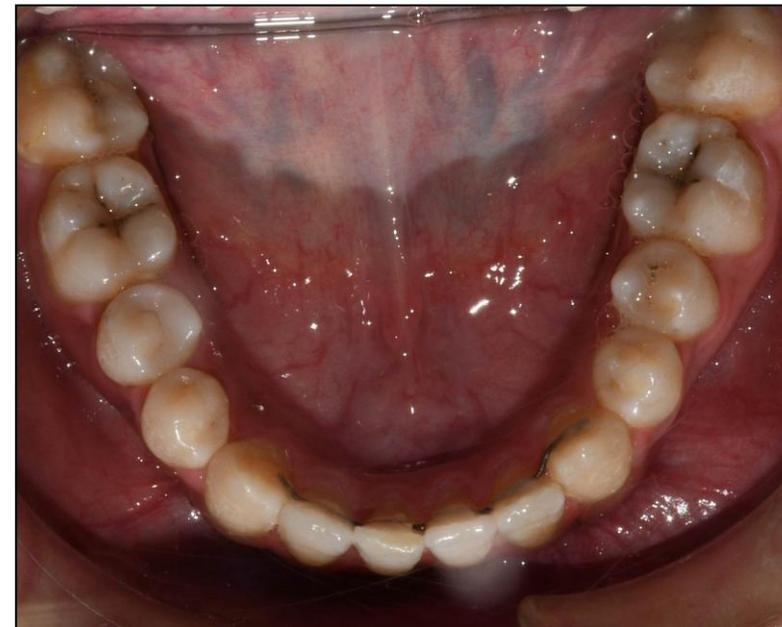

Pre-treatment



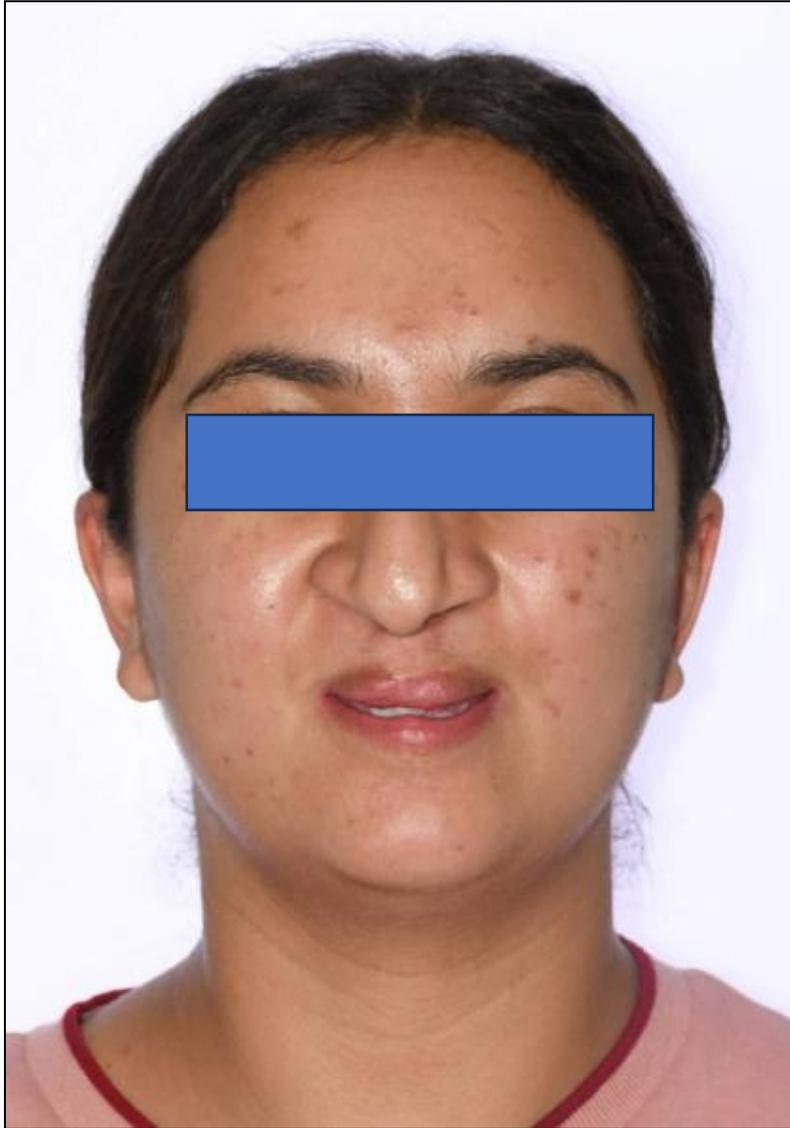

Post-treatment



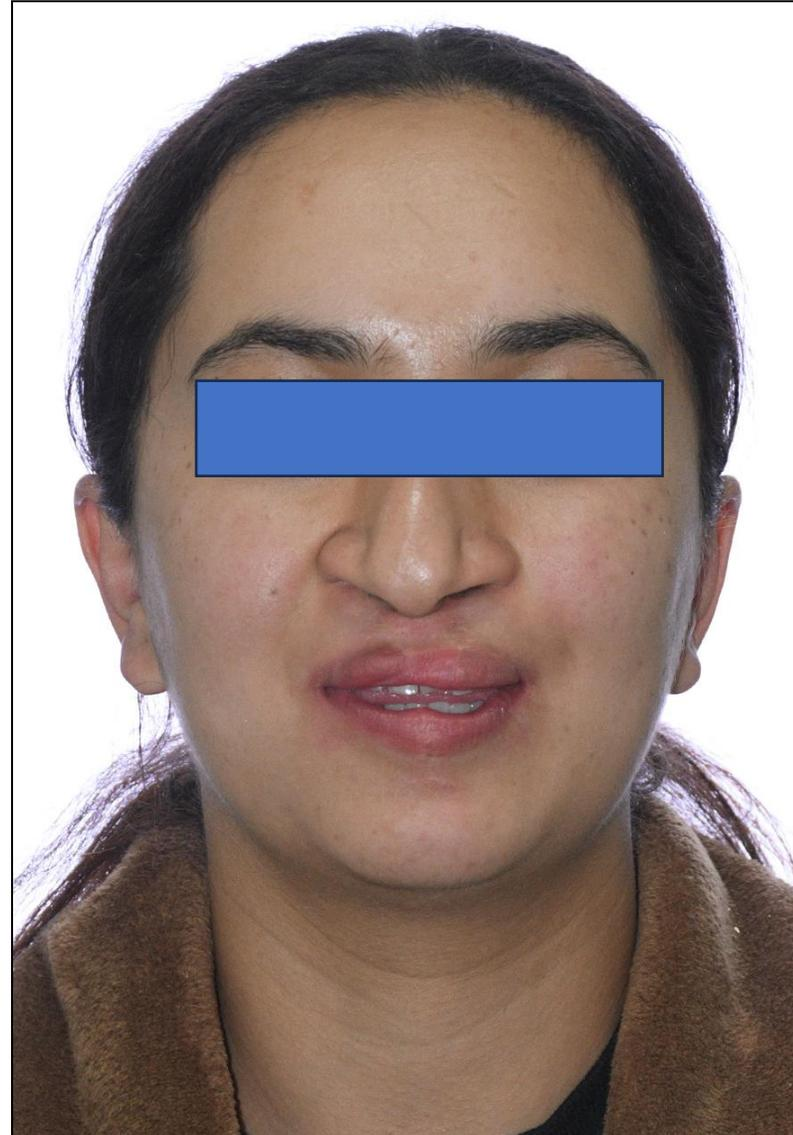

Pre-treatment



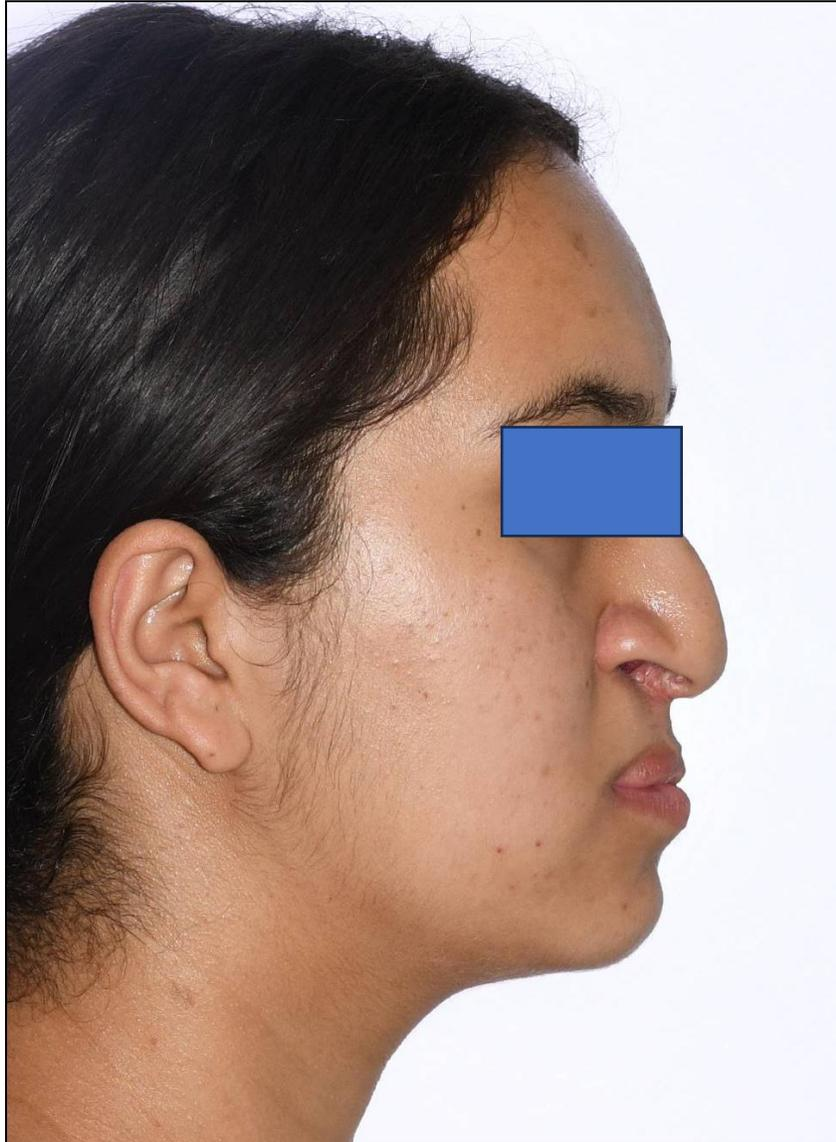

Post-treatment



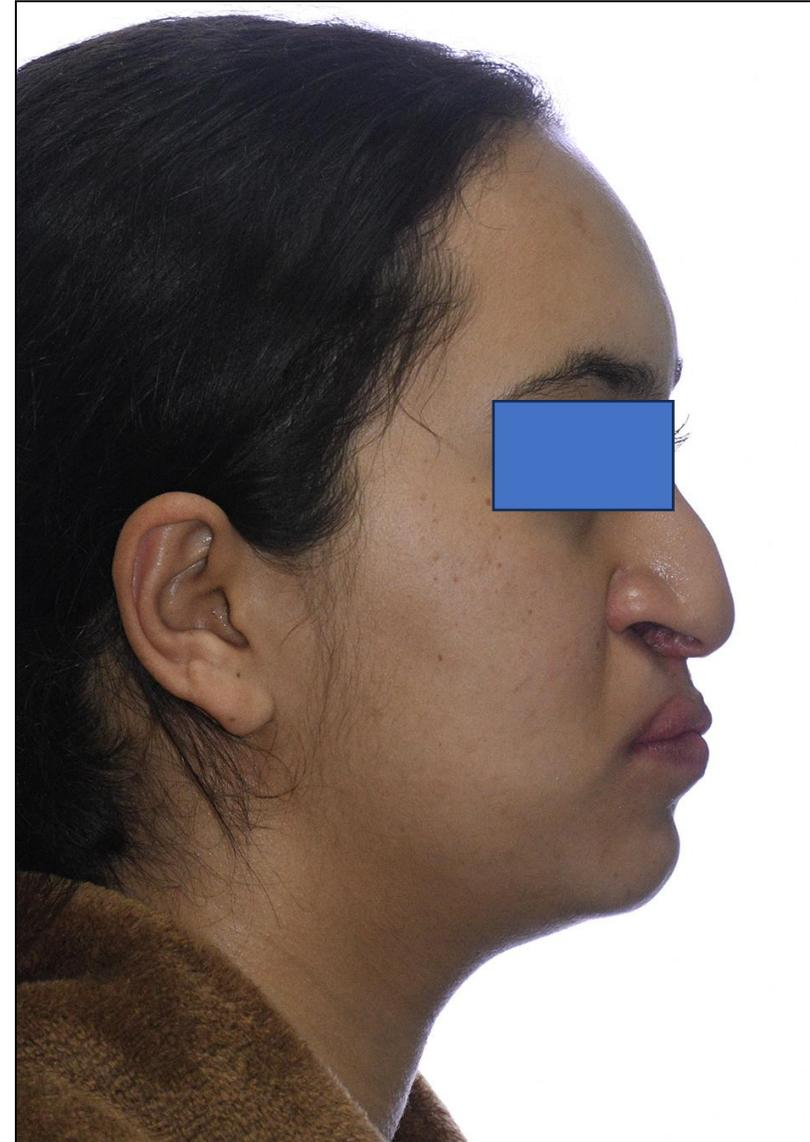

Sukhdeep Kaur
20/F

Backwardly placed upper front teeth

Pre-treatment



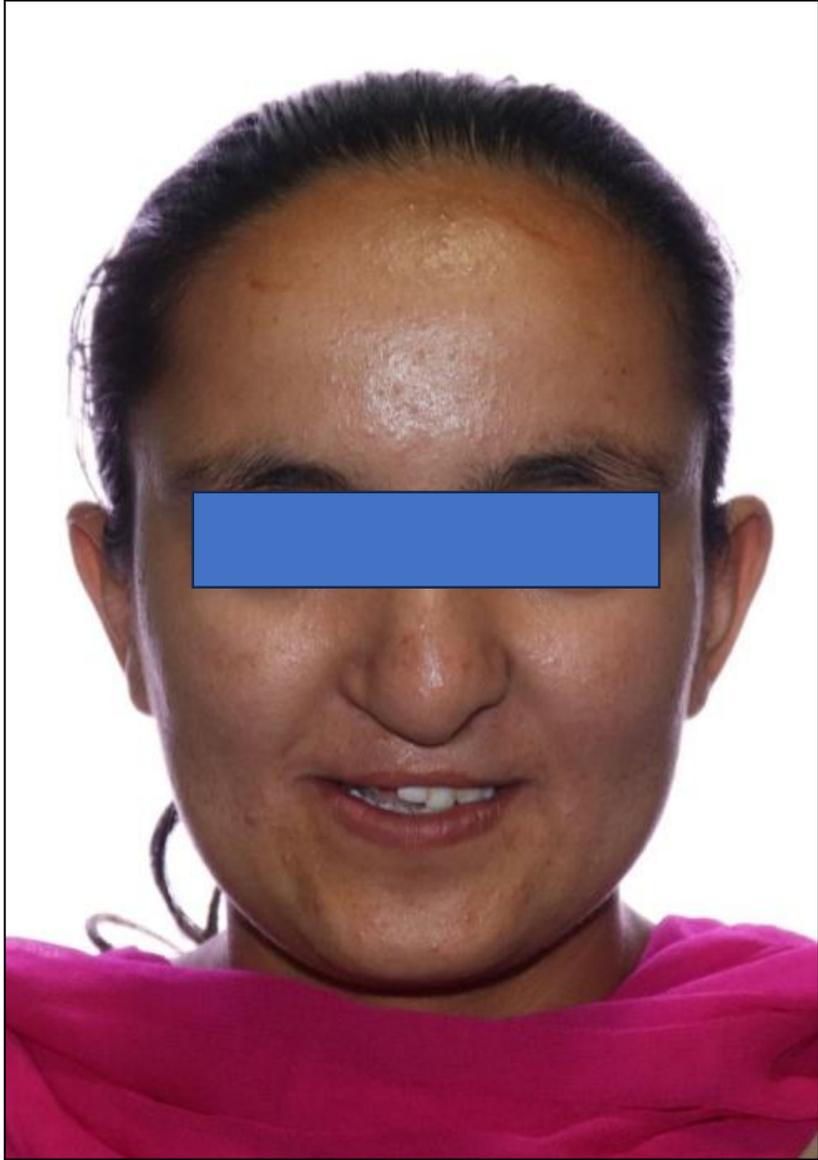

Post-treatment



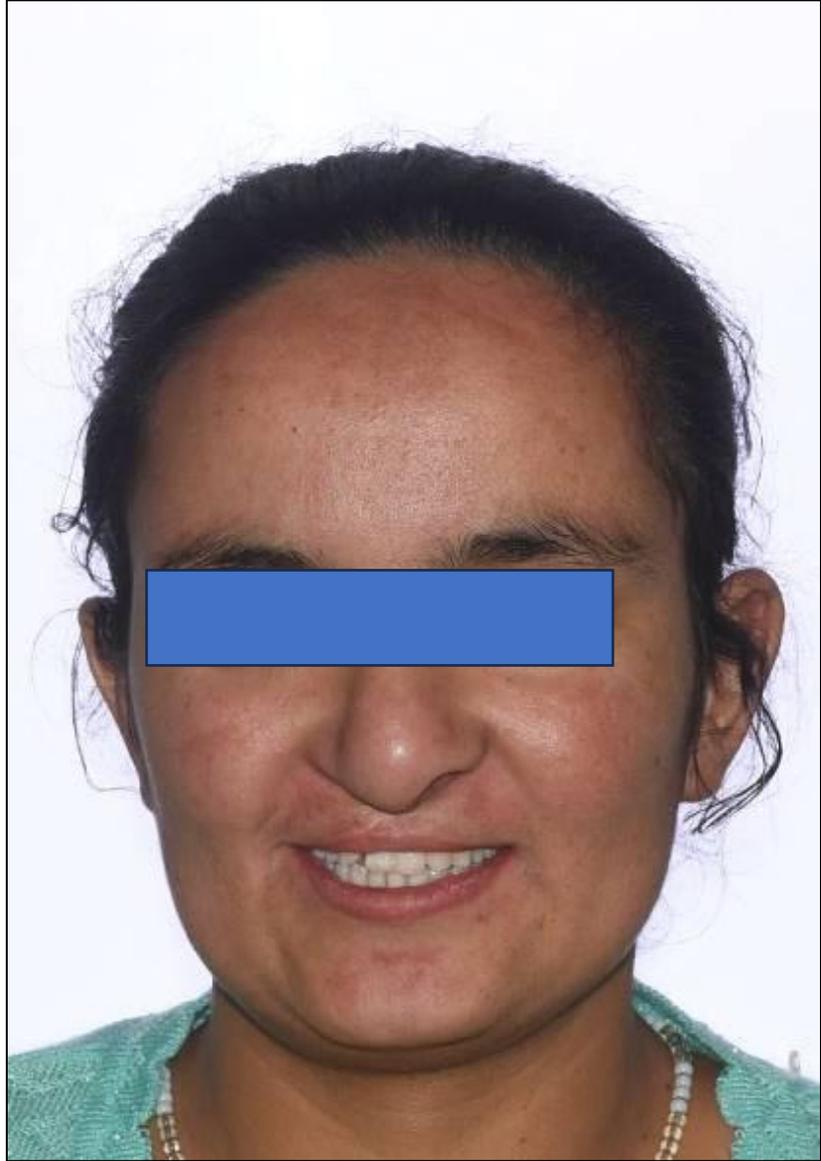

Pre-treatment



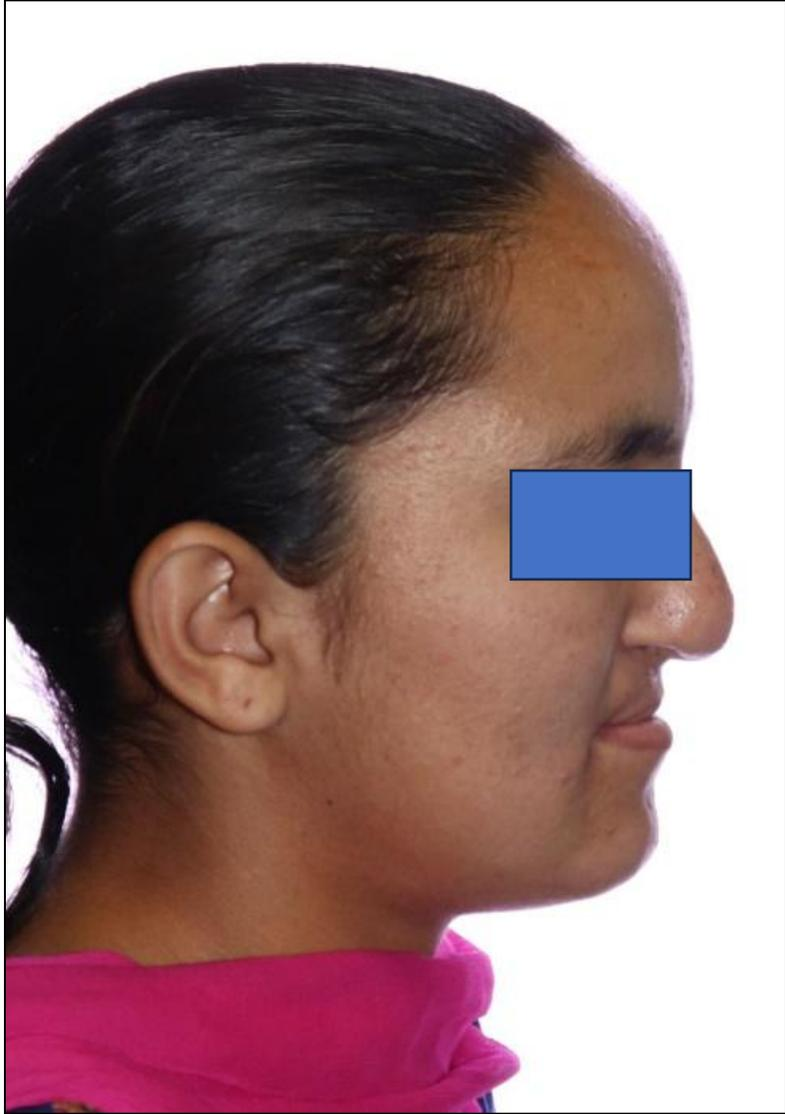

Post-treatment



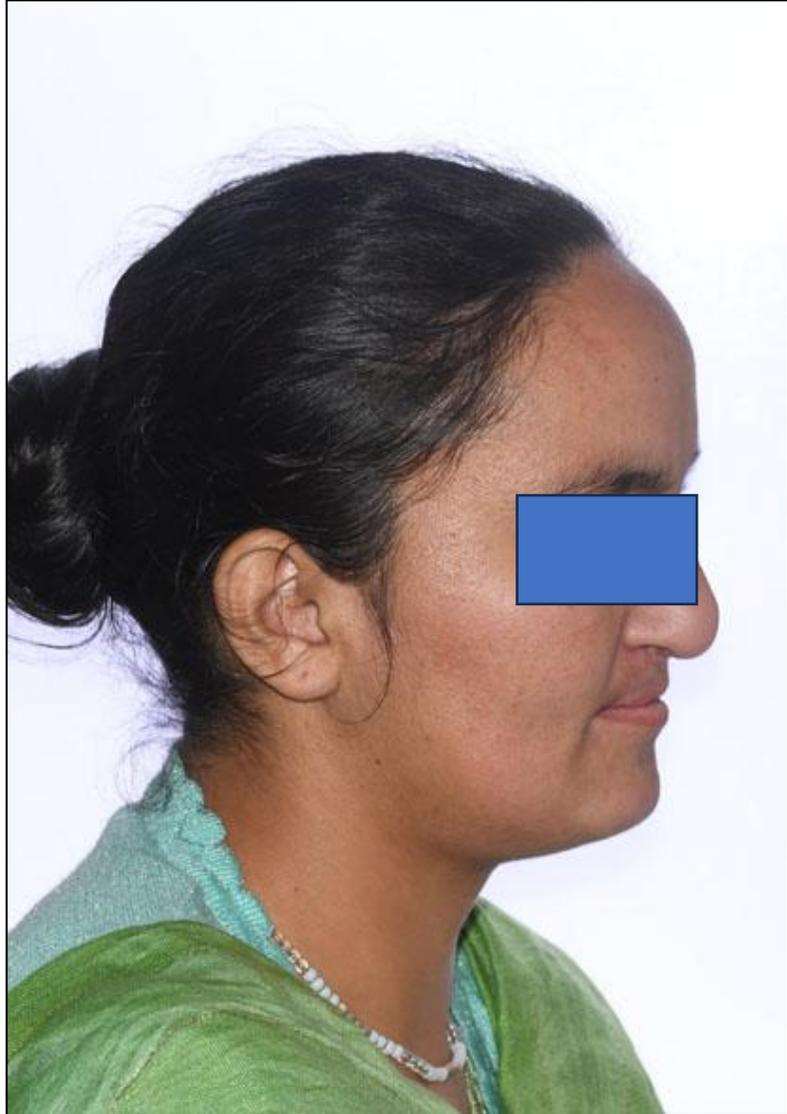

Pre-treatment



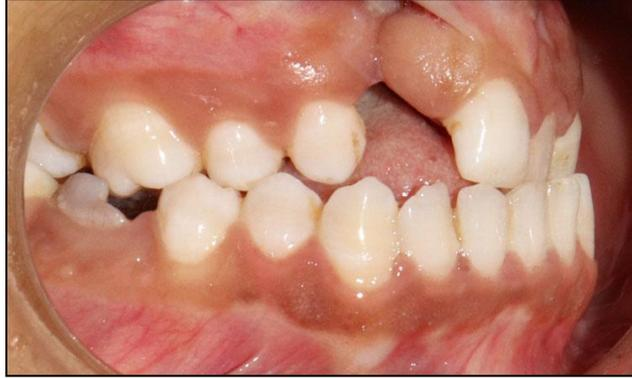

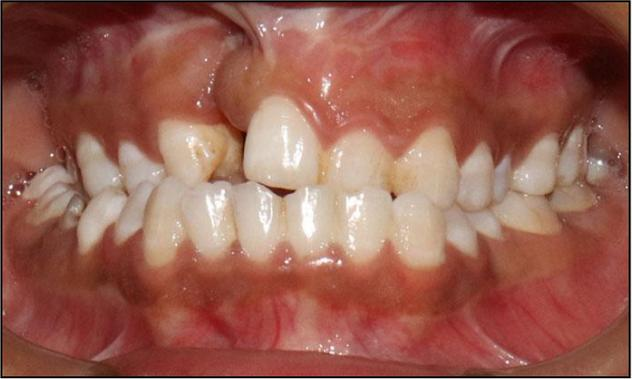

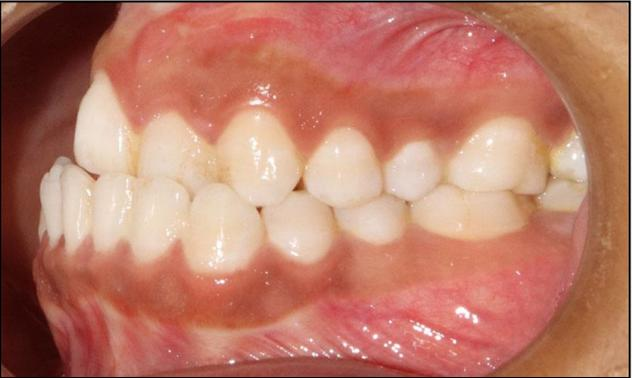

Post-treatment



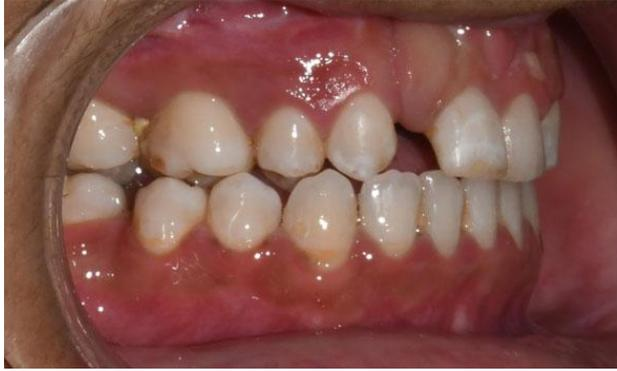

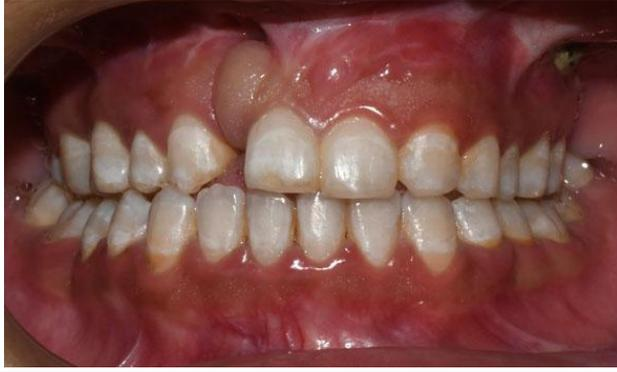

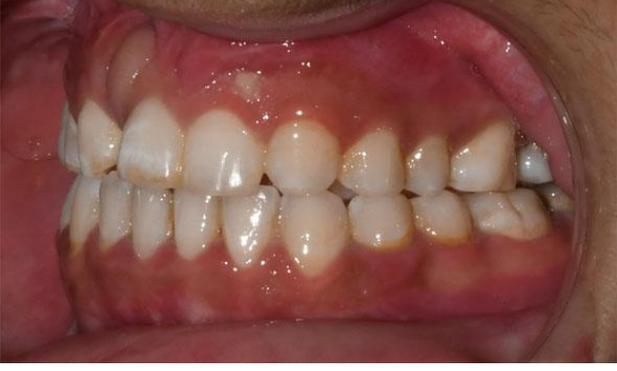

Pre-treatment



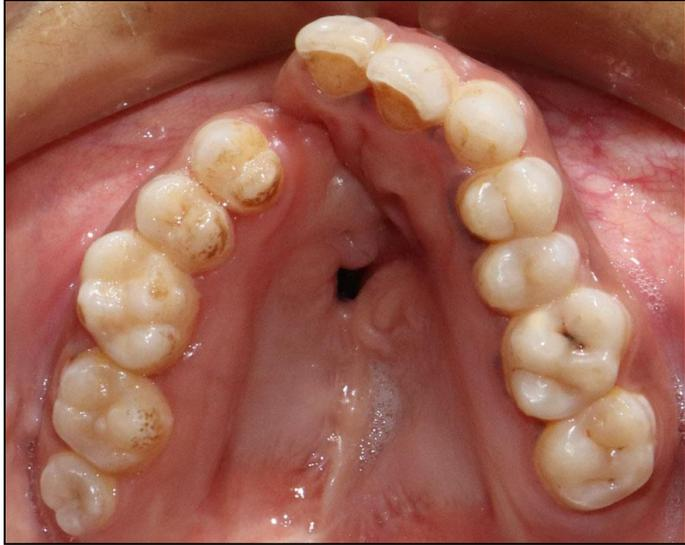

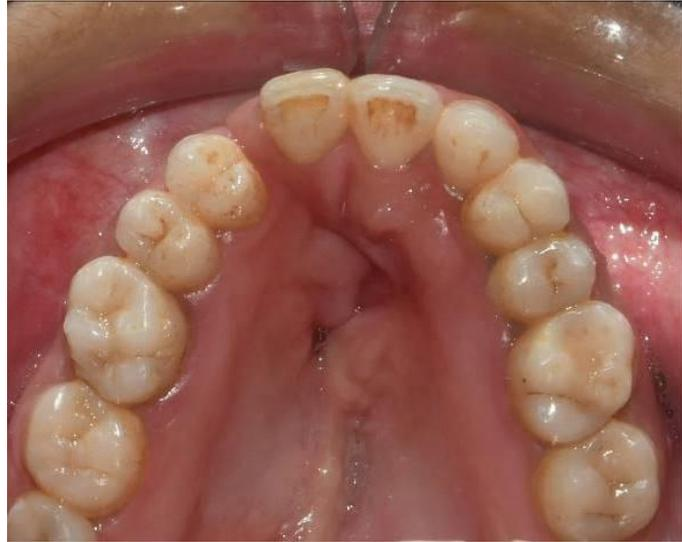

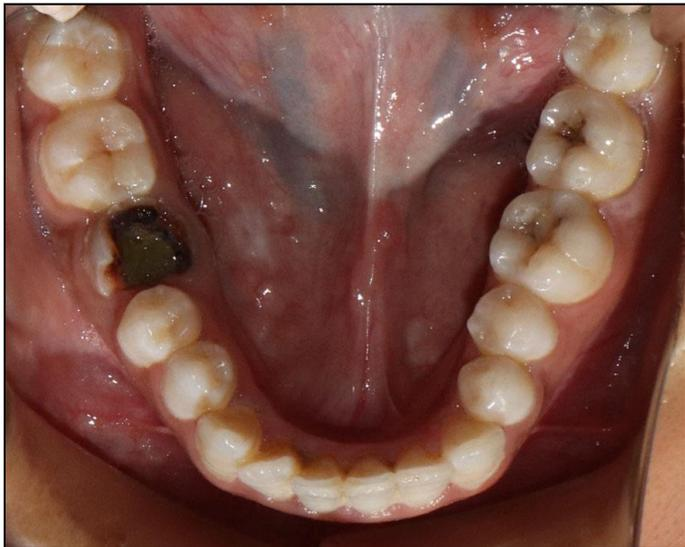

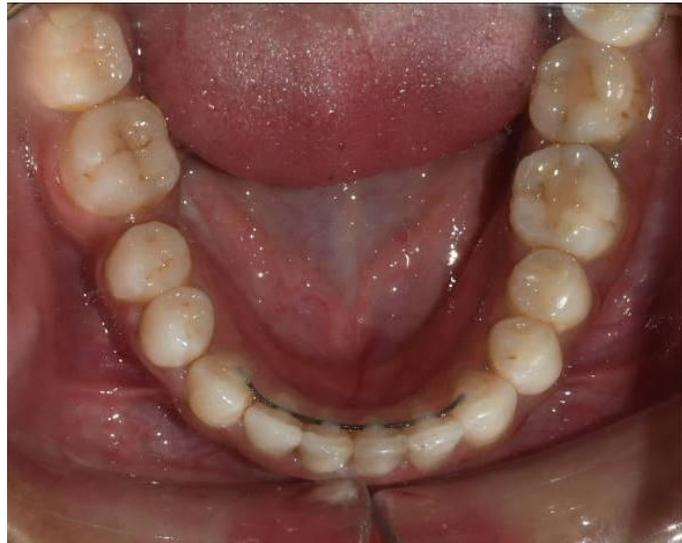

Post- treatment

Khushpreet Kaur
20/F

Backwardly placed upper front teeth

Pre-treatment

Stage

Stage

Post-treatment



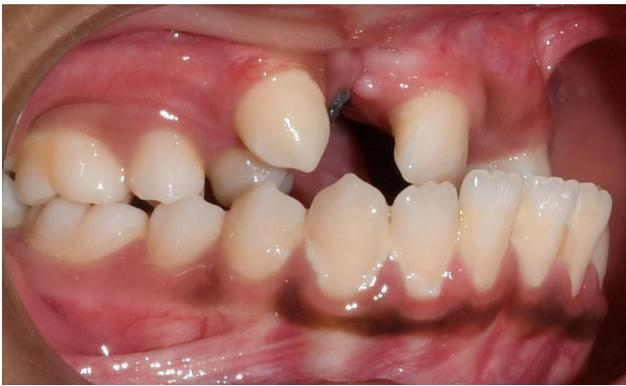

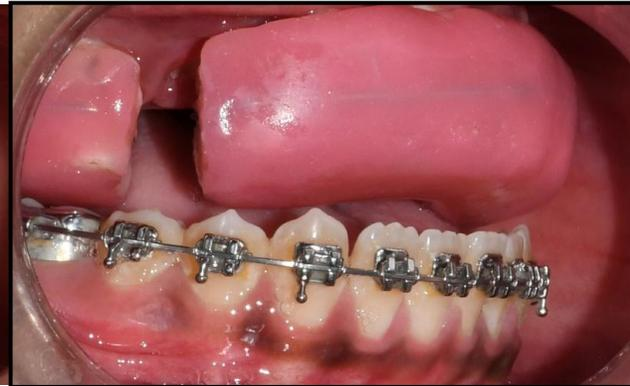

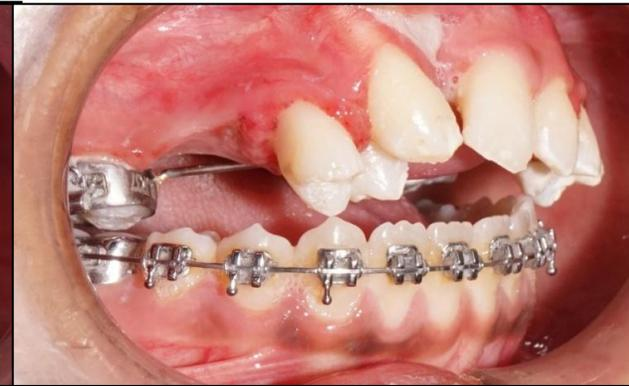

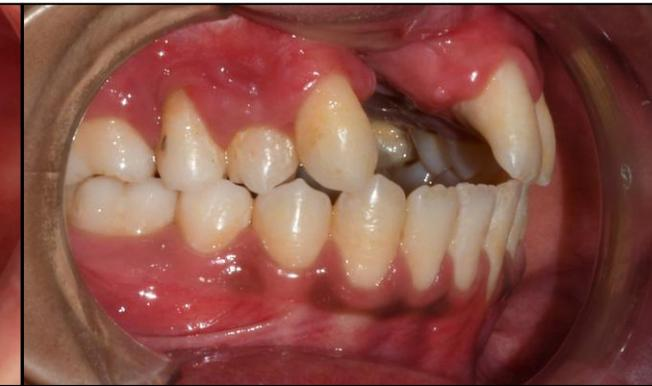

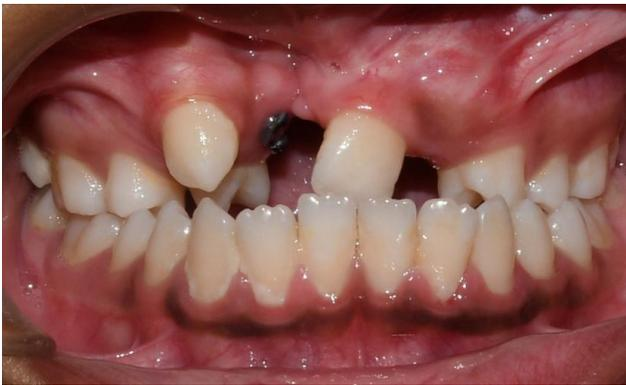

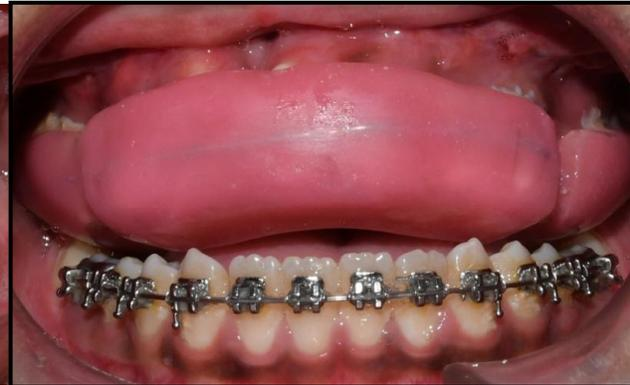

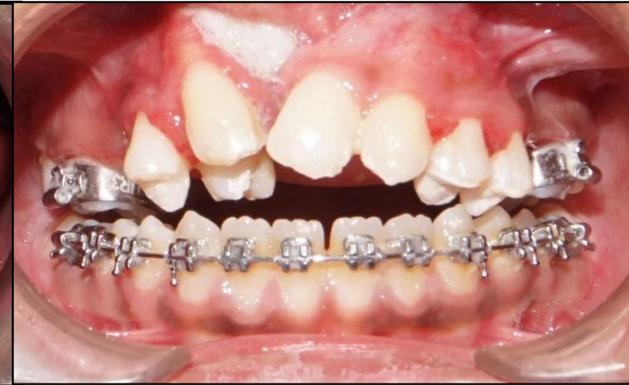

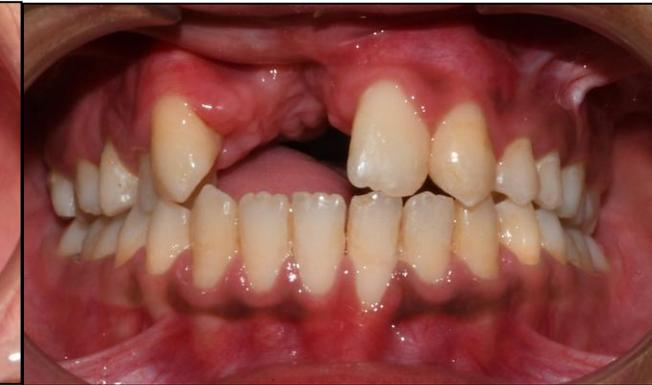

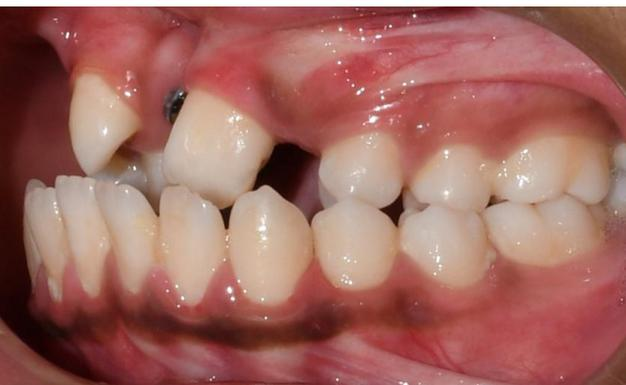

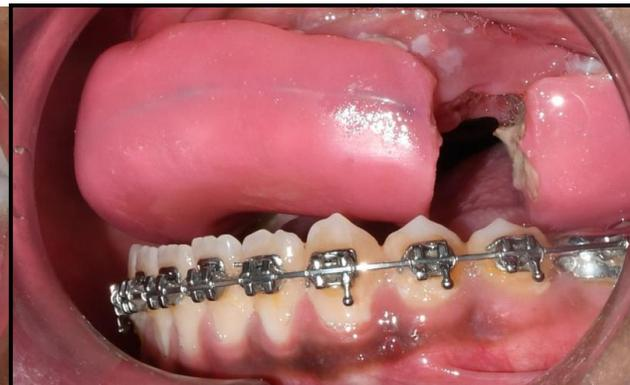

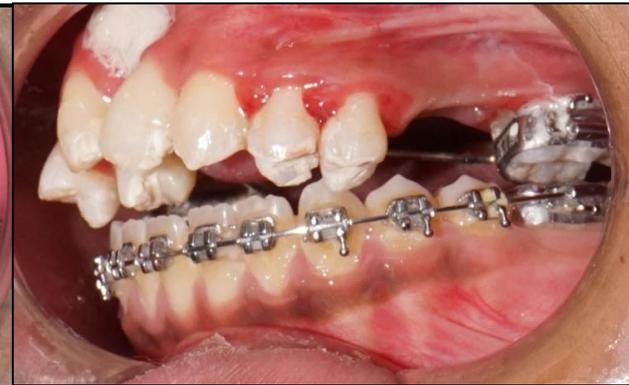

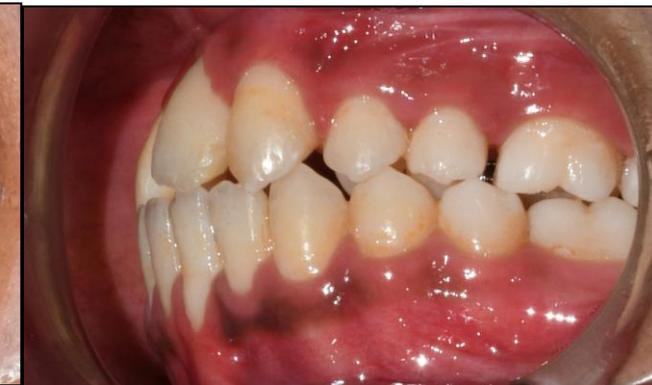

Pre-treatment



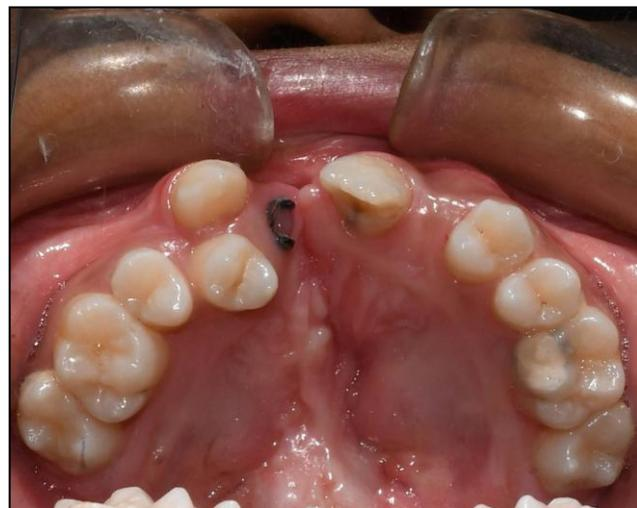

Stage



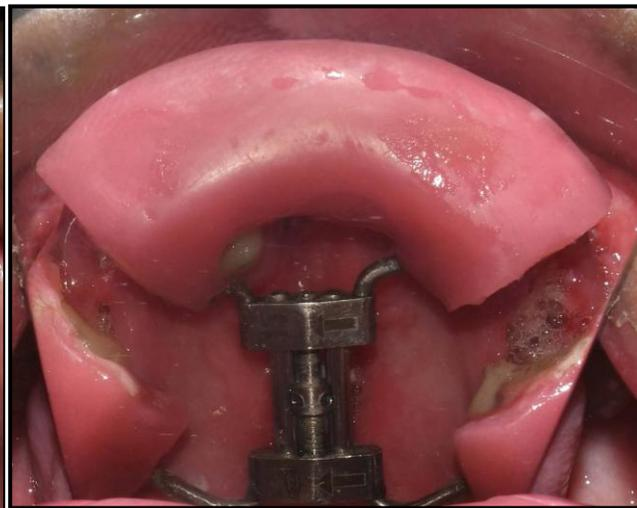

Stage



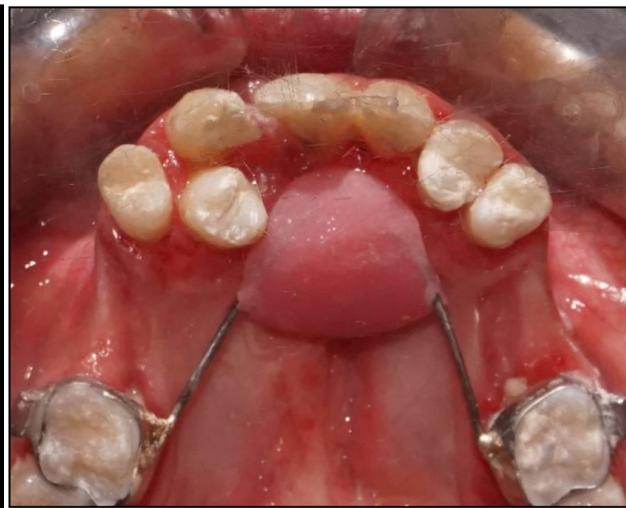

Post-treatment



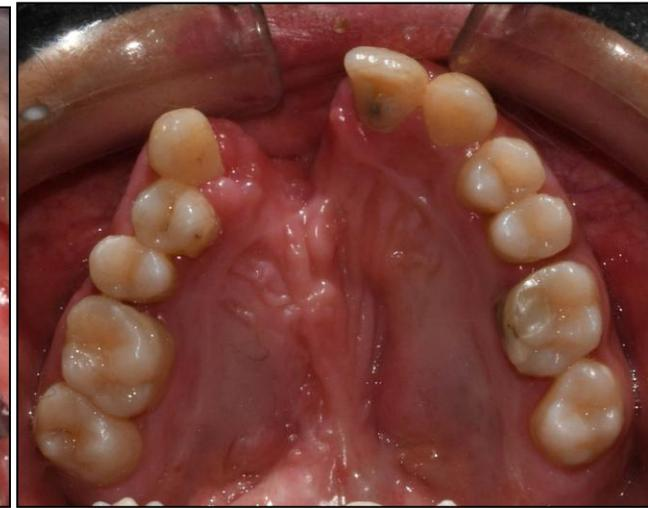

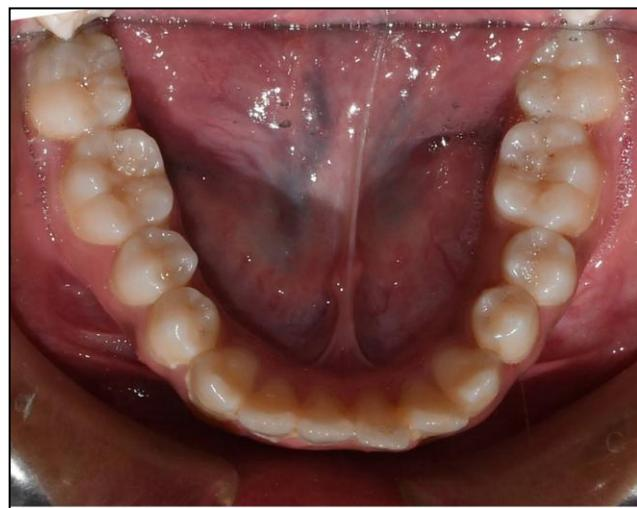

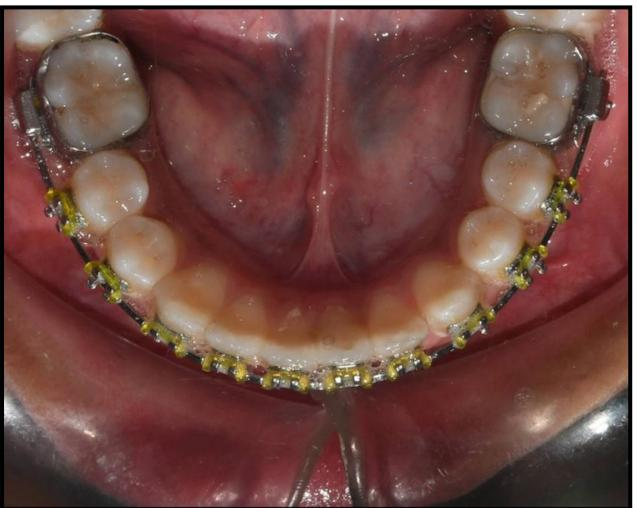

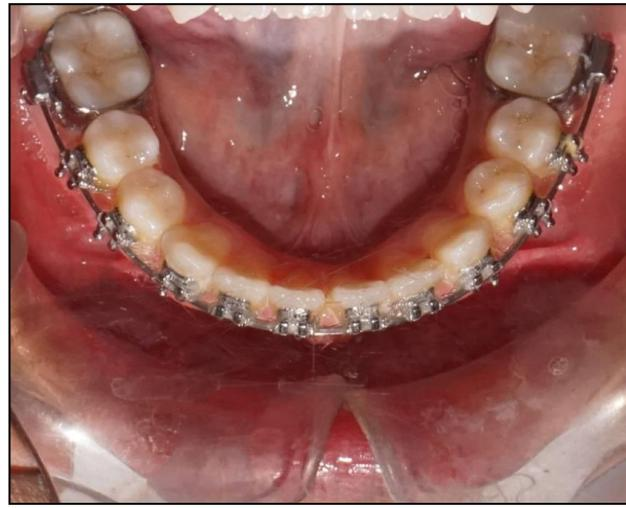

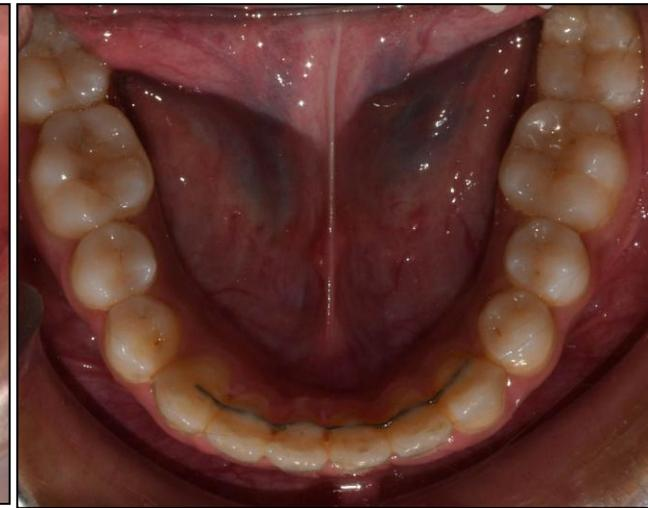

Pre-treatment



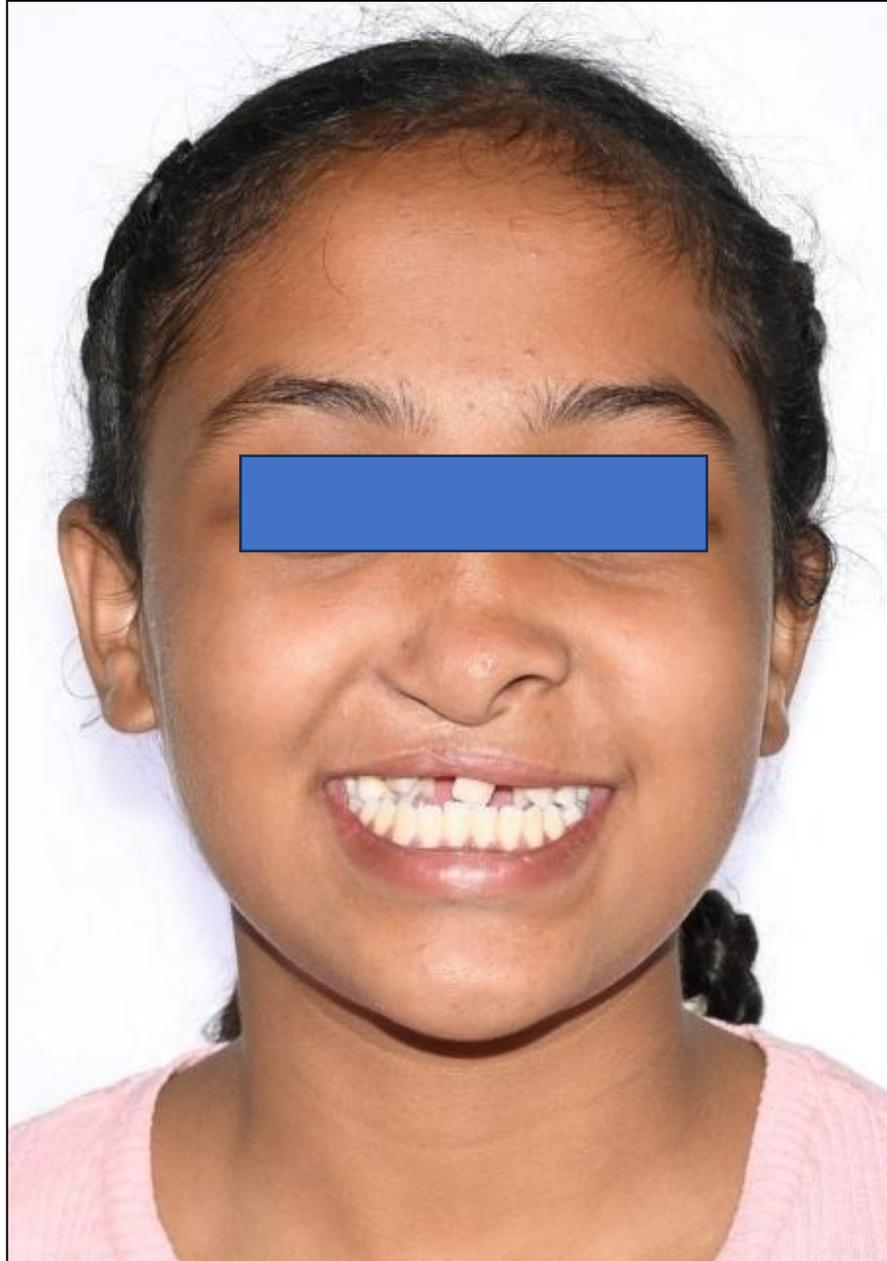

Post-treatment



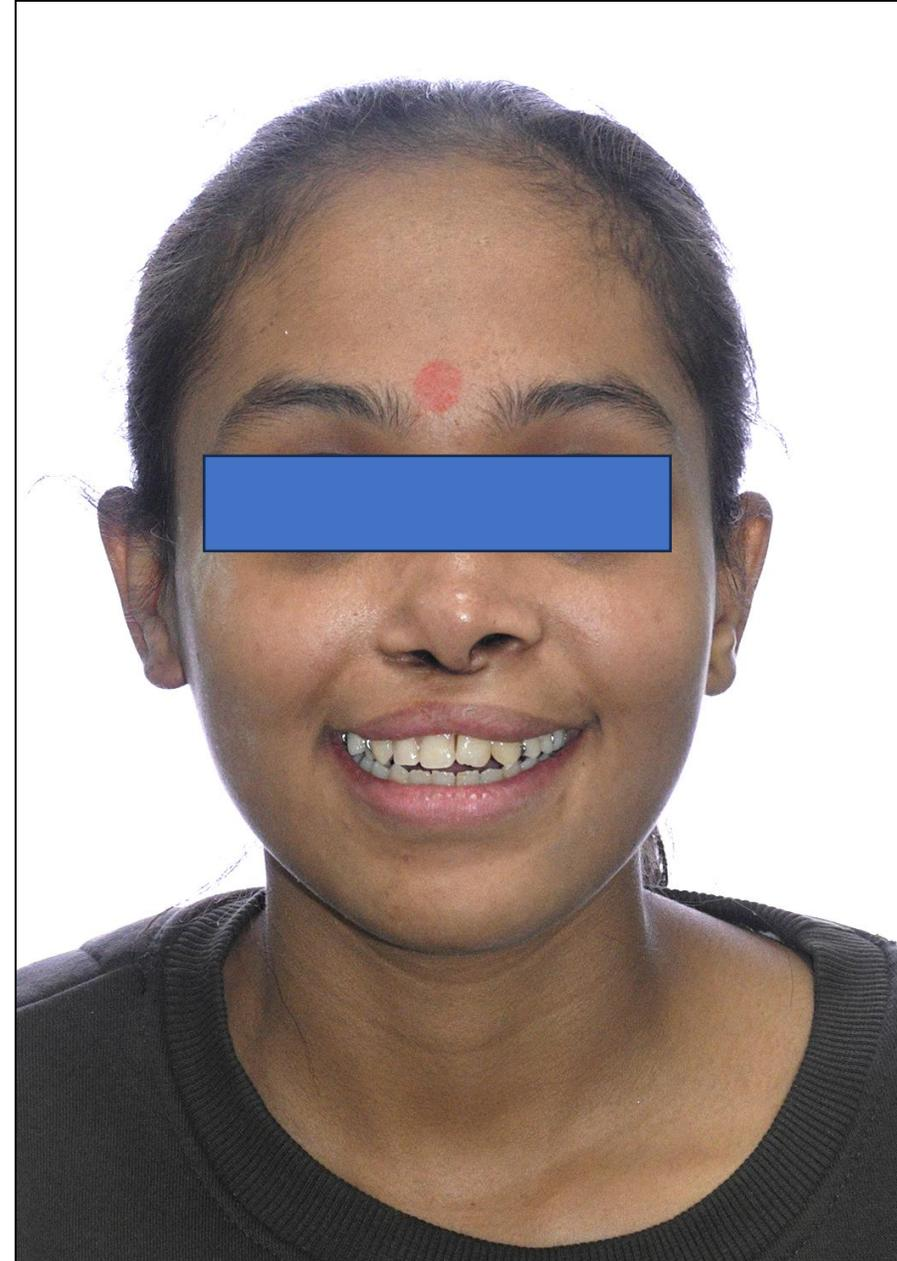

Pre-treatment



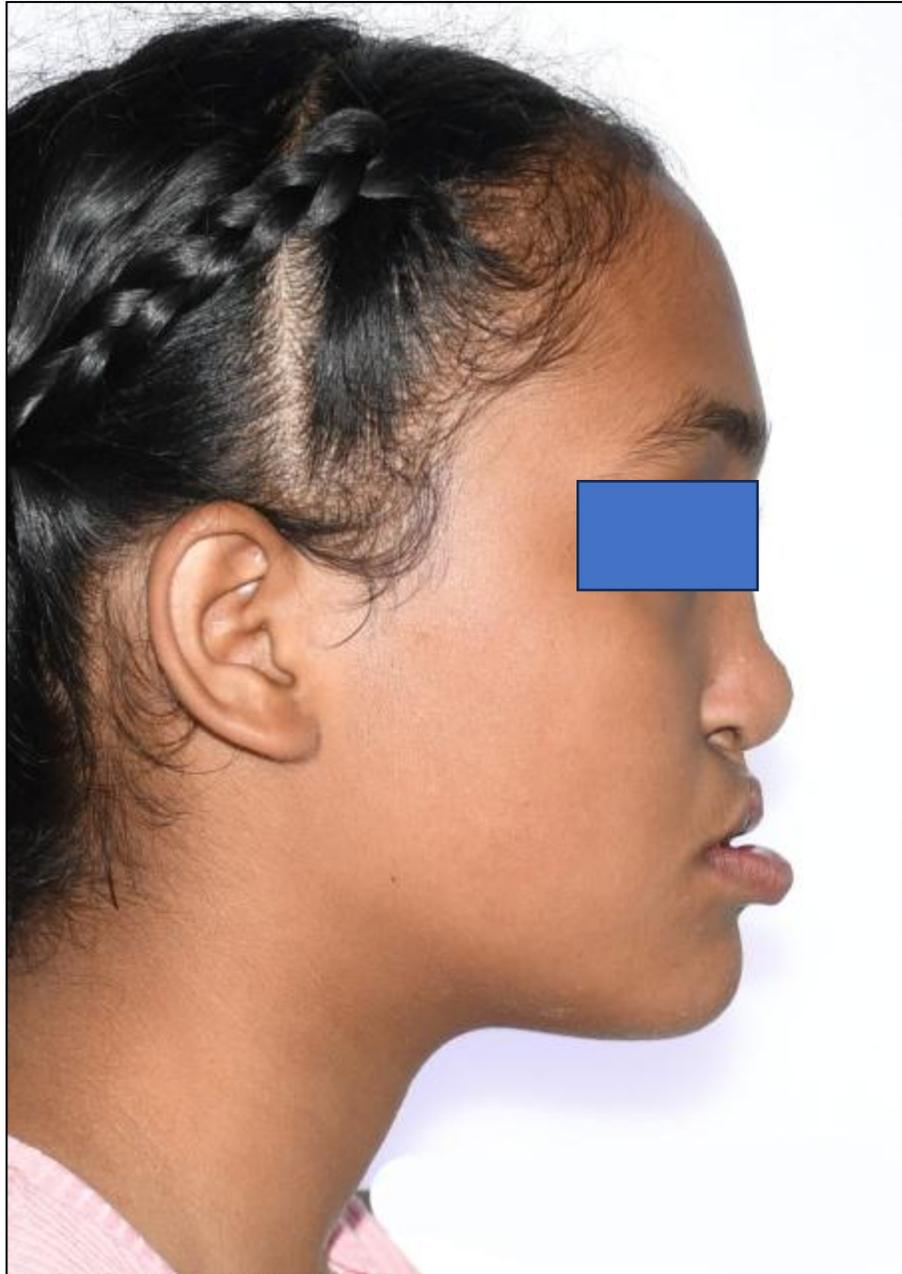

Post-treatment

